

Roger P. Harrie  
Cynthia Kendall

# Clinical Ophthalmic Echography

A Case Study Approach  
*Second Edition*

DVD-VIDEO



INCLUDED

 Springer

# Clinical Ophthalmic Echography



Roger P. Harrie • Cynthia J. Kendall

# Clinical Ophthalmic Echography

A Case Study Approach

Second Edition



Springer



Roger P. Harrie  
Moran Eye Center  
University of Utah  
Salt Lake City, Utah  
USA

Cynthia J. Kendall  
Sacramento  
California  
USA

The owner of this text will be able to access video clips through Springer with the following Internet link: <http://www.springerimages.com/videos/978-1-4614-7081-6>.

ISBN 978-1-4614-7081-6      ISBN 978-1-4614-7082-3 (eBook)  
DOI 10.1007/978-1-4614-7082-3  
Springer New York Heidelberg Dordrecht London

Library of Congress Control Number: 2013948499

© Springer Science+Business Media New York 2014

This work is subject to copyright. All rights are reserved by the Publisher, whether the whole or part of the material is concerned, specifically the rights of translation, reprinting, reuse of illustrations, recitation, broadcasting, reproduction on microfilms or in any other physical way, and transmission or information storage and retrieval, electronic adaptation, computer software, or by similar or dissimilar methodology now known or hereafter developed. Exempted from this legal reservation are brief excerpts in connection with reviews or scholarly analysis or material supplied specifically for the purpose of being entered and executed on a computer system, for exclusive use by the purchaser of the work. Duplication of this publication or parts thereof is permitted only under the provisions of the Copyright Law of the Publisher's location, in its current version, and permission for use must always be obtained from Springer. Permissions for use may be obtained through RightsLink at the Copyright Clearance Center. Violations are liable to prosecution under the respective Copyright Law.

The use of general descriptive names, registered names, trademarks, service marks, etc. in this publication does not imply, even in the absence of a specific statement, that such names are exempt from the relevant protective laws and regulations and therefore free for general use.

While the advice and information in this book are believed to be true and accurate at the date of publication, neither the authors nor the editors nor the publisher can accept any legal responsibility for any errors or omissions that may be made. The publisher makes no warranty, express or implied, with respect to the material contained herein.

Printed on acid-free paper

Springer is part of Springer Science+Business Media ([www.springer.com](http://www.springer.com))

*To Marci Fishman, our friend and our inspiration*

*Cynthia J. Kendall, Roger P. Harrie*



# Foreword

The wonderful thing about *Clinical Ophthalmic Echography* is that Dr. Roger Harrie, M.D., has put together an amazing variety of very useful case presentations complete with the applicable scans that are clearly marked and discussed in a concise and readable form. Additionally, he has added explanatory arrows to demonstrate A-scan spikes or B-scan lesions. Considering the wide array of cases, this was a long-term project and a considerable undertaking. There is a vast amount of pathologic material covered in this text which is easily accessed and it is very usable in its format both for knowledge acquisition and for reference in the clinic.

In his concise vignettes, he has included histopathology slides to demonstrate the cause of spikes generated on the diagnostic A-scans and CT scans to explain other complex findings which can generate confusing areas of the B-scans. Fortunately for the reader, Dr. Harrie, had extensive fellowship training under Dr. Karl Ossoinig in ophthalmic ultrasound (at the University of Iowa) and is a member the American Registry of Diagnostic Medical Sonographers. He also is a member of the Society of Diagnostic Ultrasound in Ophthalmology, works at the Indian Health Service in Utah, and is a clinical professor of ophthalmology at the John Moran Eye Center. Therefore, he is exquisitely qualified to create this superb case study approach to ophthalmic ultrasonography.

This new edition is a tremendous resource with the addition of Cynthia Kendall, BMET, ROUB, CDOS, who has provided clinical and technical training to ophthalmologists, veterinarians, ophthalmic personnel, and bio-technical individuals. Personally, I have found that she is one of the most outstanding ophthalmic ultrasound instructors and has pioneered and co-developed a great ultrasound machine. Because of her in-depth understanding of the technology of ultrasound equipment and her ability to create 3D thinking, she is able to succinctly teach other people how to anticipate what one will likely see on a scan and relate it three-dimensionally to the lesion inside the eye which is being imaged with ocular ultrasound. This kind of expertise takes years to develop and her addition to this book increases its value to the reader.

Because of the rapid, to the point, relevant and usable format, this is a book that one can quickly pull from a shelf and read about a case, compare with something that one has recently encountered, and use it as a reference point. However, it is hard to put it down because you will want to read about two or three more cases, while you have it open. In the fast-paced clinical setting, even that is possible.

My congratulations to Dr. Roger Harrie and Ms. Cynthia Kendall. Excellent work!

Phoenix, AZ and  
New Orleans, LA, USA

Mandi D. Conway M.D. FACS



# Contents

## **Part I Indications for Ophthalmic Ultrasound**

Case Study 1	Optic Nerve Drusen . . . . .	3
Case Study 2	Ciliary Body Melanoma and Sector Cataract . . . . .	5
Case Study 3	Small Ciliary Body Melanoma . . . . .	7
Case Study 4	Iris Bombe Around Intraocular Lens Implant . . . . .	9
Case Study 5	Choroidal Melanoma . . . . .	11
Case Study 6	Small Choroidal Melanoma . . . . .	13
Case Study 7	Posterior Vitreous Detachment and Retinal Tear . . . . .	17
Case Study 8	Vitreous Syneresis . . . . .	19
Case Study 9	Shallow Retinal Detachment . . . . .	21
Case Study 10	Dacryoadenitis . . . . .	23
Case Study 11	Optic Nerve Drusen . . . . .	25
Case Study 12	Optic Nerve Druse and Disc Hemorrhage . . . . .	27
Case Study 13	Central Retinal Artery Embolus . . . . .	29
Case Study 14	Retinoblastoma with Fine Calcification . . . . .	31
Case Study 15	Extraocular Muscles in Graves' Disease . . . . .	33
Case Study 16	Orbital Myositis . . . . .	35
Case Study 17	Idiopathic Choroidal Folds . . . . .	37
Case Study 18	Choroidal Folds and Orbital Lymphoma . . . . .	39
Case Study 19	Cavernous Hemangioma . . . . .	41
Case Study 20	Pleomorphic Adenoma of Lacrimal Gland . . . . .	43
Case Study 21	Infantile Hemangioma . . . . .	45

## Part II Basic Principles

Case Study 22	Choroidal Melanoma . . . . .	75
Case Study 23	Retinoblastoma . . . . .	77
Case Study 24	Shallow Retinal Detachment . . . . .	79
Case Study 25	Pleomorphic Adenoma of Lacrimal Gland . . . . .	81
Case Study 26	Subretinal Hemorrhage . . . . .	83
Case Study 27	Posterior Scleritis . . . . .	85
Case Study 28	Lymphoma of Extraocular Muscles . . . . .	87
Case Study 29	Optic Nerves in Pseudotumor Cerebri . . . . .	89
Case Study 30	Lymphoma of the Optic Nerves . . . . .	91

## Part III Eye Pain

Case Study 31	Untreated MM . . . . .	97
Case Study 32	Secluded Pupil . . . . .	101
Case Study 33	UGH Syndrome . . . . .	103
Case Study 34	Mild Sinusitis . . . . .	105
Case Study 35	Optic Nerves in Pseudotumor Cerebri . . . . .	107
Case Study 36	Sinus Polyp . . . . .	109
Case Study 37	Ethmoid Sinusitis . . . . .	111
Case Study 38	Sinus Melanoma . . . . .	113
Case Study 39	Frontal Ethmoidal Mucocele . . . . .	115
Case Study 40	Foreign Body in Nasolacrimal Duct . . . . .	117
Case Study 41	Dacryoadenitis . . . . .	119
Case Study 42	Dacryoadenitis and Sarcoidosis . . . . .	121
Case Study 43	Pleomorphic Adenoma of Lacrimal Gland . . . . .	123
Case Study 44	Adenocystic Carcinoma of Lacrimal Gland . . . . .	125
Case Study 45	Superior Oblique Tendonitis . . . . .	127
Case Study 46	Orbital Myositis . . . . .	129
Case Study 47	Low-Grade Orbital Myositis . . . . .	131
Case Study 48	Orbital Myositis and Scleritis . . . . .	133
Case Study 49	Posterior Scleritis . . . . .	135
Case Study 50	Benign Reactive Lymphoid Hyperplasia . . . . .	137
Case Study 51	Orbital Large Cell Lymphoma . . . . .	139

Case Study 52	Choroiditis and Vogt–Koyanagi–Harada Syndrome . . . . .	141
Case Study 53	Inflammatory Graves' Disease . . . . .	143
Case Study 54	Myositis and Graves' Disease . . . . .	145
Case Study 55	Retrobulbar Neuritis . . . . .	147
Case Study 56	Sarcoid Optic Neuritis . . . . .	149
Case Study 57	Subperiosteal Abscess . . . . .	151
Case Study 58	Subperiosteal Hemorrhage . . . . .	153
Case Study 59	Bleed into Lymphangioma . . . . .	155
Case Study 60	Orbital Metastasis . . . . .	157
Case Study 61	Sinus Carcinoma . . . . .	159
Case Study 62	Cavernous Hemangioma . . . . .	161
Case Study 63	Orbital Rhabdomyosarcoma . . . . .	163

#### **Part IV Blurred Vision**

Case Study 64	Phthisis Bulbi . . . . .	167
Case Study 65	Pre-phthisis . . . . .	169
Case Study 66	Optic Nerve Glioma . . . . .	171
Case Study 67	Intumescent Lens . . . . .	173
Case Study 68	Accommodative Spasm . . . . .	175
Case Study 69	Posterior Vitreous Detachment with Retinal Tear . . . . .	177
Case Study 70	Ruptured Globe . . . . .	179
Case Study 71	Choroidal Hemorrhage . . . . .	181
Case Study 72	Giant Retinal Tear . . . . .	183
Case Study 73	Intrascleral Foreign Body . . . . .	185
Case Study 74	Intrachoroidal Silicone Oil . . . . .	187
Case Study 75	Subperiosteal Hemorrhage . . . . .	189
Case Study 76	Microphthalmos with Cyst . . . . .	191
Case Study 77	Topamax-Induced Angle Closure . . . . .	193
Case Study 78	Cyclitic Membrane . . . . .	195
Case Study 79	Ciliary Body Melanoma . . . . .	197
Case Study 80	Ciliary Body Melanoma and IOL . . . . .	199
Case Study 81	Malignant Melanoma of the Ciliary Body with Lens Displacement . . . . .	201
Case Study 82	Choroidal Melanoma . . . . .	203



Case Study 83	Choroidal Melanoma in a Blind Painful Eye . . . . .	205
Case Study 84	Posterior Vitreous Detachment . . . . .	207
Case Study 85	Vitreous Traction . . . . .	209
Case Study 86	Retinal Tear . . . . .	211
Case Study 87	Retinal Tear with Subretinal Fluid . . . . .	213
Case Study 88	Choroidal Melanoma and Asteroid Hyalosis . . . . .	215
Case Study 89	Ocular Toxoplasmosis . . . . .	217
Case Study 90	Ocular Large-Cell Lymphoma . . . . .	219
Case Study 91	Endophthalmitis . . . . .	221
Case Study 92	<i>Propionibacterium acnes</i> Endophthalmitis . . . . .	223
Case Study 93	Vitreous Abscess . . . . .	225
Case Study 94	Vitreous Hemorrhage . . . . .	227
Case Study 95	Ciliary Body Cyst . . . . .	229
Case Study 96	Dislocated Intraocular Lens Implant . . . . .	231
Case Study 97	Ruptured Anterior Lens Capsule . . . . .	233
Case Study 98	Shallow Retinal Detachment . . . . .	235
Case Study 99	Macular Traction . . . . .	237
Case Study 100	Sympathetic Ophthalmia . . . . .	239
Case Study 101	Central Retinal Artery Embolus . . . . .	241
Case Study 102	Optic Nerve Sheath Meningioma . . . . .	243
Case Study 103	Optic Nerve Lymphoma . . . . .	245
Case Study 104	Optic Nerve Sheath Hemorrhage . . . . .	247
Case Study 105	Optic Nerves in Pseudotumor Cerebri . . . . .	249

## **Part V Bulgy Eyes**

Case Study 106	Optic Nerve Glioma . . . . .	253
Case Study 107	Levator/Superior Rectus Complex in Graves' Disease . . . . .	255
Case Study 108	Noncongestive Graves' Disease . . . . .	257
Case Study 109	Cavernous Hemangioma . . . . .	259
Case Study 110	Hemangiopericytoma . . . . .	261
Case Study 111	Mucocele . . . . .	263
Case Study 112	Acute Sinusitis . . . . .	265
Case Study 113	Pleomorphic Adenoma of Lacrimal Gland . . . . .	267
Case Study 114	Dacryoadenitis . . . . .	269

Case Study 115	Chronic Dacryoadenitis . . . . .	271
Case Study 116	Adenocystic Carcinoma of the Lacrimal Gland . . . . .	273
Case Study 117	Pseudotumor . . . . .	275
Case Study 118	Orbital Myositis . . . . .	277
Case Study 119	Sinus Squamous Cell Carcinoma . . . . .	279
Case Study 120	Graves' Disease . . . . .	281
Case Study 121	Metastasis to Extraocular Muscle . . . . .	283
Case Study 122	Lymphoma of Extraocular Muscle . . . . .	285
Case Study 123	Superior Ophthalmic Vein in Carotid Cavernous Fistula . . . . .	287
Case Study 124	Superior Ophthalmic Vein in Dural Sinus Fistula . . . . .	289
Case Study 125	Optic Nerve Sheath Meningioma During Pregnancy . . . . .	291
Case Study 126	Optic Nerve Sheath Meningioma . . . . .	293
Case Study 127	Optic Nerve Sheath Hygroma . . . . .	295
Case Study 128	Orbital Hematic Cyst . . . . .	297
Case Study 129	Cavernous Hemangioma . . . . .	299
Case Study 130	Orbital Lymphangioma . . . . .	301
Case Study 131	Graves' Orbitopathy . . . . .	303
Case Study 132	Increased Orbital Fat in Graves' Disease . . . . .	305
Case Study 133	T Sign in Retrobulbar Neuritis . . . . .	307
Case Study 134	Tolosa–Hunt Syndrome . . . . .	309
Case Study 135	Orbital Infantile Hemangioma in a Newborn . . . . .	311
Case Study 136	Orbital Infantile Hemangioma . . . . .	313
Case Study 137	Orbital Varix . . . . .	315
Case Study 138	Orbital Arteriovenous Malformation . . . . .	317
Case Study 139	Lymphoma of Eyelid . . . . .	319
Case Study 140	Leukemic Infiltrate . . . . .	321
Case Study 141	Dacryocystocele . . . . .	323
Case Study 142	Hemangiopericytoma of Lacrimal Sac . . . . .	325
Case Study 143	Orbital Meningioma . . . . .	327

## Part VI Lumps and Bumps

Case Study 144	Choroidal Melanoma Treated with Radioactive Plaque . . . . .	333
Case Study 145	Pseudomelanoma . . . . .	335
Case Study 146	Conversion of Nevus to Melanoma . . . . .	337

Case Study 147	Nevus Transforming to Melanoma . . . . .	339
Case Study 148	Choroidal Melanoma with Extrascleral Extension . . . . .	341
Case Study 149	Choroidal Melanoma with Optic Nerve Invasion . . . . .	343
Case Study 150	Diffuse Choroidal Melanoma . . . . .	345
Case Study 151	Metastasis to Choroid . . . . .	347
Case Study 152	Metastasis to Choroid . . . . .	349
Case Study 153	Subretinal Hemorrhage . . . . .	351
Case Study 154	Subretinal Disciform Scar . . . . .	353
Case Study 155	Choroidal Hemangioma . . . . .	355
Case Study 156	Carcinoid Tumor . . . . .	357
Case Study 157	Ocular Lymphoma . . . . .	359
Case Study 158	Posterior Scleritis . . . . .	361
Case Study 159	Choroidal Osteoma . . . . .	363
Case Study 160	Optic Nerve Drusen . . . . .	365
Case Study 161	Idiopathic Choroidal Calcification . . . . .	367
Case Study 162	Conjunctival Melanoma . . . . .	369
Case Study 163	Ring Melanoma . . . . .	371
Case Study 164	Ciliary Body Melanoma . . . . .	373
Case Study 165	Pseudomelanoma and Cataract . . . . .	375
Case Study 166	Pseudomelanoma and Dislocated Lens . . . . .	377
Case Study 167	Iris Cysts . . . . .	379
Case Study 168	Iris Cyst with Angle Closure . . . . .	381
Case Study 169	Epithelial Cyst of Posterior Capsule . . . . .	383

## **Part VII Leukocoria**

Case Study 170	Retinoblastoma in an Adult . . . . .	387
Case Study 171	Bilateral Retinoblastoma . . . . .	389
Case Study 172	Retinoblastoma . . . . .	391
Case Study 173	Infiltrating Retinoblastoma . . . . .	393
Case Study 174	Endophytic Retinoblastoma . . . . .	395
Case Study 175	Retinoblastoma . . . . .	397
Case Study 176	Persistent Hyperplastic Primary Vitreous . . . . .	399
Case Study 177	Retrolenticular PHPV . . . . .	401
Case Study 178	PHPV Misdiagnosed as a Diktyoma . . . . .	403

Case Study 179	Coat's Disease Misdiagnosed as Retinoblastoma . . . . .	405
Case Study 180	Coat's Disease . . . . .	407
Case Study 181	Medulloepithelioma . . . . .	409
Case Study 182	Optic Nerve Coloboma . . . . .	411
Case Study 183	Posterior Lenticonus . . . . .	413

**Part VIII Echography in Developing Countries**

Case Study 184	"T" Retinal Detachment . . . . .	417
Case Study 185	Retinopathy of Prematurity and Retinal Detachment . . . . .	419
Case Study 186	Macular Detachment . . . . .	421
Case Study 187	Advanced Persistent Hyperplastic Primary Vitreous . . . . .	423
Case Study 188	Dislocated Lens . . . . .	425
Case Study 189	Intraocular Foreign Body . . . . .	427
Case Study 190	Foreign Body in Anterior Chamber . . . . .	429
Case Study 191	Intumescent Lens and Angle Closure . . . . .	431
Case Study 192	Advanced Optic Nerve Cupping . . . . .	433
Case Study 193	Retinoblastoma . . . . .	435
Case Study 194	Persistent Hyperplastic Primary Vitreous . . . . .	437
Case Study 195	Graves' Disease . . . . .	439
Case Study 196	Orbital Pseudotumor . . . . .	441
Case Study 197	Orbital Myositis . . . . .	443
Case Study 198	Orbital Lymphangioma . . . . .	445
Case Study 199	Mucocele . . . . .	447
Case Study 200	Sinusitis . . . . .	449
Case Study 201	Subperiosteal Abscess . . . . .	451

**Part IX Summary**

Summary . . . . .	455
<b>References . . . . .</b>	<b>479</b>
<b>Index . . . . .</b>	<b>483</b>

# Part I

## Indications for Ophthalmic Ultrasound

### Who Really Needs Ultrasound?

There are numerous clinical applications of ocular ultrasound. However, many clinicians complete their training with minimal exposure to echography beyond that for biometry and do not appreciate the value of this technology in their practices. The occasional patient in the general eye practice who is perceived to need an imaging study is referred for computerized tomography (CT) or magnetic resonance imaging (MRI) scanning, which are readily accessible in developed countries. The potpourri of diagnostic imaging modalities with insurance coverage is potentially subject to overuse. It is tempting to order MRI scans for headaches, CT scans for pains around the eye, and carotid Doppler duplex scanning for vision disturbances. In many cases, a careful history and physical examination combined with the use of ultrasound can correctly diagnose the problem without the need for more expensive studies.

The general ophthalmologist sees patients on a daily basis who have symptoms related to the eyes or paraocular structures that can be clarified by the use of ultrasound. Common complaints encountered in the clinic include pain in and around the eye; double vision; various forms of flashes, floaters, and geometric shapes such as curves, shadows, and scotomata; bulging eyes; and lumps and bumps around the eyes. Also, ocular examination may reveal problems of which the patient may not be aware, such as iris and posterior segment lesions, elevated optic nerve heads, proptosis, and subtle ptosis.

This book utilizes both B and A-scan images. Most practitioners are familiar with the B-scan which is basically an acoustic section through the eye. The A-scan is based on the same principles of sound reflection as the B-scan but displays the image as a series of vertical

lines which can add significant diagnostic information in the evaluation of ocular and orbital pathological conditions. The following are A- and B-scan images of a normal eye (Fig. 1). The principles of these different modalities are discussed further in Part II.

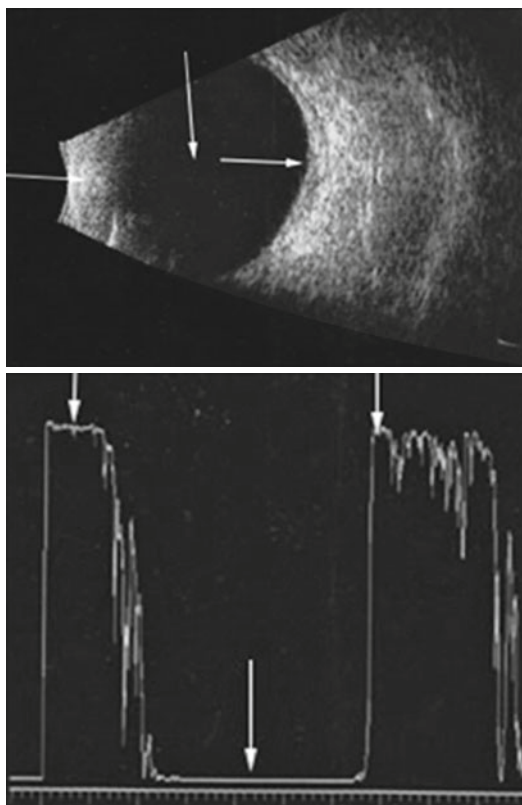

FIG. 1 *Top*: B-scan initial signal from probe (*first arrow*), vitreous cavity (*second arrow*), and retinochoroid layer (*third arrow*). *Bottom*: A-scan initial signal (*first arrow*), vitreous cavity (*second arrow*), and retinochoroid layer (*third arrow*)

# Case Study 1

## Optic Nerve Drusen

AI was a 10-year-old boy who complained of headaches severe enough to keep him home from school on several occasions for several months. He was taken to his pediatrician and then referred to a comprehensive ophthalmologist, who felt the optic discs were elevated. He was then referred to a neurologist who hospitalized the child and did a complete neurological examination, ordered a CT scan and then an MRI scan and subsequently a cerebral angiogram, and performed a lumbar puncture. This US \$20,000 workup proved to be negative for central nervous system pathology. He ultimately was referred for echography, where B-scan quickly demonstrated buried calcified drusen as the cause for the disc irregularity (Fig. 1). A-scan measured the diameter of the optic nerves in the orbit to be within normal limits.

This book uses a case study approach to illustrate how useful echography can be in a typical ophthalmologist's or optometrist's office. This technology gives the clinician another dimension of diagnostic capability. It provides the ability to visualize the posterior segment otherwise obscured by a dense cataract or cloudy cornea. It enables examination of the retrobulbar and orbital structures in a patient presenting with pain or pressure around the eye. It facilitates analysis of visible lesions in the fundus on a level approximating histopathologic tissue slices. It fills a niche among all the other powerful imaging technologies by providing information not otherwise obtainable. The clinician proficient in echography experiences a paradigm shift from frustration and inadequacy in dealing with certain types of eye problems to satisfaction in identifying and properly addressing the issue.

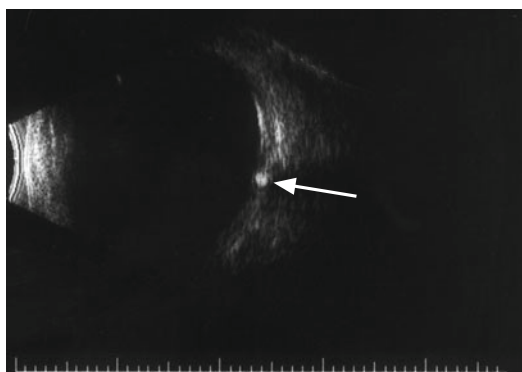

FIG. 1 Small calcified optic nerve drusen (*arrow*)

The quality of an echographic study is highly examiner dependent, so it is essential that the practitioner receive hands-on training with someone skilled in echographic techniques. This is important for the B-scan, but proper use of the A-scan greatly expands one's diagnostic capabilities. The vertical spikes of this modality seem foreign compared to the recognizable anatomic sections of the eye displayed on the B-scan screen, but once understood, they increase the diagnostic capacity of the examiner. Many people equate ophthalmic echography with the B-scan unit, which may or may not have a vector A-scan tracing at the bottom of the screen. The diagnostic capability of an instrument that has a separate dedicated A-scan probe is far superior to the single A/B probes. There are excellent combined A- and B-diagnostic echography units on the market that include biometric capability and range in cost from US \$20,000 up to US \$50,000 for those including an ultrasound biomicroscope (UBM).

A- and B-scan techniques are often used during the same examination for evaluation of the eye and orbit. B-scan is useful for intraocular processes because of its ability to display shape and anatomic relationship to other structures. It is very sensitive to the presence of high reflective material, such as intraocular foreign bodies of various types, and in detecting calcium, such as seen in optic nerve head drusen. Its value in the orbit has largely been supplanted by the continually evolving resolution of computer-linked radiologic technology, such as MRI, CT, and positron emission tomography (PET) scanning. However, B-scan remains clinically useful in the detection of orbital processes, such as anterior orbital tumors, subtenon's infiltration by inflammatory or malignant cells, and tendon thickening in myositis, and in displaying enlargement of the superior ophthalmic vein in various congestive disorders, such as carotid cavernous or other arteriovenous (AV) orbital fistulas.

The A-scan, on the other hand, fills several orbital niches inadequately covered by B-scan and radiologic scanning techniques. As stated in the American Academy of Ophthalmology Basic and Clinical Science Course, "standardized A-scan is much less aesthetically attractive to the beginner and is more difficult to perform. However, it potentially conveys much more diagnostic information than the B-scan."<sup>1</sup> Its ability to quantitate orbital structures, such as extraocular muscle and optic nerve thickness, can provide very important information not obtainable by other modalities. It is useful in the paraocular examination in such conditions as dacryoadenitis by providing measurements of the lacrimal gland and analysis of its internal

structure. It can also provide information about the paranasal sinuses, nasolacrimal system, posterior sclera, and subtenon's space. It is able to provide information about the internal structure of intraocular and orbital tumors that is often highly correlated to the pathological diagnosis.

In the setting of a general ophthalmologic or optometric practice, there are many instances where echography is extremely useful and some in which it can make a major impact on the evaluation and treatment of the patient. Echography is an essential tool and unequalled by other imaging technology in the evaluation of the globe when opaque media precludes an optical view of the intraocular structures. Such abnormalities as corneal opacities, cells in the anterior chamber, lens opacities, and vitreous hemorrhage or inflammation interfere with adequate visualization by the direct or indirect ophthalmoscope. Ancillary tests, such as fluorescein angiography and optical coherence tomography (OCT), are useless in such conditions. The unique ability of high-frequency sound waves to pass through soft tissues without hindrance provides an acoustic window where light is not able to penetrate.

The most common media opacity responsible for reduced vision is opacification of the crystalline lens. Echography is essential in enabling modern cataract surgery by both measuring the axial length of the eye for intraocular lens calculations and evaluating the posterior pole when the cataract is so dense that the fundus cannot be visualized. Such pathology as vitreous opacities, retinal detachment, and intraocular tumors can be detected prior to lens removal.

# Case Study 2

## Ciliary Body Melanoma and Sector Cataract

MH is a 73-year-old man who presented to his ophthalmologist with the complaint of reduced vision in his left eye over several months. Examination found visual acuity OD of 20/30 and OS of 20/50. Slit-lamp examination showed mild nuclear sclerosis in both lenses and a dense sectorial cortical cataract in the superior nasal quadrant of the left lens. The fundus could not be seen in this area due to the lens opacity.

B-scan showed part of a very peripheral lesion in the vicinity of the superior nasal ciliary body. Immersion scanning confirmed the presence of a ciliary body mass most consistent with a malignant melanoma (Fig. 1). The patient was advised not to undergo cataract surgery because of the potential for disseminating tumor cells via surgical manipulation. It was elected to observe the tumor for growth with serial echography every 3–4 months.

Solid and cystic lesions of the ciliary body and iris may go undetected until discovered on a slit-lamp examination as a bulge in the iris. Transillumination can sometimes be helpful in this setting, but the results of this test are often equivocal. This area is best evaluated by an immersion

B-scan. The standard 10-MHz probe is adequate to image some of these lesions, but 20 or 50 MHz (UBM) better characterizes smaller ones.

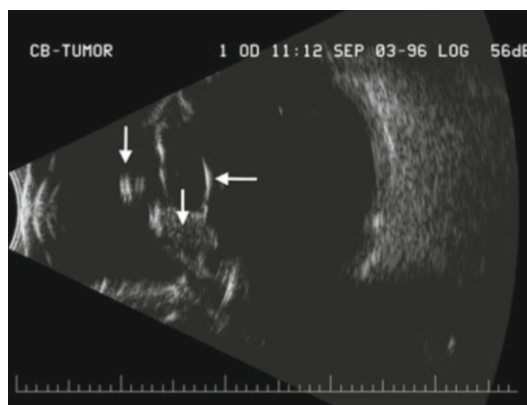

FIG. 1 B-scan of cornea (*first vertical arrow*), ciliary body melanoma (*second vertical arrow*) in contact with crystalline lens (*horizontal arrow*)



# Case Study 3

## Small Ciliary Body Melanoma

NG is a 29-year-old woman who was noted on a routine eye examination to have a pigmented lesion of her left temporal iris root. The same optometrist

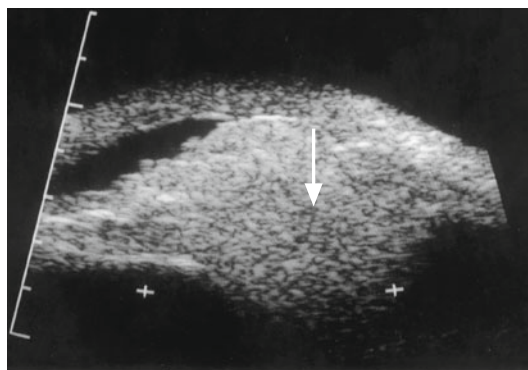

FIG. 1 Immersion B-scan (20 MHz) of ciliary body melanoma (*arrow*)

had checked her in the prior year, and this finding had not been noted at that time. Gonioscopy revealed focal involvement of the ciliary body, but the adjacent angle was normal. The lesion seemed solid on transillumination.

Immersion scanning using a 20-MHz probe revealed a solid lesion of the anterior ciliary body (Fig. 1). It measured 1.6 mm by 1.5 mm. The finding of a probable ciliary body melanoma was discussed with the patient, and she elected to observe it for growth with repeat echography every 4–6 months.

Iris and ciliary body cysts are more common than solid lesions and are easily diagnosed on immersion scanning (Fig. 2). Multicystic lesions are not uncommon. It is important to differentiate them from tumors such as melanoma.

The correct diagnosis of anterior segment problems with timely therapy can be facilitated by echographic techniques.

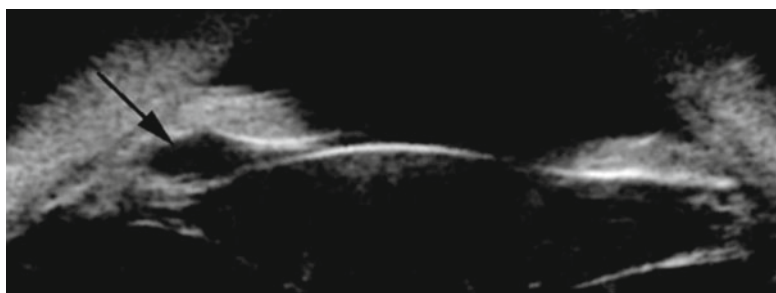

FIG. 2 Immersion scan (20-MHz probe) of iris/ciliary body cyst (*arrow*)

# Case Study 4

## Iris Bombe Around Intraocular Lens Implant

TA is a 62-year-old diabetic with a history of proliferative retinopathy. His right eye had become phthisical after unsuccessful retinal detachment surgery, and the vision in his left eye had gradually decreased to the 20/200 level due to a combination of macular pathology and cataract formation. He underwent cataract surgery with the implantation of an anterior chamber intraocular lens implant (IOL) because of zonular dehiscence secondary to previous vitrectomy. His visual acuity improved to the 20/60 level, but he awoke on a Friday morning with a severe headache and marked reduction of his vision.

His ophthalmologist was out of town and a retinal specialist associated with the same group eventually saw him in the afternoon. Examination found vision OS of 20/400, intraocular pressure of 42, and “iris bombe” with iris bulging around the IOL in spite of an apparently patent surgical iridotomy. The patient was urgently referred for echography.

Immersion B-scan with a 20-MHz probe and a scleral shell filled with methylcellulose demonstrated an anterior chamber IOL with bulging of the iris almost to the cornea nasally and temporally, but otherwise, the anterior chamber was deep (Fig. 1). This was consistent with trapped pockets of aqueous. An yttrium aluminum garnet (YAG) iridotomy was performed for three spots in the areas of the iris bulge with almost immediate flattening of the iris and relief of the patient’s headache. Intraocular

pressure was measured at 34 mm and had decreased to 9 mm by the next morning.

Echography is equally important in the evaluation of visible fundus lesions. A-scan provides the unique capacity to characterize the internal structure of intraocular tumors that is highly correlated to the tissue characteristics of the lesion. The quantitative (spike height and regularity) and kinetic (rapid spike movement) criteria described by Ossoinig [2] provide high specificity and sensitivity in evaluation of ocular lesions.

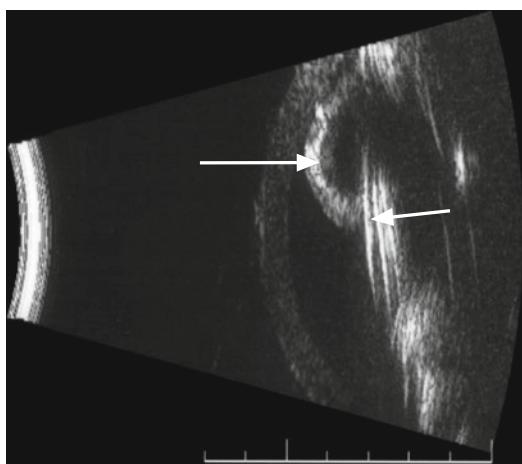

FIG. 1 Iris (*large arrow*) bulging around anterior chamber intraocular lens implant (*small arrow*)

# Case Study 5

## Choroidal Melanoma

MO is a 54-year-old woman who noted a shadow increasing over several months in the lower part of her field of vision in the left eye. She presented to her optometrist, who noted vision OD of 20/20 and OS of 20/30 with some distortion. Fundus examination of the left eye found a lightly pigmented lesion posterior to the superior equator. A visual field examination showed an inferior defect that extended into the lower part of central fixation.

B-scan revealed a solid lesion just above the left macula with basal dimension measurements of 6.2 mm circumferentially and 7.1 mm radially with 2+ spontaneous internal vascularity. A-scan measured thickness of the lesion to be 6.24 mm with medium and regular internal reflectivity (Fig. 1).

These findings were highly consistent with a choroidal melanoma, and the patient was referred for radioactive plaque therapy after a systemic evaluation for metastatic melanoma was negative.

The quantitative capability of the A-scan has become essential in the management of intraocular tumors. The last 30 years has witnessed the

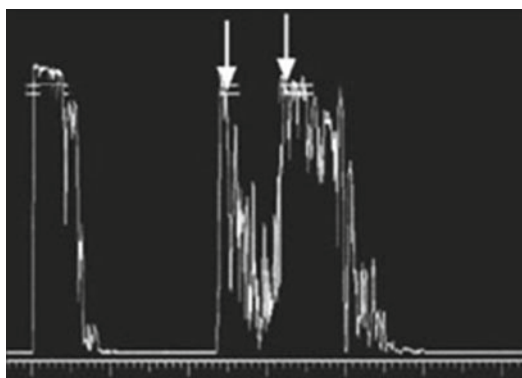

FIG. 1 A-scan of choroidal melanoma. Tumor surface indicated by *first arrow* and sclera by *second arrow*

transition from enucleation as the procedure of choice in the management of intraocular malignant melanoma to observation and radiation in cases of documented growth. A-scan measurements of the thickness of intraocular lesions are integral to this current management paradigm.

---

This chapter contains video segments that can be found by accessing the following link:  
<http://www.springerimages.com/videos/978-1-4614-7081-6>.

# Case Study 6

## Small Choroidal Melanoma

GH is a 47-year-old woman who was seen by an ophthalmologist for a routine eye examination. She was found to have an elevated pigmented lesion in her temporal fundus on ophthalmoscopy. A fluorescein angiogram was obtained that showed early hyperfluorescence in the late arterial phase with increasing hyperfluorescence in the late venous phase that persisted after 15 min.

B-scan revealed a moderately echodense lesion that measured 5.5 mm in circumferential basal dimension and 6.1 mm in radial basal dimension. A-scan demonstrated a medium reflective lesion that measured 2.76 mm in thickness (Fig. 1). Spontaneous vascularity was not detected. The differential diagnosis included a large choroidal nevus or a small malignant melanoma. It was elected to follow her with repeat echography in 4 months. The lesion has been measured at the same thickness and basal dimensions for 2 years with the frequency of examination being extended to one per year.

Echography is an essential tool in the differential diagnosis of intraocular lesions. The echo signal characteristics of the most common choroidal mass lesions are distinctive enough to make an accurate diagnosis in most cases. This list includes

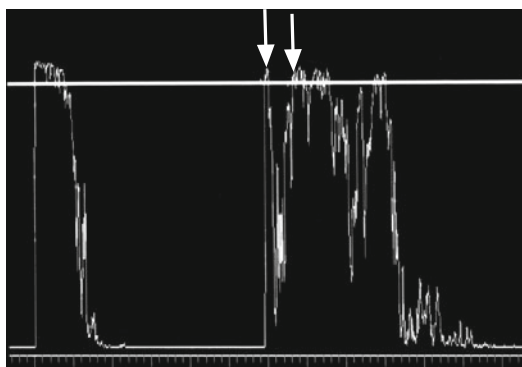

FIG. 1 A-scan of small choroidal melanoma. Tumor surface indicated by *first arrow* and sclera by *second arrow*

malignant melanoma, choroidal hemangioma, metastatic tumors, retinoblastoma, and disease processes that simulate tumors, such as subretinal hemorrhage and disciform scars.

Malignant melanomas are low-to-medium reflective with a regular structure and usually demonstrate spontaneous internal vascularity on A-scan. The B-scan generally demonstrates a dome or mushroom shape (Fig. 2).

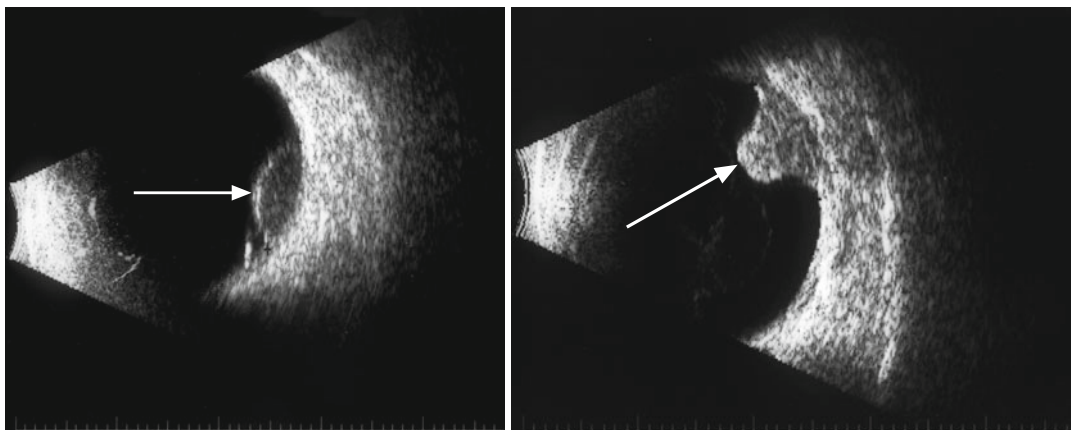

FIG. 2 *Left*: B-scan of dome-shaped choroidal melanoma (*arrow*). *Right*: B-scan of mushroom-shaped melanoma (*arrow*)

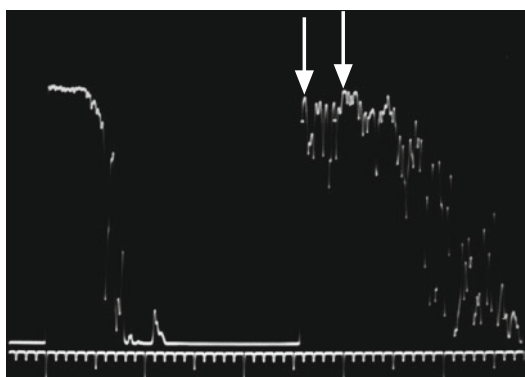

FIG. 3 A-scan of choroidal hemangioma. Tumor surface indicated by *first arrow* and sclera by *second arrow*

Choroidal hemangiomas are medium-to-high reflective with a regular internal structure and do not show spontaneous internal vascularity (Fig. 3).

Metastases to the choroid occur most frequently from primary tumors of the breast in women and the lung in men. Echography shows irregular internal structure with low and high spikes. Spontaneous internal vascularity is usually absent (Fig. 4).

Retinoblastomas are most often found in children at an average age of two but have been reported in adults [3]. They are generally calcified, which is readily detectable by echography (Fig. 5).

Subretinal hemorrhage is usually acute in onset and associated with choroidal neovascularization. Echography demonstrates low-to-medium internal reflectivity with regularity of the spikes due to the presence of liquid blood in an acute event versus

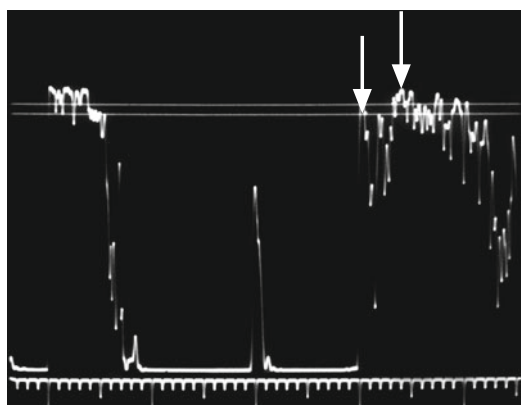

FIG. 4 A-scan of metastatic tumor of the choroid. Tumor surface indicated by *first arrow* and sclera by *second arrow*

irregularity in a more chronic process with gliotic changes in the subretinal space and choroid (Fig. 6).

Echography is an important tool in evaluation of the retina, which may be hidden by bleeding in the vitreous cavity. Vitreous hemorrhage occurs relatively frequently as a result of neovascularization and vitreoretinal traction in diabetes and other vasoocclusive disease, such as retinal vein occlusions. It can also occur in patients without underlying vascular disease as a result of traction on the retina in posterior vitreous detachment (PVD). Ultrasound is able to demonstrate an elevated retinal tear or focal retinal detachment that would otherwise go undetected and untreated with the possibility of evolution into a significant retinal detachment.

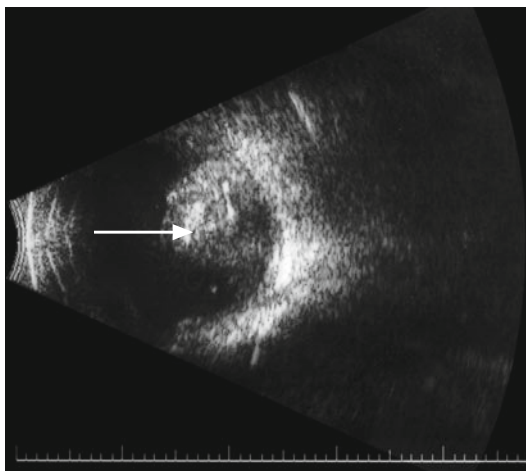

FIG. 5 B-scan of calcium clumps within retinoblastoma (arrow)

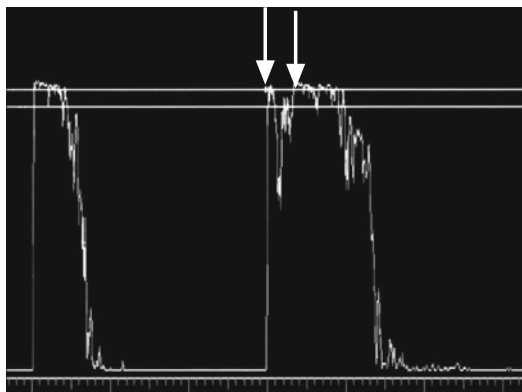

FIG. 6 A-scan of disciform scar (vertical arrows)

# Case Study 7

## Posterior Vitreous Detachment and Retinal Tear

NR is a 52-year-old moderately myopic man who noted the onset of flashes of light several weeks prior to presentation at his ophthalmologist's office. He experienced numerous little black floaters and clouding of his vision in the left eye on the morning of the consultation. Examination found vision 20/20 OD and 20/100 OS. Fundus examination was normal in the right eye, and no fundus detail could be observed in the left because of a moderately dense vitreous hemorrhage. The patient was advised to stop taking aspirin products, minimize physical activity, and return for follow-up in 2 weeks. However, he was very bothered by the lack of vision in his left eye and sought a second opinion from a retinal specialist.

B-scan demonstrated a moderately dense vitreous hemorrhage and a total PVD with a focal area of vitreoretinal traction inferio-temporally (Fig. 1). The diagnosis of a flap tear with traction was made, and the patient was instructed to elevate his head at night and to return the next day for reexamination. The plan was to treat the tear with laser as soon as the blood cleared enough to allow visualization or plan vitrectomy with endolaser if the blood remained and the retina showed evidence of detaching. By the third day, the blood had settled enough to allow placement of laser spots around the tear, and the retina remained attached.

Detachment of the vitreous occurs commonly in individuals past the age of 40, and 6–15 % of patients with symptoms of flashes and floaters

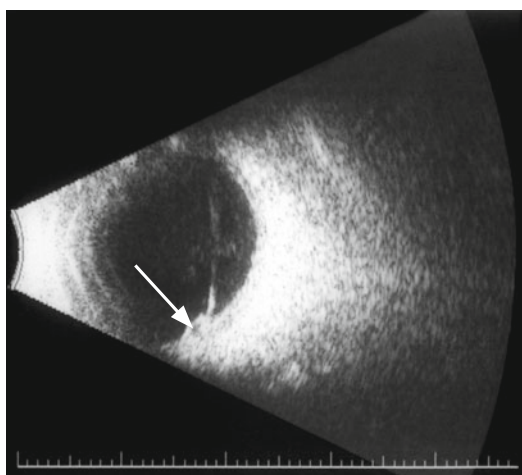

FIG. 1 B-scan of vitreoretinal traction (*arrow*)

with a PVD will experience a retinal tear as part of this process [4]. The average practitioner will usually see at least one patient a day with a PVD. These individuals should be examined with indirect ophthalmoscopy and scleral depression and then followed up within a few weeks. They can be informed that the floater will become less noticeable over time.

A number of people experience only syneresis of the vitreous gel resulting in one or more floaters without a detachment of the vitreous. They sometimes present with complaints of a floater that can be quite concerning to them. Demonstration of the opacity on B-scan and the explanation that it is nonthreatening to the eye can be reassuring to the patient.

---

This chapter contains video segments that can be found by accessing the following link: <http://www.springerimages.com/videos/978-1-4614-7081-6>.



# Case Study 8

## Vitreous Syneresis

BG is a 34-year-old man who noted a “shape like a half-circle” in his vision that bothered him constantly. He related this symptom to his primary care doctor who ordered an MRI scan to eliminate intracranial pathology. The scan was normal, and the patient was referred to an ophthalmologist. Examination was unremarkable with visual acuity in both eyes of 20/20 and a normal fundus examination. A posterior vitreous detachment was not detected. B-scan demonstrated a small moderately reflective mobile surface in the vitreous that was consistent with condensation and syneresis (Fig. 1). This was demonstrated to the patient, and he was given a copy of a photo for his records. He expressed great relief that “there was nothing seriously wrong with the vision” and soon stopped obsessing about the floater.

Some patients can develop a retinal detachment with no or minimal symptoms of a PVD. They may describe a “curved surface or shape” in the peripheral visual field of one eye. If it is a very shallow detachment, ophthalmoscopic examination may not detect it, whereas B-scan is a very sensitive tool

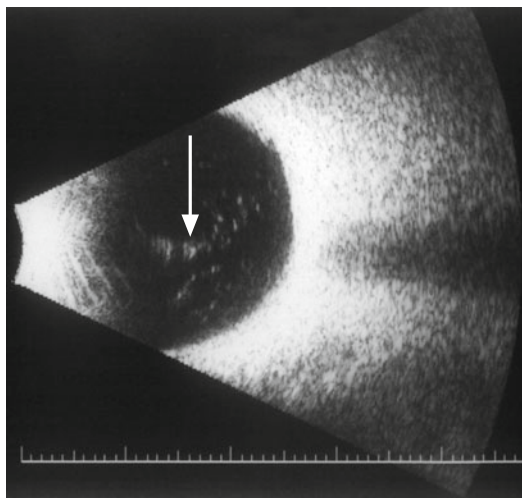

FIG. 1 B-scan of vitreous condensation and syneresis (*small arrow*)

with a high sensitivity level to even a slight separation of the retina from the underlying retinal pigment epithelium.



# Case Study 9

## Shallow Retinal Detachment

AH is a 57-year-old Indian woman who presented to an oculoplastic specialist with the complaints of intermittent pain around her left eye. She also mentioned a “curved reflection” noticed intermittently in her upper outer quadrant of vision. Ocular examination including fundus inspection was described as normal. A CT scan was read as normal, and she was referred for echography to eliminate myositis or other orbital inflammatory processes.

Orbital A-scan showed only a few low ethmoid sinus signals felt to be most consistent with mild mucous membrane swelling. B-scan detected a shallow inferior nasal retinal detachment (Fig. 1), and she was referred to the retina service for management.

Pain in or around the eyes is one of the most common patient complaints in any ophthalmologic or optometric practice. This symptom is often hard to characterize even after a detailed history is taken and a careful examination is performed. This is especially true if the symptoms are intermittent and not present at the time of the consultation. The practitioner must decide how vigorously to pursue the diagnostic workup. Imaging studies, such as CT and MRI scans, are expensive and often require

the patient to take several hours out of a busy schedule to undergo the test. Echography provides a rapid and cost-effective method to efficiently screen for ocular and orbital causes of the pain. Such entities as scleritis, myositis, pseudotumor, subperiosteal abscess and hemorrhage, mucoceles, sinusitis, optic neuritis, orbital and lacrimal tumors, and dacryoadenitis are readily detectable by echography.

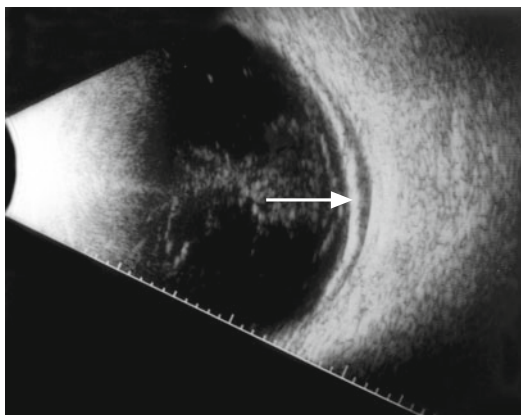

FIG. 1 B-scan of shallow retinal detachment (arrow)

# Case Study 10

## Dacryoadenitis

MB is a 25-year-old woman who complained of intermittent aching pain around her left eye over a period of several weeks. Examination was unremarkable with only slight tenderness to palpation of the left superior orbit. A CT scan had been ordered by her primary care doctor and was read as normal by the radiologist. A-scan was performed by the ophthalmologist and demonstrated thickening of the left lacrimal gland of 15.45 mm compared to a normal measurement of 13.2 mm for the right gland. Internal reflectivity was medium reflective compared to the higher reflectivity of the right lacrimal gland (Fig. 1). These findings were most consistent with a low-grade dacryoadenitis, and she was given a 2-week course of oral antibiotics with resolution of her symptoms. Remeasurement by A-scan showed reduction in size of the gland to 14.3 mm.

Echography is very useful in the evaluation of the optic nerve. The blurred optic disc is encountered relatively commonly in the course of general ophthalmologic or optometric practice. Many normal discs are somewhat irregular in appearance with blurred margins, and this can cause concern for the practitioner about a possible intracranial process, especially in the setting of a patient complaining of headaches. Brain tumors are estimated to occur in a very small percentage of patients, about 1 in 10,000 [5]. However, in a litigious society such as the USA, many of these individuals are referred for neuroimaging, which usually turns out to be normal. The wasted time and money spent in such defensive medicine is considerable and adds to the increasing health-care portion of the national budget.

The ability of A-scan to quantitate the optic nerve thickness is quite helpful in the evaluation of papilledema. It can assist in answering the question of whether an engorged optic nerve head is due

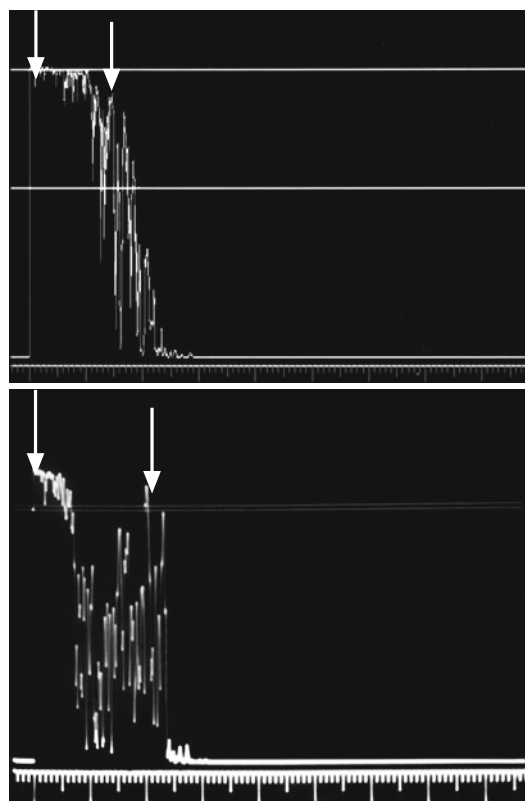

FIG. 1 *Top*: A-scan of right lacrimal gland (vertical arrows define the anterior and posterior surface of the gland). *Bottom*: A-scan of left lacrimal gland (arrows)

to increased fluid in the nerve sheath, as occurs in pseudotumor cerebri, or the result of solid thickening as seen in glioma, meningioma, or cellular infiltration of the nerve sheaths. B-scan gives a very accurate morphological view of the optic nerve head. It is extremely sensitive to calcium deposits such as optic disc drusen.

# Case Study 11

## Optic Nerve Drusen

CJ is a 27-year-old woman who had a long history of migraine-like headaches and had noticed an increase in severity and frequency over the past few months. She was seen by her primary care doctor and told, “everything was normal except for mild hypertension.” A low dose of hydrochlorothiazide was started, and she was advised to see her eye doctor to eliminate an ocular cause for her symptoms.

An optometrist examined her eyes and documented 20/20 uncorrected vision in both eyes and intraocular pressure of 16 mm in each eye. Pupil reactions were normal with no afferent pupil defect, and confrontation visual fields were full. Slit-lamp examination was unremarkable, but the fundus examination documented some irregularity of the optic nerve heads, especially on the right. No spontaneous venous pulsations were appreciated. Humphrey visual field testing was normal except for possible mild enlargement of the blind spots bilaterally. These findings were discussed with the patient, and it was suggested that she undergo further workup.

She was referred to a neurologist for an examination followed by an MRI scan. This showed one or two nonspecific white spots in the paraventricular area but no evidence of a mass lesion. It was assumed that she probably had pseudotumor cerebri and a lumbar puncture (LP) was performed. The opening pressure was borderline, so she was started on Diamox. She had a severe post-LP headache for several days afterwards but did experience some relief from her usual headaches with the Diamox.

She noted increasing side effects from this medication over the next several months.

The nausea and paresthesias became intolerable, and she finally stopped the medication. She asked for a second opinion and was referred to a neuro-ophthalmologist. He reviewed the history, examined the optic nerves with ophthalmoscopy, and carefully evaluated the MRI scan. He questioned the diagnosis of pseudotumor cerebri and referred her for diagnostic echography.

A-scan measured the optic nerves to be in a normal range with 2.47 mm OD and 2.5 mm OS (Fig. 1). B-scan showed mild elevation of both discs with small buried calcified drusen bilaterally (Fig. 2). The neuro-ophthalmologist reassured her that she probably had pseudopapilledema and could safely stop taking carbonic anhydrase inhibitors with an annual follow-up examination unless her headaches worsened or new symptoms, such as diplopia, appeared.

Buried optic disc drusen present with disc or peripapillary nerve fiber layer hemorrhage in 2–10 % of cases [6]. Four types of retinal hemorrhages have been described: (1) splinter nerve fiber layer hemorrhages at the disc, (2) hemorrhages of the optic nerve head extending into the vitreous, (3) deep papillary hemorrhages, and (4) deep peripapillary hemorrhages with or without extension into the macula. Tiny calcifications are easily missed on radiologic studies. Echography is more sensitive than routine CT scans in the presence of faint calcium deposition such as with small buried drusen.

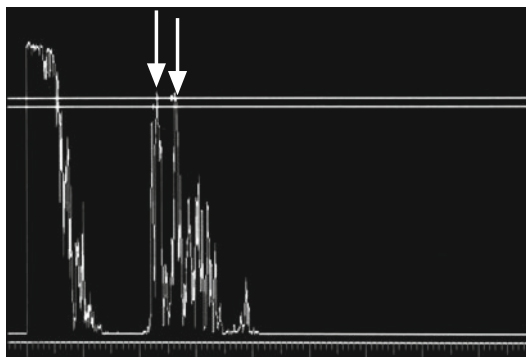

FIG. 1 A-scan of optic nerve sheaths (*vertical arrows*)

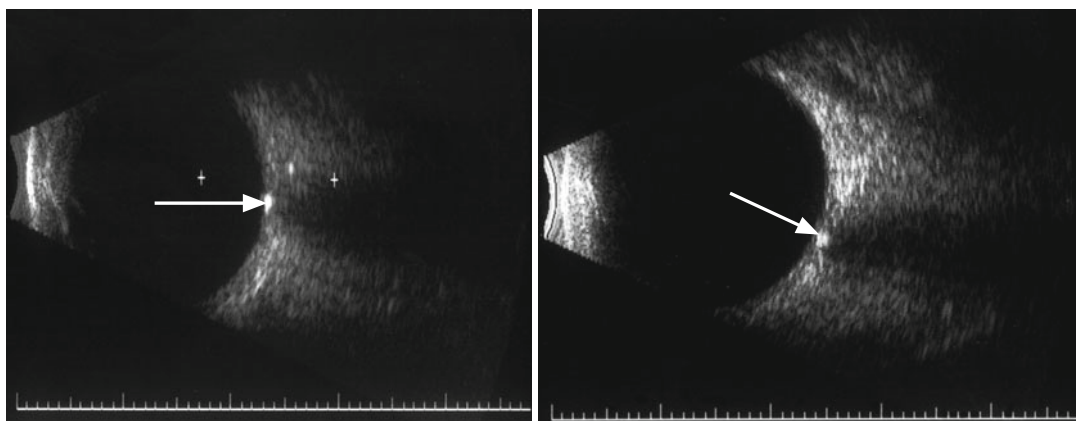

FIG. 2 *Left*: B-scan of calcified optic disc drusen in the right eye (*arrow*). *Right*: the left eye (*arrow*)

# Case Study 12

## Optic Nerve Druse and Disc Hemorrhage

SF is a 42-year-old woman who was noted on a routine eye examination to have peripapillary hemorrhage just inferior to her left optic disc. Visual field testing showed a focal arcuate defect superior to the blind spot. A fluorescein angiogram did not reveal any subretinal neovascularization.

B-scan demonstrated a tiny druse buried in the optic nerve head (Fig. 1) that was assumed to be the source of the hemorrhage, and the patient was told to follow up in 4 months unless any symptoms of visual loss or distortion occurred.

Echo spikes from calcium within the nerve substance, such as with calcified drusen, stand out in contrast to the relatively lower reflective nerve parenchyma. The same explanation applies to high reflective material within the optic nerve vasculature as sometimes found in central retinal artery emboli. Sergott and colleagues [7] reported that 31 % of patients with central retinal artery occlusions were found to have embolic material posterior

to the lamina cribrosa on B-scan evaluation with a color Doppler unit. These can also be demonstrated on a standard grayscale B-scan unit.

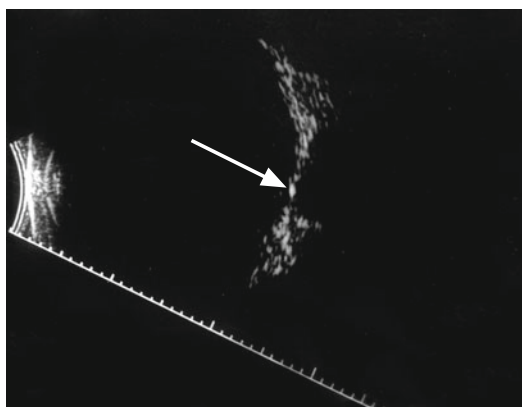

FIG. 1 B-scan of tiny buried druse (arrow)

# Case Study 13

## Central Retinal Artery Embolus

CL is a 70-year-old man who presented with the history of marked reduction of vision in his left eye several days ago. Examination found vision 20/30 OD and OS of hand motions at 1 m. He had a 3+ afferent papillary defect in this eye. Slit-lamp examination was normal, and fundus examination found some narrowing of the retinal arterioles and a faint reddish appearance to the central macula. It was assumed that a vascular event had occurred and a workup was done including erythrocyte sedimentation rate, C-reactive protein, complete blood count (CBC) with platelet level, antiphospholipid antibodies, plasma homocysteine, and a carotid duplex scan. These tests were unremarkable except for 50 % stenosis of both carotid arteries.

He was referred for orbital color Doppler testing. The grayscale B-scan part of the study showed a small high reflective signal in the optic nerve posterior to the lamina cribrosa in the area of the central retinal artery (Fig. 1). This was consistent with embolic material within the artery most likely originating from an atheromatous plaque in the carotid artery, but a cardiac source could not be ruled out, so an echocardiogram was performed and interpreted as normal. A carotid angiogram confirmed an ulcerated atheroma from which the embolus had most likely come. The patient was given the option of medical antiplatelet therapy with aspirin or a surgical endarterectomy.

The sensitivity of echography in detecting intraocular calcification with optic nerve drusen is equally important in the evaluation of leukocoria to

eliminate retinoblastoma. The detection of a mass in a small child has ominous implications regarding morbidity and mortality. There is a long differential diagnosis for leukocoria, but the presence of calcium in a mass found within a child's eye is almost pathognomonic for retinoblastoma. However, according to Bullock et al. [8] it is absent in about 10 % of retinoblastomas, so any intraocular mass in a child must be viewed with suspicion. CT scans accurately detect calcium when it is present in a moderate amount but can miss it when only small scattered deposits are present within the tumor. Wilson states, "more than one imaging modality should be used in the evaluation of suspected retinoblastoma, as calcification may be absent on the computed tomography but present on B-mode ultrasound" [9]. MRI scans are not able to detect calcium in these tumors.

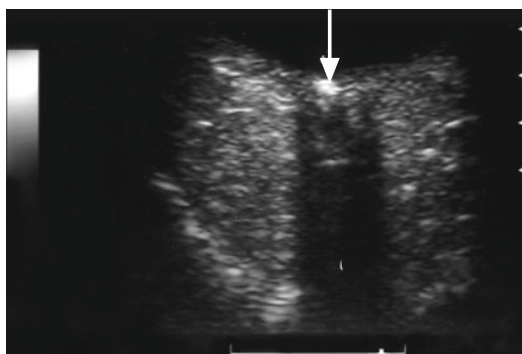

FIG. 1 B-scan of embolic material in central retinal artery (arrow) (Photo courtesy of Dr. Robert Sergott)

# Case Study 14

## Retinoblastoma with Fine Calcification

TM is a 2-year-old child who was noted by his parents to have a “wandering” left eye that worsened over several months. They consulted with an ophthalmologist who documented an esotropia of 30 prism diopters and found leukocoria on testing the left red reflex. She noted a whitish pink nasal intraocular mass on fundus examination. She suspected a retinoblastoma and obtained a CT scan for confirmation. No calcium was detected on the scan (Fig. 1), so she referred the child for echography.

B-scan demonstrated a subretinal mass in the nasal fundus that measured 4.6 mm thick by 8 mm by 7 mm in basal dimensions (Fig. 2). Multiple tiny high reflective signals were seen within the lesion consistent with fine calcification. The diagnosis of retinoblastoma was established, and the child was referred to an oncologist for further workup and treatment.

Some pediatric ophthalmologists are now referring children suspected of having retinoblastoma directly for echography and bypassing CT. The optic nerve and brain are then imaged by MRI to rule out intracranial extension of the lesion [10].

Echography is an excellent screening tool in the office for orbital problems such as proptosis. The most common cause of both bilateral and unilateral proptosis is Graves’ disease, and echography is a very sensitive and specific modality to evaluate the extraocular muscles. B-scan can demonstrate qualitative muscle enlargement although not to the degree achievable on CT and MRI scans. A-scan adds a quantitative dimension by providing a means to accurately measure muscle thickness. In addition, the analysis of the A-scan spikes within the muscle gives

tissue signatures that are characteristic for Graves’ as contrasted to other causes of muscle thickening, such as myositis.

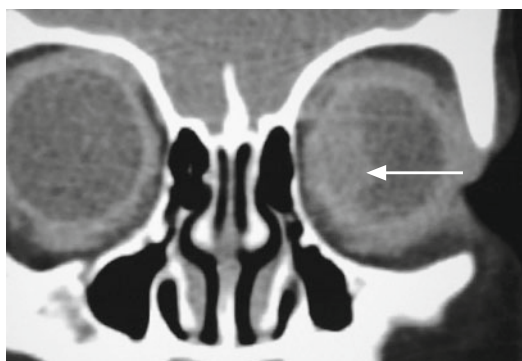

FIG. 1 Computed tomography scan of retinoblastoma (arrow)

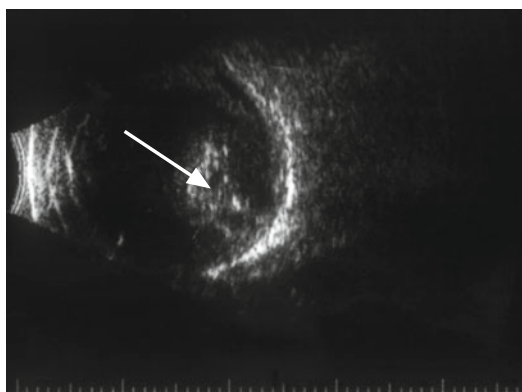

FIG. 2 B-scan of retinoblastoma (arrow)



# Case Study 15

## Extraocular Muscles in Graves' Disease

JC is a 32-year-old woman who noted increasing prominence of her right eye over several months. She presented to her primary care doctor, who ordered thyroid tests (TSH and T4) that were normal. He then ordered a CT scan that was interpreted as normal by the radiologist with no mass lesions detected and extraocular muscle thickness "within normal limits." She was referred to an ophthalmologist who documented possible lid lag on the right side and exophthalmometry readings of 19 mm OD and 16 mm OS. She was referred for echography. A-scan revealed several muscles in both orbits that were greater than upper limits of normal for muscle thickness. The internal reflectivity pattern of these muscles was heterogeneous and consistent with Graves' disease (Fig. 1). Thyroid antibody testing was performed and was moderately positive. She was instructed about her disease and how to manage any symptoms that may occur, such as puffy lids and dry, scratchy eyes. She was scheduled for a follow-up examination in 6 months and warned about symptoms of optic nerve compression and was specifically told to check her color sensitivity to a red object at home.

The extraocular muscles may also be thickened in cases of orbital myositis, but the A-scan is quite helpful in viewing the internal structure, which can clarify the differential diagnosis of the enlarged muscle. This capability of internal analysis is especially valuable in cases where the muscle is not abnormally enlarged.

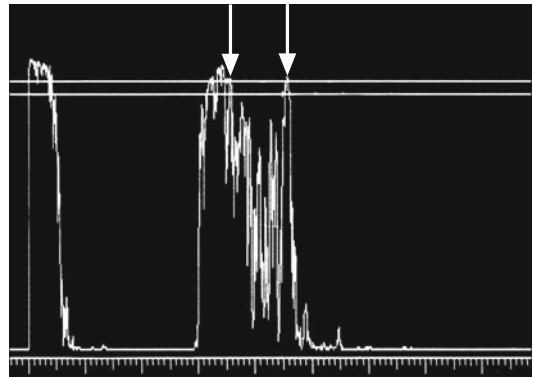

FIG. 1 A-scan of extraocular muscle involved by Graves' disease (vertical arrows)



# Case Study 16

## Orbital Myositis

CJ is a 26-year-old man who noted the rapid onset of painful swelling of his right upper and lower eyelids. He was seen at the emergency room and a CT scan was felt to be consistent with mild sinusitis and a preseptal cellulitis, and he was given intravenous (IV) antibiotics and sent home on an oral agent. His symptoms improved over several days, but then similar symptoms occurred in his left eye. He was seen again at the emergency room, and the ophthalmologist on call was asked to come in.

Examination showed slight left upper lid swelling and two prism diopters of left esotropia with some pain on abduction. The CT scan was reviewed, and the extraocular muscles appeared subjectively normal in thickness. Echography was later performed and the A-scan measured mildly increased muscle thickness, and the left lateral rectus was low to medium and regular reflective compared to the higher and more irregular reflectivity of the right lateral rectus. This was interpreted as being consistent with inflammatory infiltration (Fig. 1). The patient was started on indomethacin with resolution of his symptoms over the next several weeks.

Orbital tumors usually present with proptosis and/or globe displacement in the vertical plane. Also, the presence of choroidal or retinal folds is sometimes associated with a retrobulbar mass although they are often idiopathic and these patients can be spared unnecessary CT or MRI scanning by a brief screening ultrasound examination in the office.

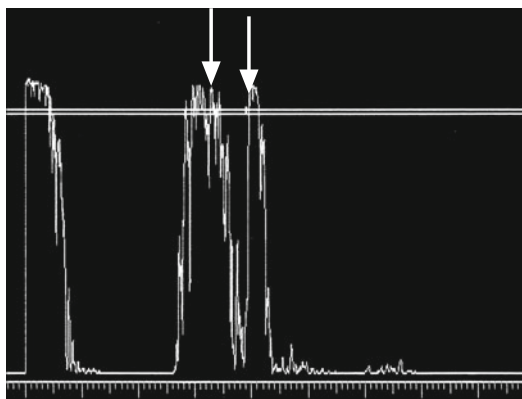

FIG. 1 A-scan of extraocular muscle involved by myositis (vertical arrows)

# Case Study 17

## Idiopathic Choroidal Folds

PR is a 26-year-old man who noted some blurring of the vision in his right eye and scheduled an evaluation by his optometrist. Examination found vision 20/25 OD and 20/15 OS. There was mild distortion of the vision in the OD to Amsler grid testing. The slit-lamp examination was unremarkable, but the fundus examination showed moderate choroidal folds in the right eye. An orbital tumor was suspected, and the patient underwent CT scanning that did not demonstrate a mass and was reported as normal. The patient sought a second opinion from the oculoplastic service at the university medical center.

Ultrasound was performed, and no orbital mass was detected by either A- or B-scan. However, there was some subtle flattening of the globe consistent with idiopathic choroidal folds (Fig. 1).

However, choroidal folds can be the result of compression of the posterior wall of the globe by an orbital mass. Such lesions can be detected and characterized at the time of the initial examination with timely referral of the patient for

directed follow-up studies and optimal management by a specialist.

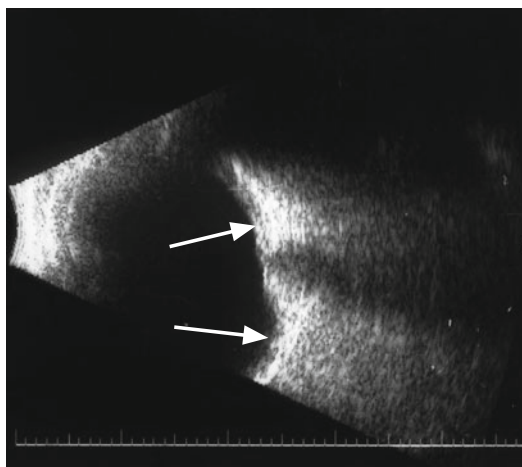

FIG. 1 B-scan of flattening of posterior globe wall (arrows)

# Case Study 18

## Choroidal Folds and Orbital Lymphoma

CC is a 34-year-old man who presented to his ophthalmologist with the complaint of “a little distortion of the vision in the right eye.” Examination found best corrected vision 20/20–2 OD and 20/20 OS. No afferent pupil defect was noted, and the eye appeared normal except for the presence of moderate choroidal folds. Exophthalmometry was not performed. B-scan was performed, and a low reflective retrobulbar lesion was immediately detected (Fig. 1). The differential diagnosis included a cystic lesion, but lymphoma could not be ruled out. The patient was referred to an orbital surgeon who performed a biopsy with a pathological diagnosis of lymphoma.

The ability of A-scan to display internal structure of orbital tumors is very helpful in the differential diagnosis of such lesions. The most common primary tumor of the orbit in adults is the cavernous hemangioma, and the A-scan pattern is almost pathognomonic.

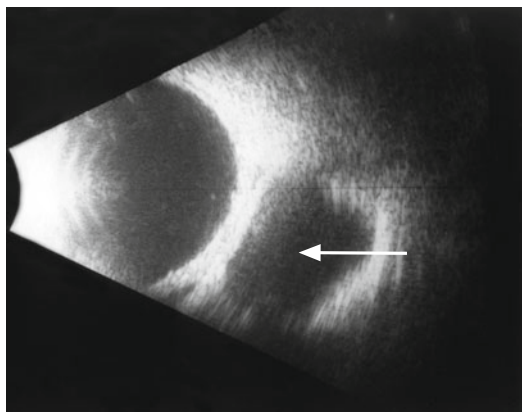

FIG. 1 B-scan of orbital mass (arrow)

# Case Study 19

## Cavernous Hemangioma

RJ is a 56-year-old woman who was told by her daughter that her right eye “looked bigger than her left.” She consulted her primary care doctor who told her she probably had Graves’ disease because of a history of thyroid problems, including treatment for hyperthyroidism with radioactive iodine 131 a number of years ago. An ophthalmologist was consulted who performed an examination and confirmed the presence of 5 mm of proptosis in her right eye. The remainder of the examination was normal including visual acuity in both eyes of 20/20.

B-scan showed an oval encapsulated intraconal mass of over 20 mm in diameter. A-scan demon-

strated high internal reflectivity in the anterior part of the lesion with a progressive decrease in spike height towards its posterior aspect (Fig. 1). No spontaneous vascularity was noted, and the tumor decreased in size about 20 % when moderately firm pressure was applied with the ultrasound probe against the globe. These findings were highly consistent with a cavernous hemangioma, and subsequent surgical excision confirmed this diagnosis.

Lacrimal gland enlargement by inflammatory or neoplastic involvement is a relatively common cause of temporal lid swelling in mild cases with inferior displacement of the globe in moderate-to-severe involvement of the gland.

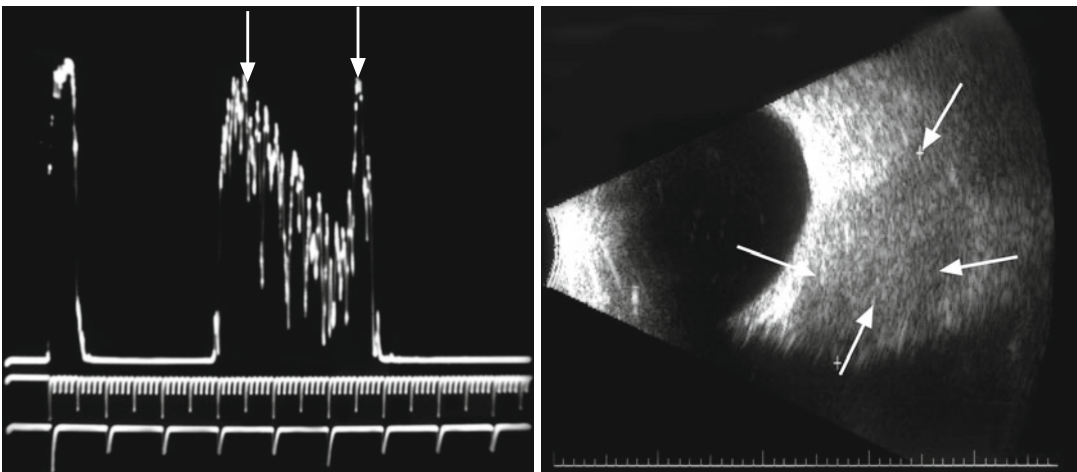

FIG. 1 *Left: A-scan of cavernous hemangioma (vertical arrows). Right: B-scan of the same lesion (arrows)*

# Case Study 20

## Pleomorphic Adenoma of Lacrimal Gland

KR is a 28-year-old man who noted some fullness in the outer part of his left upper lid. He thought he could feel some firmness and mild tenderness just below the upper outer rim of the orbital bone. Examination by his ophthalmologist confirmed these findings with inferior displacement of the globe by 2 mm. Echography was performed in the office and showed enlargement of the left lacrimal gland to 18.5 mm and high internal reflectivity, which became lower as the spikes traveled across the gland (Fig. 1). This was suspicious for a benign mixed cell tumor, and he was referred for CT scanning and then to an orbit surgeon for an en bloc excision of the lacrimal gland.

Anterior orbital lesions can involve the eyelids with resultant swelling. Echography is a very useful office test to quickly screen for such lesions with some posterior extension back into the orbit. A relatively common tumor in children with such presentation is the infantile or capillary hemangioma.

This can grow rapidly with a doubling time of weeks and must be differentiated from more serious tumors such as rhabdomyosarcoma.

FIG. 1 A-scan of pleomorphic adenoma of the lacrimal gland (vertical arrows)

# Part I

## Indications for Ophthalmic Ultrasound

### Who Really Needs Ultrasound?

There are numerous clinical applications of ocular ultrasound. However, many clinicians complete their training with minimal exposure to echography beyond that for biometry and do not appreciate the value of this technology in their practices. The occasional patient in the general eye practice who is perceived to need an imaging study is referred for computerized tomography (CT) or magnetic resonance imaging (MRI) scanning, which are readily accessible in developed countries. The potpourri of diagnostic imaging modalities with insurance coverage is potentially subject to overuse. It is tempting to order MRI scans for headaches, CT scans for pains around the eye, and carotid Doppler duplex scanning for vision disturbances. In many cases, a careful history and physical examination combined with the use of ultrasound can correctly diagnose the problem without the need for more expensive studies.

The general ophthalmologist sees patients on a daily basis who have symptoms related to the eyes or paraocular structures that can be clarified by the use of ultrasound. Common complaints encountered in the clinic include pain in and around the eye; double vision; various forms of flashes, floaters, and geometric shapes such as curves, shadows, and scotomata; bulging eyes; and lumps and bumps around the eyes. Also, ocular examination may reveal problems of which the patient may not be aware, such as iris and posterior segment lesions, elevated optic nerve heads, proptosis, and subtle ptosis.

This book utilizes both B and A-scan images. Most practitioners are familiar with the B-scan which is basically an acoustic section through the eye. The A-scan is based on the same principles of sound reflection as the B-scan but displays the image as a series of vertical

lines which can add significant diagnostic information in the evaluation of ocular and orbital pathological conditions. The following are A- and B-scan images of a normal eye (Fig. 1). The principles of these different modalities are discussed further in Part II.

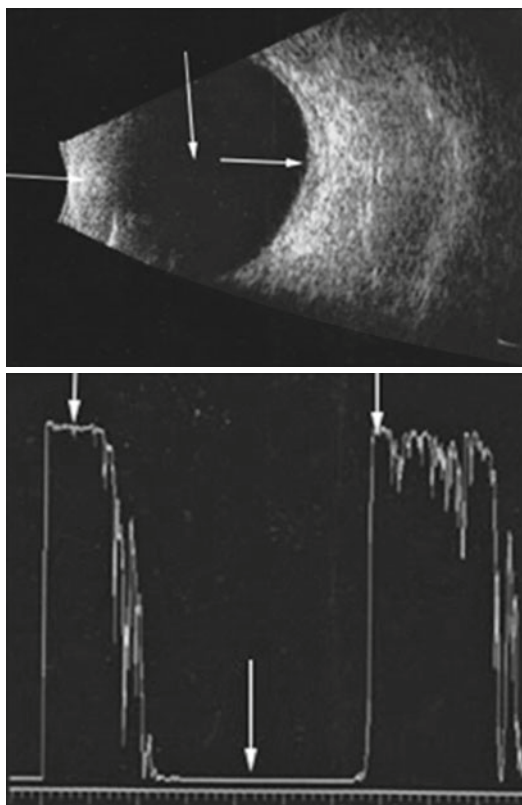

FIG. 1 *Top*: B-scan initial signal from probe (*first arrow*), vitreous cavity (*second arrow*), and retinochoroid layer (*third arrow*). *Bottom*: A-scan initial signal (*first arrow*), vitreous cavity (*second arrow*), and retinochoroid layer (*third arrow*)



# Case Study 21

## Infantile Hemangioma

SF is a 6-month-old girl who was noted by her parents to have a fullness of her left lower lid that increased when she was crying. This had become more prominent over a few weeks to the point that several relatives had commented on it. The pediatrician was consulted, and he ordered a CT scan that showed some nonspecific fullness of the lid but no distinct mass was seen. The child was referred to an ophthalmologist who performed an ultrasound.

A-scan showed a moderately soft lesion measuring 15.5 mm in anterior-to-posterior dimensions with irregular internal reflectivity (Fig. 1). An obstetrical acoustic Doppler unit with a small probe adapted for the orbit demonstrated rapid arterial blood flow within the more central part of the lesion. These findings were highly consistent with an infantile or capillary hemangioma, and she was referred to a pediatric ophthalmologist for steroid injection into the tumor.

Echography has the highest specificity of all the imaging studies for the diagnosis of infantile hemangioma. The irregular internal reflectivity on

A-scan is a result of the tissue architecture of these lesions with cellular areas (lower reflectivity) interspersed with vascular channels (Fig. 2). They typically demonstrate relatively high arterial blood flow on Doppler studies as opposed to the stagnant venous flow of the cavernous hemangiomas seen in older children and adults. They may be found in the posterior orbit but more commonly present as a “strawberry” lesion visible under the eyelid skin.

The preceding are examples of the value of ophthalmic echography in the clinical setting. The practitioner who invests the time and effort in learning this technique will realize an immediate benefit in daily clinical practice. This book will provide an in-depth view of this important modality.

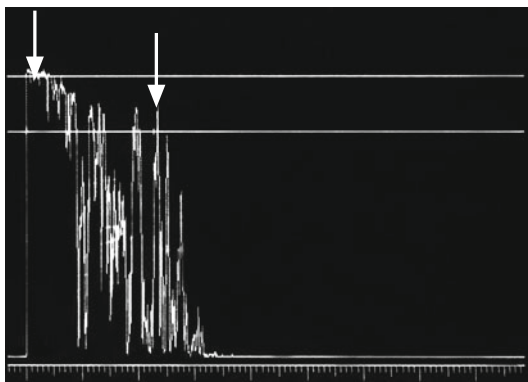

FIG.2I.1 A-scan of infantile hemangioma (vertical arrows)

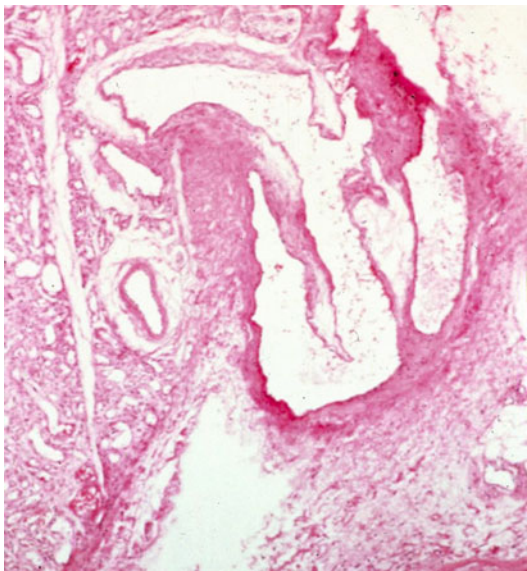

FIG.2I.2 Pathology slide of infantile hemangioma

# Part II

## Basic Principles

The fundamental physical principle underlying diagnostic ultrasound as used in a number of medical disciplines is the generation of sound waves at frequencies above the range of human hearing (greater than 20,000 Hz or 20 KHz) by the vibration of a thin crystal stimulated by pulses of electric current. The waves of sound then propagate through a medium and are reflected by tissue surfaces back to the resting crystal that is then made to vibrate, generating electrical impulses that are amplified and processed to show a pattern on an oscilloscope screen.

The following images were created in the 1970s using miles movie film and then condensed into a film of only a few minutes (Figs. 1 and 2). Pulsed sound is what is used in ophthalmology because the transducer not only sends out a pulse of focused sound, it also waits and listens for the returned echo signal, hence, the name pulser–receiver system. Each time the pulse of sound strikes an interface, some is reflected back to be displayed and some goes on to deeper tissues, but with slightly less energy. These reflections can also reverberate in between various structures and be changed by the surface shape and texture. The eye contains both flat sheetlike structures such as membranes as well as curved ones such as the cornea, lens, and the globe itself. Some tissues are smooth which will better reflect echoes than those with a rough texture, like pigment cells on an anterior lens capsule, for example.

The history of ultrasound in ophthalmology is a relatively recent one. The principles of ultrasound were understood in the late 1800s and were utilized

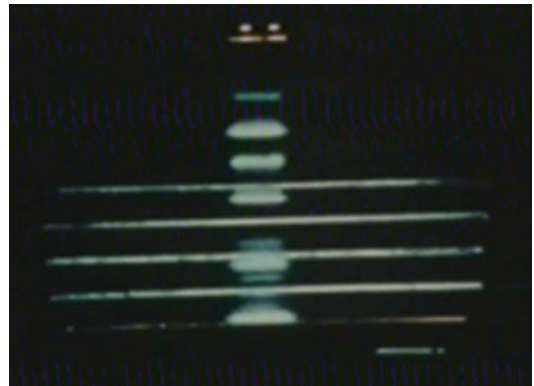

FIG. 1 A pulsed sound beam emitted from the transducer at the top is perpendicular to multiple interfaces. Echoes are reflected back in the same direction and are “heard” by the same transducer

FIG. 2 The sound beam is oblique to multiple interfaces. Echoes are produced but not heard by the transducer and are therefore not seen on display

This part contains video segments that can be found by accessing the following link: <http://www.springerimages.com/videos/978-1-4614-7081-6>.

to develop sonar for submarine warfare in World Wars I and II. During this time, industry adapted the technology for the detection of flaws in materi-



als. The first paper describing the ocular use of the “reflectoscope” by Mundt and Hughes appeared in the ophthalmic literature in 1956 [11]. They basically described the use of the A-scan to image various ocular structures and abnormalities. An adaptation of the instrument was also used about this time to image gallstones in a patient with cholelithiasis.

Diagnostic echography now has widespread application in medicine, mainly in the specialties of obstetrics and gynecology, cardiovascular disease, peripheral vascular disease, gastroenterology, neurology, and urology. The frequencies used for non-ophthalmic organ systems usually are in the range of 3–5 MHz to allow deep penetration into such areas of the body as the abdomen. Higher frequencies than this provide better resolution but poor penetration into the depths required for the examination of most organ systems. The resolution possible in the examination of the eye is much higher than in other parts of the body. The globe is mostly a fluid-filled structure that is ideal for the propagation of ultrasound. The 8–10-MHz frequencies used mostly for the examination of the posterior segment resolves structures as small as 0.10 mm. The 50-MHz ultrasound biomicroscope (UBM) probe used for anterior segment scans enables resolution on the micron scale (less than 40  $\mu\text{m}$ ). Such imaging capability allows the diagnosis of lesions on almost a histopathologic level and is reflected in the 99.7 % diagnostic accuracy for choroidal melanoma as reported in the Collaborative Ocular Melanoma Study (COMS).

Ophthalmic echography has advantages over other imaging techniques in the clinical practice of ophthalmology. An instrument that is readily available, portable, and cost-effective and provides rapid and accurate diagnosis of intraocular and orbital pathology can be an invaluable aid to the practicing clinician.

The diagnostic A-scan probe (Fig. 3) has a wafer-thin ceramic crystal near the tip that is stimulated by bursts of electric current to vibrate at a frequency of 8 MHz (eight million cycles per second). The crystal converts this electrical energy into sound energy, and then the same crystal receives the reflected sound waves. Its mechanical vibrations are converted to an electric current. This is called the piezoelectric effect, where the same crystal acts as sender and receiver of sound. The transducer



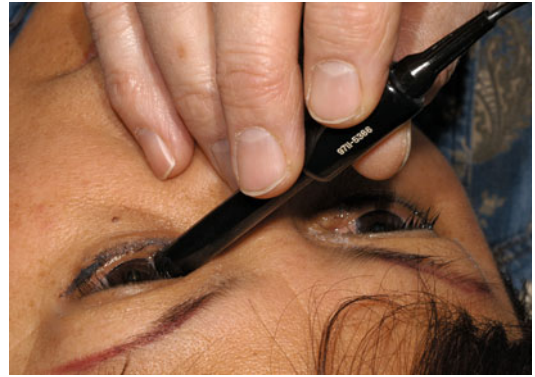

FIG. 3 A-scan probe



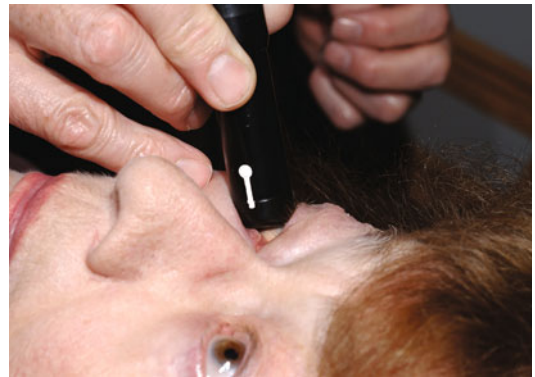

FIG. 4 B-scan probe

transmits sound waves for about 4 % of the time. Its vibrations are then damped, and it receives the reflected sound waves for the remaining 96 % of the time. The returning sound wave is amplified and displayed on a screen as vertical lines of various heights. The amplitude of each spike is related to the strength of the reflection from tissue interfaces from which it is reflected.

The B-scan probe (Fig. 4) uses a transducer similar to that of an A probe, but it sweeps back and forth at a rate of 10–25 oscillations per second. It generates sound waves at a frequency of from 10 to 20 MHz (10–20 million cycles per second). The returning echoes are processed to display bright dots on a screen which are combined to generate an image. This generates a series of echoes that are processed like pixels on a computer screen to generate an image. The brightness of the image is correlated to the strength of the sound reflection corresponding to the height of the vertical spike

on the A-scan image. Current generation B-scan probes are sealed and oil filled, unlike previous versions that had to be injected with distilled water before each use.

Most ophthalmologic ultrasound units are sold primarily for the B-scan capability. Practitioners are generally most comfortable with B-scan images because of the recognizable topography displayed on the screen, as opposed to the unfamiliar vertical spikes of the A-scan. This is especially true for a generation familiar with the imaging capabilities of CT and MRI scans. These modalities “cut” radiologic sections through structures, and the medically trained mind is comfortable mentally reconstructing the entire lesion from a compilation of these slices. Three-dimensional (3D) imaging is evolving that does such reconstruction with computer graphics, but most CT scans are currently displayed as a series of tissue slices. The ultrasound B-scan is based on the same principle of image processing, although by acoustic instead of radiologic sectioning. An A-scan acts more like penetrating tissue with a needle to take a “core” sample for biopsy versus “slicing” sections of the tissue with the B-scan.

An example of the A- versus B-scan dichotomy is the familiar mushroom shape of a choroidal melanoma as it breaks through Bruch’s membrane that is immediately evident to the untrained eye on the B-scan but displays only a series of vertical internal spikes on the A-scan (Fig. 5). However, the diagnostic information contained in all of those “dancing” lines on the A-scan is the major reason for the 99.7 % accuracy of the diagnosis of melanomas reported in the recently completed COMS study.

Karl Ossoinig pioneered the concept of standardized echography and much of his work concentrated on the A-scan. His criteria for the characterization of numerous intraocular and orbital lesions are based on the use of a standardized A-scan technique, including an S-shaped amplifier in the unit that combines features of linear and logarithmic amplifiers. An examiner cannot take the criteria he developed and use them successfully to diagnose pathology unless an A-scan is used based on these principles. There are several units produced that utilize separate A- and B-scan probes that can be reliably used to evaluate lesions based on the criteria of Ossoinig. Several companies produce excellent ophthalmic ultrasound units that are modular in

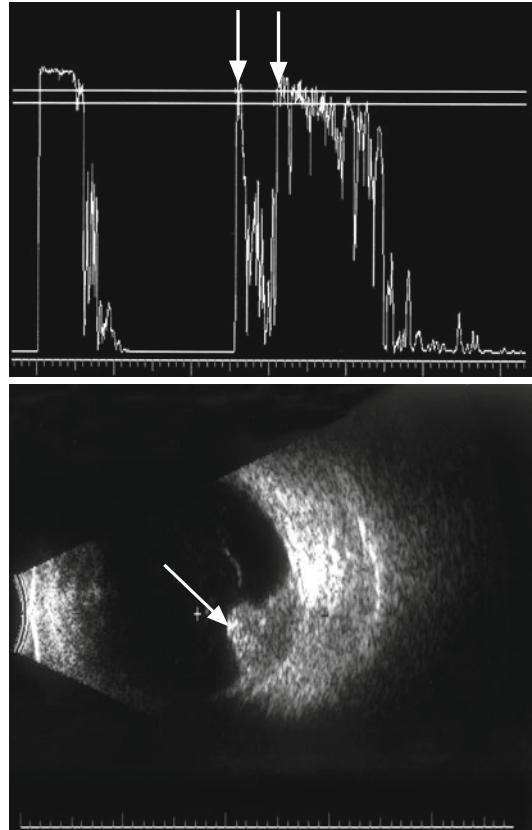

FIG. 5 *Top*: A-scan of malignant melanoma of the choroid (arrows). *Bottom*: B-scan of the tumor (arrow)

design with the option to add features to the basic unit as need and budgets allow. It is highly advantageous to have separate diagnostic A- and B-scan probes with individual signal processors.

The A-scan displays the reflected signals as vertical lines. It is like freezing the B-scan transducer so it does not oscillate and recoding the signals from that point as a line instead of a grayscale dot. The height of the vertical line is a function of the reflectivity of the interface as is the brightness of the B-scan dot. The physical basis for the intensity of the reflected signal is impedance. The equation  $Z$  (impedance) = sound velocity ( $v$ )  $\times$  tissue density ( $d$ ) describes the physical basis for ultrasound reflection from the interface between tissues. The greater the difference in impedance between two different media, the higher the A-scan spike or the brighter the B-scan dot. The result of this principle is that there is greater reflection of sound waves when they are travelling through tissue at a

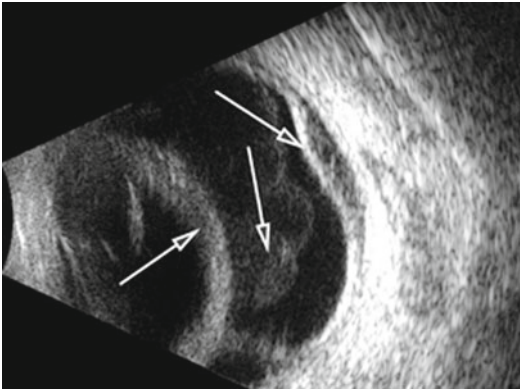

FIG. 6 Choroidal detachment (*first arrow*), vitreous hemorrhage (*second arrow*), and subretinal exudates (*third arrow*)

specific velocity and then spread through a different tissue at a different velocity unique to that tissue. This change in velocity results in sound reflection from the interface between the two tissues; the greater the change in velocity, the stronger the reflection. Figure 6 illustrates various degrees of B-scan brightness as the sound beam is reflected from different tissue interfaces.

The interface between the vitreous (sound velocity 1,532 m/s) and a densely cellular tumor, such as malignant melanoma (1,550 m/s), with a relatively smooth surface results in strong sound reflection. When the sound beam is directed perpendicular to the tumor, it is reflected back directly into the probe. A large percentage of the returning sound energy is then amplified to give a steeply rising echo spike. When the beam is angled more obliquely to the surface, some energy is lost due to reflection away from the probe, and the echo spikes are lower in amplitude and less steeply rising (Fig. 7). This effect is based on Snell's law of reflection, which he derived for light rays but is equally applicable to sound. His equation stating that the angle of incidence equals the angle of reflection gives the result of maximal reflection from the surface reflecting the wave. The oblique sound beam direction results in an erroneous characterization of the internal reflectivity pattern.

It is common for ophthalmic ultrasound equipment to have a vector A-scan superimposed on the screen with the B-scan image. The same probe is utilized for both and the signal is processed by the same unit to display the B-scan in the center of the

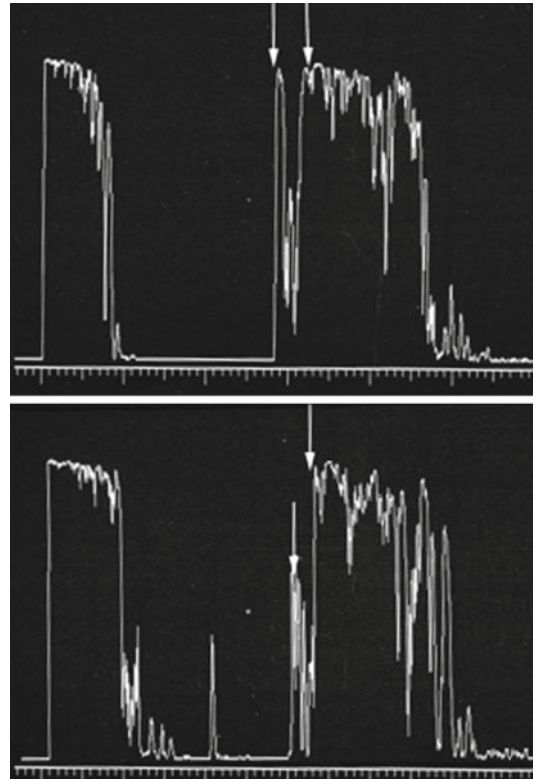

FIG. 7 *Top*: sound beam perpendicular to tumor surface (*first arrow*). *Bottom*: sound beam oblique to same tumor surface (*first arrow*) and sclera (*second arrow*)

screen and a small A-scan tracing at the bottom. The A-scan tracing is derived from the B-scan vector envelope and is not a stand-alone signal. A vector (line) can be displayed to cut through a given section of the B-scan image and the corresponding A-scan display can theoretically be analyzed for internal frequency characteristics. This seems advantageous in principle, but in practice the quality of the A-scan is such that meaningful information about the internal characteristics of any lesion is suboptimal. Figure 8 illustrates the difference in diagnostic usefulness between a dedicated A-scan image and one derived from an A/B vector. This type of A-scan is not useful in evaluation of the orbit.

It is a common misconception worldwide that adding a simultaneous “cross-vector” A-scan to a posterior B-scan will produce diagnostically useful information. Standardized diagnostic A-scan is a completely different type of exam using an 8-MHz unfocused A-scan probe, a unique amplification system, and a precise level of gain called tissue



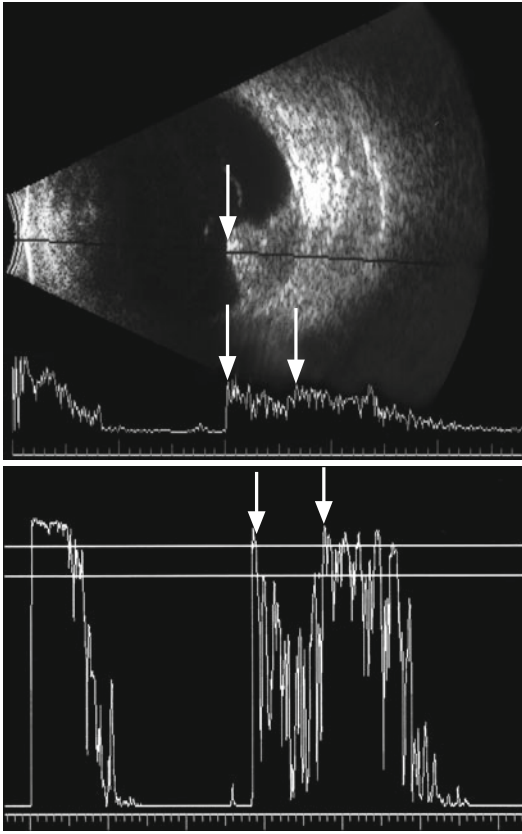

FIG. 8 *Top*: B-scan with superimposed vector A-scan of choroidal melanoma (*vertical arrows*). *Bottom*: standardized A-scan of the same tumor demonstrating typical internal reflectivity (*vertical arrows*)

sensitivity used for each and every patient to ensure consistency. Therefore, the vector A-scan produced from a 10 to 12-MHz focused posterior B-scan probe is not considered diagnostic (Fig. 9). The incorrect belief is that an unknown membrane (e.g., posterior hyaloid with adherent blood cells or a retinal detachment) may be evaluated by adding the vector A-scan. The thought is that seeing a tall echo indicates a retinal detachment. Unfortunately, this is not the case. Inconsistent gain levels can make a PVD with hemorrhage appear as bright as a retina, especially posteriorly. Similarly, high gain can make a melanoma's vector A-scan have high internal reflectivity and look like a hemangioma, whereas low gain could make a hemangioma have low internal reflectivity and look like a melanoma. Cross-vector A-scan should not be used for tissue characterization. That is the realm of standardized diagnostic A-scan.

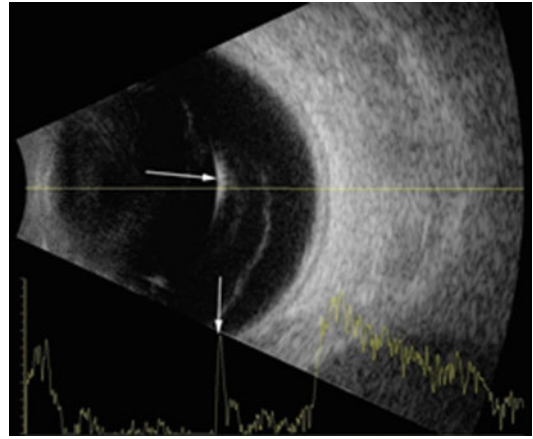

FIG. 9 Simultaneous cross-vector A-scan through a retained lens fragment shows medium-to-high reflectivity but is not considered diagnostic. A-scan amplitude can be misleading because of gain value and amplifier characteristics

One possible exception to the disadvantage of a superimposed vector A-scan is its use in measuring the axial length of an eye with a posterior staphyloma. It is difficult to be certain that the sound beam of an A-scan biometer is congruent with the fovea on the sloping side of a staphyloma. However, with a combined A- and B-scan unit, the B-scan can be used to image the macula and then the vector A-scan superimposed on it (Fig. 10). Roldivar states that the accuracy of this technique is questionable as the fovea's location in the depths of the staphyloma is difficult to determine exactly [12]. Experienced echographers feel that by aligning the beam with the double-peaked cornea, anterior and posterior lens, and retina spikes, a reasonable estimate of the anatomic axial length can be obtained. In addition, many A-scan biometry probes have a fixation light in the tip that enables the measurement of the true visual axis in those patients capable of fixation on the light.

A-scan biometry units utilize probes optimally focused for measuring from the anterior corneal surface to the retinal surface. Such a probe could detect an abnormality such as a tumor only if a systematic examination of the eye was performed. The standard axial measurement of the globe could only display a lesion such as a tumor if it were large and in the area of the macula. Such pathology would usually result in difficulty in obtaining axial measurements and not be diagnostic of a tumor.

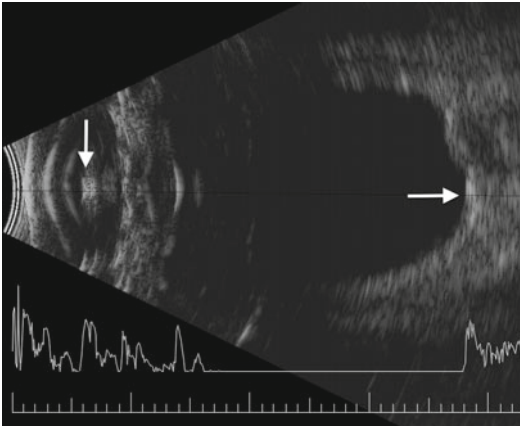

FIG. 10 Vector A-scan through staphyloma (*horizontal small arrow at cornea and large arrow at macula*)

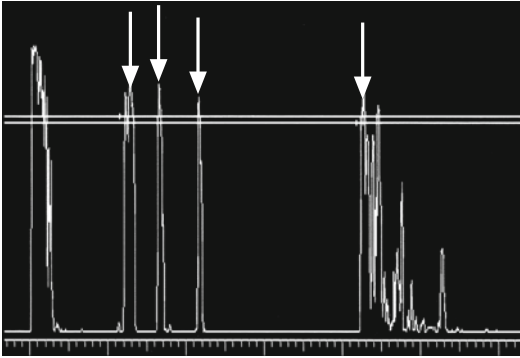

FIG. 11 A-scan axial length (*arrows at cornea, anterior and posterior lens, and retina*)

Diagnostic A- or B-scan would be required to characterize the lesion. There are a number of reported cases of intraocular tumors that were not detected until after the removal of a cataract. Preoperative biometry failed to alert the examiner to the presence of the lesion [13].

The axial length of the eye is most accurately measured when the sound beam is directed perpendicular to the corneal surface. The screen displays a double-peaked corneal spike, steeply rising and highly reflective anterior and posterior lens spikes, and a steeply rising maximally high retinal spike (Fig. 11). Measurements of any ocular or orbital structure are most accurate when the sound beam is maximally perpendicular to the surface. This is

theoretically possible in the orbit because of sound beam refraction even though the probe applied to the globe must be angled obliquely to the optic nerve or extraocular muscles. Refraction of the sound beam by orbital tissue bends it in a direction that is perpendicular to the structure being examined, such as the optic nerve sheath [14].

## Technique

Most ocular and orbital pathology is optimally evaluated by A- and B-scan during the same patient encounter. The preferred approach is to use the B-scan to detect abnormalities and obtain a gestalt of the general shape and structural relationships. In the examination of the globe, the vitreous cavity is observed for sound reflections above the baseline while simultaneously watching the fundus for irregularities of the normal smooth convex shape. Any abnormalities detected during the initial screening are then studied in greater detail using longitudinal and transverse B-scan positions. The A-scan is then applied to the eye, and a brief screening scan may be performed in the eight meridians as a double check on anything that may have been missed on the B-scan. This step is not essential, however, and it is usually sufficient to direct the A probe to the abnormality detected on the B-scan examination. It is very important to maximize perpendicularity to the lesion with the A-scan, and adequate time and effort should be expended until this is accomplished.

The most important goal of any scanning technique is to perform examinations in a consistent manner. This ensures a thorough and accurate observation of all parts of the globe and orbit. There are many different ways to approach this challenge, and presented here is one reliable method. Clinics throughout the world use a wide variety of exam protocols. If you choose a different method, be certain that it is both systematic and includes all components of a complete exam.

The fear of missing pathology is a valid one to have. Knowing and routinely using a systematic protocol ensures a proficient and complete evaluation of the patient. There is no such thing as a "quick B-scan," as all patients deserve a thorough exam. When presented with a particularly challenging case, consult someone with more ultrasound experience for his or her input.

When available, attend B-scan courses and lectures, and watch training videos on the Internet to find new ideas and learn from interesting case studies such as are found in this book. Lastly, whenever possible, examine patients with clear media known pathology, such as PVD, RD, PFV, tear, hemorrhage, asteroid hyalosis, and elevated nevus. Start with a visual knowledge of pathology and its location. Then develop a plan for which probe positions and eye movements are needed to produce diagnostically useful images.

Technology continues to evolve in this important medical field with improvements in transducer design, image quality, and software that require ongoing education. There is no end to learning about ultrasound imaging; even after decades, we often see something new and always learn from the experience.

Some basic principles of ultrasound imaging include the following:

### Ultrasound Does Not Travel Through Air

Air is a 100 % reflector of sound. No image is produced at all if an obstructing bubble is large enough. Small bubbles or poor probe contact with the eye will affect a portion of an image. Interference from air is most likely when a bubble is inside the probe. This could occur if the probe tip membrane has been damaged, allowing fluid around the transducer to leak out. A second source of air in the sound's pathway is the coupling medium between probe and globe surface or skin of the eyelids in special cases of recent surgery or trauma. Artificial tear gel is the preferred coupling medium and is applied to the probe tip prior to exam and added as needed. Do not use abdominal ultrasound gel because it is toxic to the eye. Thirdly, there could be air inside an eye, as in the case of a pneumatic retinopexy. An ultrasound exam in these cases is severely limited. In a penetrating trauma, a small air bubble may be misinterpreted as a foreign body due to its strong reflectivity, producing a bright white dot on B-scan (Fig. 12).

### Ultrasound Beams Must Be Perpendicular to Tissue for Maximum Reflection

Similar to light reflection, when sound encounters tissue in a perpendicular direction, the maximum

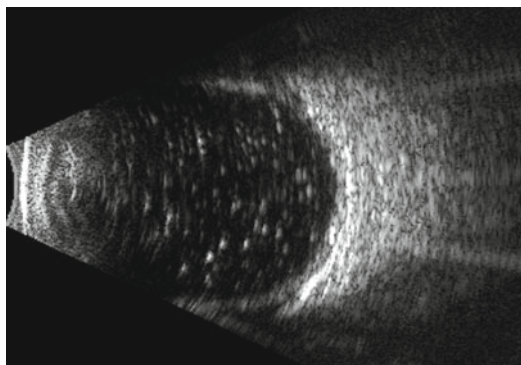

FIG. 12 Residual gas bubble from a pneumatic retinopexy

reflection of sound will be produced. The “B” in B-scan stands for brightness because echoes are displayed as dots on a screen with intensities varying from black to white. Images, whether white, black, or some level of gray, contain maximum clinical data when the sound beam is perpendicular to an interface between two different tissues. An oblique beam will produce a less clear, therefore less diagnostic image, and in some cases render the tissue invisible. The “A” in A-scan stands for amplitude because echoes are displayed as tall, short, and of various heights.

When a gray membranous structure is seen, ask two questions: is it gray because the tissue is really a low-reflective PVD, or is it gray because it is really an RD and the sound beam is not perpendicular? When the membrane is bright white ask: is it white because it really is a highly reflective retinal detachment, or is it white because it is a PVD with adherent blood cells and the gain is high?

### Echoes Are Produced when Sound Beams Cross a Tissue Interface

When the sound beam is perpendicular to an interface between two different tissues, a reflection (echo) is produced. The greater the difference between these tissues at the interface, the stronger the echo will be. For example, the difference between vitreous and retina is large, so a bright (B-scan) or tall (A-scan) echo is produced; however, the difference between vitreous and a fresh hemorrhage is low, so the echoes produced are dim (B-scan) or short (A-scan).

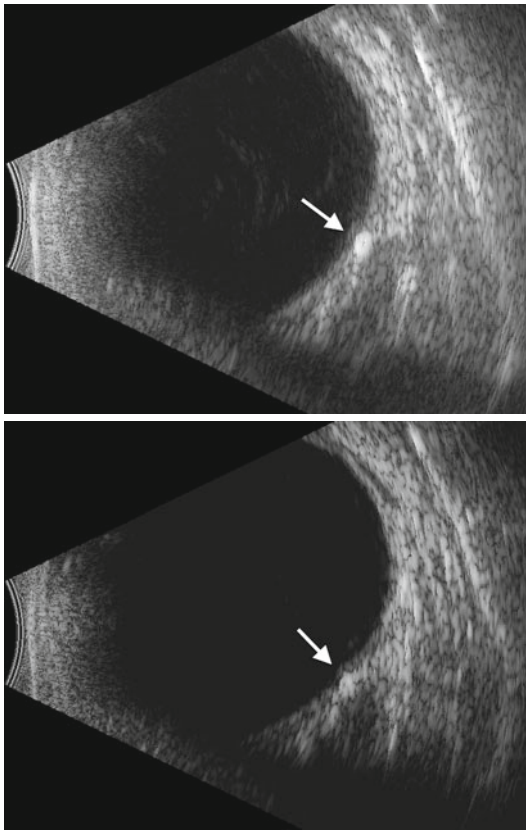

FIG. 13 *Top*: calcified optic nerve head drusen at full gain (arrow). *Bottom*: calcified drusen at low gain in the same patient

Gain and Sensitivity

Gain is often called the volume control on an ultrasound instrument. High gain is used to image small differences in tissues at an interface like fresh blood, inflammatory cells, and floaters. Gain is also called sensitivity as in the tissue sensitivity, a specific gain value used for standardized diagnostic A-scan exams. Turning down the gain will increase resolution as smaller echoes disappear. Low gain is useful in determining maculopathy and produces a clearer image of vitreoretinal traction and lesions. Lowering the gain will also improve imaging of foreign bodies and calcification (Fig. 13). In evaluating papilledema, low gain makes optic nerve drusen stand out as a bright white spot. Adjust the gain throughout every exam as different areas and tissues are examined. Turning the gain up or down

does not change the amount of sound entering the eye; it only changes what strength of echo you choose to display at the moment.

Velocities and Measurements

Ultrasound travels at different speeds through different tissues. Standard ocular velocities used to generate measurements in most instruments are:

1,550 m/s	Average “soft tissue” (tumor measurements)
1,532 m/s	Aqueous and vitreous
1,641 m/s	Crystalline lens
1,000 m/s	Average silicone oil (ranges from 986 to 1,040 depending upon viscosity)

The correct velocity must be used to obtain accurate measurements. Axial measurements are in the same direction as the sound beam, like the height of a tumor or an eye length. They are fundamentally based on a probe’s frequency and the electronic measurement tolerance of an instrument. However, lateral measurements, as in the base of a tumor, are inherently less accurate. This is because they are most directly affected by mechanical probe design as well as the electronic measurement tolerance of the instrument (Fig. 14).

There is one more very important factor that influences accuracy. That is the examiner’s proficiency in placing each caliper. Particularly in B-scan,

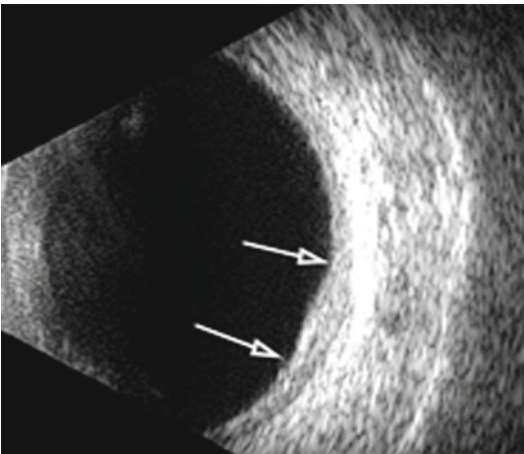

FIG. 14 Choroidal tumor with indistinct lateral borders (arrows)



caliper position is subjective. Lowering gain and magnifying the image can help determine optimum caliper position. When following a lesion, always review scans from prior visits to confirm caliper position and measurements to ensure consistency.

Also remember that there is a difference between precision and accuracy. Precision simply refers to obtaining the same value more than once. Accuracy is obtaining the correct value. A low standard deviation does not assure accuracy. Accuracy is only obtained as a result of measuring with optimal echo patterns, correct velocities, and correct caliper positions.

### Artifacts Are Created by a Variety of Sources

Artifacts used to be called unwanted signals, but they are an excellent source of information. Shadowing is a complete absence of echoes behind a total reflector of sound such as calcium, foreign body, or air. Different types of reverberation echoes can indicate what may have caused the extra echoes. For example, spherical and small foreign bodies create a comet's tail reverberation artifact and are seen when imaging an IOL loop haptic in cross section.

Unique artifacts are seen when scanning a patient with silicone oil as a vitreous substitute. The retina is displayed far to the right making the eye appear extremely myopic. Also the globe shape is unusually flat. These two artifacts are caused by velocity and refraction. The velocity of sound through oil is  $2/3$  slower than vitreous, so the retina appears farther away. This is because our instruments use 1,550 m/s to generate an anatomically correct image of a normal eye and to calibrate the millimeter ruler often seen on a display.

Silicone oil also refracts sound, causing an additional distortion in globe shape. Another challenge with scanning these patients is when the oil has emulsified. This makes imaging nearly impossible. The patient's head position must also be considered because a small amount of sub-oil aqueous will be present. Since oil floats, a supine patient will demonstrate a very bright curved echo that may be misinterpreted as retina. This strong echo is produced from the interface between the bottom of the bubble and the sub-oil aqueous (Fig. 15). Retina and orbital

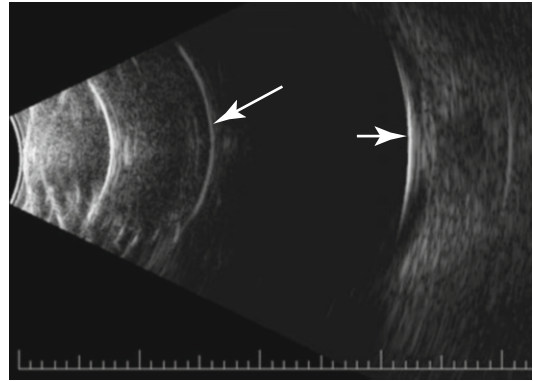

FIG. 15 Patient supine: silicone oil distorts the image due to slower propagation velocity. When the patient is supine, oil floats up and sub-oil aqueous fills the space between the bottom of the oil bubble and the retina (*short arrow*). A second, large reverberation echo from the posterior lens capsule is seen mid-vitreous (*long arrow*). Total axial length appears abnormally long, over 30 mm, due to sound travelling slower in oil. The millimeter ruler is calibrated for 1,550 m/s and so cannot be used to estimate eye length

signals are dim, even at high gain, due to oil's absorption of sound. Even if the eye is able to produce an image that shows an attached retina, there is no guarantee that it would not re-detach once oil is removed. Axial eye length measurements, to calculate IOL power once a cataract has formed, are also challenging. It is recommended to perform these scans in the older, contact method with the patient seated. This allows the oil to be against the macula and sub-oil aqueous to shift inferiorly and out of the way of the A-scan beam (Fig. 16). Eye length in these patients should be automatically measured after oil has been placed in order to be prepared when a cataract develops.

### Transducer Frequency and Focusing Determine Image Depth and Resolution

The goal is to select the most appropriate probe for the tissue being imaged. To do this, the relationship between frequency, resolution, and image depth must be considered. As the probe's transducer frequency increases, so does the resolution. But depth of penetration will decrease. Therefore, high frequencies produce higher resolution images than



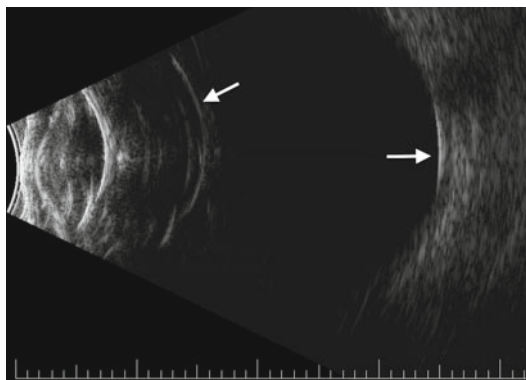

FIG. 16 Seated: silicone oil distorts image due to slower propagation velocity. When patient is seated, oil floats up and sub-oil aqueous has shifted to the 6:00 equator region, allowing oil to contact the macula. A second, large reverberation echo from the posterior lens capsule is seen mid-vitreous in this horizontal axial (HAX) scan. Total length appears abnormally long, over 30 mm, due to sound travelling slower in oil. To measure vitreous cavity, place first caliper on inner edge of posterior lens capsule and second caliper on presumed macula location, approximately 4–5 mm from center of optic nerve shadow. Probe marker is nasal, so top of screen is nasal, bottom is temporal, and macula appears below optic nerve shadow. Change velocity to approximately 1,000 m/s to obtain corrected vitreous cavity length. Add ACD and lens thickness from axial length A-scan to complete measurement (For more information, see “Silicone oil-filled eyes” in the Biometry section)

low frequencies. But high frequencies have more shallow imaging depth than low frequencies.

Posterior B-scan probes use a 10–12 MHz range for general globe/orbit imaging, whereas 20 MHz is used for retinal surface imaging. In the 10–12 MHz range, B-scan systems can image to a depth of about 45 mm. A posterior 20 MHz probe will have better resolution but a more shallow depth of penetration where limited orbital echoes are seen (Figs. 17 and 18).

Probes for anterior segment B-scan, also called UBM for ultrasound biomicroscopy, range from 35 MHz to 70 MHz and higher. A 35 MHz probe can routinely see the posterior lens capsule. A 50 MHz can often image the back of the lens, but since sound is absorbed by cataractous changes, it may be difficult to observe in some cases. 50 MHz is excellent for analysis of IOL position, iridocor-

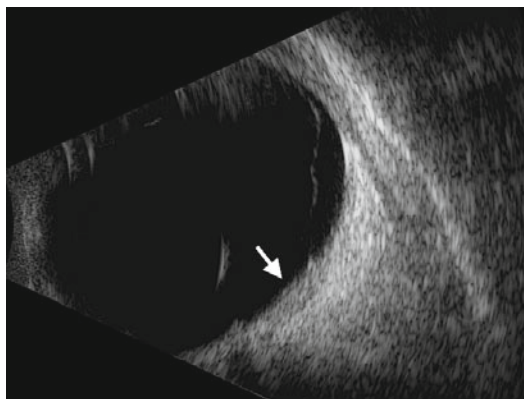

FIG. 17 Posterior 12 MHz provides good penetration depth for imaging both vitreous and orbit. A suspicious macular elevation (*arrow*) and PVD are seen in this longitudinal macula scan. Optic nerve shadow is at the bottom and long section of lateral rectus muscle with inserting tendon is seen near top of display. Those two landmarks confirm the acoustic section was directed through the macula

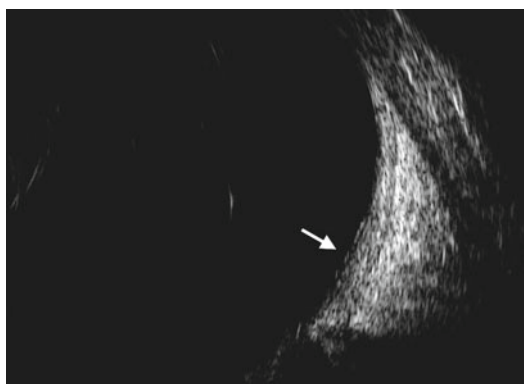

FIG. 18 The same patient as above imaged with posterior 20 MHz provides less penetration but much higher resolution, especially at the vitreoretinal interface where an ERM is clearly seen (*arrow*). Optic nerve insertion and lateral rectus inserting tendon also appear sharper, but orbital signals are significantly reduced. A 20 MHz posterior B-scan is also very helpful to evaluate the choroid and sclera by providing more detail

neal angle, ciliary body, etc. Using a very high frequency (VHF) such as 70 MHz will produce excellent images of the iris and cornea but is too high to adequately and routinely visualize the ciliary body.



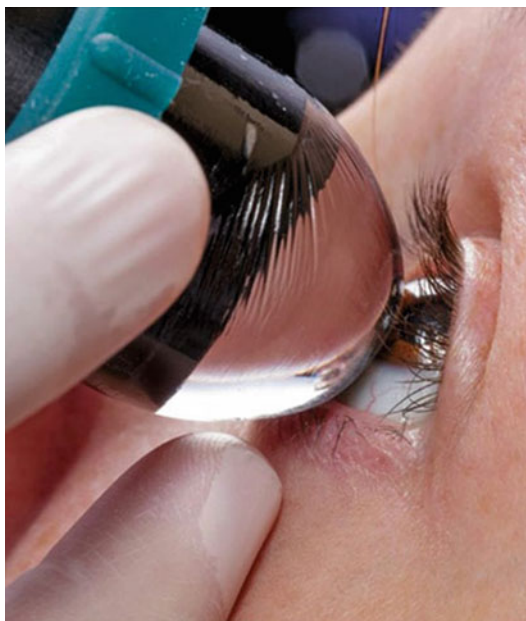

FIG. 19 UBM scan of anterior segment of patient with intraocular contact lens. First membranous echo above and to the sides of cornea is from immersion bag on UBM probe

Nearly all transducers in ultrasound imaging have a focusing lens placed on their surface. They are designed to create a Focal Zone that will be the segment of the sound beam where maximum resolution is seen. Posterior probes image deeply and have a long area of focus, generally the center 1/3 of each image. The first 1/3, from tip to 15 mm, is called the “near field,” and ultrasound images are blurry and out of focus here. The last 1/3 of an image, from 30 to 45 mm, is called the “far field,” and images are out of focus here as well. The center of the image, from 15 to 30 mm, will have the best image quality. Therefore, it is the examiner’s job to place the tissue of interest into the Focal Zone of the transducer being used.

A high-frequency probe with a shallow image depth will also have a shorter Focal Zone. In the case of 50 MHz UBM, for example, image depth is about 10 mm with only a 2 mm zone of focus in the center of the display. It is critical to position the tissue of interest in the Focal Zone of each transducer to obtain diagnostically useful scans (Figs. 19 and 20).

The technique for examination of the globe with the B-scan is demonstrated in *video segment 1* and is described as follows.

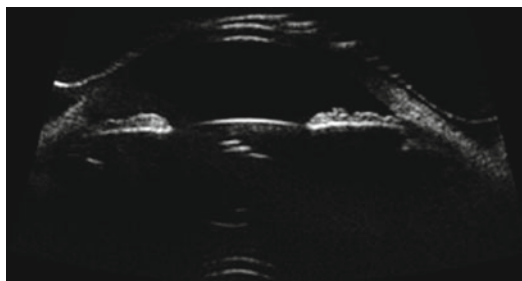

FIG. 20 UBM scan of anterior segment of patient with cataractous lens changes. Reverberation of double corneal echoes appears at bottom of image. First membranous echo above and to the sides of cornea is from immersion bag on UBM probe

### *Exam Techniques and Labeling*

- Posterior B-scan
- Anterior B-scan UBM
- Biometric A-scan
- Diagnostic A-scan

### *Patient Positioning for All Types of Scans*

Position examiner, patient, and instrument display monitor so that only the examiner’s eyes move from patient to display. Small body movements will interfere with obtaining desired scans and make micro-probe adjustments more difficult. Keep one foot on the pedal so that scans may be quickly frozen. If movie mode is available, freeze the image after several good scans have been observed. Individual scans from the movie may then be adjusted, measured, and saved.

Use a finger of the other hand to stabilize the probe. Hold the probe as close to the tip as possible to prevent excessive globe pressure. Instruct the patient to report if pressure is too great or if there is any discomfort.

### *Probe Orientation Determines Area Being Scanned and Labeled*

Scans are labeled to indicate the section and primary clock hour displayed. A marker near the probe tip determines image orientation. The B-scan transducer moves towards and away from this mark producing a slice of sound very similar to a slit beam. Think of the B-scan probe as a handheld slit lamp, where an acoustic section may be directed towards any area of interest.



FIG. 21 Posterior B-scan probe orientation marker indicates top of display

In posterior B-scan, the probe marker indicates the *top* of the display (Fig. 21). In anterior B-scan UBM, it usually indicates the *left* of the display but in some instruments may indicate the *right*. It is critical to know where the mark on each probe is oriented. To confirm, gently touch the probe membrane on the edge nearest the marker with a wet fingertip or small bead of tear gel. Observe movement on the top of display in posterior scans. Gently sliding a fingertip from the mark to the opposite side will display movement from top to bottom of the display.

For UBM probes that use a fluid-filled bag, perform an orientation test by touching the membrane on the same side as the marker (Fig. 22). Observe where on the display movement is seen. Most instruments orient the probe mark to the left side of the display, but some orient to the right. If using a scleral shell for exams, test orientation by filling a container with water, and then image a submerged fingertip or other small object to determine which side of the screen relates to the probe marker (Fig. 23).



FIG. 22 Fluid-filled finger cot or tonometer pen cover is used to move tissue of interest farther from probe tip to be in the Focal Zone of transducer. Particularly useful for pediatric patients and to evaluate the anterior segment when UBM is not available

### *Exam Techniques and Labeling*

- Posterior B-scan
- Anterior B-scan UBM
- Biometric A-scan
- Diagnostic A-scan

### *Patient Positioning for All Types of Scans*

Position examiner, patient, and instrument display monitor so that only the examiner's eyes move from patient to display. Small body movements will interfere with obtaining desired scans and makes micro-probe adjustments more difficult. Keep one foot on the pedal so that scans may be quickly frozen. If movie mode is available, freeze the image after



FIG. 23 Scleral shells of various diameters are filled with saline and used to perform UBM exams. They are also helpful when a posterior probe is used to examine the anterior segment

several good scans have been observed. Individual scans from the movie may then be adjusted, measured, and saved.

Use a finger of the other hand to stabilize the probe. Hold the probe as close to the tip as possible to prevent excessive globe pressure. Instruct the patient to report if pressure is too great or if there is any discomfort.

## Posterior B-Scan

Components of a thorough exam:

- Patient eye stationary, probe moves
- Patient eye moves, probe stationary
- Patient eye and probe both stationary
- Systematic protocol and labeling for OD and OS

### Patient Eye Stationary, Probe Moves

Begin each scan plane having the patient fixate in a certain direction while the probe is moved to sweep the acoustic section through each aspect of the globe. Images that best represent normal structures or pathology are labeled and saved.

### Patient Eye Moves, Probe Stationary

When a structure is identified that may be mobile, hold the probe still and ask the patient to direct their gaze in a very specific way as outlined in the protocol described in section [Exam techniques and labeling](#).

### Patient Eye and Probe Both Stationary

When both patient and probe are stationary, it allows observation of blood flow in a tumor, detached choroid, or edematous macula. Convection currents from sub-hyaloid heme, post-vitrectomy heme, or inflammatory cells are also observed.

### Systematic Protocol and Labeling for OD and OS

A systematic protocol is a series of scans performed on each and every patient, with additional scans added as the pathology or special circumstances indicate. This ensures a complete exam of the globe and orbit. The original method of performing this protocol is as follows; however, some examiners perform scans in a different order. It is important only to be certain that all aspects of the globe and orbit are examined by performing a minimum number of scans in a systematic way.

Holding the probe in certain ways allows three types of B-scan images to be produced (Figs. [24](#), [25](#), [26](#), [27](#), [28](#), and [29](#)):

1. Axial, a specific type of transverse
2. Transverse
3. Longitudinal (radial)

Transverse and longitudinal scans are used to obtain diagnostically useful images. Directing the sound beam around a crystalline lens is how most scans are performed. In this way, artifact echoes created by refractive properties of a lens are avoided. Sound and light waves are both affected by lenses. Only in axial scans is the sound purposely directed through the lens. Determination of retinal lesions in an axial scan is questionable due to peripheral pseudo-elevations, called Baum's bumps, caused by the lens.

Transverse scans image more than one clock hour. They are labeled with the center clock hour followed by a notation of whether the scan was from near the optic nerve (P), between nerve and equator (PE), from the equator (E), or from anterior (A) with additional position indicators as needed.

Longitudinal scans image one clock hour at a time, from optic nerve, through equator, to ciliary body. Longitudinal is the most useful scan plane for documenting maculopathy, retinal tear, and the anterior-posterior extent of a lesion or membrane.





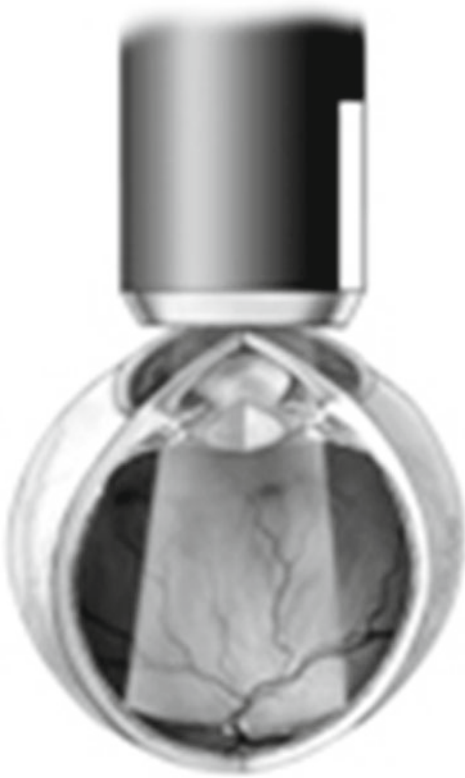

FIG. 24 Horizontal axial B-scan, probe marker is nasal. Image from this probe position produces a fundus scan through lens, optic nerve, and macula. The macula appears below nerve shadow on display and is labeled HAX (Photo courtesy of Byrne and Green [18])

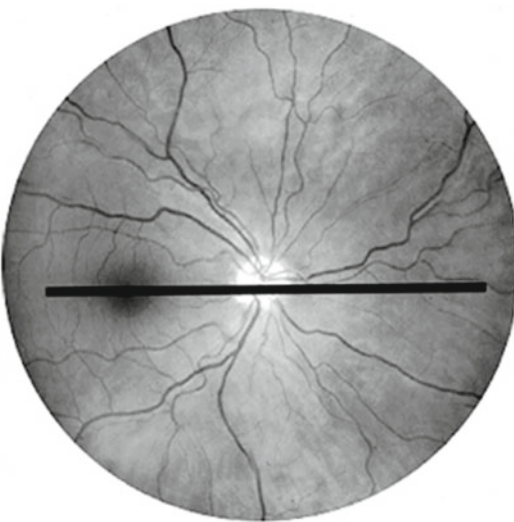

FIG. 25 Plane of fundus imaged with horizontal axial probe orientation. This is same area of fundus imaged with initial horizontal scans of both superior and inferior aspects of globe but without the posterior lens echo (Photo courtesy of Byrne and Green [18])

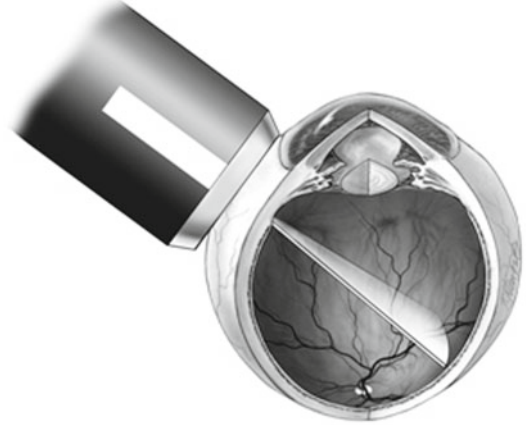

FIG. 26 Transverse B-scan of several clock hours. In this case marker is superior, probe placed temporally at 9:00 to image nasal quadrant. This superonasal/inferonasal scan, from 1:00 to 5:00, has 3:00 in the center of the display. Image from this probe position produces a fundus scan posterior to the equator and is labeled 3PE (Photo courtesy of Byrne and Green [18])



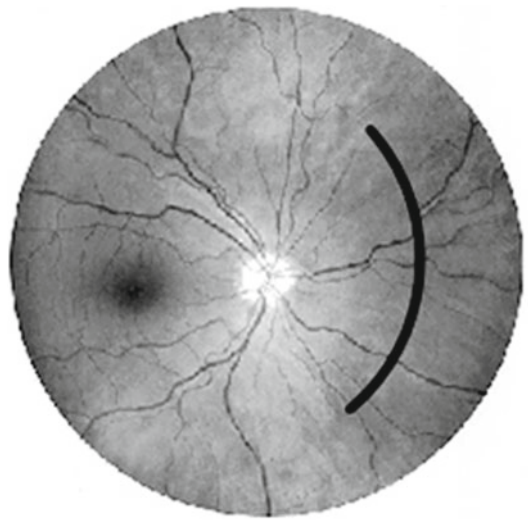

FIG. 27 Plane of fundus imaged with vertical transverse of nasal quadrant posterior to equator (Photo courtesy of Byrne and Green [18])

## Systematic Protocol and Labeling for OD

### *Probe Position # 1 (OD) Horizontal Transverse of Superior Aspect with Probe Marker Nasal*

- Patient looks superiorly and holds gaze.
- The farther away from the probe the patient looks, the more anterior periphery is imaged.



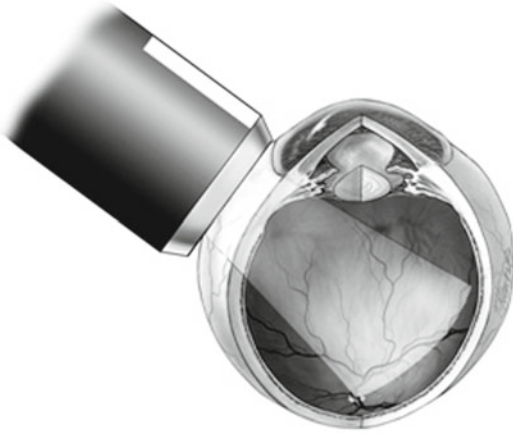

FIG. 28 Longitudinal B-scan images one clock hour from posterior to anterior. In this example, probe is placed temporally with marker directed towards 3:00. This position produces an image from optic nerve displayed at bottom, through equator, to anterior periphery/ciliary body of 3:00. Image is labeled L3 (Photo courtesy of Byrne and Green [18])

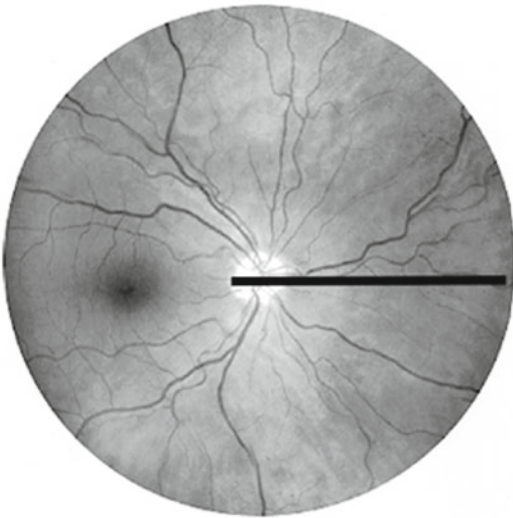

FIG. 29 Plane of fundus imaged with longitudinal of 3:00 probe orientation (Photo courtesy of Byrne and Green [18])

- Probe is initially placed at 6:00 limbus directed posteriorly.
- Image the optic nerve shadow as starting place of every transverse scan.
- Probe is shifted on sclera in an arc inferiorly towards fornix maintaining globe contact.
- Sound beam is shifted from optic nerve then superiorly to the periphery.

- Top of screen is nasal, bottom of screen is temporal, and center of screen is 12:00.
- Scans are labeled 12P (posterior/optic nerve), 12E (equator), and 12A (anterior), with other notations made for positions such as 12 PE (closer to the optic nerve than to the equator) and 12 EP (closer to the equator than to the optic nerve).
- To observe movement, ask patient to look up and left as well as up and right.

*Probe Position # 2 (OD) Vertical Transverse of Nasal Aspect with Probe Marker Superior*

- Patient looks nasally and holds gaze.
- The farther away from the probe the patient looks, the more anterior periphery is imaged.
- Probe is initially placed at 9:00 limbus and directed posteriorly.
- Image the optic nerve shadow as starting place of every transverse scan.
- Probe is shifted on sclera in an arc temporally towards lateral canthus maintaining globe contact.
- Sound beam is shifted from optic nerve then nasally to the periphery.
- Top of screen is superior, bottom of screen is inferior, and center of screen is 3:00.
- Scans are labeled 3P (posterior/optic nerve), 3E (equator), and 3A (anterior), with other notations made for positions such as 3PE (closer to the optic nerve than to the equator) and 3EP (closer to the equator than to the optic nerve).
- To observe movement, ask patient to look up and left as well as down and left.

*Probe Position # 3 (OD) Horizontal Transverse of Inferior Aspect with Probe Marker Nasal*

- Patient looks down and holds gaze.
- The farther away from the probe the patient looks, the more anterior periphery is imaged.
- Probe is initially placed at 12:00 limbus directed posteriorly.
- Image the optic nerve shadow as starting place of every transverse scan.
- Probe is shifted on sclera in an arc superiorly towards fornix maintaining globe contact.
- Sound beam is shifted from optic nerve then inferiorly to the periphery.

- Top of screen is nasal, bottom of screen is temporal, and center of screen is 6:00.
- Scans are labeled 6P (posterior/optic nerve), 6E (equator), and 6A (anterior), with other notations made for positions such as 6PE (closer to the optic nerve than to the equator) and 6EP (closer to the equator than to the optic nerve).
- To observe movement, ask patient to look down and left as well as down and right.

#### *Probe Position # 4 (OD) Vertical*

##### *Transverse of Temporal Aspect with Probe Marker Superior*

- Patient looks temporally and holds gaze.
- The farther away from the probe the patient looks, the more anterior periphery is imaged.
- Probe is initially placed at 3:00 limbus and directed posteriorly.
- In this gaze, patient's optic nerve is shifted more nasally than normal, so move probe slightly over cornea in order to locate nerve shadow.
- Image the optic nerve shadow as starting place of every transverse scan.
- Probe is shifted on sclera in an arc nasally towards medial canthus maintaining globe contact.
- Sound beam is shifted from optic nerve through macula, then temporally to the periphery.
- Top of screen is superior, bottom of screen is inferior, and center of screen is 9:00.
- Scans are labeled 9P (posterior/optic nerve), 9E (equator), and 9A (anterior), with other notations made for positions such as 9PE (closer to the optic nerve than to the equator) and 9EP (closer to the equator than to the optic nerve).
- To observe movement, ask patient to look up and right as well as down and right.

#### *Probe Position # 5 (OD) Longitudinal Macula*

- A macula scan does not require such extreme gaze and is best imaged with the patient in a slightly temporal gaze.
- Turn probe 90°, marker pointed towards 9:00, and keep probe close to limbus.
- Image of optic nerve near bottom of screen and inserting tendon of lateral rectus muscle anterior to equator with macula centered in display.

- Top of screen is anterior periphery of 9:00; bottom of screen is the optic nerve with macula located just above the optic nerve shadow on display.
- Scan is labeled L9 MAC.
- To observe movement, ask patient to look in primary gaze then back to the right.

#### **Systematic Protocol and Labeling for OS**

##### *Probe Position # 1 (OS) Horizontal*

##### *Transverse of Superior Aspect with Probe Marker Nasal*

- Patient looks superiorly and holds gaze.
- The farther away from the probe the patient looks, the more anterior periphery is imaged.
- Probe is initially placed at 6:00 limbus directed posteriorly.
- Image the optic nerve shadow as starting place of every transverse scan.
- Probe is shifted on sclera in an arc inferiorly towards fornix to maintain contact with globe.
- Sound beam is shifted from optic nerve then superiorly to the periphery.
- Top of screen is nasal, bottom of screen is temporal, and center of screen is 12:00.
- Scans are labeled 12P (posterior/optic nerve), 12E (equator), and 12A (anterior), with other notations made for positions such as 12PE (closer to the optic nerve than to the equator) and 12EP (closer to the equator than to the optic nerve).
- To observe movement, ask patient to look up and left as well as up and right.

##### *Probe Position # 2 (OS) Vertical*

##### *Transverse of Nasal Aspect with Probe Marker Superior*

- Patient looks nasally and holds gaze.
- The farther away from the probe the patient looks, the more anterior periphery is imaged.
- Probe is initially placed at 3:00 limbus and directed posteriorly.
- Image the optic nerve shadow as starting place of every transverse scan.
- Probe is shifted on sclera in an arc temporally towards lateral canthus maintaining globe contact.

- Sound beam is shifted from optic nerve then nasally to the periphery.
- Top of screen is superior, bottom of screen is inferior, and center of screen is 9:00.
- Scans are labeled 9P (posterior/optic nerve), 9E (equator), and 9A (anterior), with other notations made for positions such as 9PE (closer to the optic nerve than to the equator) and 9EP (closer to the equator than to the optic nerve).
- To observe movement, ask patient to look up and left as well as down and left.
- Image the optic nerve shadow as starting place of every transverse scan.
- Probe is shifted on sclera in an arc nasally towards medial canthus maintaining globe contact.
- Sound beam is shifted from optic nerve then nasally to the periphery.
- Top of screen is superior, bottom of screen is inferior, and center of screen is 3:00.
- Scans are labeled 3P (posterior/optic nerve), 3E (equator), and 3A (anterior), with other notations made for positions such as 3PE (closer to the optic nerve than to the equator) and 3EP (closer to the equator than to the optic nerve).
- To observe movement, ask patient to look up and left as well as down and left.

*Probe Position # 3 (OS) Horizontal  
Transverse of Inferior Aspect with Probe  
Marker Nasal*

- Patient looks down and holds gaze.
- The farther away from the probe the patient looks, the more anterior periphery is imaged.
- Probe is initially placed at 12:00 limbus directed posteriorly.
- Image the optic nerve shadow as starting place of every transverse scan.
- Probe is shifted on sclera in an arc superiorly towards fornix maintaining globe contact.
- Sound beam is shifted from optic nerve through macula, then inferiorly to the periphery.
- Top of screen is nasal, bottom of screen is temporal, and center of screen is 6:00.
- Scans are labeled 6P (posterior/optic nerve), 6E (equator), and 6A (anterior), with other notations made for positions such as 6PE (closer to the optic nerve than to the equator) and 6EP (closer to the equator than to the optic nerve).
- To observe movement, ask patient to look down and left as well as down and right.

*Probe Position # 4 (OS) Vertical  
Transverse of Temporal Aspect with Probe  
Marker Superior*

- Patient looks temporally and holds gaze.
- The farther away from the probe the patient looks, the more anterior periphery is imaged.
- Probe is initially placed at 9:00 limbus and directed posteriorly.
- In this gaze, patient's optic nerve is shifted more nasally than normal, so move probe slightly over cornea in order to locate nerve shadow.

*Probe Position # 5 (OS) Longitudinal  
Macula*

- A macula scan does not require such extreme gaze and is best imaged with the patient in a slightly temporal gaze.
- Turn probe 90°, marker pointed towards 3:00, and keep probe close to limbus.
- Image of optic nerve near bottom of screen and inserting tendon of lateral rectus muscle anterior to equator with macula centered in display.
- Top of screen is anterior periphery of 9:00; bottom of screen is the optic nerve with macula located just above the optic nerve shadow on display.
- Scan is labeled L3 MAC.
- To observe movement, ask patient to look in primary gaze then back to the left.

**Systematic Protocol and Labeling for  
Axial and Oblique Transverse Scans**

*Transverse Axial Scans  
with Probe Marker Nasal*

An axial B-scan is performed with copious coupling gel between probe tip and corneal apex. Image will show a short double line representing anterior-posterior cornea, centered posterior lens capsule, and optic nerve shadow in one view. Standard positions are horizontal (HAX) and vertical (VAX). Because the probe marker is directed nasally in an HAX view, the macula will be just below the optic nerve shadow. Shift the probe in an



arc to the left and right in order to position the optic nerve shadow above center. The macula will then be centered in the scan.

In a VAX scan, the macula is not imaged. Oblique axial scans are used to document the relationship of pathology to the posterior lens capsule and optic nerve. These are labeled with the clock hour where the probe marker is directed. For example, a lesion is located at the 1:30 equator. With marker directed at 1:30, an axial scan is obtained and labeled 1:30 AX. The lesion will appear on the top half of the display. For lesions from 3:00 through 6:00 to 9:00, the probe marker is positioned as far up as possible. For example, for a lesion at 7:30, the probe marker is also at 1:30, and the pathology will appear on the bottom half of the display with lens and optic nerve centered. This scan is also labeled 1:30 AX.

### *Transverse Oblique Scans*

When pathology extends through several clock hours, an oblique transverse is often needed to completely document lesion borders. For a lesion at 1:30 equator, place probe at the 7:30 limbus with marker as up as possible, in this case towards 11:30, and sweep from optic nerve to anterior to locate maximum lesion elevation. The lesion should be centered in the display that spans from 11:30 at top of screen to 3:30 at bottom of screen. Scan is labeled 1:30 E. As with axial scans, the probe marker is positioned as far up as possible, but no lens is seen. For a lesion at 7:30 equator, the probe is placed at 1:30 with marker at 9:30. Scan will image from 9:30 inferiorly to 5:30.

Many echographers also include four oblique transverse scans to their systematic protocol. The four oblique scans image superonasal, superotemporal, inferonasal, and inferotemporal quadrants.

## **Systematic Protocol and Labeling for Longitudinal Scans**

### *Longitudinal Scans for Membranes and Retinal Tears*

This is the most powerful scan position for finding and documenting the anterior–posterior extent of membranes. Longitudinal scans demonstrate posterior attachment or detachment of a membrane, and follows it to the anterior periphery. This significantly helps to differentiate posterior hyaloid with blood from retinal detachment. Choroidal detachments are clearly seen

inserting at the vascular arcades, not all the way back to the optic nerve as is seen with many retinal detachments. A PVD with heme will be brighter and thicker posteriorly where it attaches near the nerve but will be thinner and grayer out at the periphery where fewer cells are adherent to the hyaloid.

To create a longitudinal scan, have the patient look at the clock hour to be imaged, direct the probe marker towards that same clock hour, and place the probe on the opposite sclera near the limbus. Moving the probe in an arc closer to and farther from the cornea will center pathology in the display. In order to observe membrane movement, have the patient look in primary gaze and then back to the clock hour of interest.

This is the only scan plane that permits visualization of peripheral retinal tears, often with vitreous seen attached to the flap. It is also extremely valuable to evaluate vitreoretinal traction. A complete screening for tears and traction includes a minimum of 8 positions—L12:00, L1:30, L3:00, L4:30, L6:00, L7:30, L9:00, and L10:30. Examine all 12 clock hours if needed.

### *Longitudinal Scans for Lesions*

This scan position documents the anterior–posterior extent of a lesion. From the earlier example of a lesion near the equator at 1:30, the transverse scan showed how many clock hours are involved. A longitudinal scan will demonstrate the anterior–posterior dimension of pathology. It shows how close the posterior aspect of the lesion is to the optic nerve and how close the anterior aspect of the lesion is to the ciliary body. To create an L1:30 scan, have the patient look at 1:30, direct the probe marker towards 1:30, and place probe on opposite sclera near limbus at 7:30. Moving the probe in an arc closer to and farther from the cornea will center pathology in the display for best resolution and measurements. Lower gain will reduce vitreous echoes, increase resolution, and raise confidence in caliper positioning.

### *Globe Versus Through-the-Lid Exams*

Due to many factors, results from an exam with the probe placed on a closed upper lid will be compromised. There are times where through-the-lid exams are required, such as recent surgery or a challenging patient, but that is an exception. Closed lids prevent knowing direction of patient gaze. Patients already have difficulty looking where needed with open

eyes, for example. It is exceptionally difficult for a patient to properly look up and left with closed eyes. The lids, especially the upper, also attenuate an ultrasound signal reducing image quality. Also, it is impossible to image the superior periphery with a probe on the upper lid. In order to image superior peripheral retina when a through-the-lid exam is to be performed, have the patient look up with open eyes and place the probe on the lower lid.

For best image quality and assurance of a complete exam, instill topical anesthesia, place tear gel or 2.5 % methylcellulose on probe tip, and apply probe directly to the sclera. Axial scans are the only time a B-scan probe is on the corneal apex. If using methylcellulose, be certain to irrigate remaining gel from the eye to reduce irritation. It is not necessary to irrigate tear gel used as coupling medium from the eye.

### 3-Dimensional Thinking

A three-dimensional image of pathology is envisioned from the series of two-dimensional images observed. When thinking through what is seen on an image, ask these four questions:

1. In what direction was the patient looking?
2. In what direction was the probe's orientation marker?
3. Where on the globe was the probe placed: near limbus, fornix, or canthus?
4. Where on the fundus was the acoustic section directed: posterior, equatorial, or anterior?

Answers to these questions are the foundation for mapping intraocular and orbital structures as well as accurately labeling sonograms, also called echograms. There is no substitute for taking the time to logically think through each examination. Allocating the needed time to practice and learn builds confidence and diagnostic ability. Knowledge, combined with a thorough and systematic exam protocol, produces valuable information leading to earlier detections of subtle pathologies such as retinal tear, maculopathy, and minimally elevated lesions.

## Anterior B-Scan (Using Posterior Probe)

The anterior segment of the eye from the pars plana forward can only be viewed echographically when some sort of immersion technique is used to move

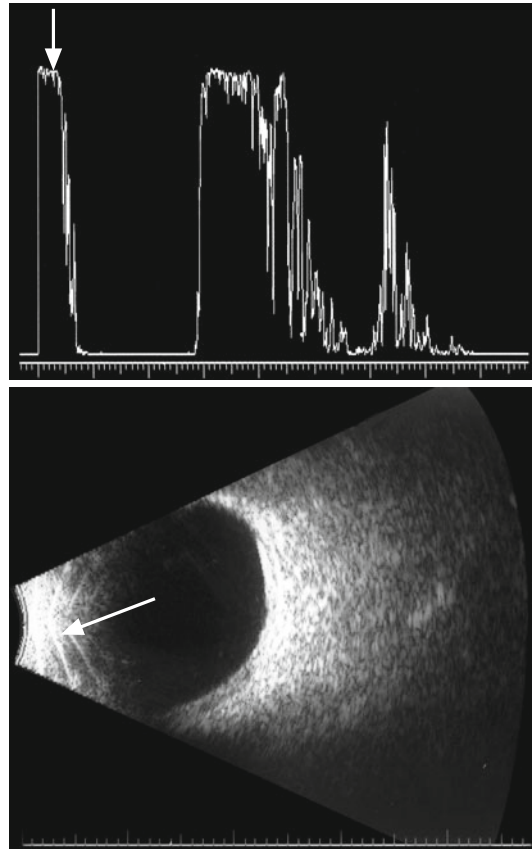

FIG. 30 Top: dead zone of A-scan probe (arrow). Bottom: B-scan probe (arrow)

the probe away from direct contact with the eye. The initial spike on the A-scan echogram results from the reverberation of the crystal in the tip of the probe. On B-scan, it is from reverberation echoes produced by the probe tip membrane. This creates the initial spike on the echogram that obscures the 3 to 5 mm part of the globe that is in direct contact with the probe (Fig. 30). The frequency and focus of the transducer being used determines the zone. This creates an acoustic “dead zone” where information is not obtainable unless the probe is moved several millimeters back. This hidden area is “moved into the view” of the probe by the use of various immersion techniques.

Coleman described a water bath apparatus in the late 1960s where plastic drapes were positioned around the patient's eyes, fixed to the skin with adhesive, and suspended by a metal frame [15]. This reservoir was filled with water and the tip of the probe immersed in it. This technique allowed wide-angle views of the entire globe. However, it

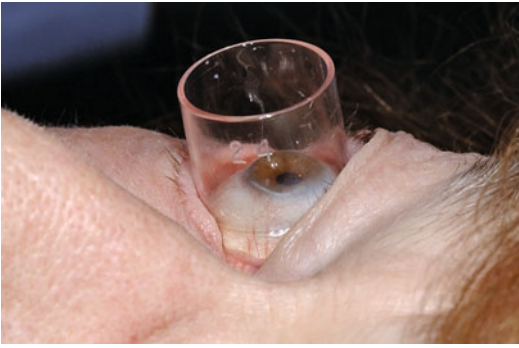

FIG. 31 Scleral shell for immersion scanning

was logistically cumbersome, and many patients became claustrophobic during the examination. The contact B-scan pioneered by Bronson has generally replaced this method [16]. However, the water bath technique continues to be used in a few centers specializing in ocular oncology.

A modification of the water bath method has evolved with the development of various types of plastic shells. They fit between the eyelids and are filled with a conducting medium such as methylcellulose, tear gel, or saline (Fig. 31).

The probe tip is placed within the shell, and this allows scanning of anterior structures. An alternate technique is to cut off the finger of a latex examination glove and fill it with water. The B-scan probe is placed about  $\frac{1}{2}$  to  $\frac{2}{3}$  depth within the glove containing the liquid, and this creates an enclosed immersion chamber for examination of the anterior structures of the eye as the glove finger tip is placed in contact with the globe; because the probe itself is removed from the ocular surface, this part of the eye is moved out of the probe's dead zone, allowing visualization of an otherwise inaccessible area. Biometric A-scan probes are built with the piezoelectric crystal directly on the tip just under the focusing lens. They may be used for both contact and immersion techniques.

Since most ophthalmic equipment was designed for adult-sized eyes, the ultrasound beams for posterior B-scan are set up to have the best image between 15 and 30 mm from the probe tip, where we expect to find an adult eye's vitreoretinal interface and where we need the best resolution to differentiate small retinal lesions.

Since pediatric patients generally have much smaller eyes, it requires a modified exam technique.

This may be easily accomplished by placing a tonometer cover or finger cot filled with bubble-free water on the probe tip creating a water balloon (see Fig. 22). Use warmed drops, water, and coupling gel on babies and children who are awake to attain the best possible diagnostic information from the exam.

The use of a bag of fluid on a probe is called a modified immersion or fluid standoff technique. It accomplishes the need to move the tissue of interest, mainly the vitreoretinal interface in a tiny eye, farther from the probe tip. This positions a pediatric retina in the Focal Zone of the transducer and will produce a useful, high-resolution image. The water-filled membrane will be seen on the screen prior to applying the probe to an eye. Fluid may be added or removed in order to accommodate the desired imaging depth.

Long before high-frequency probes were available, anterior segment imaging was performed using this type of fluid standoff or an immersion scleral shell. This allows the iris/ciliary body region to be placed far enough away from the probe, so tissue will be in the transducer's Focal Zone. It served echographers well for two decades, but now a wide range of transducer frequencies are available to meet the ever-expanding need to know more about ocular anatomy and pathology. This technique is still used when UBM is not available.

## Anterior UBM Examination

Components of a thorough exam:

- Patient eye stationary, probe moves
- Patient eye moves, probe stationary
- Patient eye and probe both stationary
- Systematic protocol and labeling for OD and OS

### Patient Eye Stationary, Probe Moves

Most UBM exams are made with patient's eye stationary, while the probe is moved in order to obtain desired images. Movements with UBM probes are far more sensitive than with posterior B-scan. Echoes are very magnified on the screen, and a steady hand is required.

### Patient Eye Moves, Probe Stationary

In UBM exams, eye movement is usually not required in order to make a determination of pathology.

## Patient Eye and Probe Both Stationary

An eye and probe stationary position is used to observe spontaneous movement such as pupil constriction and dilation. It is also helpful in analyzing accommodative IOL movement where patient fixates with the fellow eye on a near, then far target while a UBM movie is captured.

## Systematic Protocol and Labeling for OD and OS

The protocol is similar to that of posterior B-scan exams with one big difference. In posterior B-scan, images are labeled opposite of probe placement because the area being examined is on the other side of the eye from the probe. In anterior B-scan, it must be noted that labeling is opposite. Scans are labeled by the clock hour where the probe is placed because images are produced from tissue directly beneath the probe. Placing a probe at 6:00 will image 6:00 and is labeled 6:00.

Longitudinal scans are obvious because the image shows the iridocorneal angle. Usually these scans are only labeled with the clock hour. Transverse UBM scans are similar to a gonio view of the angle and are useful to analyze iridociliary cysts and IOL haptic location. Horizontal axial UBM scans are used to measure the diameter of the ciliary sulcus for sizing of specialty lenses.

## Biometric A-Scan

Axial eye length measurements are primarily made to calculate IOL power in a cataract patient. It is also important when calculating external beam radiation treatments of ocular tumors.

To obtain accurate eye length values interpretation of four key elements is required:

1. Echo pattern
2. Eye type (velocities)
3. Caliper (gate) position
4. Correlation with patient visual history

A repeatable number with a low standard deviation may initially appear accurate, but if any one of the above 4 interpretations is not made, the patient could receive the wrong IOL and unfortunately many have. When in doubt, repeat all scans of eye length and corneal power. Remember that a

0.30-mm error in length produces approximately 1 diopter of postoperative error. Also a 1-diopter error in keratometry produces approximately 1 diopter of postoperative error. Small errors may cancel each other out but sometimes add up to create an even larger error. This is called tolerance stacking. Double- and triple-check preoperative data to ensure a predictable outcome.

Attend courses and request assistance from others, including an ultrasound manufacturer's clinical applications specialist.

## Echo Pattern

Echo pattern is the foundation of every measurement. If the echo pattern is not correct, there is no reason to even look at the measurements. An invalid pattern produces an invalid measurement. Therefore, before looking at any numbers, study and validate each echo. Anterior-posterior corneal echoes in immersion must be tall and equal in height. The anterior and posterior lens echoes should be as tall as possible, preferably 100 %. Sometimes the posterior lens echo cannot reach the top of the display, so maximize it by saving scans with as tall a posterior lens echo as possible. There may be extra echoes in between that are produced from cataractous changes within the lens. Next, the retinal echo should be 100 % tall and sharply rising. This means that from the bottom to the top, it is straight. Retinal echoes also should have some width and not appear as a single sharp point. Lastly, just to the right of retina must be a scleral echo to indicate that the sound beam has been directed to the macula instead of the optic nerve. Since the A-scan beam is parallel to optic nerve fibers, there will be no echo past the retina when the sound is directed to nasally toward the optic disk. Anatomically, the sclera and orbital fat are posterior to the macula. Therefore, echoes from both sclera and orbital fat are required to validate the echo pattern. Following the tall retina and scleral echoes, orbital fat echo signals quickly drop off due to sound attenuation (Fig. 32).

## Eye Type

Eye type is the selection of phakic, aphakic, pseudophakic, etc. Correct selection of eye type will assure correct velocities are used for the eye being measured. It will also affect the number of calipers used.



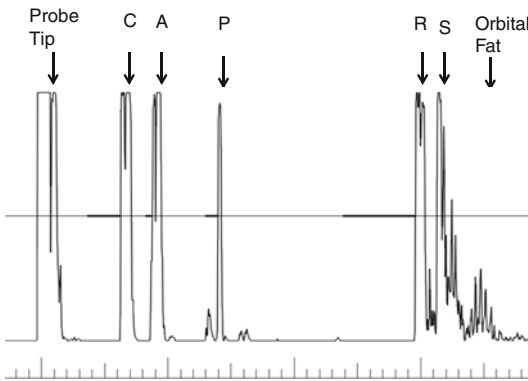

FIG. 32 Immersion axial eye length A-scan of a normal eye with primary echoes labeled. Probe tip; C, cornea; A, anterior lens capsule; P, posterior lens capsule; R, retina; S, sclera; and orbital fat. Anterior–posterior double-peaked corneal echoes are equal in height and tall, anterior and posterior lens echoes are tall, retina is sharply rising and has sufficient thickness, sclera echo is also tall, and orbital fat echoes drop off

Confirm that the proper eye type has been selected for the patient. When performing pseudophakic scans where the IOL material is not known, save one scan using each of the options offered in the instrument, and then correlate with patient's visual history and/or fellow eye measurements to confirm. It is difficult to differentiate a silicone IOL from an acrylic IOL by their echo patterns, but PMMA lenses will produce many strong artifact echoes seen in the vitreous space and are more easily identified.

### Caliper Position

Caliper position is critical. Validate each caliper as attached to the correct echo. Even with a perfect echo pattern, a 10-diopter error can occur if the calipers are set for contact A-scan when immersion technique is used. Another problem arises if the posterior lens caliper has mistakenly attached to an interior cataract echo or to a strong reverberation echo past the actual lens. Not only will lens thickness be incorrect, but the entire axial length is also compromised. This is because the lens has a different velocity than aqueous and vitreous, so unless each caliper is correct, the total length cannot be validated. Before saving an A-scan, first confirm correct echo pattern, caliper positions, and eye type.

### Correlation with Patient History

Correlation with history is the final analysis. If a patient is hyperopic, and their eye measures 21 mm,

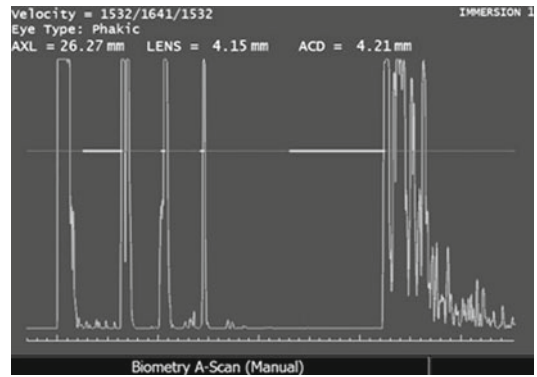

FIG. 33 Immersion axial eye length A-scan of a myopic eye with four measuring calipers (gates) identified. Eye type is phakic. Cornea is tall and double peaked, anterior and posterior lens echoes are tall, retina is sharply rising with sufficient thickness, sclera echo is tall, and orbital fat echoes drop off. All four calipers are correctly positioned in this example, and measurement is valid

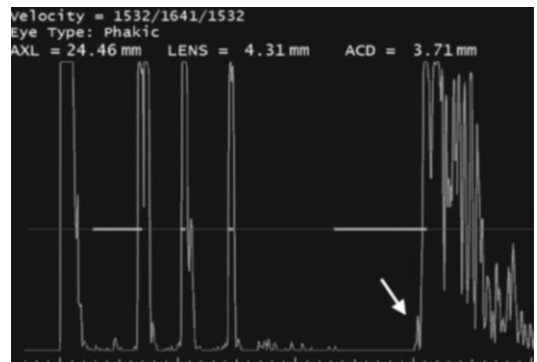

FIG. 34 Immersion axial eye length A-scan of an average eye. All echoes appear correct; however, the small echo in front of the retina is suspicious and required further investigation (arrow). A longitudinal scan of the macula showed a thin epiretinal membrane that created the short echo. Since the retina caliper is correctly positioned, the measurement is valid. However, the surgeon must be alerted to this finding, as it may influence the patient's visual outcome and additional medical care

that would makes sense, assuming they had normal Ks. Conversely, if the eye measures 25 mm and the patient is myopic, that also makes sense. If one eye has had a scleral buckle, we expect it to be longer than the fellow eye. Therefore, look at surgical history, oldest known refraction before cataract development, and correlate eye length and keratometry values to be certain that everything makes sense for the patient (Figs. 33, 34, and 35).

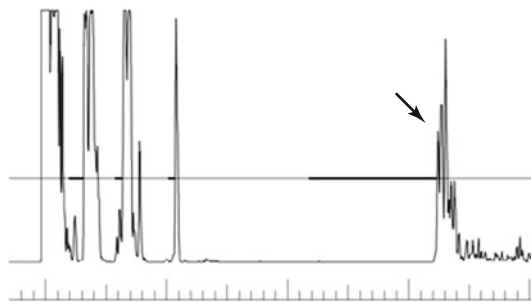

FIG. 35 Immersion axial eye length A-scan of a long, myopic eye. Anterior segment echoes appear correct; however, the retina is suspiciously short and thin and required further investigation. A horizontal axial B-scan showed a staphyloma. Because the macula is on a slope, sound cannot be perpendicular and a correct retinal echo is not possible to obtain. One method to resolve this problem is to perform an HAX B-scan to measure the vitreous cavity. Place first caliper on left edge of posterior lens echo and second caliper on the assumed macula. Assumed macula position is about 4–5 mm from the center of optic nerve shadow. Use a velocity of 1,532 m/s, and then add ACD plus lens thickness from the A-scan for a total axial length

When these four steps are routinely and carefully followed, the chance of a postoperative refractive error from an incorrect IOL calculation is significantly reduced.

## Silicone Oil-Filled Eyes

Silicone oil-filled eyes are a challenge for ultrasound. Modern instruments have an eye-type setting for oil, but that alone is not enough to assure an accurate measurement.

Today the standard of care for performing axial length measurements is the noncontact immersion technique. However, just as seen on previous B-scans examples of an eye filled with oil, there is a large difference between a supine and seated patient. When supine, as is usually the case with immersion A-scan and with B-scan, an oil bubble floats up against posterior lens, and there are a few millimeters of sub-oil aqueous between the bottom of the bubble and the retina. Immersion A-scan instruments will choose the first tall echo in the vicinity of retina and that results in a false short value. This is because the retina caliper is attached to the bubble echo, not the actual retina that is a few mm further posterior on the scan. Often the

retinal echo is short due to sound attenuation that occurs when travelling through oil. Therefore, if an immersion scan is desired, separately measure sub-oil aqueous by changing eye type to aphakic. In aphakic mode, there are only two calipers and the velocity is correctly set to 1,532 m/s. Position one caliper on the bubble echo and the other on the real retinal echo. Add this amount to the total length obtained with the eye-type set for silicone oil. On average, the amount of sub-oil aqueous is 2.0–3.0 mm.

A second somewhat easier method may be to have the patient seated with his or her back straight and perform a contact A-scan. In a seated patient, the oil bubble has again shifted up, and sub-oil aqueous will be in the inferior aspect of the globe and out of the way of the central A-scan beam. The oil bubble is against the macula, so the strong echo interface between oil and retina will produce a reasonably accurate measurement. The obvious problem of corneal compression that occurs in contact A-scan methods will cause a shortening of the globe. On average, this is 0.30 mm or about 1 diopter of error. Lastly, major consideration has to be given when calculating IOL power if oil will remain in the eye or be removed at time of cataract extraction. If oil remains in the eye, the power needed is many diopters stronger. This is due to refractive properties of silicone oil.

## Special Considerations for Pediatric Patients

With axial eye length biometry, as with B-scan, care must be taken to assure proper measurements. Ultrasound instruments are designed for adult-sized eyes. In A-mode, the software will begin looking for a retinal signal about 20 mm from the cornea. Infants may have much smaller eyes, and retina caliper placement on the actual retina must be confirmed. There have been cases where an incorrect IOL power was implanted due to using an adult retinal caliper position. The caliper was then positioned in the baby's orbital fat echoes producing a false long axial length measurement. Carefully validating every echo, and its corresponding caliper, is the only way produce an accurate result. Pediatric immersion shells with very small diameters are available to accommodate small fissures.

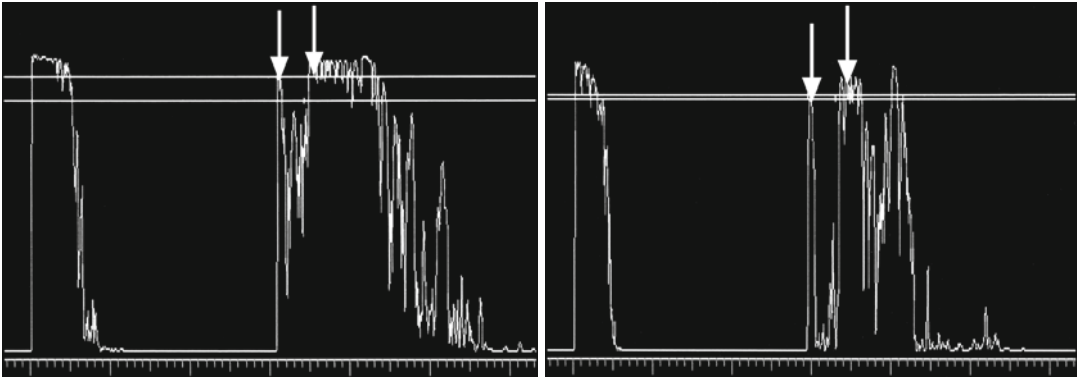

FIG. 36 Left: A-scan of lesion (vertical arrows). Right: reduced gain for measuring (vertical arrows)

## Standardized A-Scan Examination

All of the published A-scan ultrasound criteria for the optimal differential diagnosis of an intraocular lesion are dependent upon useful information obtained from good echographic images. It is common for beginning echographers to leap to diagnostic conclusions based on insufficient and inadequate information. The excitement of detecting a lesion and then recording A- and B-scan images of it can override the need for meticulous attention to detail. If the proper information is obtained while scanning and documenting the pathology, the differential diagnosis follows logically. Just as in clinical examination of the eye by the slit lamp or ophthalmoscope, the echographer is best advised to not jump to a diagnosis based on initial cursory impressions, but to describe what is seen. The systematic description of a lesion includes the B-scan criteria of shape, location, and relation to intraocular structures. The A-scan criteria are then added, including the characteristics of height, surface mobility, and the internal features of reflectivity including regularity, spike height, and spontaneous vascularity as described by Ossoinig [17].

It is important to examine the eye and orbit in a systematic way. It is tempting to point the probe “where the action is,” such as at an enlarged lacrimal gland or an intraocular tumor, but other pathology can be overlooked with such an approach. Both the globe and the orbit should be examined in a consistent and repetitive manner for each patient. Each examiner needs to ultimately decide which system is best for him/her,

but it should be standardized for each examination setting.

The technique for the diagnostic A-scan examination is presented in *video segment 2*.

The A-scan probe is held between the thumb and the forefinger much like a pen is held when writing. In the examination of the globe, the display on the screen is continually watched as the probe is moved in small side-to-side and back-and-forth movements to display the retinal spike as steeply rising and as high as possible. This insures perpendicularity to the retina and allows for the detection of subtle abnormalities. This technique, as with any motor skill, will improve with practice. It is advisable to start with examination of the normal eye. The probe is placed so that the sound beam is directed perpendicular to the retina and the globe is systematically scanned in eight quadrants (45° sections), which results in a complete scan of the posterior segment. The gain for the A-scan is set at tissue sensitivity. This setting is available in several models of ultrasound units. It requires the use of a “tissue model” supplied by the dealer with which to calibrate the A-scan probe for optimal sensitivity in scanning the globe for pathology. This probe calibration in combination with certain internal adjustments inside the unit before the unit leaves the factory is an important part of standardized echography as described by Ossoinig. Once a lesion is detected, the gain can be reduced for measuring purposes (Fig. 36), or it can be increased to demonstrate mild vitreous opacities, such as in early endophthalmitis (Fig. 37).

The probe at the 6:00 limbus is then slowly slid along the globe towards the inferior fornix of the lid while trying to keep it as perpendicular to the inner

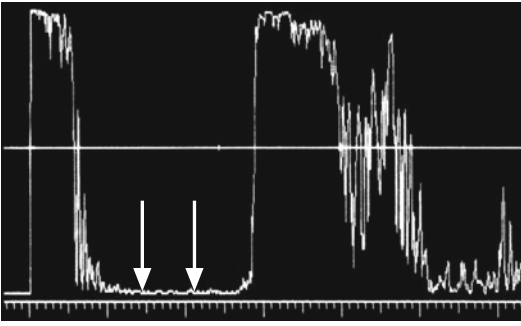

FIG. 37 A-scan of vitreous opacities (vertical arrows) demonstrating increased amplifier gain of six decibels above the tissue sensitivity setting

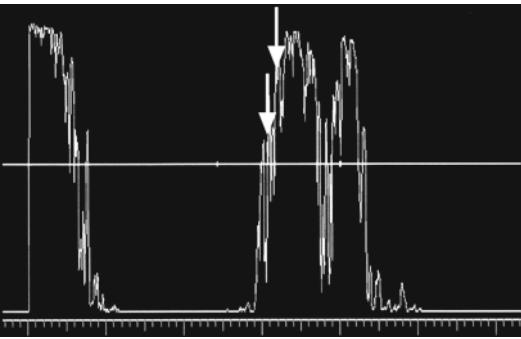

FIG. 38 A-scan demonstrating the breakdown of signals towards the peripheral retina (vertical arrow)

wall of the eye as possible. The screen is watched and slight adjustments are made with the hand to keep the retinal spike maximally high while the probe is moved posteriorly. This allows scanning of the fundus more and more anteriorly as the probe is moved. The limit of the scan is reached when the fundus signal starts to drop away and perpendicularity cannot be maintained as evidenced by a retinal spike that becomes lower in height and is jagged instead of steeply rising (Fig. 38).

This maneuver is then repeated every 1.5 clock hours around the globe. For example, it is moved from the 6:00 position to the 7:30 position on the limbus and moved posteriorly along the globe in this quadrant. It is then moved to the 9:00 position, the 10:30 position, and so on until it is back at the 6:00 position. This succession of probe positions will allow a complete scan of the globe except for its most anterior part beginning at the ciliary body.

A-scan of the orbit is performed at the orbit expansion as indicated by the designated setting on the instrument control panel. The examination of

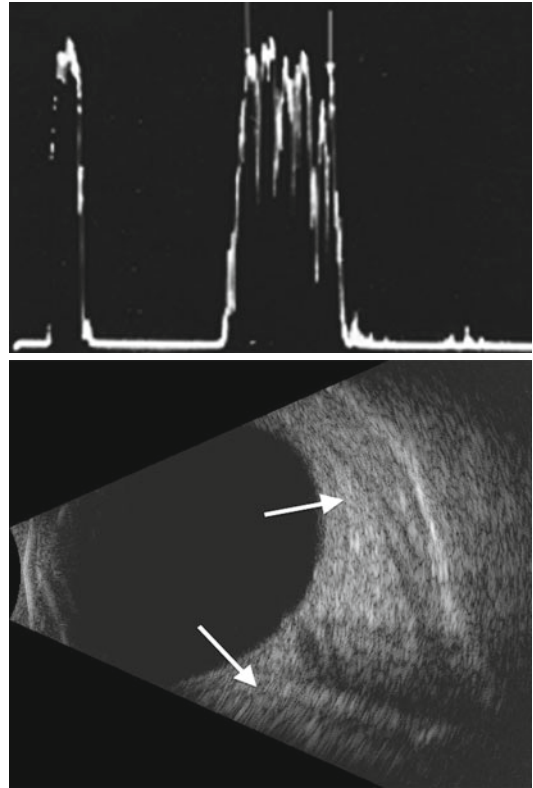

FIG. 39 Orbit (arrows) A- and B-scan

the orbit by echography is the converse of the intra-ocular examination. Instead of watching for reflectivity above the baseline level of the vitreous gel, the orbit is observed for reflectivity lower than the adjacent high-reflective orbital tissue. The normal orbit contains many different tissue interfaces because of the different structures present. These include orbital fat that has a septate microstructure, extraocular muscles, blood vessels, the optic nerve and its sheaths, and connective tissue. This multiplicity of tissue interfaces results in strong reflection of the sound waves so that much of the normal orbit is highly reflective with maximally high spikes on the A-scan and echodensity on the B-scan (Fig. 39).

The extraocular muscles are more homogenous in internal structure than the surrounding orbital tissue, so the echo reflectivity becomes relatively lower (Fig. 40).

These muscles are best examined sequentially by A-scan in a transocular view. Placing the probe at the 6:00 limbus and directing it towards the superior orbit image the superior rectus. It is aimed at



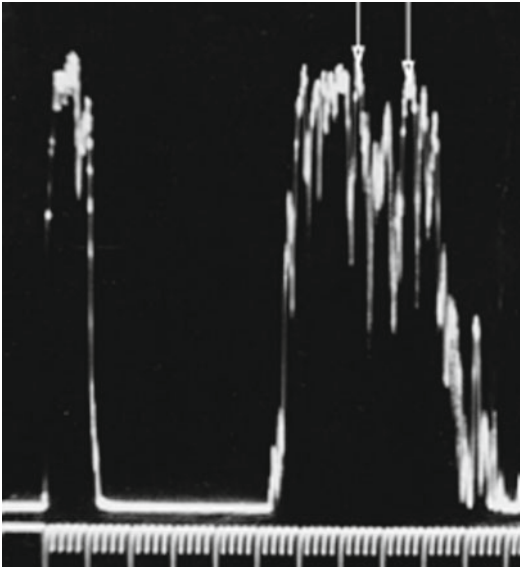

FIG. 40 A-scan of extraocular muscle (*vertical arrows*)

the 12:00 position just behind the superior orbital rim and moved side to side and back and forth in small movements. When the reflectivity begins to become lower than normal orbital tissue, the probe is kept in that same horizontal plane and angled posteriorly while attempting to display the anterior and posterior muscle sheaths by maximizing their height. The muscle is followed posteriorly until the two steeply rising maximally high spikes begin to drop off towards the apex of the orbit. The anterior tendinous part is imaged by angling the probe anteriorly towards the orbital rim and watching the space between the two muscle sheaths that become narrower and closer to the globe (Fig. 41).

It is often difficult to visualize the tendon in a normal muscle, but demonstrating it is an important differential point in distinguishing inflammatory myositis from other causes of muscle thickening, such as Graves' disease. The tendon is usually thickened in myositis and not the other myopathies (Fig. 42).

The B-scan can be especially helpful in imaging the tendon near its attachment to the globe, whereas the tendon can "get lost" near the high reflectivity of the sclera on the A-scan. The B-scan can image the extraocular muscles both in a longitudinal (long section) and in a transverse (cross section), as seen in Fig. 43.

The gain should be reduced to increase the contrast between the lesser echodensity of the muscle

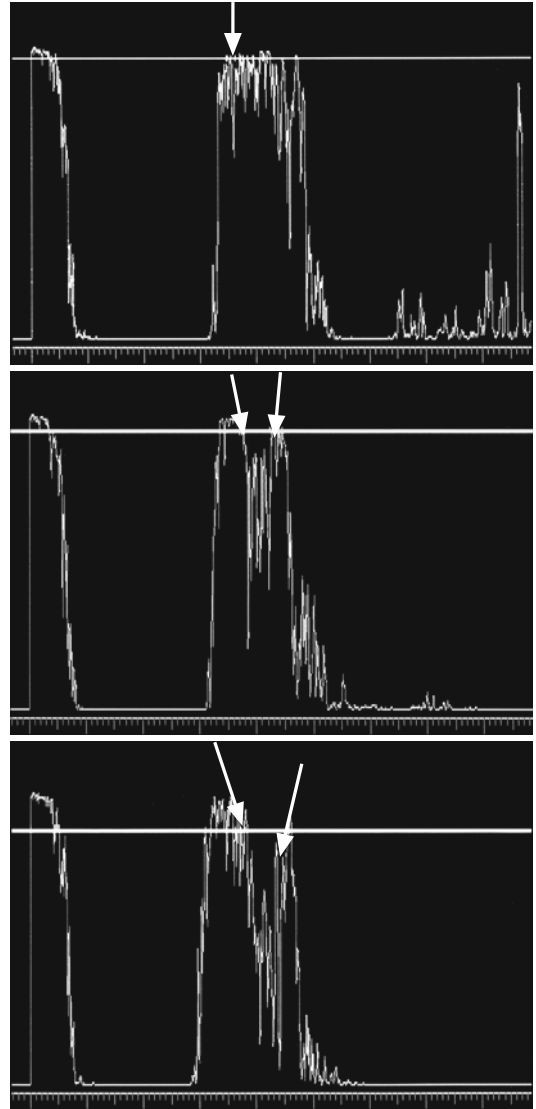

FIG. 41 A-scan of normal rectus muscle (*vertical arrows*)

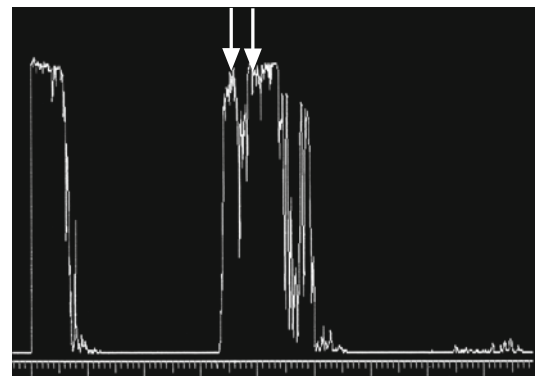

FIG. 42 *Top:* A-scan of normal rectus tendon (*arrow*). *Middle:* muscle in mid-orbit (*arrows*). *Bottom:* apex (*arrows*)

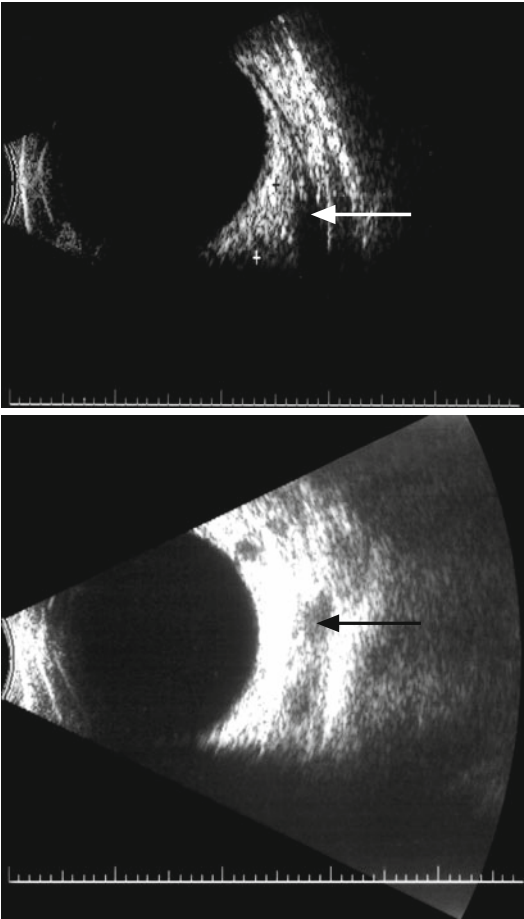

FIG. 43 *Top*: longitudinal B-scan of an extraocular muscle (*arrow*). *Bottom*: transverse B-scan of the same muscle (*arrow*)

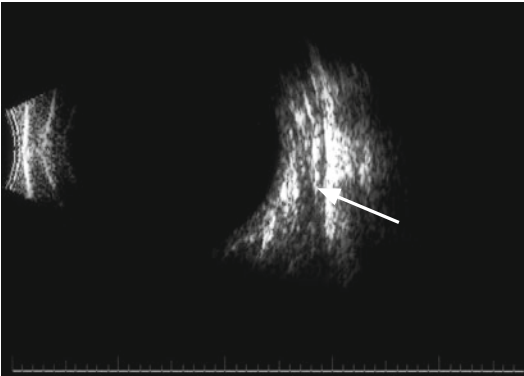

FIG. 44 Reduced gain on B-scan to demonstrate an extraocular muscle (*arrow*)

and the surrounding more echodense orbital tissue (Fig. 44).

Superior rectus	5.0 to 6.0 mm
Medial rectus	4.0 to 5.0 mm
Inferior rectus	2.5 to 3.5 mm
Lateral rectus	3.0 to 4.0 mm
Superior oblique	1.5 to 2.5 mm

FIG. 45 Compilation of values for A-scan measurements of normal extraocular measurements

A major advantage of the A-scan versus CT and MRI is the ability to quantitate the width of the extraocular muscles. The muscle is followed back into mid-orbit, and the two sheath spikes are maximized respecting height and smoothness of the spike. A measurement is taken at this point and recorded. It is important to take the measurement at the maximal width of the muscle both to compare it to normograms of normal extraocular muscle dimensions and for follow-up over time to document increase in width such as in Graves' disease. There are several published tables of values for normal extraocular muscle thickness [18–20].

Figure 45 is a compilation of these reports with some modification of the values based on the author's personal experience:

The imaging of the other extraocular muscles is continued around the globe in either a clockwise or counterclockwise direction but systematically for each eye. The superior and medial recti are usually the easiest to image with ample room to angle the probe when it is placed inferiorly for the superior rectus and laterally to view the medial rectus. The inferior and lateral recti are more difficult to image in the transocular view as a direct function of the degree of prominence of the brow or nose. Placing the probe against the eye in the inferotemporal quadrant and aiming towards the trochlea at the superior nasal orbital rim enable a view of the superior oblique tendon. The superior oblique hugs the bone as it is followed towards the apex, unlike the rectus muscles that angle away from the orbital bone towards their origin in the posterior orbit (Fig. 46).

The inferior oblique is the most difficult of the extraocular muscles to image because of its very anterior position in the orbit as it slings from the nasal to the temporal side. It can best be seen in the paraocular view if it is enlarged by infiltration, such as in inflammation or malignancy.

The probe should constantly be moved side to side incrementally as it is angled more posteriorly into the orbit. It is relatively easy to get lost in api-

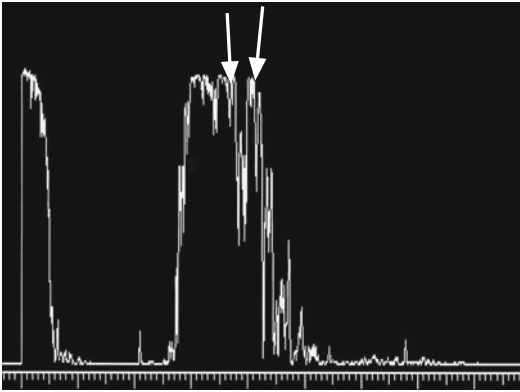

FIG. 46 A-scan of superior oblique muscle (*arrows*)

cal structures, such as the superior and inferior orbital fissures, and mistake nonmuscular tissues for the muscle being followed. To reorient oneself, the probe should be angled slightly anteriorly to confirm the two high septal spikes bordering the relatively lower reflective muscle. Once this is confirmed, the probe is then directed posteriorly again while minimizing its lateral movement in an attempt to stay within the plane of the muscle.

Imaging the optic nerve requires the same constant probe “minimovements” as the nerve is followed from its exit behind the globe towards the optic foramen. The probe is first placed on the temporal globe and directed towards the medial rectus muscle and medial orbital wall. The medial rectus is used as a reference point, and the optic nerve is seen lateral to it (closer to the globe on the screen). The steeply rising twin sheath spikes of the optic nerve are detected as the probe is angled up and down and side to side (Fig. 47).

The nerve is followed posteriorly until the sheath spikes drop away near the apex. The same orientation techniques applied to the extraocular muscles are used where the probe is angled posteriorly and slightly superiorly/inferiorly to insure that the nerve is being imaged and not confused with adjacent

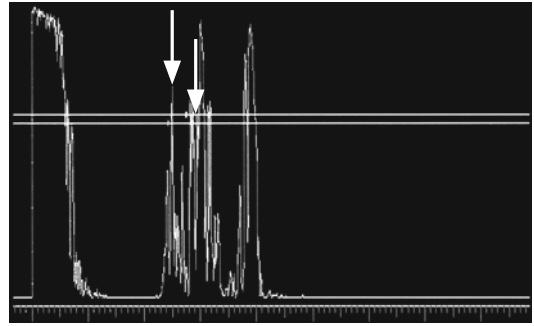

FIG. 47 A-scan of normal optic nerve (*vertical arrows*)

structures. The widest dimension of the nerve is found, and this location is selected to measure the sheath-to-sheath width.

The ease of imaging the optic nerve is highly dependent on how it curves as it goes through the orbit. In some patients, the nerve is seen almost as soon as the probe is placed on the temporal globe and is easily followed along its course posteriorly towards the apex. In others, it can be very difficult no matter how the probe is manipulated. In these patients, it is advisable to try placing the probe on the nasal globe and aiming it temporally. The nerve may be more easily seen from this position. If it is still difficult to image the nerve, the patient is asked to adduct or abduct the eye a little. This maneuver will sometimes rotate the nerve into a position where it is more readily seen.

It is important to examine the eye and orbit in a systematic way. It is tempting to point the probe “where the action is,” such as at an enlarged lacrimal gland or an intraocular tumor, but other pathology can be overlooked with such an approach. Both the globe and the orbit should be examined in a consistent and repetitive manner for each patient. Each examiner needs to ultimately decide which system is best for her, but it should be standardized for each examination setting.

# Case Study 22

## Choroidal Melanoma

JC is a 60-year-old man who presented to his ophthalmologist with the complaint of recently decreased vision in his right eye. Examination with the ophthalmoscope showed a swollen optic nerve head with some engorgement of the retinal vessels consistent with a central retinal vein occlusion. Echography was performed, and the optic nerve was found to be thickened on A-scan examination with a moderate degree of fluid within the nerve sheath (Fig. 1). The examiner approached the patient systematically and scanned the opposite eye and incidentally found a peripheral choroidal tumor that was highly consistent with a malignant melanoma (Fig. 2).

An accurate differential diagnosis of a pathological process can sometimes be influenced by proper localization.

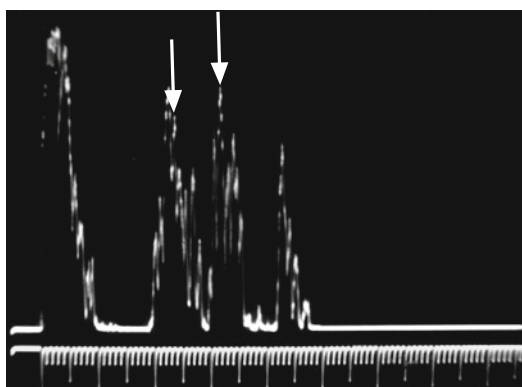

FIG. 1 Thickened optic nerve (*vertical arrows at nerve sheaths*)

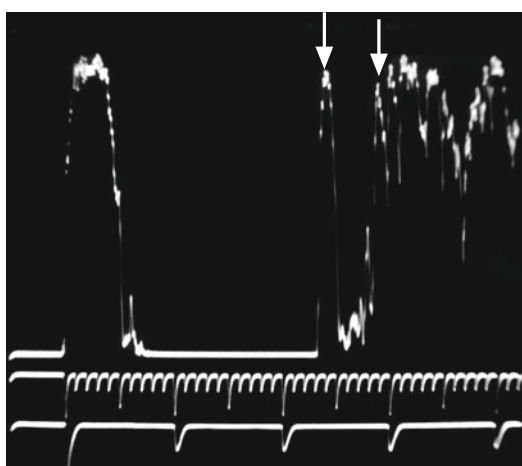

FIG. 2 A-scan of choroidal melanoma (*first vertical arrow at tumor surface and second vertical arrow at sclera*)

This chapter contains video segments that can be found by accessing the following link: <http://www.springerimages.com/videos/978-1-4614-7081-6>.

# Case Study 23

## Retinoblastoma

TM is a 2-year-old child who had been examined by her local ophthalmologist and suspected to have an intraocular tumor on indirect ophthalmoscopy. She was referred to a pediatric ophthalmologist for an examination under anesthesia and echography. Ultrasound was performed through closed lids, and the initial impression was that of a small irregularly reflective lesion that was in the extreme inferior periphery near the ciliary body. The differential diagnosis included a diktyoma (medulloepithelioma) because of this apparently anterior location. Indirect ophthalmoscopy using a cotton tip applicator to rotate the globe was then performed, and the lesion was seen to be just inferior to the equator. This immediately made the diagnosis of diktyoma untenable and retinoblastoma much more likely. The child had a marked Bell's phenomenon while asleep, and the eye had rotated superiorly, which rotated the lesion quite inferiorly, resulting in the erroneous localization by echography (Fig. 1).

It is important to perform the ultrasound examination of the eye in a systematic and consistent manner. Unsuspected pathology can only be detected by such an approach.

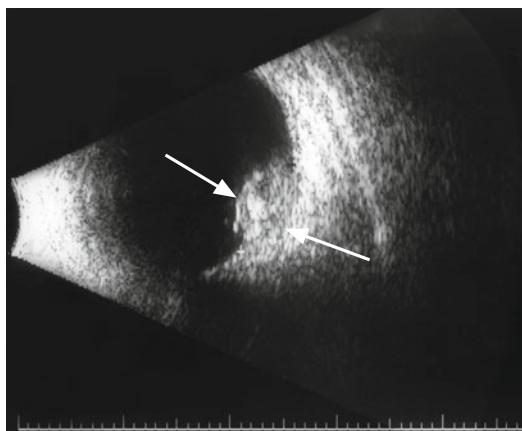

FIG. 1 Retinoblastoma (*first arrow at tumor surface and second arrow at sclera*)

# Case Study 24

## Shallow Retinal Detachment

MK is a 49-year-old Indonesian woman who presented with the complaint of pain around her right eye. There was moderate tenderness to palpation of her superior orbit, and mild episcleral injection was noted in the deep superior fornix when she looked inferiorly with maximal effort. Echography was performed with particular attention to the superior orbit, but no abnormality

was noted. However, a thorough eight-quadrant B-scan of the globe revealed a shallow nasal retinal detachment that would have been missed if such a systematic approach had not been used (Fig. 1).

The systematic examination of areas of the globe and orbit not directly related to the patient's complaints can detect significant pathology.

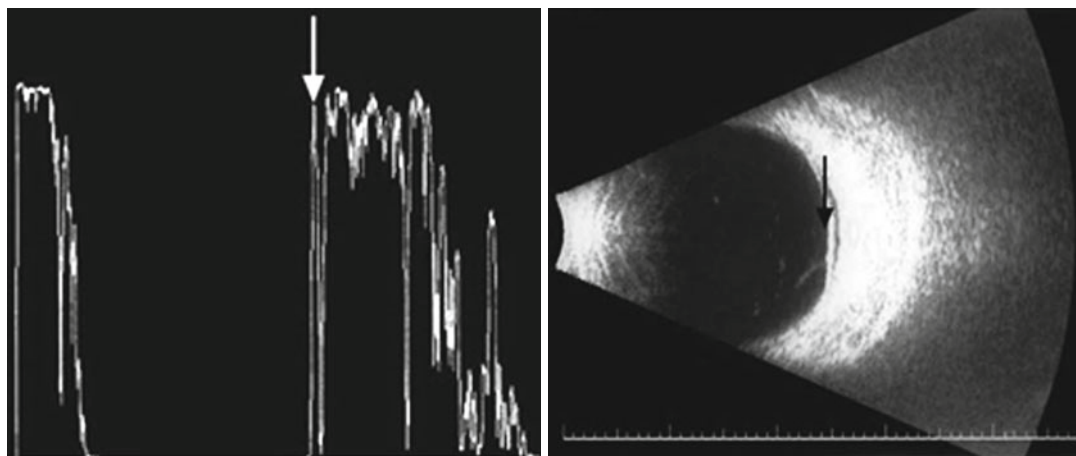

FIG. 1 *Left*: A-scan of shallow retinal detachment (*vertical arrow*). *Right*: B-scan of the detachment (*vertical arrow*)

# Case Study 25

## Pleomorphic Adenoma of Lacrimal Gland

SS is a 72-year-old woman who experienced intermittent tearing of her left eye for several months. She was given a prescription for antihistamines by her primary care doctor without relief of her symptoms. She consulted an optometrist who referred her to an oculoplastic surgeon for surgical correction of the problem. He diagnosed a partial nasolacrimal duct obstruction and recommended surgery. However, she was reluctant to undergo an operation and decided to wait with the hope that the situation would spontaneously improve. Her symptoms worsened, and she was referred to another ophthalmologist while visiting her sister in another city. He took a careful history and elicited the symptom of some aching around her eye for over a year. Physical examination was unremarkable except for mild cataracts. A-scan was performed, and a 17-mm mass was noted in the area of the left lacrimal gland. Internal reflectivity was typical for a pleomorphic adenoma (benign mixed cell tumor) of the lacrimal gland (Fig. 1), and a CT confirmed a lacrimal mass with no bone destruction. She was referred to an orbital surgeon for an en bloc excision of the tumor.

Echography is sometimes useful in detecting associated clues that may assist in the diagnosis of

an abnormality. The echographic analysis of adjacent structures can be helpful in identifying a specific pathological process. For example, subretinal neovascularization with hemorrhage and disciform scarring is often macular in location. Careful examination of the opposite eye with B-scan at high gain may detect subtle macular thickening that supports the diagnosis of the “wet” form of macular degeneration.

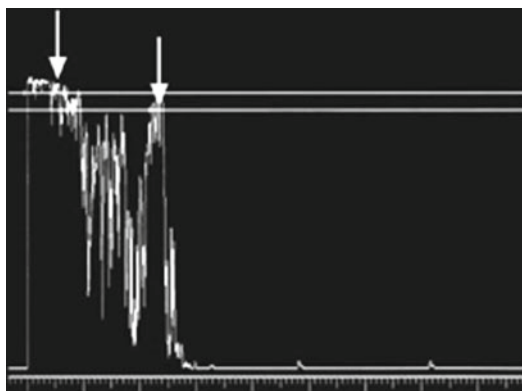

FIG. 1 A-scan of pleomorphic adenoma (vertical arrows)



# Case Study 26

## Subretinal Hemorrhage

BJ is a 68-year-old man who presented with complaints of a sudden decrease in vision in his right eye. Vision in that eye was 20/200 and in the left eye was 20/20-2. Clinical examination found a large subretinal hemorrhage. A malignant tumor such as choroidal melanoma could not be ruled out. The other eye was found to have some subtle macular pigment changes but no grossly detectable thickening.

Echography was performed with B-scan demonstrating an elevated echodense macular lesion with an irregular surface (Fig. 1). A-scan revealed irregular internal structure with moderate vascularity (Fig. 2). Careful inspection of the opposite eye by high-gain B-scan showed some irregular slight macular thickening that was suggestive of mild macular degeneration (Fig. 3). This weighted the differential diagnosis towards subretinal neovascularization of the right eye with acute hemorrhage as opposed to a tumor. Echography was repeated

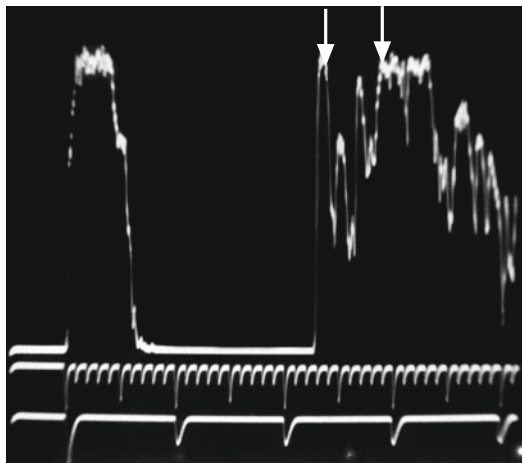

FIG. 2 A-scan of the same lesion (arrows)

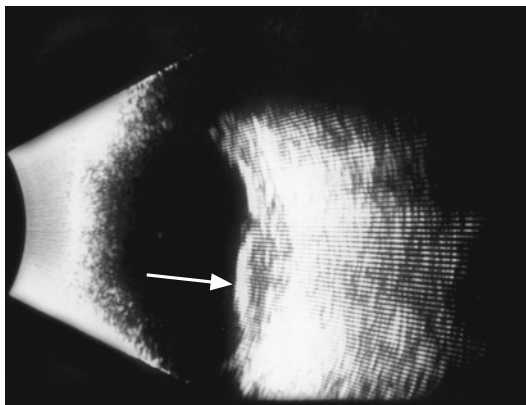

FIG. 1 B-scan of subretinal disciform lesion (arrow)

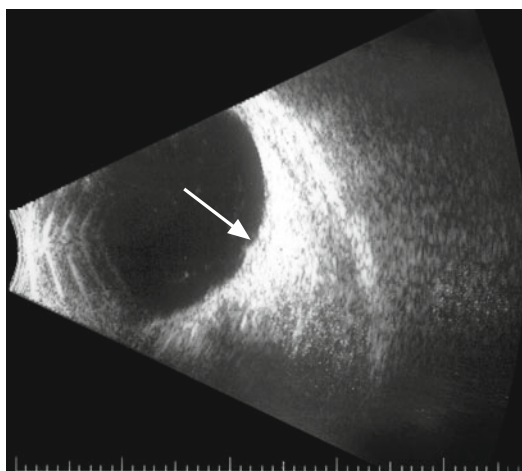

FIG. 3 B-scan of macular thickening (arrow)



in a month and demonstrated reduced thickening of the submacular process and higher reflectivity consistent with gliotic scarring (Fig. 4). These changes continued over several months, and serial echograms documented the progressive decrease in thickness.

Other ocular conditions that can be diagnosed with the examination of associated structures by echography include inflammatory processes such as posterior scleritis. This entity can simulate a neoplasm, but there will usually be infiltration of other tissues, such as subtenon's space or adjacent extraocular muscle tendons, that would be very unlikely with a focal choroidal malignancy.

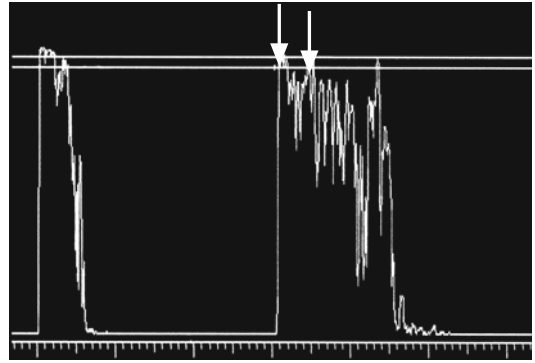

FIG. 4 A-scan of gliotic subretinal scar (*arrows*)

# Case Study 27

## Posterior Scleritis

MH is a 21-year-old man who complained of pain behind his left eye and reduction in vision. Examination found a slightly elevated lesion temporal to the macula. A malignant tumor was included among the diagnostic possibilities. B-scan revealed choroidal and lateral rectus tendon thickening (Fig. 1). This picture was felt most consistent with posterior scleritis with involvement of the lateral rectus tendon, and the patient responded rapidly to a tapering dose of prednisone.

Suspicious conjunctival lesions can sometimes be associated with intraocular or orbital processes.

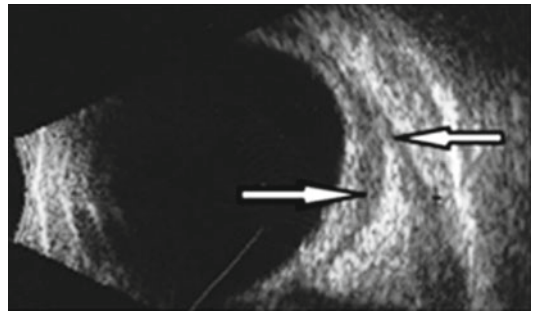

FIG. 1 B-scan of subtenon's lucency (*first arrow*) with adjacent lateral rectus tendon thickening (*second arrow*)

# Case Study 28

## Lymphoma of Extraocular Muscles

AA is a 75-year-old woman who presented with a fleshy temporal conjunctival lesion that had been enlarging over several months. It was initially diagnosed as a pterygium, but echography was performed and revealed low reflective thickening of the lateral rectus muscle (Fig. 1). The differential diagnosis included orbital lymphoma that was confirmed on biopsy.

Malignant processes can be associated with subtle abnormalities in other areas of the eye. Vitreous seeding can occur adjacent to the lesion with opacities detectable on A- and B-scan (Fig. 2). Multiple tumors can occur with the spread of metastatic lesions, and these can be difficult to see clinically, but echography may detect them (Fig. 3). The other eye should be carefully scanned to detect clinically occult metastatic tumors.

Such helpful clues may be subtle and only discovered because a methodical and systematic approach has been used in the echographic examination.

The extraocular muscles are more homogenous in internal structure than the surrounding orbital tissue, so the echo reflectivity becomes relatively low compared to the surrounding orbital tissue as does the optic nerve as displayed on the echogram.

The optic nerve is formed as the one million nerve fibers originating from the retinal inner nerve fiber layer. It then leaves the eye and travels through the posterior orbit, exits through the optic foramen, and

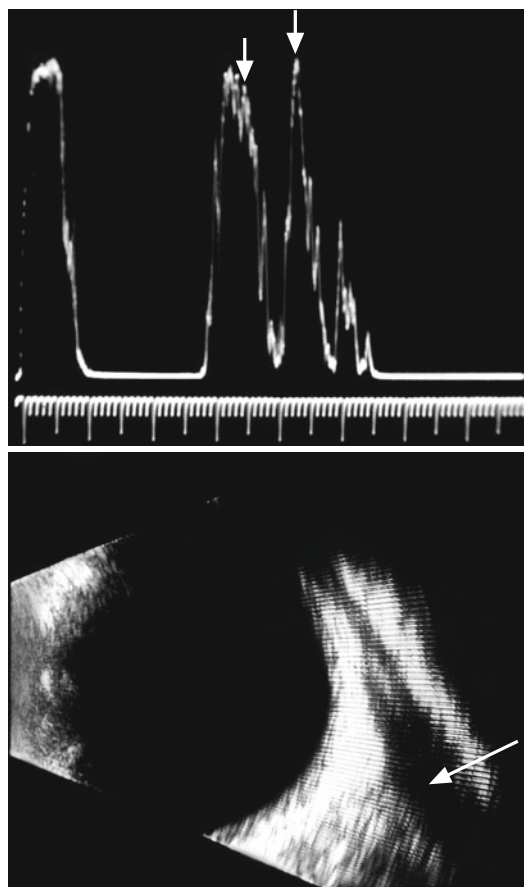

FIG. 1 *Top*: A-scan of lymphoma of lateral rectus muscle (arrows). *Bottom*: B-scan of muscle (arrow)

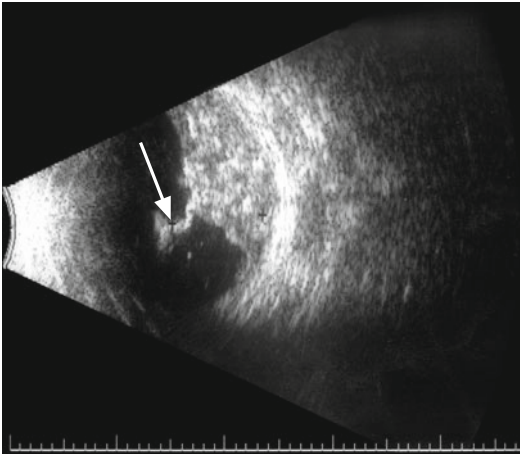

FIG. 2 B-scan of vitreous opacities adjacent to intraocular tumor (*arrow*)

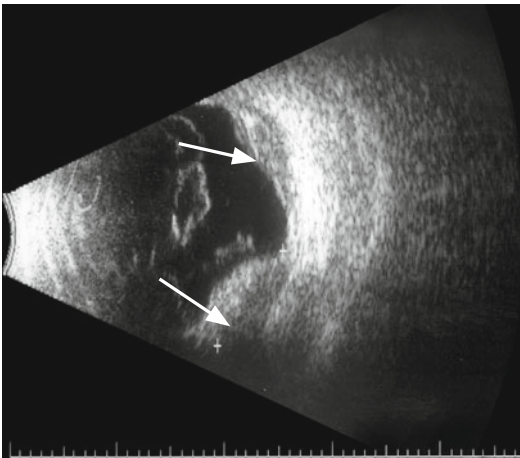

FIG. 3 B-scan of multiple tumors (*arrows*)

joins fibers from the contralateral nerve at the optic chiasm just above the pituitary gland. The same dural

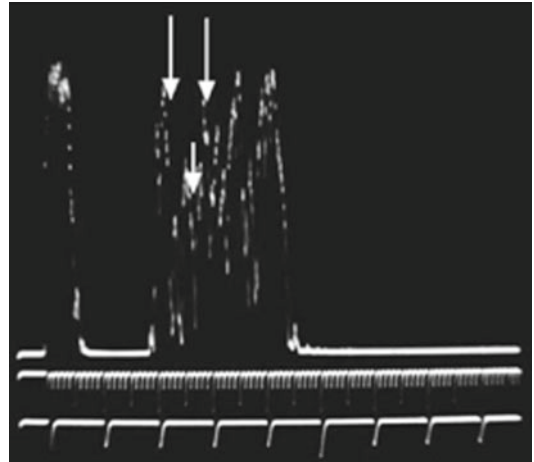

FIG. 4 A-scan of optic nerve "sheath sign" (*vertical arrows*). Optic nerve parenchyma (*small arrow*)

sheath that envelops the brain encases it. The dura fuses with the sclera as the nerve exits the eye through the fibrous matrix called the lamina cribrosa. There is a potential space between the pia layer that covers the nerve substance and the dura that contains a very thin layer of cerebrospinal fluid (CSF).

In some cases of papilledema, the CSF is increased around the nerve and is detectable on the A-scan. Ossoinig described the "sheath sign" [21] that is present when this space is identifiable (Fig. 4). The 30° test consists of first measuring the sheath-to-sheath distance in primary gaze and then having the patient abduct the eye about 30°. The intersheath distance is then remeasured, and it is concluded that excess CSF is present if this measurement decreases by more than 20 % from that in primary gaze. This is probably due to a compressive thinning of the intrasheath fluid as the nerve is put on stretch in abduction.

# Case Study 29

## Optic Nerves in Pseudotumor Cerebri

AC is a 25-year-old woman with a history of headaches that had worsened in the past few months. She was moderately obese but otherwise had a normal medical history. Examination revealed moderate optic disc elevation bilaterally. An MRI scan was reported as normal. She refused lumbar puncture and was therefore referred for echography to quantitate the optic nerve. A-scan measured the sheath-to-sheath diameter of the right optic nerve to be 4.5 mm and the left as 4.8 mm in primary gaze. The right nerve was remeasured in abduction to be 3.5 mm and the left to be 3.6 mm (Fig. 1). She was diagnosed with pseudotumor cerebri on this basis and begun on oral Diamox and a program of weight reduction.

Thickening of the nerve from solid pathological processes, such as optic nerve glioma, meningioma, or cellular infiltration as in lymphoma, results in unchanged sheath-to-sheath measurements on the 30° test.

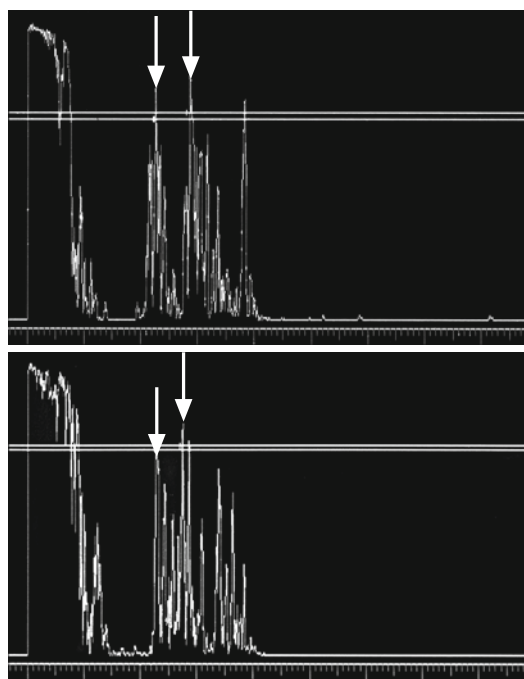

FIG. 1 *Top*: A-scan of thickened optic nerve sheath in pseudotumor cerebri (vertical arrows). *Bottom*: after 30° test (vertical arrows)

# Case Study 30

## Lymphoma of the Optic Nerves

SJ was a 75-year-old man who had a history of non-Hodgkin's lymphoma that had been in remission for several years after completing a course of chemotherapy. He presented to his oncologist with rapid vision loss in both eyes and was noted to have bilateral optic disc edema. Ophthalmic examination found vision of 20/200 OD and 20/400 OS. Bilateral disc swelling and some venous engorgement were noted.

Computed tomography scan showed moderate thickening of both optic nerves. A-scan measured the right optic nerve thickness to be 6.2 mm and the left to be 5.8 mm in primary gaze (Fig. 1). A 30° test was performed, and there was insignificant change in the thickness of both nerves. This was felt to be consistent with solid infiltration of the nerves with the differential, including lymphomatous invasion of the nerve sheaths. A lumbar puncture was performed, and monoclonal B-cell lymphocytes were found in the spinal fluid. The diagnosis of central nervous system (CNS) lymphoma was made. A course of radiotherapy was initiated, and the patient responded with dramatic improvement in his vision to the 20/25 level bilaterally. He expired from his disease within 6 months but maintained functional vision until his death.

B-scan examination of the optic nerve is most useful at the intraocular portion anterior to the lamina cribrosa, while measurements of the nerve diameter behind the globe are less accurate than those of the A-scan [22]. An elevated nerve head is easily seen by this modality, and the presence of calcium deposits (optic nerve head drusen) are readily detected. Calcified drusen give a high foreign body-like spike (100 % compared to the initial spike) on the A-scan (Fig. 2). Occasionally there is the false impression of calcified optic nerve head

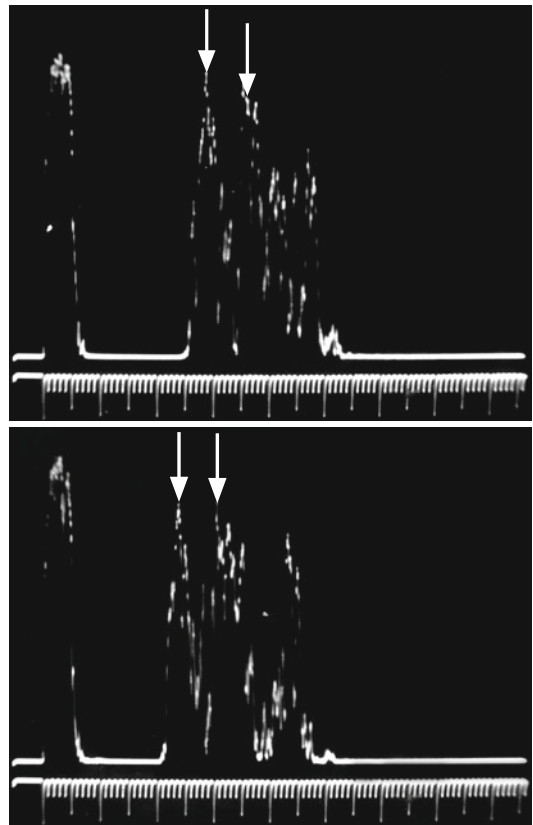

FIG. 1 Top: A-scan of solid thickening of optic nerve (vertical arrows). Bottom: after 30° test (vertical arrows)

drusen in a particular probe position. It is essential to image the nerve in other probe positions to verify this diagnosis. Occasionally, retrobulbar calcium or other echolucencies are seen such as in a phlebolith of the central retinal vein (Fig. 3) or an embolus in a central retinal artery occlusion (Fig. 4).



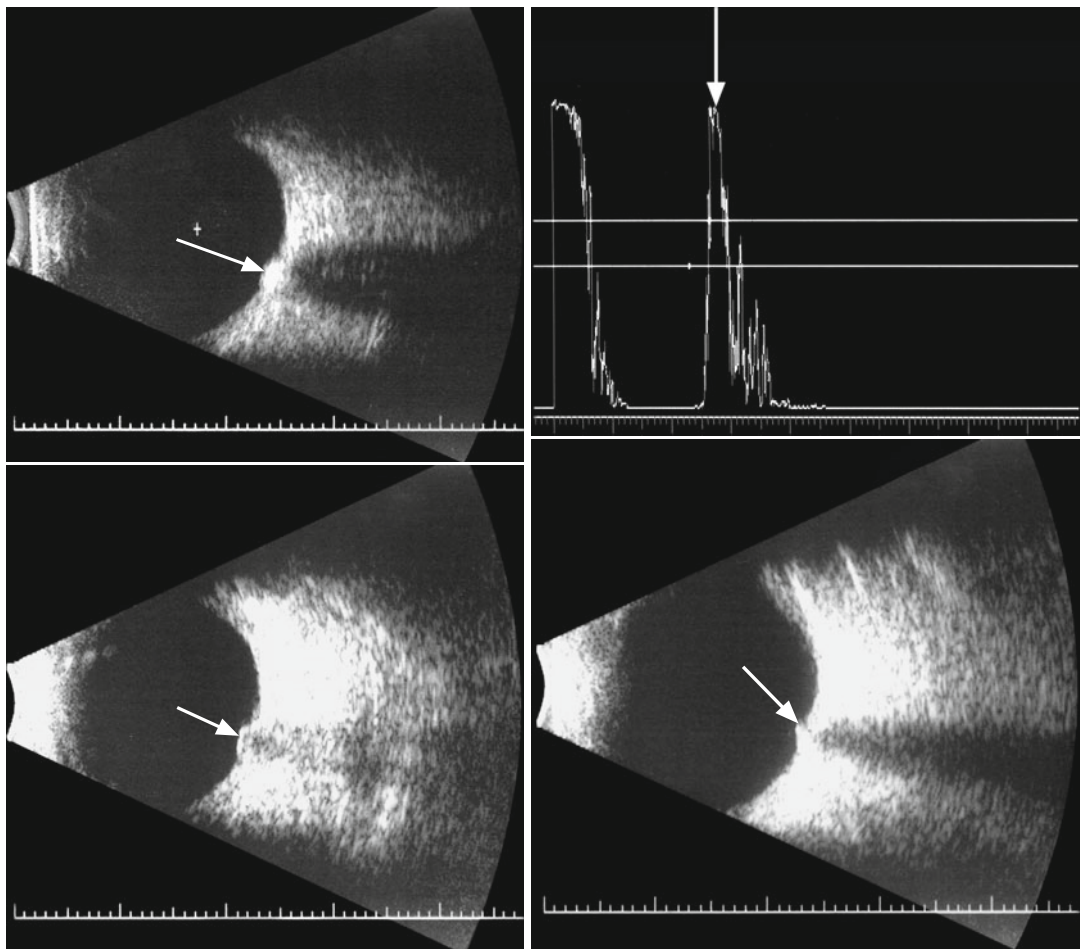

FIG. 2 Upper left: B-scan optic nerve drusen (arrow). Upper right: A-scan of drusen (arrow). Lower left: B-scan of pseudodrusen in transverse view (arrow). Lower right: B-scan of the same nerve in horizontal view (arrow)

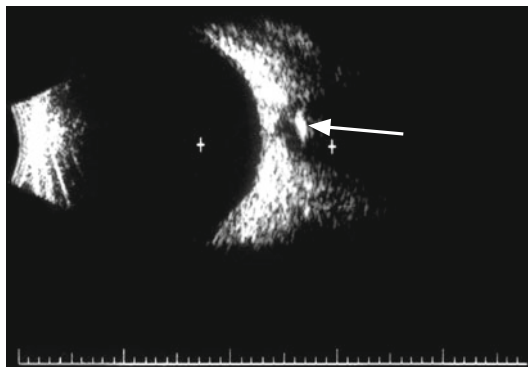

FIG. 3 B-scan of phlebolith of central retinal vein (arrow)

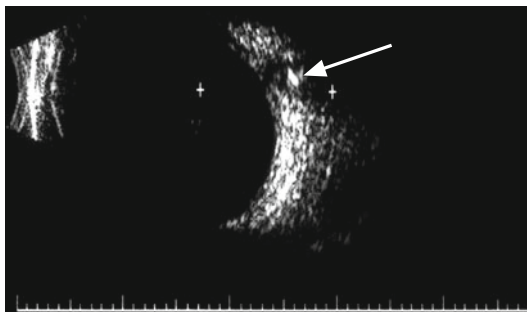

FIG. 4 B-scan of embolic material in central retinal artery (arrow)

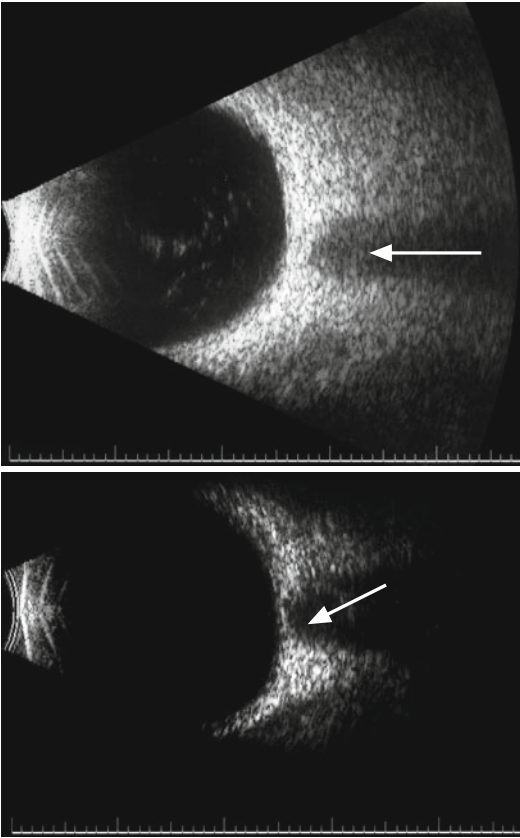

FIG. 5 *Top*: B-scan of normal optic nerve shadow (arrow).  
*Bottom*: B-scan of nerve shadow at reduced gain (arrow)

The optic nerve shadow on the B-scan (Fig. 5) can appear narrower or wider as the gain is increased and decreased. Small children will sometimes have a bulbous appearance to the optic nerve shadow behind the globe (Fig. 6). This

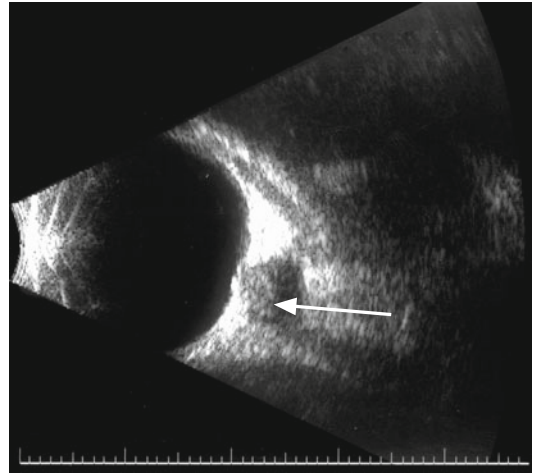

FIG. 6 B-scan of bulbous optic nerve shadow in an infant (arrow)

appearance can simulate increased nerve thickness caused by a solid tumor or increased nerve sheath cerebrospinal fluid as in optic nerve hygroma. Such pathology can be ruled out by imaging the retrobulbar nerve with the A-scan and measuring the sheath-to-sheath diameter (normally under 2.5 mm).

Echography allows a noninvasive study of normal and abnormal tissues at high resolution. Systematic examination techniques insure that most pathological processes will be imaged providing unique information that is not obtainable by CT and MRI scans. The ability of the A-scan to quantitate and display internal features of structures in the globe and orbit is a powerful addition to the topographical display of the B-scan.

# Part III

## Eye Pain

One of the most common patient complaints in a general ophthalmic practice is pain in or around the eye. The starting point in the evaluation of this symptom is a thorough history. The patient must be given time while the examiner attentively listens to the narrative. A careful physical examination is then performed with detailed attention to ocular and periocular structures as directed by the history. The examination starts with an overview of the whole patient. Non-ocular clues, such as acne rosacea or vitiligo (patches of depigmented skin), can aid the diagnosis. The slit lamp is an indispensable tool to evaluate the anterior segment for a multitude of conditions causing pain from the superficial

punctuate keratopathy of keratoconjunctivitis sicca to a chronic smoldering iritis. The ophthalmoscope (direct and indirect) is equally useful in the inspection of the posterior segment from the optic nerve head to the pars plana. The addition of echography to the clinician's armamentarium greatly expands the ability to determine the source of the patient's pain.

The largest category of eye pain includes the "itis" which includes inflammatory conditions such as iritis, scleritis, and myositis. Other causes include trauma, orbital bone involvement by neoplasms or sinus disease, and increased intraocular pressure.

# Case Study 31

## Untreated MM

AA is a 66-year-old man who was found to have a 2.47-mm thick choroidal lesion in the right temporal fundus in 1996. Based on low and regular A-scan reflectivity, it was diagnosed as a small melanoma. He was lost to follow up until July 2010 when he presented with the complaint of a shadow in his vision. The tumor had now grown to 7.75 mm in thickness and had a mushrooming appearance on B-scan. He was strongly advised to have a radioactive plaque treatment, but he deferred and sought out an alternative medical practitioner and underwent herbal therapy. He was seen 6 months later with echographic documentation of further growth in the tumor (Fig. 1). He presented to the clinic in April of 2011 with increasingly severe pain in the eye, and ultrasound revealed that the tumor now filled the globe (Fig. 2). He had developed rubeosis iridis and had an intraocular pressure of 58 mm. He

continued to refuse appropriate treatment and was diagnosed with metastatic tumor to the liver and lungs 6 months later and died shortly afterwards.

Academic centers are often the tertiary stop on the patient's search to find the cause of life-impacting ocular pain. They generally utilize the full armamentarium of an impressive array of diagnostic testing, which increasingly includes sophisticated and expensive radiologic modalities. It is very advantageous in terms of time and money if the patient's first contact with the medical system results in a correct diagnosis with the institution of proper therapy. The gatekeeper comprehensive ophthalmologist has the opportunity to intervene at an early stage and start the patient on the road to recovery.

However, many of the symptoms under the general classification of eye pain (aching, throbbing,

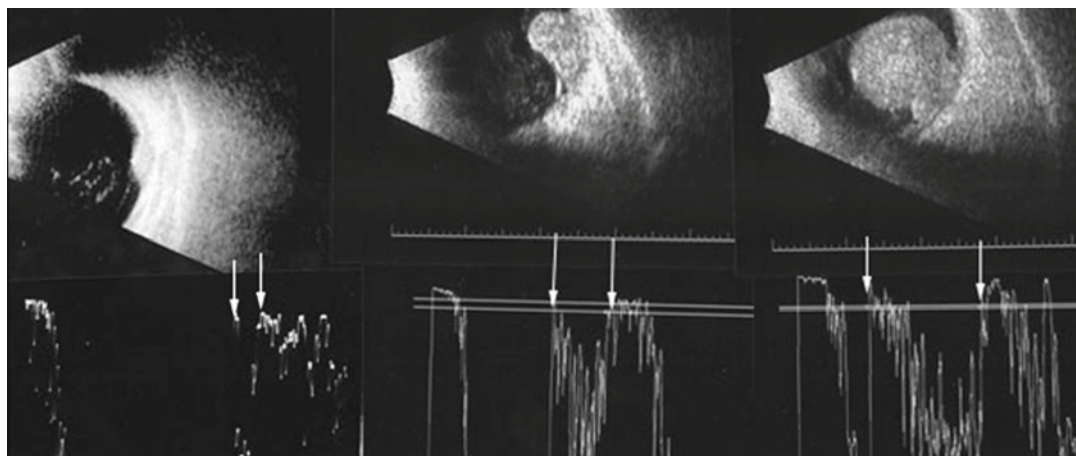

FIG. 1 Sequential echograms of growing melanoma A-scan of tumor surface (*first arrows*) and sclera (*second arrows*)

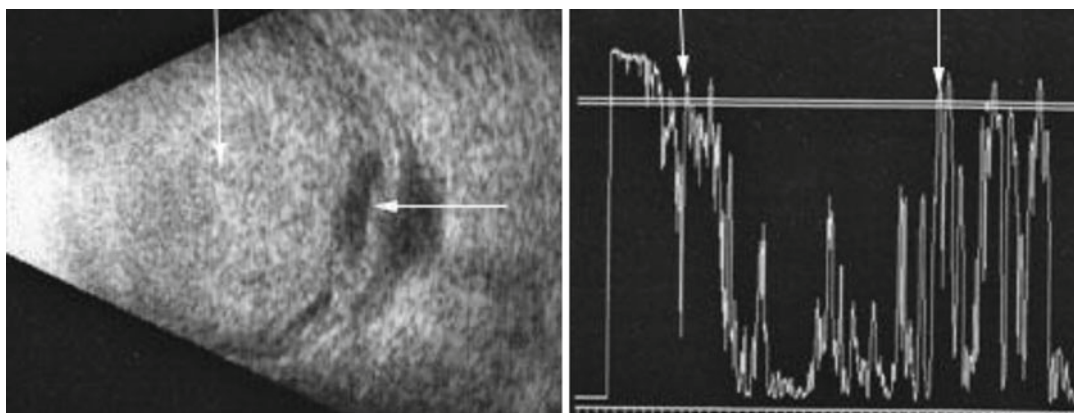

FIG. 2 *Left: B-scan of melanoma (first arrow) and retinal detachment (second arrow). Right: A-scan of tumor surface (first arrow) and retinal detachment (second arrow)*

pressure, etc.) ultimately cannot be found to have a cause by current diagnostic technology. This may change as advances occur in techniques. For example, the diagnosis of orbital myositis was rarely made before the application of echographic and, later, CT in the mid- to late 1970s. The exclusion of treatable pathology is almost as important as its detection. Patients with chronic complaints of a mostly subjective basis can consume valuable and limited medical resources as they move from doctor to doctor and undergo multiple diagnostic work-ups. Echography in the primary eye care setting can provide reassurance to both clinician and patient that there is nothing seriously wrong and there is not a need to pursue other tests unless the symptoms become more specific for a disease process.

It is important to follow a systematic approach in the evaluation of a patient with eye pain. The basic principles of a careful history and physical examination are as important now as they were in the days of Hippocrates. The overreliance on diagnostic technology is a trap into which many students of the medical sciences fall. The pressures on the practitioner to see a large number of patients a day in managed care settings make it seem easier to order a test or send for a specialty consultation than to give full attention to the patient and really listen to what he is saying. One study found that the average patient is interrupted every 16–18 s by the doctor as the history is being elicited [23]. If the patient is allowed to tell his story, it generally takes less than a couple of minutes, and valuable insights may be gained that otherwise would not be appreciated.

Ocular pain should be analyzed as to its character, location, onset, intensity, and duration. This approach is generally applicable to any body system, and it directs the subsequent examination in the appropriate direction. A helpful open-ended question is: “What do you think is causing your pain?” The patient has usually thought about it long enough to add some important insight as to etiology. Pain characterized by scratchiness or dryness is usually localized to the anterior surface of the eye. Posterior segment and orbital pathology more often cause pain of an aching or boring type. It is best to let the patient describe the pain in her own words. She should be encouraged to be as specific as possible.

The exact location of the pain can be more difficult to describe, but patients with an orbital source have a sense that it is “deep” or “behind the eye,” as opposed to the foreign body feeling that occurs with irritation of the cornea or conjunctiva. Ophthalmic pain associated with adjacent non-ocular areas can indicate a process, such as the neuralgia of herpes zoster with tingling and burning of the scalp or the tender temporal artery of giant cell arteritis. The paranasal sinuses are a frequent source of pain around the eyes. These patients often complain of a pressure feeling that is made worse when bending over or bearing down. The absence of drainage from the sinuses into the nose or throat does not rule out sinus disease. Blocked sinus ostia can result in fluid buildup resulting in pressure pain. Echography provides a rapid office screening test for sinus disease.

The onset of pain defines the acuteness of the problem. A sudden onset is more typical of an acute inflammatory process than a slowly growing orbital tumor. Many patients describe sharp, shooting pains that last only a few seconds and come sporadically. This symptom often has no detectable cause after a clinical examination. The patient can be invited to return to the office if the duration of the pain increases enough to allow examination during the time of its occurrence. Pain that is increasing in severity and duration over time is more concerning and merits a second look by the practitioner.

The patient is also asked to grade the pain on a 1-to-10 scale. The ten of posterior scleritis is generally much more severe than the four or five of retrobulbar neuritis. It is helpful to ask a family member for input. The wife of the stoic rancher will contradict his dismissal of a “little aching” and volunteer that it is a severe problem that keeps him awake half of the night. The mother of the incessantly complaining teenager may interject that “she suffers from the princess and the pea syndrome” and complains about every little ache and pain.

The duration is correlated to the yield of diagnostic testing. Pain that occurs off and on for years often results in negative or equivocal results after diagnostic testing versus discomfort that is more recent and less episodic. With less severe and more chronic pain, it is helpful to ask a spouse or other family member how long the patient has com-

plained about the pain. Old medical records should be obtained. If the patient has had the same discomfort for 5 years instead of the several months that he remembered in the history, it suggests less severe disease.

The examination of structures including the posterior sclera is certainly more dependent on ancillary testing than those anteriorly, but diagnostic clues can be gathered by careful inspection and palpation. For example, the patient is instructed to look as far inferiorly as possible, and the upper lid is elevated to reveal the anterior aspect of processes involving the lacrimal gland or superior rectus and superior oblique tendons. The palpating finger is gently pressed into the area of the lacrimal sac to check for a firm nodule suggestive of a tumor as the cause for the patient’s symptoms of epiphora.

This area of the body is unique with its anatomic and physiologic interconnections of nerves, muscles, and optical structures. Eye pain can be one of the most severe types of discomfort in the human body because of its exquisitely sensitive afferent fifth nerve supply. This distress is amplified by a very real psychological overlay. Many people view sight as the most precious of the body’s senses, and the fear of its total or even partial loss can be overwhelming.

Increased intraocular pressure can be a source of ocular pain. The exact level of pressure to cause pain varies from person to person, but its severity is often correlated to the rapidity of onset.



# Case Study 32

## Secluded Pupil

AA is a 56-year-old Asian woman who presented with pain and loss of vision in her left eye. The history was hard to determine with accuracy, but she felt that it had all occurred within the past couple of weeks. Examination found bare light perception in that eye and in inflamed eye with 2+ conjunctival injection and moderate corneal edema. The anterior chamber could not be visualized centrally but appeared quite shallow peripherally. Intraocular pressure was recorded as 53 mm in that eye. Echography showed a normal posterior segment, but immersion scan with a 20-MHz probe showed a secluded pupil with iris bombe (Fig. 1) and a large intumescent lens. Peripheral iridotomies were performed with some deepening of the anterior chamber and reduction of pressure to 27 mm.

A chronic aching pain in the eye can be caused by a sulcus-fixated intraocular lens. This is especially true with single-piece acrylic lenses.

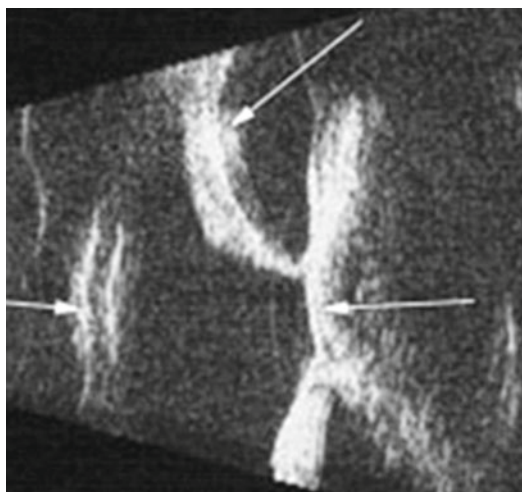

FIG. 1 Cornea (*first arrow*), iris bombe (*second arrow*), and anterior lens capsule (*third arrow*)

# Case Study 33

## UGH Syndrome

AA is a 76-year-old woman who had undergone cataract surgery on her left eye 9 months previous to her presentation with symptoms of a chronic aching feeling in that eye. The operative report was reviewed, and it was noted that there had been a posterior capsular tear with the implantation of a single-piece acrylic IOL in the ciliary sulcus. Examination showed intraocular pressure of 25 mm and low-grade iritis which responded to topical steroids but recurred every time the drops were stopped. Ultrasound biomicroscopy demonstrated contact of

the lens haptic with the iris (Fig. 1). She was diagnosed with the UGH (uveitis–glaucoma–hyphema) syndrome and was scheduled for lens replacement.

The orbit and paraorbital cavities are often the source of eye pain. This tends to be more of an aching or pressure feeling than the sharp or scratchy pain of anterior segment problems. Normally the sinuses are air-filled which blocks the transmission of ultrasound signals, but the presence of fluid or solid tissue such as polyps or tumors can result in reflection of the sound beam.

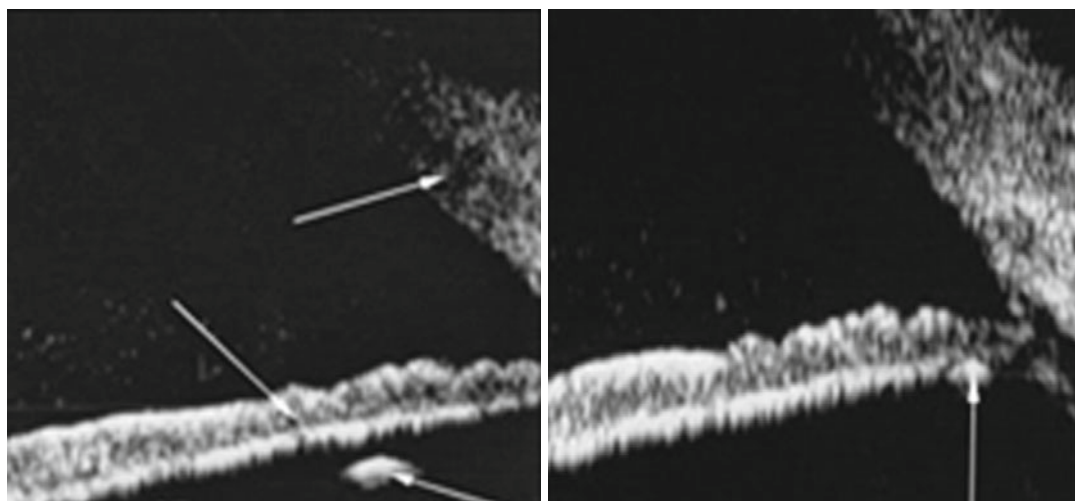

FIG. 1 *Left*: cornea (*top arrow*), iris (*middle arrow*), and cross section of IOL haptic (*bottom arrow*). *Right*: haptic touching the iris (*arrow*)

# Case Study 34

## Mild Sinusitis

SH is a 52-year-old woman with a history of shooting pains around her left eye for several years. She stated that the episodes lasted 10–20 s and occurred several times a day. She felt they were increasing over the past few months and was quite concerned about them especially because she “had a sister who went blind from something wrong with the nerves to her eyes.” She had been to several doctors regarding this complaint over the past year and had undergone CT scanning with no diagnosis being offered. She had been given various eyedrops to try, including artificial tears, various anti-inflammatory agents, and antibiotic drops with no reduction of her symptoms. Examination was unremarkable with 20/20 uncorrected vision and normal slit-lamp and fundus examination.

Echography was performed and demonstrated only a few signals from the ethmoid sinus complexes, suggestive of mild mucous membrane swelling (Fig. 1). The patient was informed that this may be the cause of some of her symptoms, and she was begun on steroid nasal sprays. More importantly she was reassured that there was no detectable serious cause of her symptoms, and she was not going blind like her sister. She seemed greatly relieved by this explanation, and a follow-up call to her in 6 months found that the level of her ocular symptoms had decreased.

Headache complaints are so common in ophthalmologic practice that a systematic approach must be taken to avoid overutilizing expensive radiologic techniques. A careful history is essential. Questions are directed to duration and severity of the complaint with special attention to a recent change in pattern. Headaches that wake up the patient at night or are present first thing in the

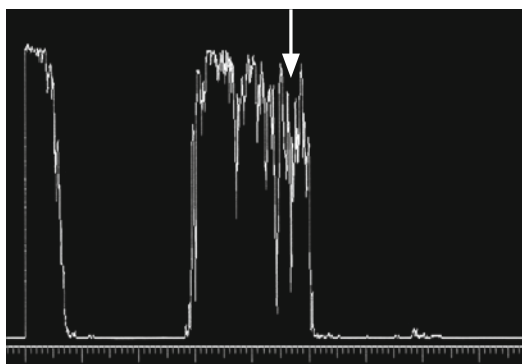

FIG. 1 A-scan of thickened mucous membranes (arrow)

morning are more concerning than those that appear after hours on the computer or on an especially stressful day at work. Increasing severity and frequency of headaches are associated with serious pathology in a significant number of cases. Such entities as compressive mass lesions, intracranial aneurysms, and dangerously high blood pressure must be considered.

High blood pressure can be immediately eliminated as a cause of headache and ocular pain at the time of the office visit. Every eye practitioner should have a blood pressure cuff and stethoscope readily available. A good clinician will discover several cases of uncontrolled high blood pressure a year. These patients commonly report that “I am in good control with my blood pressure medications” or even deny having high blood pressure during the history but report being on blood pressure medications when asked about their medication list. Some will state, “I just checked my blood pressure last week at the grocery store and it was okay.” The American Heart Association recently lowered the

criteria for the definition of normal blood pressure to an upper limit of 120/80. This is not just an arbitrary definition to make life harder for patients, but is based on epidemiological evidence that blood pressure higher than this value puts the patient into a hypertensive suspect group and leads to an increased risk of cardiovascular disease such as heart attack and stroke [24].

Other simple office tests in the evaluation of headaches include palpation around the eye and periocular area for tenderness. A palpably tender temporal artery is suspicious for temporal arteritis in an individual aged 70 years or older with a history of significant headaches, jaw claudication, and amaurosis fugax. Tenderness in the area of the lacrimal gland is suggestive of inflammation or malignancy. One of the causes of a tender eyeball can be the ocular ischemic syndrome. In this entity,

subtotal occlusion of the external carotid or common carotid artery can result in ischemia to the globe with pain and tenderness.

The optic disc should be carefully evaluated for papilledema. Obscuration of vessels on the disc with engorgement and splinter hemorrhage is highly suspicious for increased intracranial pressure. Echography is a test that can easily be performed in the office to evaluate the optic nerve head for calcified drusen and the retrobulbar nerve for increased sheath fluid. In the 30° test, the nerve is measured in the primary position and remeasured as the patient abducts the eye 30°. A reduction of more than 20 % in thickness is suggestive of increased fluid around the nerve consistent with papilledema. The most common cause of such increased nerve sheath fluid is pseudotumor cerebri.

# Case Study 35

## Optic Nerves in Pseudotumor Cerebri

JB is a 42-year-old woman with a history of obesity and increasingly severe headaches over several months. She also complained of transient grayouts of vision in her right eye when she stood up. These had increased over a month to several times a day and lasted 15–25 s at a time. Examination by an ophthalmologist documented mild elevation of the right optic nerve more than the left and blurring of both disc margins.

Echography was performed and no calcified drusen were detected. The right optic nerve measured 5.4 mm in primary gaze with a reduction to 3.8 mm on the 30° test (Fig. 1). The left nerve measured 4.5 mm with a borderline change to 3.7 mm on the 30° test. This was felt to be consistent with pseudotumor cerebri (idiopathic intracranial hypertension or ICH), and the patient was referred for neurological evaluation. A spinal tap found increased opening

pressure, and this coupled with a normal MRI scan supported the diagnosis of ICH.

Headaches and pains around the eyes are not infrequently related to various kinds of sinus disease. The close proximity of the paranasal sinuses to the orbit and the relatively thin bones that separate the sinus cavities from the orbital tissue can result in sinus abnormalities causing the patient's complaints. The classic symptoms and signs of sinusitis include pressure pain around the eyes that is made worse on bending over or bearing down and focal tenderness directly over the involved sinus. There can be atypical variations, however, with eye pain as the main complaint. Occasionally sinus disease is related to such painful orbital conditions as myositis or optic neuritis.

These cavities in the head are normally air filled, which blocks the penetration of the

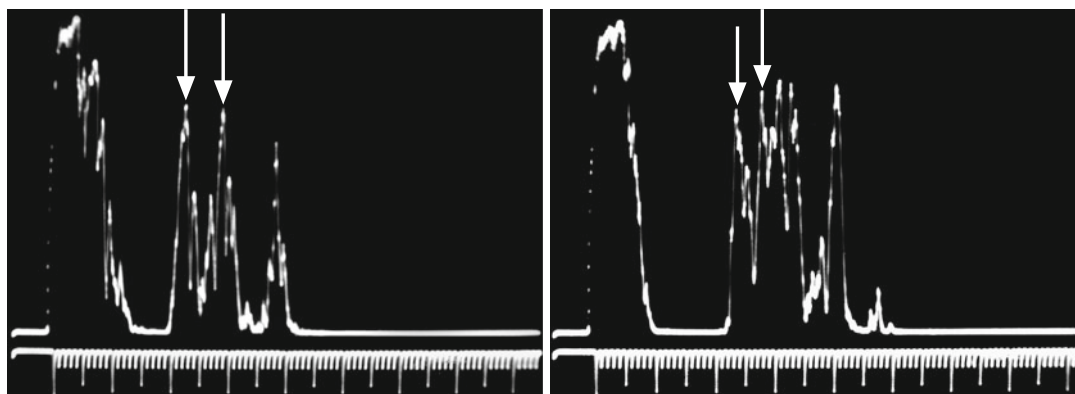

FIG. 1 *Left:* A-scan of thickened optic nerve (vertical arrows). *Right:* reduction in thickness after 30° (vertical arrows)

high-frequency sound waves generated by the A-scan. The detection of signals on A-scan examination indicates something in the sinus besides air, such as mucous membrane swelling, fluid, or polyp formation, although it is relatively common to see one or two spikes from the area of the ethmoid sinus in normal individuals with no other evidence of sinus disease. This is probably from a nondiseased ethmoid air cell that reflects the signal because of its size or orientation with respect to the sound beam (Fig. 2). Sinus pathology can be further evaluated by CT scanning after detection by the A-scan if it is extensive.

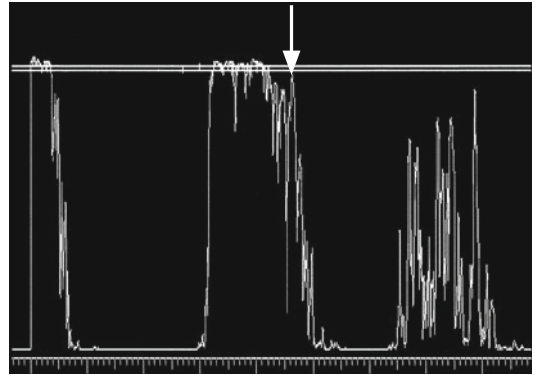

FIG. 2 A-scan of ethmoid sinus air cell (*arrow*)



# Case Study 36

## Sinus Polyp

CL is a 23-year-old woman who experienced intermittent aching around her left eye for several months. It had recently become more constant and was severe enough to wake her from a sound sleep on two occasions. Her primary care doctor had ordered a set of sinus x-rays that were reported as normal. He prescribed pain pills and suggested she consult an eye doctor if her symptoms worsened. She continued to have symptoms and was evaluated by an ophthalmologist who performed a complete eye examination with no objective findings to explain her pain.

He performed an A-scan in the office that revealed moderate left maxillary sinus signals most consistent with a solid lesion, such as a polyp, and mild ethmoid signals suggestive of mucous membrane swelling (Fig. 1). She was put on a course of antibiotics and decongestants and referred for a CT scan. Her symptoms improved, and the CT confirmed a polyp in the left maxillary sinus. She was told to make an appointment with an ear, nose, and throat (ENT) doctor for surgical removal of the polyp if her symptoms recurred and were bothersome to her.

The paranasal sinuses can be seen on both transocular (through the globe) and paraocular (bypassing the globe) ultrasound examination. The ethmoid sinus complex is most easily examined by transocular A-scan. The probe is placed temporally on the globe, usually with the eyelids closed. This position provides unimpeded access to the sinus without interference from the brow or nose. The eye acts as an acoustic window to allow excellent transmittance of the signal. Normally the thin medial wall of the sinus, the lamina papyracea, is displayed as a high reflective spike (Fig. 2), and the air-filled

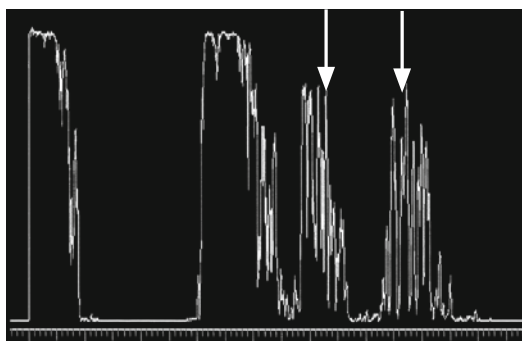

FIG. 1 A-scan of maxillary polyp (*first arrow*). Multiple signals (*second arrow*)

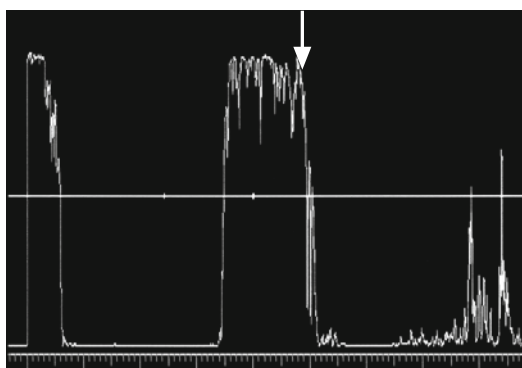

FIG. 2 A-scan of lamina papyracea (*arrow*)

sinus that it bounds serves as a barrier to the penetration and propagation of high-frequency sound.

Abnormalities of these sinuses can also be detected on the paraocular examination. For the ethmoids, the A-scan probe is placed medial to the globe and directed towards the ethmoid complex.

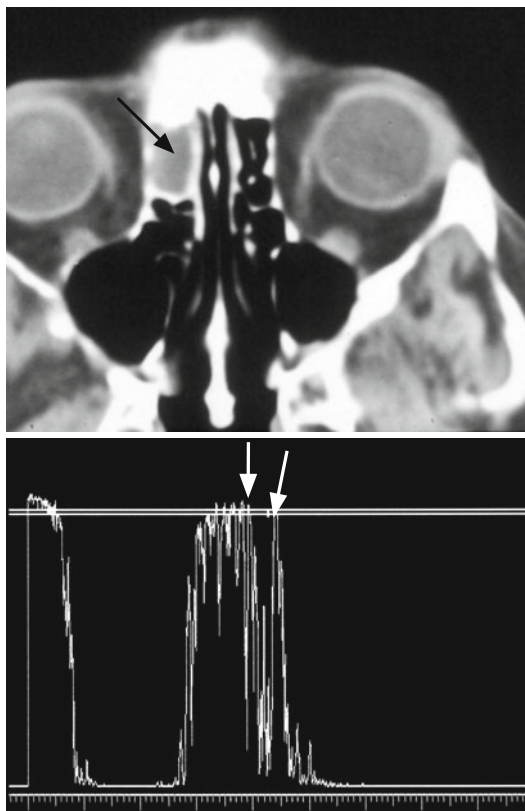

FIG. 3 *Top*: CT scan of ethmoid opacity (*arrow*). *Bottom*: A-scan of orbital bone (*first arrow*) and ethmoid sinus signals (*second arrow*)

The probe is swept in small movements back and forth (anterior to posterior) and up and down (superior to inferior), watching for any spikes that may occur. The presence of spikes correlates to the mucous membrane swelling, fluid, or solid lesions, such as polyps or, rarely, malignancy. The A-scan findings generally correlate to the presence of abnormalities as found on CT (Fig. 3), but radiologic studies are more specific for the extent and type of pathology.

The non-air-filled maxillary sinus can also be seen on A-scan. The probe is placed superiorly on the globe and aimed downward towards the cheek, although a prominent brow can make it somewhat difficult to aim the sound beam directly into the sinus as it passes through the eye. An alternative is

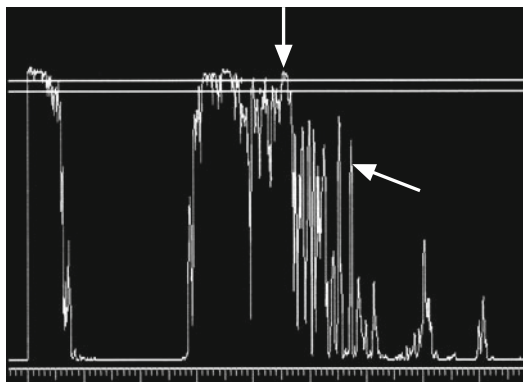

FIG. 4 A-scan of orbital bone (*first arrow*) and significant ethmoid spikes (*second arrow*)

to visualize this sinus in a paraocular view by gently inserting the probe below the globe inside the inferior orbital rim and aiming towards the sinus. The thin bone of the orbital floor will allow the transmission of the ultrasound beam and reflect signals when the sinus is not completely air filled. Significant abnormalities in this sinus can also be detected by placing the A-scan probe on the cheek under the eye with a liberal application of methylcellulose and watching for echo spikes coming from within.

The frontal sinus is rarely displayed because of its smaller size and the thick frontal bone that encloses it. It is best seen in pathological conditions by placing the probe directly over the frontal sinus just above the brow and aiming into the sinus.

Significant sinus disease usually demonstrates multiple high-amplitude A-scan signals with a decreasing amplitude, as there is some loss of sound energy as the spikes are generated more deeply within the sinus cavity (Fig. 4). In milder cases of sinusitis, a lesser number and lower height of signals is probably the result of mucous membrane swelling within the sinus, which is often clinically nonsignificant. The advantage of echography as a screening method is the ease of use and the rapidity of diagnosis.

When a patient is diagnosed with mild-to-moderate sinus disease based on A-scan criteria, it is reasonable to offer a trial of oral decongestants and nasal sprays for a week to see if the symptoms resolve.

# Case Study 37

## Ethmoid Sinusitis

AB is a 70-year-old man who had chronic pain around his left eye. He described this pain as an aching with some intermittent pressure component. He had been seen by several ophthalmologists with diagnoses ranging from allergy to dry eye. Clinical examination was basically unremarkable, and a plain film sinus x-ray had been read as normal.

Echography was performed and revealed a large number of high reflective signals from the left ethmoid complex that decreased in height towards the posterior wall of the sinus (Fig. 1). This was interpreted as a non-air-filled sinus. He was referred for ENT evaluation, but the examination was normal, and plain film sinus x-rays were reviewed by the otolaryngologist and said to be unremarkable. Finally, a sinus CT scan was performed and verified the presence of ethmoid sinus opacification (Fig. 2).

The ultrasound spikes are nonspecific, and only a CT scan can distinguish a mass in the sinus versus other pathology. Rarely, malignancy can originate in the sinuses or invade them secondarily. Such pathology would be suspected on A-scan by the intensity of signals and their depth into the sinus. There is often bone destruction with malignant processes, and this effects the A-scan by allowing deeper penetration of the sound beam into the sinus cavity than is normally detected when the bone is intact.

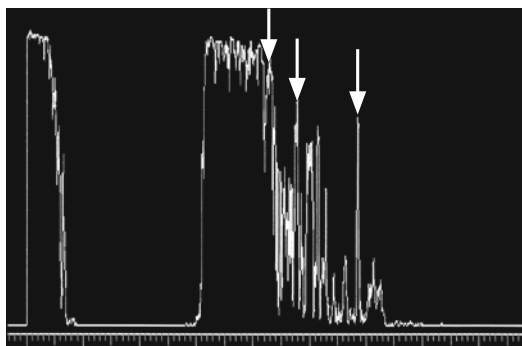

FIG. 1 A-scan of ethmoid sinusitis (vertical arrows)



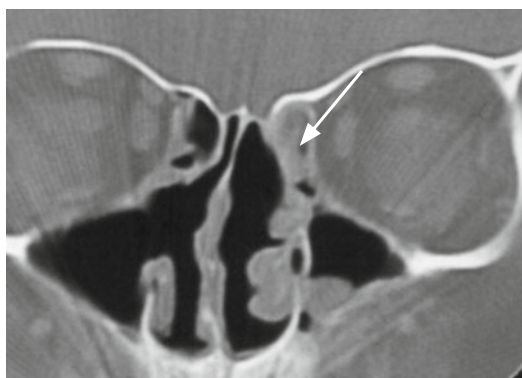

FIG. 2 CT scan of ethmoid sinus opacity (arrow)

# Case Study 38

## Sinus Melanoma

TA was an 80-year-old woman who presented with complaints of pain around her left eye. Examination found a normal right eye and a pseudophakic left eye with vision of 20/25 and lateral displacement of this eye by 3 mm. There was mild edema of the nasal lid on examination and some tenderness to palpation. She was treated with antibiotics and decongestants but returned in 2 weeks with worsening of her symptoms.

Echography demonstrated multiple high reflective spikes originating deeply within the ethmoid complex (Fig. 1). CT scan was consistent with a mass in the sinus with bone destruction (Fig. 2), and she was referred to ENT for biopsy. The pathology report stated that a primary sinus malignant melanoma had invaded the orbit. The tumor proved unresponsive to therapy, and she died from metastatic melanoma within a few months.

Bone destruction is not always a result of a malignant process. Sinus mucocoeles can erode into the orbit from the sinus with the creation of a bony defect. These are most common in the superior nasal orbit and originate from the frontal ethmoid complex. The patient may be minimally aware of the lesion in the early stages of development, but later might experience a dull aching pain as the mucocoele grows in size and eventually causes inferomedial displacement of the globe. This malposition often occurs slowly enough that diplopia is not recognized. Palpation may reveal a firm lesion with a gritty texture to it. This is due to a thin shell of bone that encapsulates the lesion as it expands into the orbit.

A-scan usually demonstrates a low to low-to-medium reflective lesion depending on the

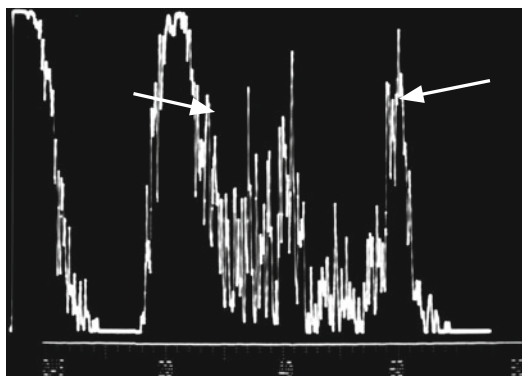

FIG. 1 A-scan of sinus melanoma (arrows)

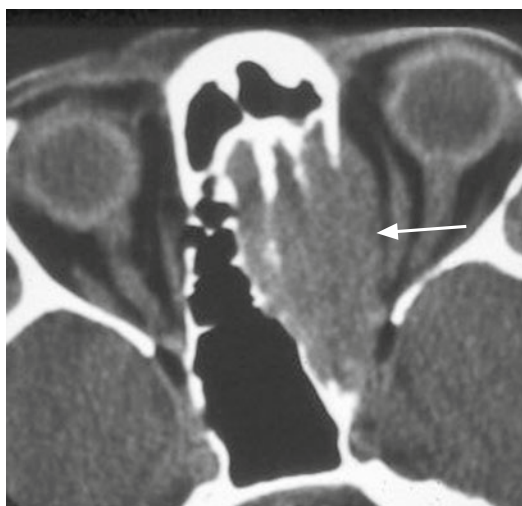

FIG. 2 Computed tomography scan of sinus melanoma (arrow)

amount of mucous that it contains. It is quite well outlined as the rim of bone creates a highly reflective interface. A characteristic finding of an orbital mucocele is a bony defect detected as the A-scan probe is angled over the lesion. This appears as a sudden dropout of the medial orbital bone spike with the appearance of another deeper signal that comes from the wall of the sinus. This creates the so-called zigzag sign as described by

Ossoinig, wherein the orbital bone and sinus wall spikes seem to jump up and down as the probe moves across the bone defect. This is not pathognomonic of a mucocele because other processes that erode bone can give a similar picture. A CT scan is then recommended to further evaluate the extent of the process. Rarely an orbital mucocele can enter the intracranial cavity as it grows medially.

# Case Study 39

## Frontal Ethmoidal Mucocele

TA was a 72-year-old shepherd who had not received any medical care for a number of years. He presented with complaints of a deep aching pain and double vision. Examination revealed vision in the left eye of 20/40 and 5 mm of proptosis with 4 mm of left globe displacement inferolaterally. His referring ophthalmologist suspected Graves' disease.

Echography demonstrated a large lesion in the superior nasal left orbit with a prominent bone defect (Figs. 1 and 2). The posterior sinus wall spike was quite deep. Signals from the other paranasal sinuses were detected, and the diagnosis of a mucocele and pansinusitis was made. CT scan showed a huge mucocele with erosion intracranially bordered by a thin rim of bone (Fig. 3).

The nasolacrimal system can also generate A-scan signals if there are abnormalities. When the probe is angled medially and somewhat inferiorly in the direction of the lacrimal sac, it can often be

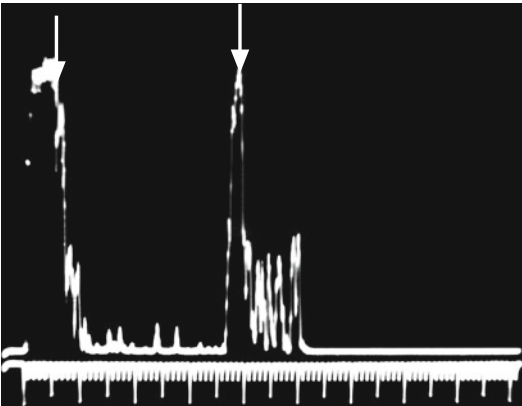

FIG. 1 A-scan of lesion (arrow)

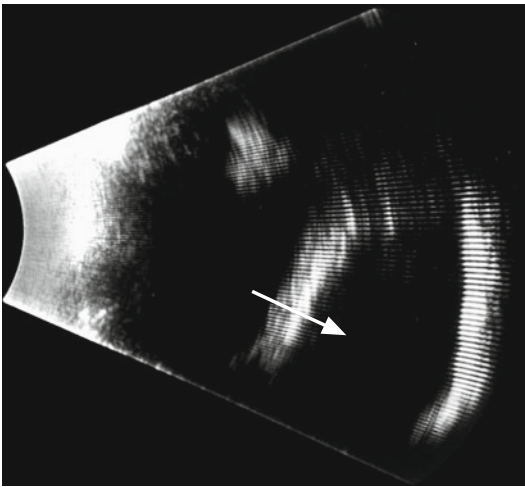

FIG. 2 B-scan of mucocele (arrows)

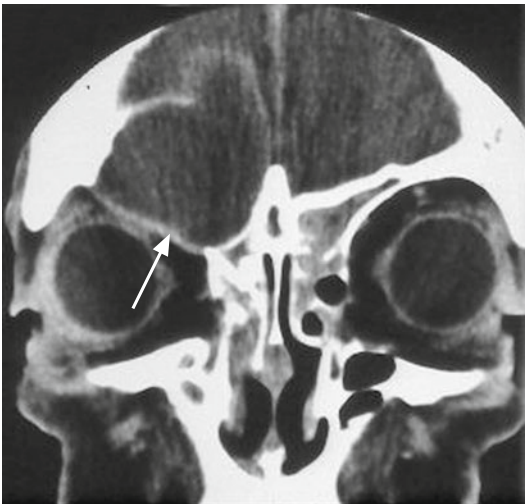

FIG. 3 Computed tomography scan of large mucocele (arrow)



displayed along with the nasolacrimal duct in the normal individual, although the anatomy of this system is better appreciated on immersion B-scan and the course of the duct from the nasolacrimal fossa to the inferior meatus of the nose can sometimes be followed. Multiple A-scan spikes from this

area are suggestive of abnormality. Dacryocystitis will result in swelling of the lacrimal sac that can be appreciated on echographic examination. The presence of mucus, stones, polyps, and, rarely, malignant tumors will result in multiple spikes coming from the sac.

# Case Study 40

## Foreign Body in Nasolacrimal Duct

CB is a 34-year-old woman who had undergone LASIK refractive surgery 6 years prior to presentation. She experienced symptomatic dry eyes afterwards, and punctal plugs were placed in the lower punctae bilaterally with improvement in her symptoms. For the past several months, she experienced intermittent tearing and pain in the left eye. There was some tenderness to palpation in the area of the left lacrimal sac. A punctal plug was visible in the right lower punctum but not in the left.

Echography was performed, and immersion B-scan using the saline-filled finger of a glove over the probe detected a possible foreign body signal in the area of the nasolacrimal ostium in the inferior outlet of the sac (Fig. 1). This was consistent with

migration of the plug with a ball valve obstruction of the nasolacrimal system. A dacryocystorhinostomy (DCR) was performed and the plug was removed.

Chronic aches and pains around the eyes are quite common with sinus disease as the culprit in many patients, but there are other causes detectable by echography. It is not uncommon for the lacrimal glands to be involved by infectious, inflammatory, or malignant processes.

The probe should be placed in the superotemporal area of the orbit and angled from the orbital rim towards the globe. This procedure should be performed from about the 12:00 position over to 10:30 for the right orbit and 12:00–1:30 for the left to

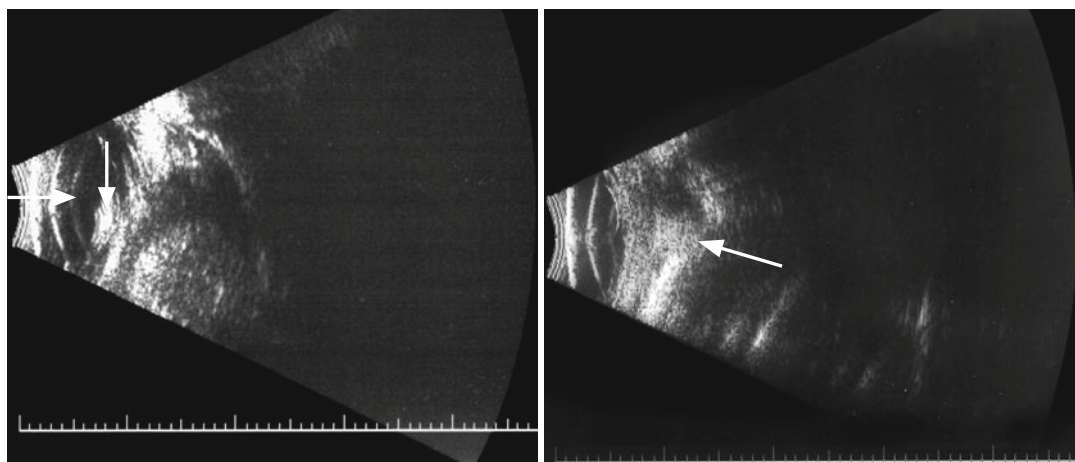

Fig. 1 *Left*: immersion B-scan of foreign body (vertical arrow) in lacrimal sac (horizontal arrow). *Right*: B-scan of foreign body at junction of lacrimal sac and nasolacrimal duct (arrow)

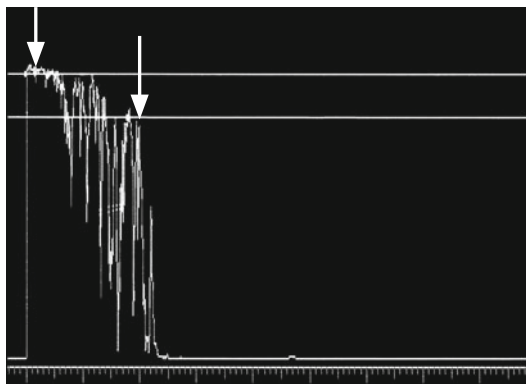

FIG. 2 Normal lacrimal gland (arrows)

encompass the entire lacrimal gland. Normally a medium-to-high reflective structure is seen measuring 9–14 mm in the anterior to posterior dimension (Fig. 2).

Abnormalities should be suspected if the gland is much larger than this, if there is more than 2–3 mm asymmetry between the right and left side, or if internal reflectivity is low or low to medium on the A-scan. Also any complaints of tenderness as gentle pressure by the probe is applied supports an abnormality of the lacrimal gland as being causative in the patient's complaints of orbital pain.

Various inflammatory cells can invade the lacrimal gland as part of an orbital pseudotumor. With

modern imaging techniques, the general designation of pseudotumor is usually directed to the specific orbital structure that is involved: myositis with extraocular muscles, dacryoadenitis with the lacrimal gland, optic neuritis with the optic nerve, and posterior scleritis. There may be involvement of one or more of these structures, and there are sometimes collections of inflammatory cells in other parts of the orbit giving a masslike effect in the case of an orbital pseudotumor.

The question of lacrimal gland infection versus nonspecific inflammation can only be resolved by biopsy and microscopic study with growth of an organism on culture. It is more practical to document thickening of the gland by echography or CT scan and start the patient on a course of antibiotics. The clinical response then directs further diagnostic and therapeutic efforts.

According to Wright, about 50 % of lacrimal infiltrative processes are inflammatory or infiltrative and the other half are due to epithelial tumors, with half of these being malignant epithelial lesions, although other authors [25] suggest a higher ratio of nonepithelial processes such as lymphoma. A-scan reflectivity can provide important clues to these entities.

Lid tics and blepharospasm are very common in clinical practice. Inflammation of the lacrimal gland can sometimes be the cause of these symptoms.

# Part III

## Eye Pain

One of the most common patient complaints in a general ophthalmic practice is pain in or around the eye. The starting point in the evaluation of this symptom is a thorough history. The patient must be given time while the examiner attentively listens to the narrative. A careful physical examination is then performed with detailed attention to ocular and periocular structures as directed by the history. The examination starts with an overview of the whole patient. Non-ocular clues, such as acne rosacea or vitiligo (patches of depigmented skin), can aid the diagnosis. The slit lamp is an indispensable tool to evaluate the anterior segment for a multitude of conditions causing pain from the superficial

punctuate keratopathy of keratoconjunctivitis sicca to a chronic smoldering iritis. The ophthalmoscope (direct and indirect) is equally useful in the inspection of the posterior segment from the optic nerve head to the pars plana. The addition of echography to the clinician's armamentarium greatly expands the ability to determine the source of the patient's pain.

The largest category of eye pain includes the "itis" which includes inflammatory conditions such as iritis, scleritis, and myositis. Other causes include trauma, orbital bone involvement by neoplasms or sinus disease, and increased intraocular pressure.

# Case Study 41

## Dacryoadenitis

CN is an 18-year-old man who was noted by his parents to “blink excessively” on the left side. He stated that he had only a slight vague discomfort on that side and was not certain why he was repetitively blinking. A-scan examination revealed a lacrimal gland enlarged to 15.35 mm on the left versus 13.2 mm on the right (Fig. 1). It had a medium reflective area and was mildly tender to compression by the probe. He was diagnosed with dacryoadenitis and given a course of antibiotics with resolution of his symptoms over several weeks, although repeat echography revealed slight residual thickening of the gland of 14.4 mm. He was instructed to return for follow-up in 4 months.

Sjögren’s syndrome is relatively common, and lacrimal gland dysfunction is correlated to an invasion of the tissue by inflammatory cells. A-scan examination of the lacrimal gland in these patients can be helpful in demonstrating thickening and areas of low reflectivity within the gland. However, the gland in more mild cases of Sjögren’s syndrome often appears unremarkable on echographic evaluation.

Sarcoidosis can involve the lacrimal gland and may be difficult to diagnose because of its varied clinical presentations. It is stated that about 8 % of

patients with sarcoidosis will have lacrimal gland involvement [26]. It affects the eye and orbit in about 20 % of cases and can result in episcleritis, scleritis, iritis, vitritis, retinal vasculitis, and optic neuritis. The incidence of paraocular involvement is less well defined as the symptoms can be subtle, and orbital imaging studies are often not performed. A-scan can supply helpful diagnostic information by demonstrating lacrimal gland enlargement with areas of low-to-medium reflectivity.

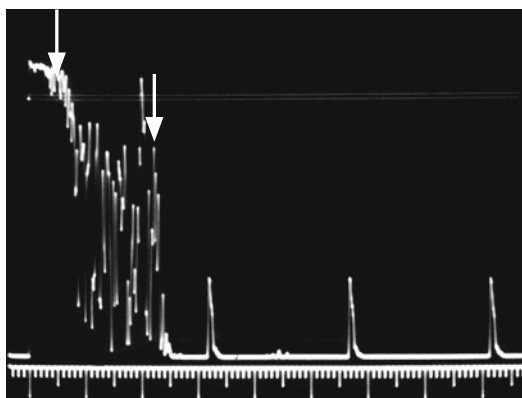

FIG. 1 A-scan of inflamed lacrimal gland (*vertical arrows*)

# Case Study 42

## Dacryoadenitis and Sarcoidosis

CS is a 54-year-old woman who had a history of uveitis 8 years previously. She had a mild chronic cough and had a “normal” chest x-ray in the last year. A-scan examination of the lacrimal gland showed bilaterally enlarged lacrimal glands with areas of medium internal reflectivity (Fig. 1). Sarcoidosis was included in the differential diagnosis, and she was referred for a chest CT that revealed enlarged perihilar lymph nodes consistent with sarcoidosis. A bronchial endoscopic biopsy confirmed the diagnosis.

Benign mixed cell tumors or pleomorphic adenomas are responsible for about 25 % of epithelial tumors of the lacrimal gland. These tumors are not truly benign because of the fact that they can be converted into locally invasive and potentially lethal malignancies by incomplete biopsy. An en bloc excision must be performed with the removal of all the involved part of the lacrimal gland. A-scan is quite helpful in this situation by alerting the surgeon to the possibility of a pleomorphic adenoma

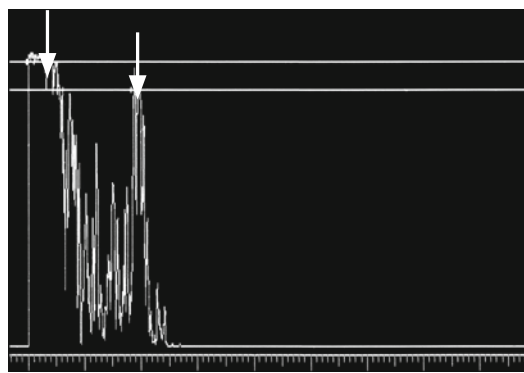

FIG. 1 A-scan of lacrimal gland in sarcoidosis (*vertical arrows*)

and the need to plan an appropriate surgical approach. The reflectivity pattern is medium-to-high reflective with a decrease in the average internal spike height from the anterior to the posterior part of the lesion (angle kappa) as described by Ossoinig.



# Case Study 43

## Pleomorphic Adenoma of Lacrimal Gland

SS noted some prominence of her right eye with mild discomfort over several months. Examination found 2 mm of proptosis on the right side and mild inferior displacement of the globe. A-scan demonstrated a medium-to-high reflective, well-outlined lesion in the superior temporal orbit. A significant angle kappa was demonstrated with the initial part of the lesion noted to be high reflective, which uniformly decreased to medium height in the mid-to-posterior part of the tumor (Fig. 1). It was rather firm and nontender upon compression by the probe. There was some molding of the bone, but no bone defect was detected. A diagnosis of probable benign mixed cell tumor of the lacrimal gland was made, and an en bloc excision later confirmed this.

These tumors can be confused on A-scan with cavernous hemangiomas of the orbit. The reflectivity pattern is cavernous-like (alternating high- and low-medium spikes) in both lesions. In cavernous hemangiomas, this is due to the cystic spaces filled with stagnant blood with minimal flow (Fig. 2). The sound beam strikes the septae between blood-filled cavities and becomes high reflective. It starts to decrease in height of reflectivity as it passes through the homogenous blood, but soon hits other septae and becomes high again. This repetitive pattern of high and low spikes as it passes through the

tumor gives a characteristic honeycomb or cavernous A-scan pattern (Fig. 3).

A similar pattern is seen in benign mixed cell lacrimal tumors because of the tissue structure of solid homogeneous populations of cells with connective tissue pseudoseptae interspersed among them (Fig. 4). This tissue structure results in an A-scan pattern of high spikes separated by low areas (Fig. 5). A key differential point is the usual anatomic location of cavernous hemangiomas in the muscle cone compared to mixed cell lacrimal tumors that are located in the superior temporal orbit. Lacrimal tumors are usually detectable on the paraocular examination because of their more anterior location, while cavernous hemangiomas are not because of their deeper position in the orbit.

Adenocarcinomas of the lacrimal gland are responsible for about 25 % of epithelial tumors in this structure. They usually present clinically with a more rapid onset than benign mixed tumors, and there is often significant pain associated with them due to perineural infiltration. The prognosis for survival is less than 50 % after 5 years [27]. They tend to invade the orbital bone relatively early in their course, and this is best demonstrated on CT scan with bone windows. A-scan demonstrates a firm gland with irregular internal reflectivity. The lesion borders are often ill-defined, especially with bone involvement.

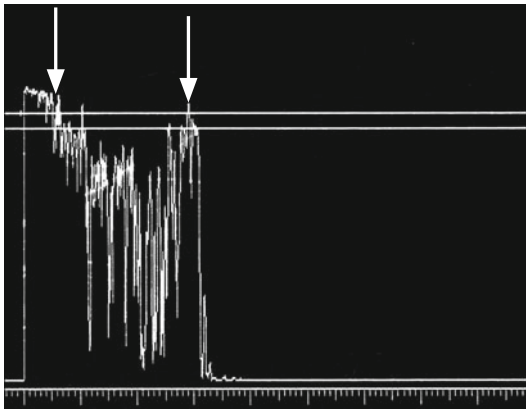

FIG. 1 A-scan of pleomorphic adenoma (*arrows*) kappa (*arrows*)

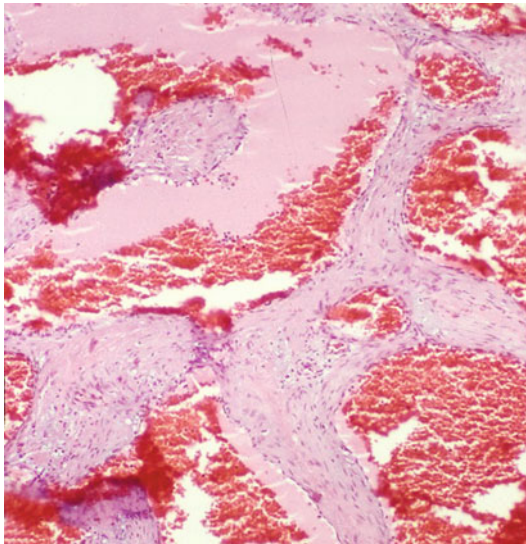

FIG. 2 Microscopic structure of cavernous hemangioma

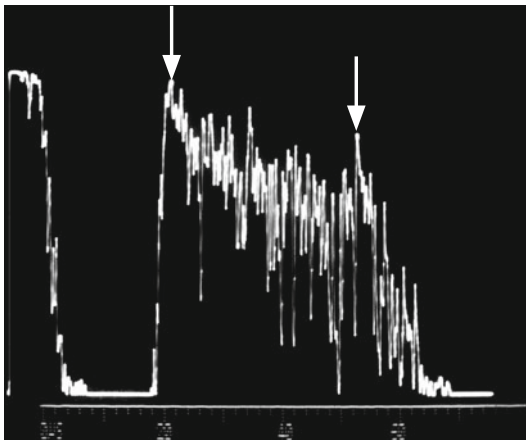

FIG. 3 A-scan of cavernous hemangioma (*vertical arrows*)

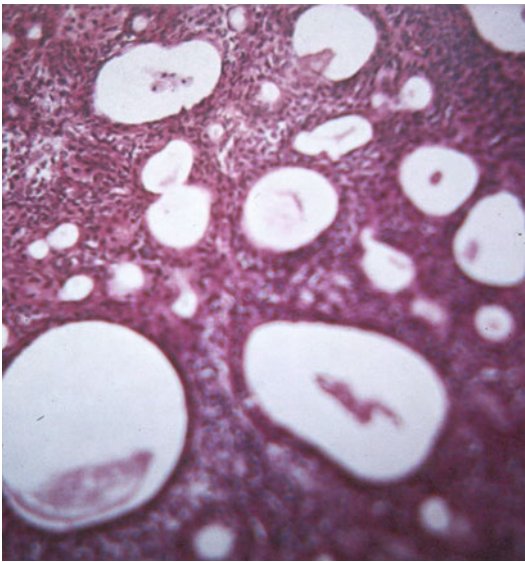

FIG. 4 Microscopic structure of pleomorphic adenoma

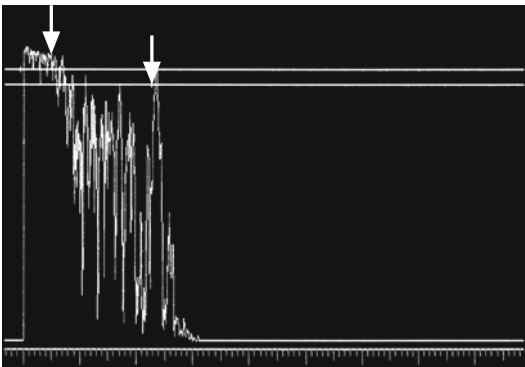

FIG. 5 A-scan of pleomorphic adenoma of lacrimal gland (*vertical arrows*)

# Case Study 44

## Adenocystic Carcinoma of Lacrimal Gland

LL was a 56-year-old man with complaints of a deep aching around his right eye for several weeks. Examination found a firm, somewhat tender mass in the area of the lacrimal gland. A- and B-scan revealed a poorly defined lesion with high and low areas with the appearance of a cystic pattern in some parts of the tumor (Fig. 1).

Computed tomography scan showed bone destruction with extension of the lesion posteriorly into the orbit. Biopsy of the lacrimal gland confirmed an adenocystic carcinoma. He later underwent orbital exenteration.

The superior orbit is frequently a source of complaints of pain and tenderness. The patient is instructed to look as far inferiorly as possible, and the examiner carefully inspects the superior fornix for clinical findings such as conjunctival injection, lid edema, or other signs of inflammation. With the exception of disease of the lacrimal gland, echographic and radiologic studies are often unremarkable in the examination of this area, and the patient can be reassured that there is no significant disease process. The cause of the pain is usually nondetectable with current imaging techniques since ultrasound, CT, and MRI scans are also interpreted as unremarkable.

An exception to the low diagnostic yield in the superior orbit is the entity of trochleitis with superior oblique tendonitis, which can be readily detected on A-scan. The tendon is best imaged by placing the probe on the inferior temporal sclera

and aiming towards the superior nasal orbit in a transocular approach. The probe should then be moved in small back-and-forth and side-to-side movements to maximally image the tendon. It runs along the medial wall of the orbit until it joins the superior oblique muscle and arches towards the orbital apex. It is thickened and lower reflective than the opposite superior oblique tendon when inflamed. The trochlea is best seen by imaging the superior oblique tendon in a transocular view and then looking at the orbital tissue just temporal to this area.

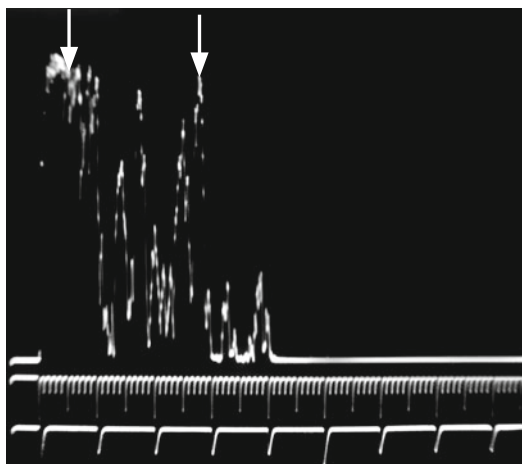

FIG. 1 A-scan of adenocystic carcinoma of lacrimal gland (*vertical arrows*)

# Case Study 45

## Superior Oblique Tendonitis

NB is a 26-year-old man who complained of pain and pressure around his left eye. It was aggravated somewhat when he looked down. A-scan measured the left superior oblique tendon to be 3.59 mm compared to 2.1 mm on the right (Fig. 1). There was thickening of the trochlear area (Fig. 2), and the patient experienced some tenderness when gentle pressure was applied with the probe at this point. The diagnosis of superior oblique tendonitis and trochleitis was made, and steroid was injected into the area of the trochlea with marked relief of his symptoms after several days.

Superior oblique tendonitis is in the subcategory of orbital myositis under the more general category of orbital pseudotumor. Idiopathic inflammation of any of the extraocular muscles can result in severe pain behind the eye that is aggravated by movement. Usually the discomfort is most severe when the patient looks in the opposite direction to the involved muscle. In other words, myositis of the left medial rectus would result in increased pain on abducting the left eye because of the stretch on the inflamed muscle.

The systemic workup of orbital myositis is usually unrewarding. The inflammatory process is generally confined only locally to the orbit and is not part of other inflammatory conditions in the body. Echography is quite sensitive in the diagnosis of myositis and is a valuable technique to follow the patient over time to document the progress of the condition. A single extraocular muscle is most commonly involved, but other muscles on the same side or in the opposite orbit may also be affected. The muscle tendon is commonly involved in myositis and shows low reflective thickening on A-scan and echolucency up to its attachment to the globe on B-scan.

Other causes of extraocular muscle thickening, such as Graves' disease, usually do not involve the tendon, and this is an important differential feature

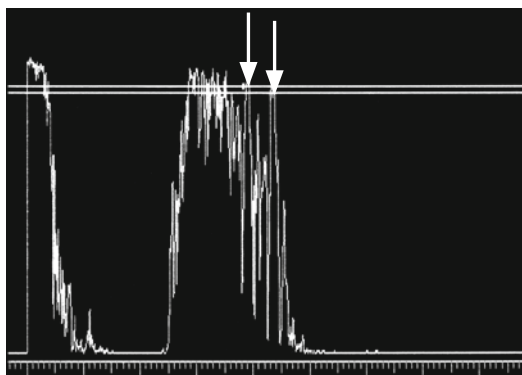

FIG. 1 A-scan of inflamed superior oblique muscle (*vertical arrows*)

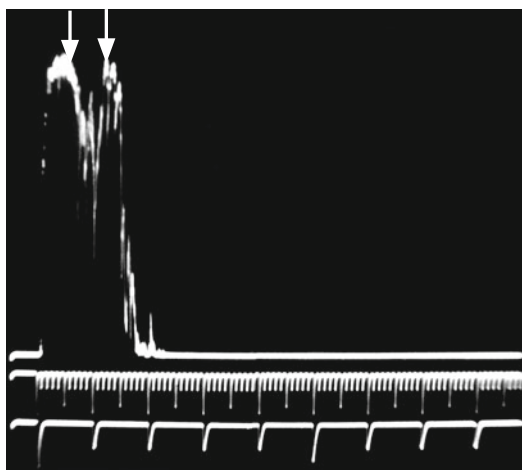

FIG. 2 A-scan of thickened trochlea (*vertical arrows*)

# Case Study 46

## Orbital Myositis

TH is a 9-year-old boy who was picked up from day care by his mother when she noted that his right eye was quite red with prominent swelling and redness of the eyelids. He was somewhat uncomfortable so she proceeded directly to the emergency room. An ophthalmologist was called to examine the child, and his differential diagnosis included orbital cellulitis and rhabdomyosarcoma. The operating room was notified and the boy was tentatively scheduled for orbital exploration and biopsy, but he was referred for echography prior to surgery.

A-scan demonstrated marked thickening of the right lateral rectus muscle measuring 10.0 mm compared to 3 mm for the left lateral rectus (Fig. 1). Internal reflectivity was quite low and regular. The tendon was noted to be thickened. The diagnosis of orbital myositis was made, and the patient was given a loading dose of prednisone, and the surgery was delayed for 24 h. He showed marked improvement by the next day, and the steroids were tapered over the next 2 weeks, with resolution of the process as documented on repeat echography.

Orbital myositis may be a chronic disease with initial response of the condition to anti-inflammatory treatment, but later flare-ups require reinstitution of therapy. Echography is an easy and effective method to monitor these patients over time.

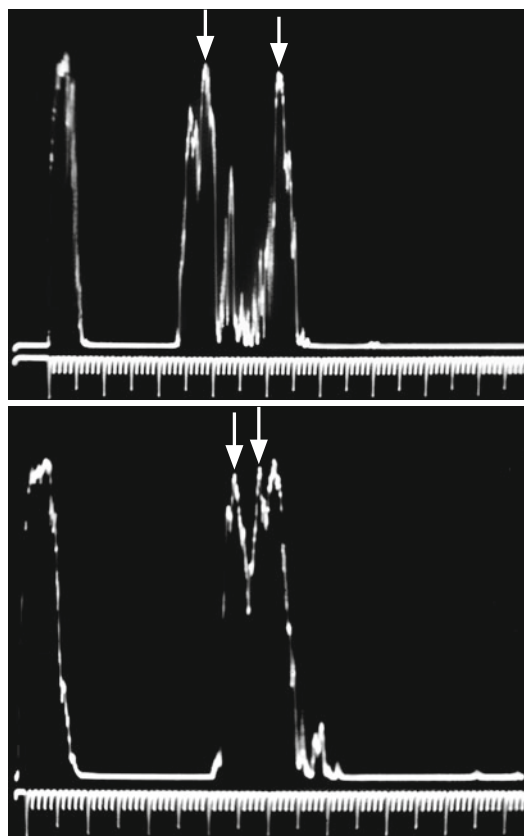

FIG. 1 Top: A-scan of inflamed lateral rectus muscle (vertical arrows). Bottom: A-scan of lateral rectus tendon (arrows)

# Case Study 47

## Low-Grade Orbital Myositis

JH is a 35-year-old woman who noted the sudden onset of pain behind her left eye. Her symptoms worsened on left gaze, and she noted some diplopia when looking in that direction. A CT scan was equivocal regarding thickening of the left lateral rectus muscle.

Echography revealed low reflectivity on A-scan and echolucency with tendon thickening on B-scan (Fig. 1). The diagnosis of left lateral rectus myositis was made, and the patient was started on indomethacin and gradually improved over a week. However, repeat ultrasound at that time revealed only a slight reduction in the thickness of the muscle. The patient suffered a recurrence of her symptoms several times over the next 2 years. Because of the persistence of the condition, a biopsy of the lateral rectus was performed with the pathological diagnosis of low-grade inflammatory infiltration.

Orbital myositis is not uncommonly associated with sinus disease. The close proximity of the ethmoid sinuses to the medial rectus and the maxillary sinus to the inferior rectus may be the source of the extraocular muscle inflammation by the infected sinus. If prednisone is prescribed for these patients, it is advisable to cover them with concurrent treatment by oral antibiotic therapy

The tendonitis component of orbital myositis is often accompanied by an inflammation of the sclera contiguous to the area of tendon insertion. This may be a secondary reaction to the primary myositis. Conversely, there may be inflammation of the adjacent extraocular muscle tendon in posterior scleritis. This can give a picture much like myositis, wherein there is pain when the patient moves the eye especially in the opposite direction to the inflamed tendon.

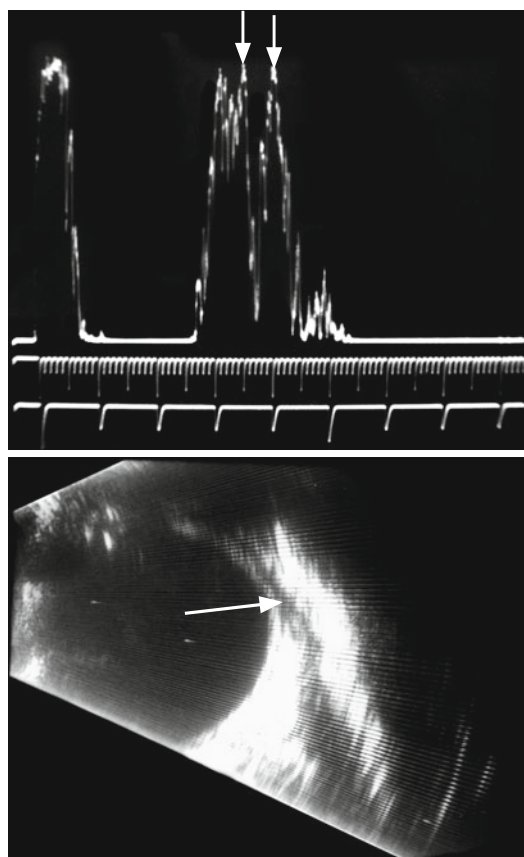

FIG. 1 *Top*: A-scan of chronically inflamed extraocular muscle (arrows). *Bottom*: B-scan of tendon (arrow)



# Case Study 48

## Orbital Myositis and Scleritis

MK is a 32-year-old woman who complained of redness and discomfort of her right eye for several days. Her pain was worse when she looked to the left. *Clinical examination* demonstrated focal injection over the area of the medial rectus tendon. A- and B-scan showed thickening and low reflectivity of this tendon. The medial rectus muscle belly appeared to be of normal thickness and internal reflectivity. The adjacent sclera was slightly thickened with increased echolucency of subtenon's space (Fig. 1). She responded to an oral anti-inflammatory with resolution of her symptoms over several weeks.

Scleritis may present as a deep boring pain in the eye. The B-scan is often useful in the demonstration of focal scleral thickening with typical inflammatory edema of the adjacent subtenon's space, which appears as echolucency on the scan. The A-scan correlates with high-to-medium reflective thickening of the sclera and low reflectivity in the retrobulbar space.

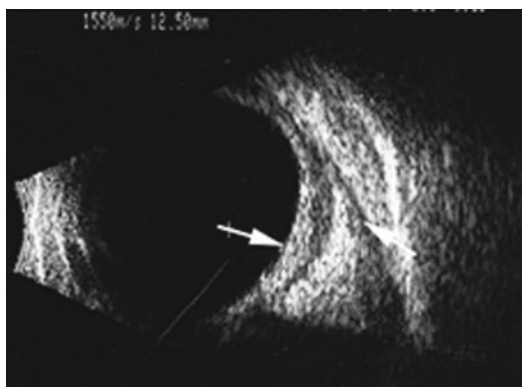

FIG. 1 B-scan of focal scleritis (*first arrow*) adjacent to an inflamed extraocular muscle (*second arrow*)

# Case Study 49

## Posterior Scleritis

ST is a 21-year-old man who complained of an intermittent chronic throbbing pain behind his eye. There was only mild temporal conjunctival injection on clinical examination. B-scan demonstrated posterior scleral thickening with echolucency of subtenon's space (Fig. 1). A-scan quantitated the thickness of the sclera to be 2.1 mm and revealed an adjacent low reflective area in the orbit. He had no associated systemic symptoms and was started on an oral nonsteroidal anti-inflammatory with gradual improvement of his symptoms over 2 weeks. Repeat echography showed resolution of the scleral edema.

Posterior scleritis can be difficult to diagnose clinically if there is not an anterior component to the characteristic conjunctival injection and scleral edema. It has sometimes been misdiagnosed as a choroidal tumor on the intraocular examination when the inflamed sclera causes edema of the adjacent choroid.

Benign reactive lymphoid hyperplasia is another entity that can be misdiagnosed as a tumor. These patients are found to have focal echolucency of subtenon's space with thickening of the involved

choroid. There is a nodular type of thickening of subtenon, and this correlates pathologically to a focal collection of inflammatory cells. The process usually causes only mild discomfort unlike the deep pain of scleritis, and the sclera is generally of normal thickness.

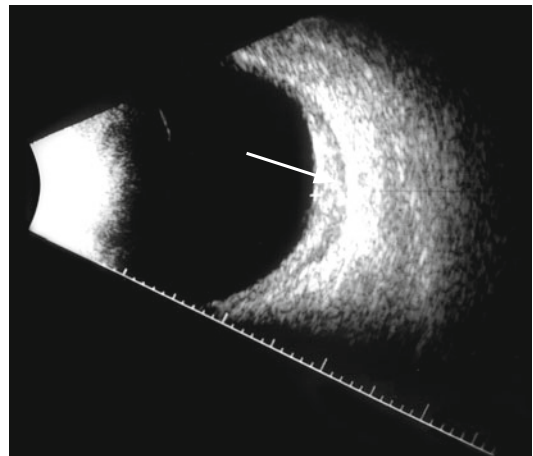

FIG. 1 B-scan of posterior scleritis with scleral thickening (arrow)

# Case Study 50

## Benign Reactive Lymphoid Hyperplasia

KE is a 43-year-old woman who presented with the complaint of several weeks of blurred vision in her left eye. She gave a history of a mild aching feeling intermittently during that time period. Examination found visual acuity of 20/20 OD and 20/50 OS. The slit-lamp examination was unremarkable, but fundus examination of the left eye found a creamy yellowish choroidal thickening of the temporal posterior pole.

Echography revealed choroidal thickening on A- and B-scan with a focal low reflective lesion in the retrobulbar space (Fig. 1). The sclera was of normal thickness and reflectivity. The differential diagnosis included a neoplastic process such as lymphoma, but was suggestive of benign reactive lymphoid hyperplasia because of the nodular area in subtenon's space. The process improved over several weeks, and systemic workup was negative for malignancy.

Other disease processes can invade subtenon's space. Various types of lymphoma can involve this space with a cellular infiltrate that will give echolucency on B-scan

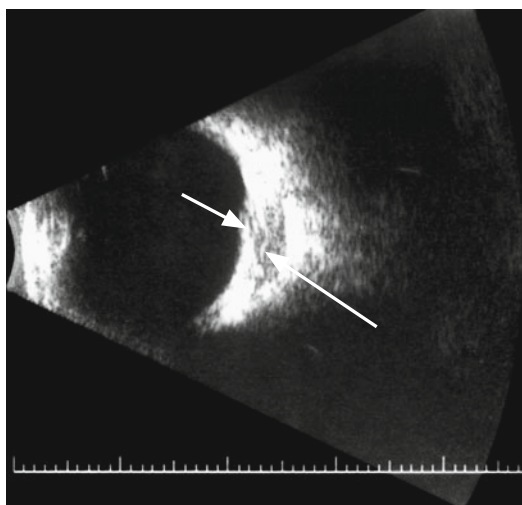

FIG. 1 B-scan of choroidal thickening (*small arrow*) with adjacent subtenon's lucency (*large arrow*)

and low reflectivity on A-scan indistinguishable from inflammatory edema.

# Case Study 51

## Orbital Large Cell Lymphoma

MA was a 55-year-old man who presented with recent reduction of vision in his right eye and some mild discomfort. *Clinical examination* found swelling in the posterior pole of the fundus and mild papilledema.

Echography was performed and demonstrated diffuse thickening of the retinochoroid, increased lucency in subtenon's space, and mild thickening of the retrobulbar optic nerve (Fig. 1). He was felt to have an inflammatory process and started on high-dose oral steroids. He initially improved with resolution of his pain and recovery of his vision to 20/25. However, a month later, his ocular symptoms recurred and he became systemically ill with an enlarged liver and spleen. He died shortly thereafter, and autopsy discovered systemic large cell lymphoma.

The Vogt–Koyanagi–Harada (VKH) syndrome is another disease entity that can occasionally present

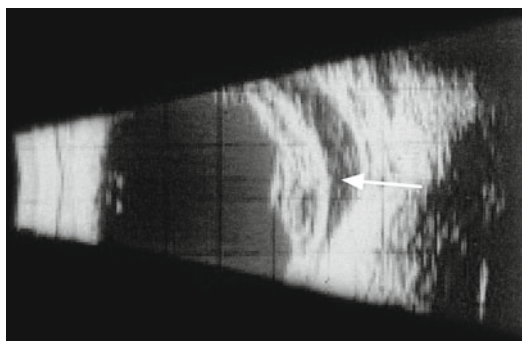

FIG. 1 B-scan of subtenon's infiltration by large cell lymphoma (arrow)

with inflammatory infiltration in subtenon's space. The choroid may demonstrate characteristic low-to-medium reflectivity with increased scleral thickness.

# Case Study 52

## Choroiditis and Vogt–Koyanagi–Harada Syndrome

DR was a 27-year-old man of Middle Eastern extraction who complained of severe headaches and some neck pain. He had noted several patches of depigmentation on his skin and some whitening of eyelashes. He also mentioned blotchy vision worsening over the past several weeks. *Clinical* examination found subretinal fluid inferiorly in the right eye. B-scan demonstrated choroidal thickening and mild echolucency in subtenon's space (Fig. 1). There was medium internal reflectivity on A-scan (Fig. 2).

Graves' disease can sometimes be shown to have lucency of subtenons. This finding can be present in

several retrobulbar inflammatory conditions. It may occur in Graves' patients who have an acute inflammatory process with the rapid onset of chemosis, lid edema, and some degree of ocular discomfort. Pathologically, inflammatory cells involving both the extraocular muscles and orbital connective tissue and fat infiltrate the orbit diffusely. This infiltration with accompanying edema can involve the retrobulbar area and give the echographic picture of echolucency.

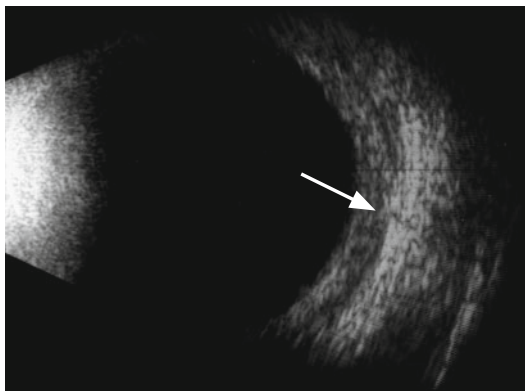

FIG. 1 B-scan of choroidal infiltration in Vogt–Koyanagi–Harada syndrome (arrow)

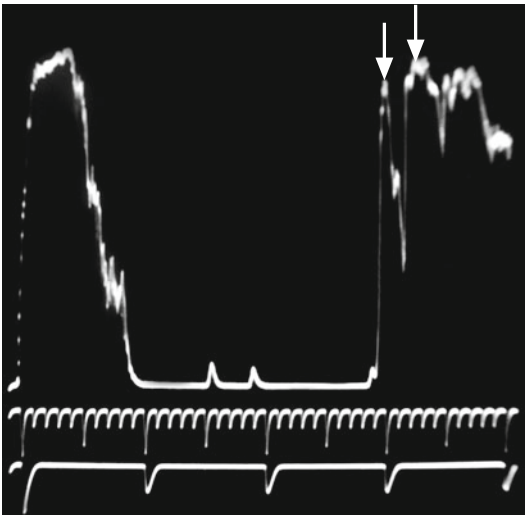

FIG. 2 A-scan of choroidal infiltration in Vogt–Koyanagi–Harada (arrows)

# Case Study 53

## Inflammatory Graves' Disease

BD is a 76-year-old man who presented at the emergency room with a picture resembling orbital cellulitis. His right orbit appeared congested with marked chemosis, lid edema, and he had limitation of ocular movement. These findings combined with a significant degree of pain prompted the ER doctor to initiate antibiotic intravenous therapy. First-generation CT scanning showed only diffuse orbital opacification thought to be consistent with cellulitis. A-scan was later obtained and demonstrated enlargement of all of his extraocular muscles with massive low reflective thickening of the superior rectus. Increased echolucency in subtenon's space was noted (Fig. 1). The diagnosis of acute inflammatory Graves' disease with concurrent myositis was made, and he was started on high-dose steroids with rapid improvement in the inflammatory symptoms.

Echography is especially helpful in the evaluation of various extraocular muscle disorders. The quantitative capacity of A-scan allows for the measurement of muscle thickness to an accuracy of 0.5 mm. Serial comparisons of muscle thickness over time are possible by measuring the thickness at the greatest dimension. The measurement of an extraocular muscle at its maximum dimension allows for a reproducible measurement of that muscle over time. This provides a major advantage over other imaging modalities by providing quantitation of muscle thickness, which is of great importance in diagnosing and treating different conditions affecting these muscles.

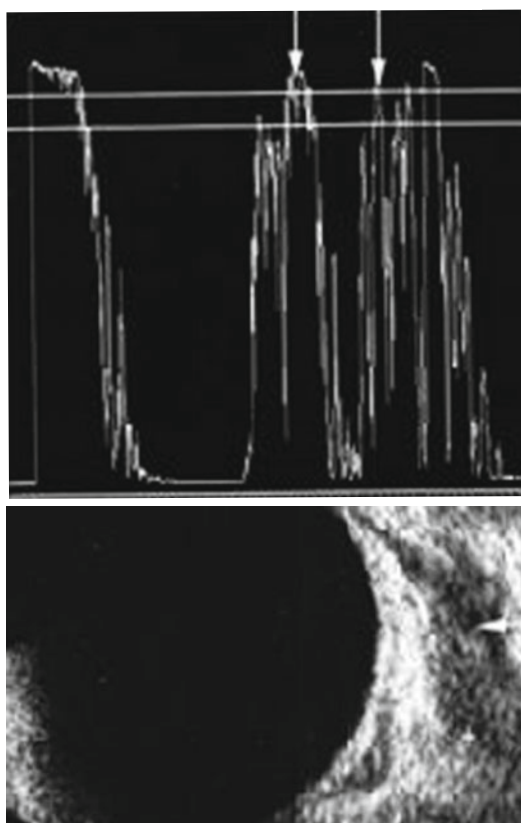

FIG. 1 Top: A-scan of right superior rectus (arrows); bottom: B-scan of muscle (arrow)



# Case Study 54

## Myositis and Graves' Disease

DH is a 55-year-old man who was diagnosed with acute inflammatory myositis of his right superior rectus muscle based on CT scan findings of thickening of that muscle with other extraocular muscles (EOMs) appearing of normal thickness. His initial symptoms of pain and marked swelling were greatly relieved by high-dose prednisone treatment. However, he continued to have signs of orbital congestion with some degree of exophthalmos. Echography was obtained and the other extraocular muscles were measured to be of thickness greater than the upper limits of normal on a nomogram. Their internal reflectivity on A-scan was consistent with Graves' disease. The internal spikes were medium-to-high reflective (Fig. 1). His thyroid workup found a borderline low TSH with the presence of antithyroid antibodies. He was referred for management of the thyroid to his internist. His ophthalmologist followed his ocular status with a plan for radiation therapy or decompressive surgery if his Graves' orbitopathy worsened.

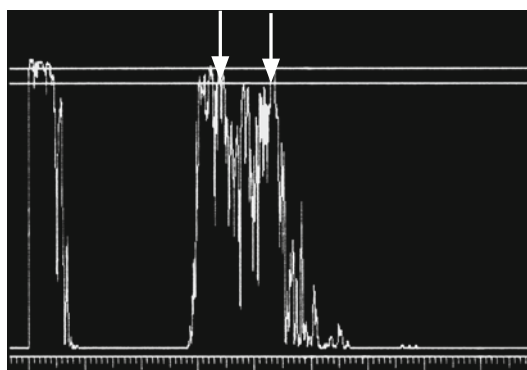

FIG. 1 A-scan of typical Graves' muscle (vertical arrows)

Another cause of thickened extraocular muscles with low-grade orbital pain is the venous congestion that occurs from low-flow arteriovenous fistulas such as is found in a dural-sinus fistula. This originates from an abnormal connection between the arterioles of the intracranial dura and the cavernous sinus. Such a connection can occur after head trauma or, more commonly, spontaneously. The extraocular muscles in these patients are generally not as thick as in patients with Graves' disease but may be above the upper limits of normal muscle diameter. This thickening is due to the venous congestion of the orbit due to the stasis of outflow.

The spontaneous occurrence of a dural-sinus fistula without a history of trauma is most often found in middle-aged women who present with chronic complaints of aching around either one or both eyes and who are found on examination to have corkscrew conjunctival and episcleral vascular injection with elevation of the intraocular pressure. They may have blood in Schlemm's canal as viewed on gonioscopy.

Echography may reveal enlargement of the superior ophthalmic vein with rapidly moving spikes consistent with arterial blood flow. In many cases, however, the flow is low grade, and the dilated superior ophthalmic vein is imaged by B-scan without the detection of rapid arterial flow. However, orbital color Doppler can often detect the superior ophthalmic vein in such patients (Fig. 2) and demonstrate reversal of flow (the vein is displayed with red color instead of blue) with pulse wave forms quantitatively diagnostic of arterial flow.

A relatively common cause of orbital pain is inflammation of the optic nerve as occurs in optic neuritis. These patients usually present with

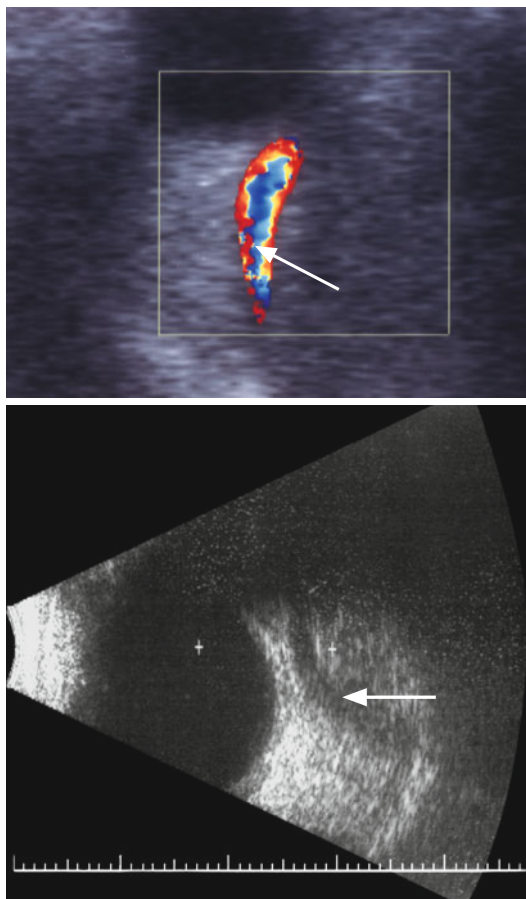

FIG. 2 *Top*: color Doppler of arterialized superior ophthalmic vein (*arrow*). *Bottom*: B-scan of superior ophthalmic vein (*arrow*)

mild-to-severe pain made worse on movement of the eye. Optic neuritis is often associated with reduction of visual acuity and a central scotoma. The process may be idiopathic but is commonly part of a demyelinating disease such as multiple sclerosis.

Echography is often unremarkable in these cases, whereas MRI scanning will show enhancement of the optic nerve sheath consistent with inflammation. However, the B-scan will sometimes demonstrate the T sign as the edema associated with inflammation results in a retrobulbar echolucency connecting with the optic nerve shadow (Fig. 3). The optic nerve may be thickened on A-scan and demonstrate a mildly positive 30° test. In this technique, the patient is instructed to look about 30° temporally, and the optic nerve is remeasured and compared to the measurement in primary gaze.

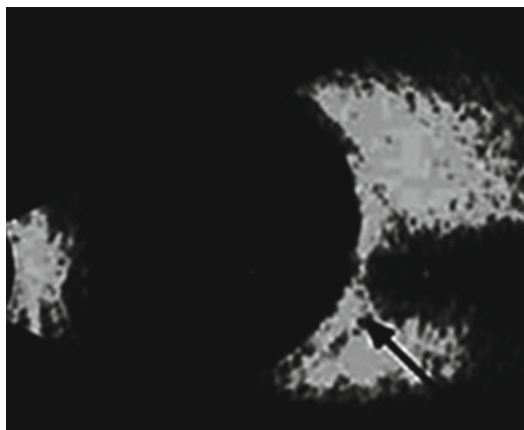

FIG. 3 B-scan of subtenon's lucency in optic neuritis (*arrow*)

Increased fluid within the optic nerve sheath tends to spread out on abduction of the eye and results in a thinning of the sheath-to-sheath diameter. This test is usually most helpful in cases of pseudotumor cerebri with papilledema but can sometimes be useful in the setting of optic neuritis.

Measurement of the optic nerve by A-scan is based on the same principles as that of the extraocular muscles. The nerve is usually visualized by placing the probe on the temporal globe and directing it nasally. Otherwise, the opposite placement (nasally) should be tried if the nerve is difficult to image. The probe is angled to display the nerve just posterior to its exit from the globe and then is followed into the posterior orbit. As postulated in the measurement of the extraocular muscles, refraction of the sound beam enables it to be maintained in a perpendicular direction to the nerve sheaths. The spike of each sheath is maximized in height and smoothness of the ascending limbs. The maximal thickness of the nerve is noted and this is taken as the nerve dimension.

Optic neuritis sometimes causes mild thickening of the optic nerve, but the 30° test is usually negative or equivocal at best. It is postulated that the nerve parenchyma is swollen due to the inflammation and there is a minimal increase in the perineural optic sheath cerebrospinal fluid. This is more suggestive of thickening of the nerve substance as it resists compression on the 30° test. A-scan measurements do not change appreciably in primary gaze versus those taken on abduction of the globe by 30°.

# Case Study 55

## Retrobulbar Neuritis

MD is a 32-year-old woman who presented with pain behind her left eye and loss of central vision. The pain worsened on looking horizontally in either direction. Examination revealed visual acuity in that eye of 20/200, a positive afferent pupil defect, and a normal-appearing optic disc. The presumed diagnosis of retrobulbar neuritis was made based on the clinical setting.

Echography was performed, and A-scan measured the right optic nerve to be 3.2 mm in greatest diameter and the left nerve 3.88 mm (Fig. 1). The 30° test was negative with a nonsignificant reduction to 3.74 mm on abduction of the left eye. B-scan showed mild echolucency of subtenon's space posterior to the left globe. These findings were consistent with optic nerve edema secondary to retrobulbar neuritis.

Most cases of optic neuritis are the result of demyelinating disease, but there are rarely other causes such as sarcoidosis. These patients usually

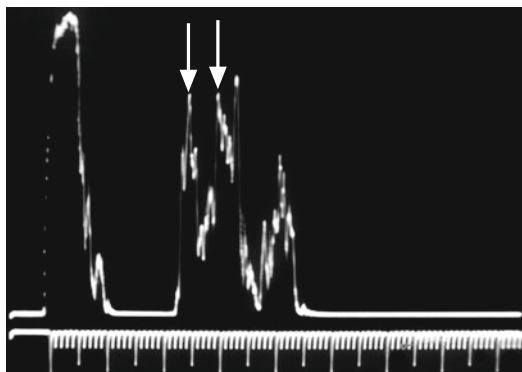

FIG. 1 A-scan of mild optic nerve thickening in optic neuritis (*vertical arrows*)

present with a chronic course with fluctuating vision and low-grade pain over time. They may have other areas of ocular inflammation such as iritis, panuveitis, vitritis, and retinal vasculitis.

# Case Study 56

## Sarcoid Optic Neuritis

KD is a 43-year-old woman who had a history of recent cough and shortness of breath, a nodular rash on her legs, and reduced vision in her left eye with mild aching. Examination revealed some sheathing of the mid-peripheral retinal vessels and moderate edema of the optic disc with several disc hemorrhages. Echography demonstrated thickening of the optic nerve to 4.5 mm on A-scan and some increased lucency of subtenon's space by B-scan at the globe/optic nerve junction (Fig. 1). The 30° test was negative with no significant change in nerve diameter on abduction of the globe. Later workup included a chest CT, serum angiotensin- converting enzyme

levels, and a parotid gland biopsy that demonstrated noncaseating granulomas. The patient was referred for bronchoscopy, which supported the diagnosis of sarcoidosis.

Rarer causes of optic neuritis include herpes simplex and herpes zoster, syphilis, Lyme disease, and other infectious etiologies. Pain accompanies these entities to varying degrees. There is usually some degree of visual loss, and clinical examination reveals a spectrum of optic disc swelling from a normal appearance in purely retrobulbar neuritis to fulminant papilledema. Echography is useful in the workup of inflammatory optic nerve processes by revealing the presence of one or a combination of the following: fluid around the nerve, parenchymal edema, and solid infiltration of the nerve. It can also assist in identifying causes of pseudopapilledema, such as optic disc drusen or anomalous disc morphology.

Orbital pain can be due to pathology of the subperiosteal space, such as infection or inflammation. Acute sinusitis may respond initially to antibiotic treatment, but the patient may not fully recover after several weeks, which should alert the clinician to the possibility of a subperiosteal abscess. The patient may show initial improvement with antibiotic treatment but then stagnates clinically with chronic lid edema, tenderness, and pain. Echographic studies demonstrate thickening of the subperiosteal space and low reflectivity consistent with inflammatory infiltration. This condition often requires surgical drainage to resolve the problem. Echography is a cost-effective and safe way to follow up the effectiveness of treatment.

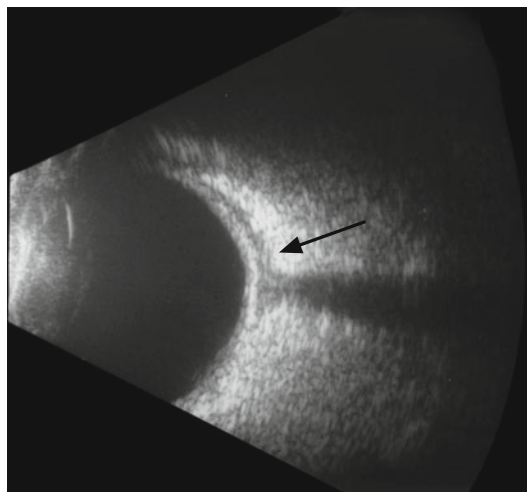

FIG. 1 B-scan of sarcoid involvement of optic neuritis with increased subtenon's lucency (arrow)

# Case Study 57

## Subperiosteal Abscess

CDL is a 7-year-old boy who presented to his pediatrician with a history of pain and eyelid swelling around his right eye for several days. The clinical diagnosis of acute sinusitis with early orbital cellulitis was made, and he was admitted to the hospital for intravenous (IV) antibiotic therapy. He responded with marked improvement over several days and was discharged on oral antibiotics. He had mild persistent pain and swelling over the next 3 weeks with a low-grade fever.

Plain film x-rays were unremarkable, but echography revealed low reflective thickening

of the subperiosteal space in the superior nasal orbit (Fig. 1). The diagnosis of a subperiosteal abscess was made, and the child was referred to an orbital surgeon for surgical drainage of the abscess.

Expansion of this space by hemorrhage can also result in acute discomfort. This may happen as part of the labor of pregnancy with the increased orbital pressure of the associated Valsalva forces. It can also occur spontaneously in pregnancy because of the increased general venous congestion.

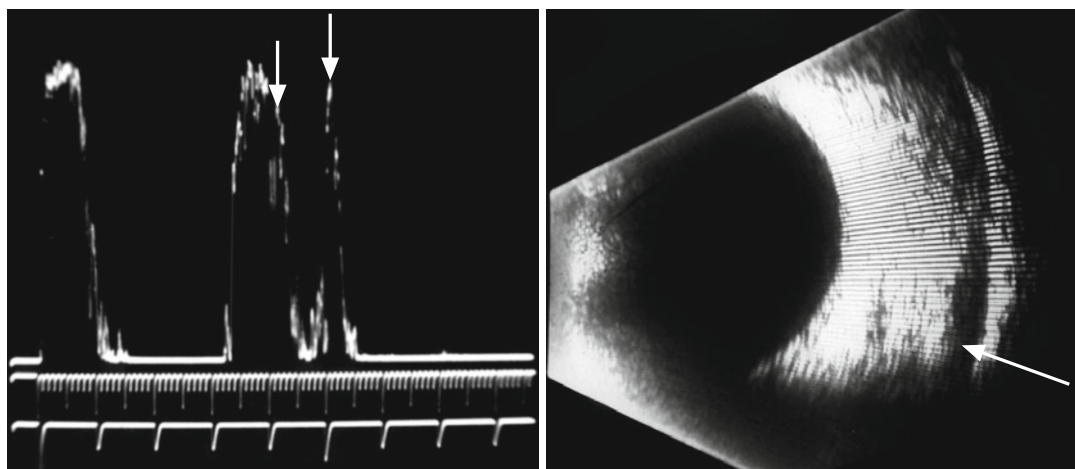

FIG. 1 Left: A-scan of subperiosteal abscess (vertical arrows). Right: B-scan of abscess (arrow)

# Case Study 58

## Subperiosteal Hemorrhage

MS is a 21-year-old pregnant woman of 34 weeks gestation who noted the sudden onset of severe pain behind her left eye. Examination revealed mild proptosis and upper lid edema. Radiological studies were felt inadvisable because of her pregnancy. Echography demonstrated echolucency of subtenon's space on B-scan and low reflectivity on A-scan (Fig. 1). The diagnosis of subperiosteal hemorrhage was made and

she was treated conservatively with Tylenol and cold compresses with gradual resorption of the blood.

Spontaneous subperiosteal hemorrhage can occasionally occur due to preexisting venous anomalies. The spectrum of orbital varices overlaps with orbital lymphangiomas, either of which can result in spontaneous orbital or subperiosteal hemorrhage.

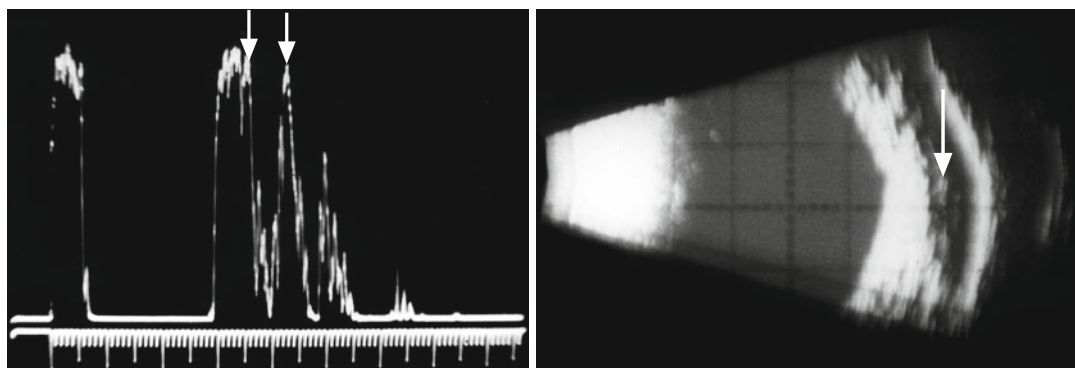

FIG. 1 *Left: A-scan of subperiosteal hemorrhage (vertical arrows). Right: B-scan of the subperiosteal space (vertical arrow)*

# Case Study 59

## Bleed into Lymphangioma

LL is a 25-year-old woman who presented with the sudden onset of pain around her right eye and noted a “blood blister” under the upper eyelid with some lid ecchymosis. Echography revealed widening, echolucency, and low reflectivity of the subperiosteal space (Fig. 1). She was treated with cold compresses and the discontinuation of aspirin products. Follow-up ultrasound demonstrated a multicystic

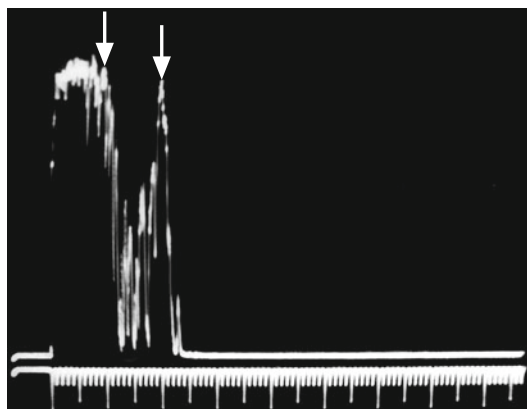

FIG. 1 A-scan of subperiosteal hemorrhage (vertical arrows)

lesion consistent with an orbital lymphangioma or orbital varix. She had a history of a similar lesion under her tongue.

Less common causes of pain around the eye and orbit include metastatic tumors from distant sites or secondary invasion from contiguous areas, such as the paranasal sinuses. This pain is especially severe in rapidly expanding lesions that often induce an inflammatory reaction, in cases of perineural invasion and also in those with bone destruction.

Metastatic invasion of the orbit may give a V pattern of reflectivity on the A-scan. This appearance is due to the manner of infiltration of the orbital tissue by the malignant cells. The area of invasion becomes relatively low reflective because of the dense homogeneity of the neoplastic cell population with a relative paucity of interfaces between different tissue types. Adjacent to the central concentration of cells are areas of higher reflectivity and heterogeneity as malignant cells less densely infiltrate normal orbital tissue. The A-scan spikes in such an area are reflected more strongly by the multiple tissue interfaces. Metastatic tumors in the orbit are generally quite firm to compression when they are imaged on the paraocular examination.



# Case Study 60

## Orbital Metastasis

LT is a 45-year-old woman with a history of breast carcinoma treated 5 years previously with mastectomy, radiation, and chemotherapy. She had been in remission since that time but presented with painful proptosis of her right eye. She also complained of diplopia and was found to have some restriction of her extraocular motility. Fundus examination did not reveal any choroidal tumors.

The A-scan demonstrated an orbital mass superiorly that was quite hard to compression by the probe on the paraocular examination. Internal reflectivity of this lesion was irregular with a V pattern of higher peripheral spikes that decreased in height towards the center of the lesion and rose again on the opposite side (Fig. 1). The differential diagnosis in this patient included metastatic breast carcinoma of the orbit. This was later confirmed on needle biopsy, and she underwent a course of palliative orbital radiation that temporarily relieved her symptoms.

Invasion and destruction of the orbital walls creates high-reflective tissue interfaces that are

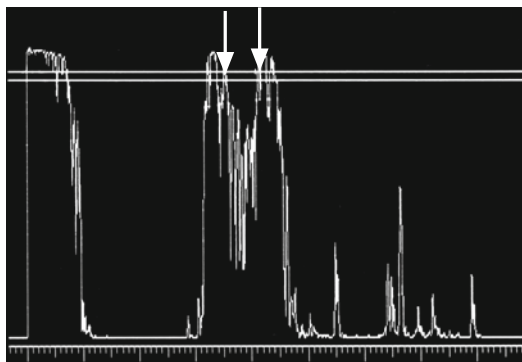

FIG. 1 A-scan of metastatic tumor in the orbit with a V pattern of reflectivity (*vertical arrows*)

displayed outside the normal boundaries of the orbit. The invasive process erodes the bony walls of the orbit, and the ultrasound beam is able to penetrate more deeply than it can normally. The display of signals beyond the usual limits is a clue to the absence of bone.

# Part III

## Eye Pain

One of the most common patient complaints in a general ophthalmic practice is pain in or around the eye. The starting point in the evaluation of this symptom is a thorough history. The patient must be given time while the examiner attentively listens to the narrative. A careful physical examination is then performed with detailed attention to ocular and periocular structures as directed by the history. The examination starts with an overview of the whole patient. Non-ocular clues, such as acne rosacea or vitiligo (patches of depigmented skin), can aid the diagnosis. The slit lamp is an indispensable tool to evaluate the anterior segment for a multitude of conditions causing pain from the superficial

punctuate keratopathy of keratoconjunctivitis sicca to a chronic smoldering iritis. The ophthalmoscope (direct and indirect) is equally useful in the inspection of the posterior segment from the optic nerve head to the pars plana. The addition of echography to the clinician's armamentarium greatly expands the ability to determine the source of the patient's pain.

The largest category of eye pain includes the "itis" which includes inflammatory conditions such as iritis, scleritis, and myositis. Other causes include trauma, orbital bone involvement by neoplasms or sinus disease, and increased intraocular pressure.

# Case Study 61

## Sinus Carcinoma

AT was a 54-year-old man who presented with complaints of left orbital pain and persistent tearing for several months. Examination revealed a palpable firmness in the area of the left lacrimal fossa. A-scan demonstrated multiple high-reflective spikes from beyond the medial orbital wall consistent with bone destruction (Fig. 1). A CT scan showed a mass that had originated in the left maxillary/ethmoid sinus with obstruction of the nasolacrimal system (Fig. 2). Biopsy was consistent with squamous cell carcinoma.

Orbital lesions that do not invade the bone or periosteum can grow quite large without causing any significant degree of orbital pain. Such

patients may complain of a low level of discomfort or a vague sense of pressure inconsistent with the size of the tumor. The consistency of the orbital fat and connective tissue is rather elastic. The low resistance anteriorly allows forward proptosis of the globe to an advanced stage before symptoms become apparent.

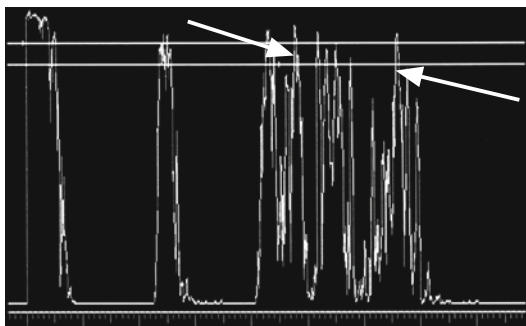

FIG. 1 A-scan of invasion of nasal orbit (arrows)

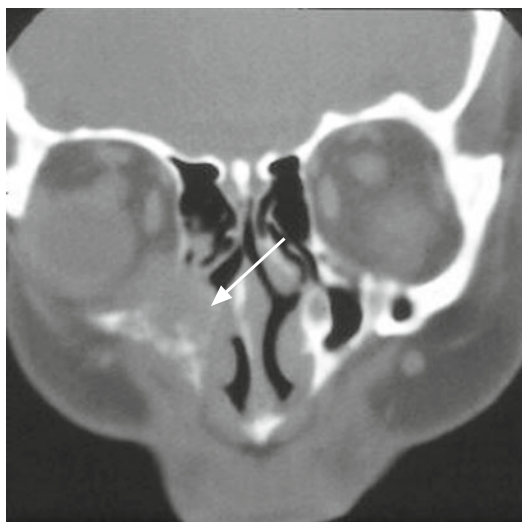

FIG. 2 Computed tomography scan of carcinoma (arrow)

# Case Study 62

## Cavernous Hemangioma

AL is a 50-year-old man who noted occasional mild sensations of pressure around his right eye that were more apparent when he bent over to pick up something. He lived alone and was not aware of the progressive prominence of his right eye until a friend who had not seen him for several years mentioned it. Examination found 8 mm of axial proptosis with normal visual acuity and full extraocular movements.

Echography demonstrated a high-reflective, multiseptate, well-outlined tumor within the muscle cone with a moderately positive angle kappa. It measured 19.13 mm in greatest diameter. The

A-scan probe was reapplied with moderate pressure to the globe for 30 s, after which the tumor was remeasured and the lesion showed delayed compressibility by reducing in size to 17.53 mm (Fig. 1). Echographic characteristics were quite characteristic of a cavernous hemangioma, and the growth was easily removed in toto by an orbital surgeon with the subsequent pathological verification of the diagnosis.

The resistance of the orbital tissue is low to forward expansion of tumors especially with explosive growth. The degree of discomfort is generally relatively mild even in cases of marked proptosis.

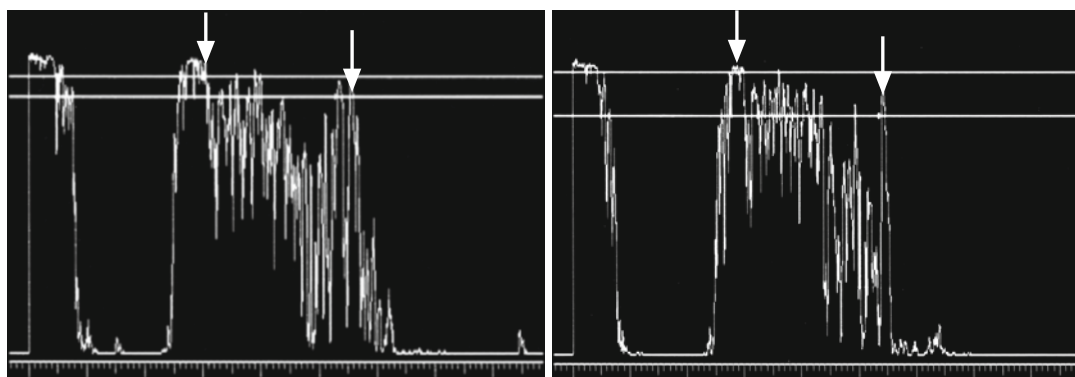

FIG. 1 *Left*: A-scan of large cavernous hemangioma (vertical arrows). *Right*: A-scan of lesion after compression (arrows)

# Case Study 63

## Orbital Rhabdomyosarcoma

AM is a 10-year-old boy who was playing with a Wiffle ball when it struck his left eye. There was no apparent injury and he continued playing after a few minutes. The next day his parents noted some mild redness and swelling of his lids on that side, but he had no complaints and went off to school. By that evening the swelling had increased dramatically but he mentioned only a mild pressure feeling. The parents were concerned and took him to the emergency room. An ophthalmologist was called in for a consultation and felt the child had suffered an orbital hemorrhage from the ball. A CT scan showed diffuse orbital opacity with increased tissue volume compatible with the diagnosis of hemorrhage (Fig. 1).

Echography demonstrated a large, firm, very low-reflective lesion within the orbit measuring

over 19.0 mm in greatest dimension (Fig. 2). It was moderately firm to compression. Spontaneous vascularity was noted. The differential included orbital hemorrhage, but a solid mass such as rhabdomyosarcoma could not be ruled out. He was urgently referred for orbital biopsy and frozen sections revealed that it was a rhabdomyosarcoma. The orbit was extenuated, which was a standard therapy at that time. Current treatment protocols generally avoid such radical therapy and are based on orbital radiation and chemotherapy.

Echography is a valuable ancillary test in the evaluation of ocular and orbital pain. Its judicious use can often result in the correct diagnosis or aid in the selection of the most effective subsequent testing modality.

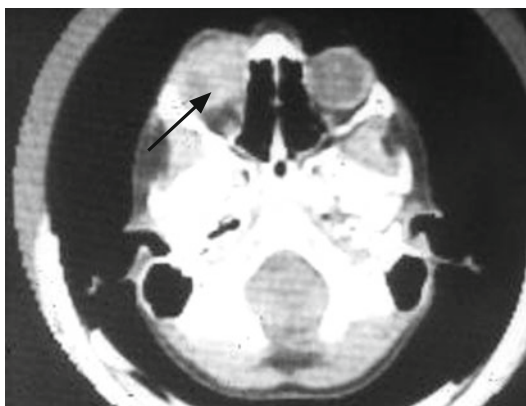

FIG. 1 CT scan of rhabdomyosarcoma (vertical arrow)

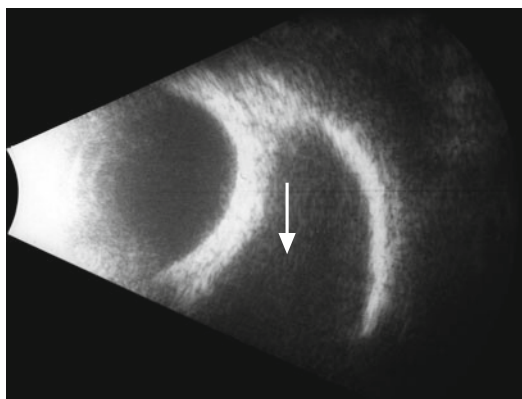

FIG. 2 B-scan of rhabdomyosarcoma (arrow)

## Part IV

### Blurred Vision

Blurred vision is the *sine qua non* of visual system symptoms. Concern about loss or reduction of the ability to see is a fundamental concern to any normal individual. Rarely, a psychotic patient may mutilate his own eye and suffer permanent damage. This can occur because of distorted feelings

of guilt that drive the sufferer to harm himself as punishment for the perceived sin of misuse of his eyes. In the Greek tragedy *Oedipus*, the king puts out his own eyes when he realizes that he has inadvertently killed his father and taken his own mother as wife.

# Case Study 64

## Phthisis Bulbi

TH is a 45-year-old Hispanic woman who was referred for echography to evaluate her eyes regarding any potential for vision. At the age of 25, she had suffered a psychotic episode and stuck a fork into each of her eyes. She had been unable to see light since that time and was mentally stable on medication. Examination found questionable bare light perception in the right eye and no light perception (NLP) in the left. Dense corneal opacities precluded visualization of the fundi.

Echography revealed bilateral phthisis bulbi with total retinal detachments, plaque-like choroidal calcification (Fig. 1), and short globes with axial lengths of 20.34 in the right eye and 21.1 in the left. The referring ophthalmologist was informed that there was no visual potential in either eye.

Sometimes the diagnosis of phthisis is not apparent, but the eye may be on the path to phthisis and surgical intervention may precipitate full phthisis.

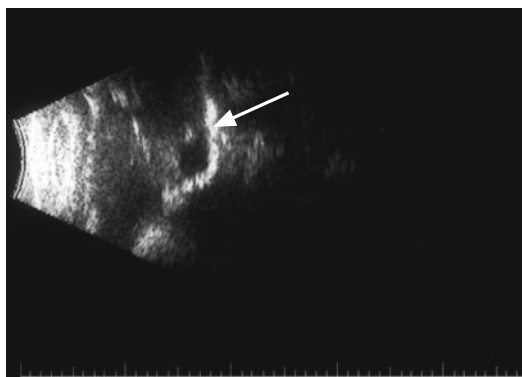

FIG. 1 B-scan of phthisical globe with calcified choroid (arrow)



# Case Study 65

## Pre-phthisis

AA is a 22-year-old man with a long history of pars planitis who had been treated over the years with topical steroids and subtenon's injections of Kenalog. He had undergone cataract surgery with the implantation of an intraocular lens. His vision had gradually worsened over the past several months, and he was found to have an occluded pupil. The fundus could not be visualized, so an ultrasound was requested. It showed diffuse intravitreal opacities and marked thickening of the choroid (Fig. 1). The axial length was almost 4 mm shorter in this eye than in the fellow eye. The surgeon had initially planned to explant the IOL and perform a vitrectomy but decided against this after the echography report was consistent with a pre-phthisical state. He felt that major surgical intervention would further push the eye into phthisis and elected to perform the minimally invasive procedure of the injection of intravitreal Kenalog.

When the patient presents with the complaint of a reduction in vision, a careful history is essential. Just as with eye pain, historical information must be gathered in a systematic way. The benefits of careful attention to the patient's specific complaint are immediate. The subtle nuances that emerge when looking directly at her while she relates the problem in her own words may lead the examiner in a different direction than was initially intended. Really listening, asking pertinent questions, and restating points for clarification are vital history-taking skills that pay important dividends in the final balance sheet of effective, caring medical practice.

The change in vision is analyzed regarding its character. Is it total or partial? Is it persistent or transient? The patient may describe it as a film over the eye or a cloud or a veil. It may be a dark spot in the center or a curtain covering a quadrant of the field of vision. Some patients may find it difficult to articulate the nature of the problem.

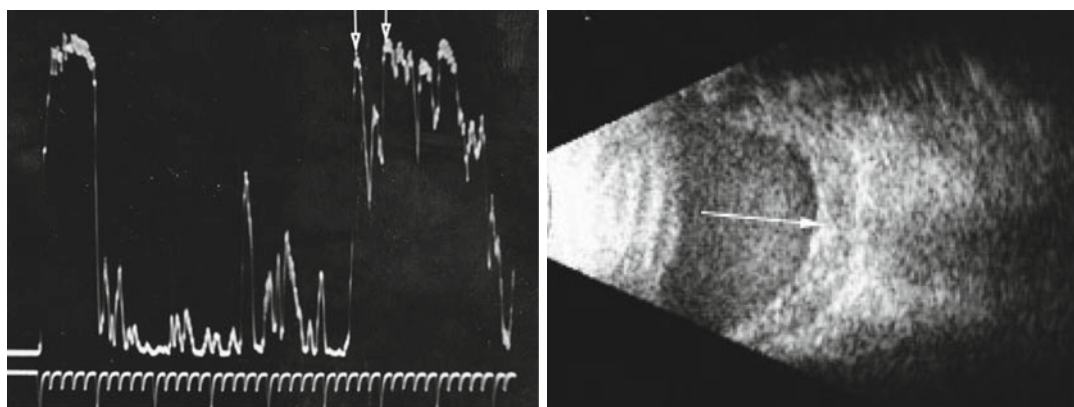

FIG. 1 Left: A-scan of thickened choroid (arrows). Right: B-scan of choroid (arrow)

One elderly lady said, “My vision just doesn’t seem right. I can’t look at something very long before it goes funny.” She had not used the word *double* to describe the problem, but on direct questioning she realized that she was seeing two objects. When either eye was covered, her symptoms went away.

The location of the visual deficit is important to elicit. The central scotoma of optic neuritis is different than the visual dysfunction of a homonymous hemianopsia. Some patients are not very good at explaining their symptoms, and this requires the examiner to ask simple and direct questions to refine exactly where in the field of vision the difficulty lies. It is helpful to ask the patient to look at the examiner’s nose at a distance of 1–2 ft and first describe what is seen with the normal eye in a case of unilateral visual loss. This eye is then covered and the affected eye is directed at the practitioner’s nose. “Now, tell me what you see as you focus on my nose but notice the face around it.” This is a valuable technique that can pick up a central or paracentral scotoma, an altitudinal defect, or a general depression in visual perception.

The onset and duration of the decrease in vision is then noted. The sudden catastrophic visual loss of a central retinal artery occlusion occurs over a few minutes to an hour. The slow progressive loss of an optic nerve sheath meningioma can happen over years without the patient being aware of it until it has resulted in substantial depression of vision. *Amaurosis fugax* is Latin for temporary blindness and describes episodes of grayouts or blackouts of vision that last from seconds to minutes. These

fleeting snatches of blindness often have a vascular basis due to transient embolic or vasospastic phenomena. In some cases it is obvious to the clinician that the process resulting in visual loss has occurred over a long time period, but the patient has only recently become aware of it. In such cases the patient briefly closed the normal eye and suddenly became aware that the vision was blurred in the opposite eye.

The degree of the reduction in vision is important to note. The evaluation and treatment of profound visual loss is usually urgent. The catastrophic loss of vision of a central retinal artery occlusion is often permanent but in some cases reversible if heroic measures are taken within the first hour. The vascular occlusion of arteritic optic neuropathy must be emergently treated with high-dose steroids to prevent further visual reduction and to protect the opposite eye. The descending curtain of a detaching retina must be promptly repaired before the macula separates and markedly worsens the prognosis for visual recovery.

The clinician must also pay attention to more subtle degrees of reduction of vision. The patient whose vision is recorded by the technician as 20/20-2 could easily be passed off as normal. However, when that patient is observed while reading the eye chart, it is apparent that it is not a sharp, crisp 20/20 but a slow and hesitating one. This requires the practitioner to deviate from his busy schedule and devote adequate time to more carefully evaluate the problem. Amsler grid testing, pupil evaluation, and possible formal visual field testing may be required.

# Case Study 66

## Optic Nerve Glioma

TM is an 8-year-old boy who had undergone strabismus surgery for esotropia and was also treated with glasses and patching for amblyopia. He had responded over 6 months to treatment with improvement to the 20/30 level of vision in the amblyopic right eye. However, on the next 3-month appointment he had dropped the visual acuity in that eye to 20/40-2. His ophthalmologist felt this was unusual with his parents' careful adherence to the glasses and patching regimen. A careful examination of the optic nerve was performed, and early disc pallor was noted that had not been previously observed.

Echography was performed and revealed right optic nerve thickening to 7.45 mm with a negative 30° test, meaning that the nerve thickness stayed the same on abduction of the eye. This suggested a solid enlargement of the nerve versus one due to increased intrasheath fluid (Fig. 1). Magnetic resonance imaging (MRI) scanning was then performed and demonstrated fusiform enlargement of the nerve with extension into the optic chiasm

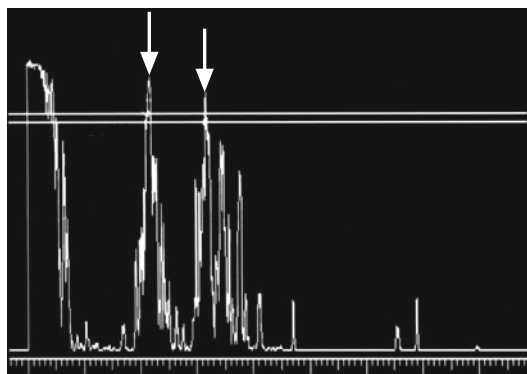

FIG. 1 A-scan of optic nerve glioma (vertical arrows)

(Fig. 2). Neurosurgical exploration later confirmed an optic nerve glioma. The child has been closely followed with repeat scans, and thus far, the tumor has not grown.

A low threshold of suspicion is very important for the patient in whom “things just don’t fit together.” The examiner is obligated to explain why a given patient cannot be refracted to 20/20. This is more difficult in someone with existing pathology, such as a cataract or macular degeneration. This can create a trap because the reduced visual acuity can be ascribed to the identifiable problem and the examination stops at this point and a more serious underlying disease process is missed.

Any associated symptoms can provide helpful clues to the diagnosis of the etiology of the change

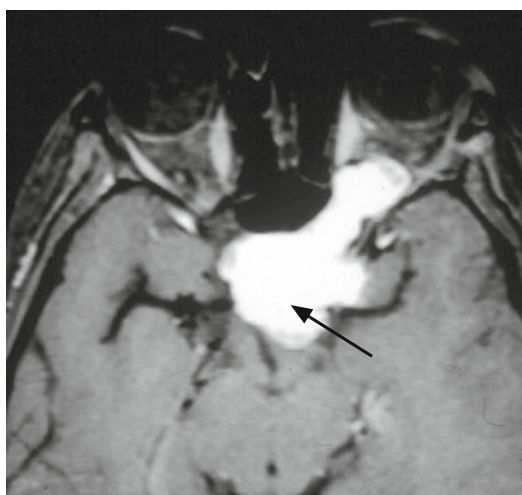

FIG. 2 Magnetic resonance imaging of glioma with the involvement of chiasm (arrow)

in vision. A rapid and variable change in refraction in association with increased thirst and urination is suggestive of diabetes. A 35-year-old woman who presents with reduced vision in one eye associated with pain on movement of the eye and paresthesias in her hand over the past year is likely to have a demyelinating disease, such as multiple sclerosis. It is important to ask the patient specific questions about such systemic problems as she may not see the correlation to the visual system and fail to volunteer the information.

Once a thorough history has been taken, the examination should start with a careful refraction to

document the best-corrected vision. This is the starting point in the evaluation of decreased vision. Patients often are not aware that there has been a change in the refraction, especially if it mostly involves one eye. They may close one eye for some reason and notice that the vision is blurred in the opposite eye. They then present at the clinician's office with the complaint of a "sudden drop in vision." It is essential that an accurate refraction be performed to initiate the evaluation of the visual system. Echography is sometimes useful in cases of dramatic refractive shift.

# Case Study 67

## Intumescent Lens

TA is a 54-year-old woman who presented with the history of a rapid reduction of vision in her left eye over the past several days. She had only worn glasses for reading up to this time and had no other ocular or systemic problems in the past. Examination found vision OD of 20/25 and OS of 20/100. However, vision OS was 20/30 to a near card without correction. Slit-lamp examination revealed mild nuclear sclerosis in the right lens and 2+ nuclear sclerosis in the left. The left anterior chamber appeared shallower than the right. Intraocular pressure was 12 mm OD and 19 mm OS.

A-scan echography revealed lens thickness OD of 3.41 mm and OS of 5.37 mm (Fig. 1). This was consistent with an intumescent lens. Immersion B-scan using a 10- and 20-MHz probe showed the swollen lens (Fig. 2). She was referred for cataract surgery because of the shallow anterior chamber and increased pressure.

Ultrasound biometry is therefore useful in the characterization of certain pathological conditions.

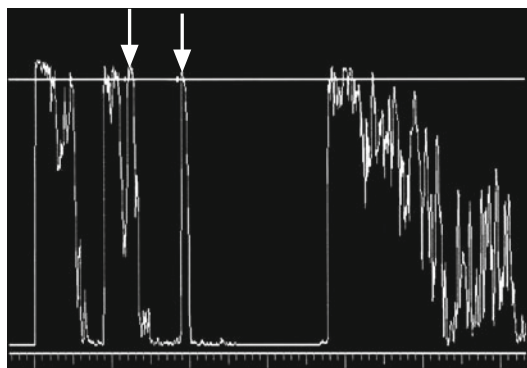

FIG. 1 A-scan of intumescent lens (*vertical arrows*)

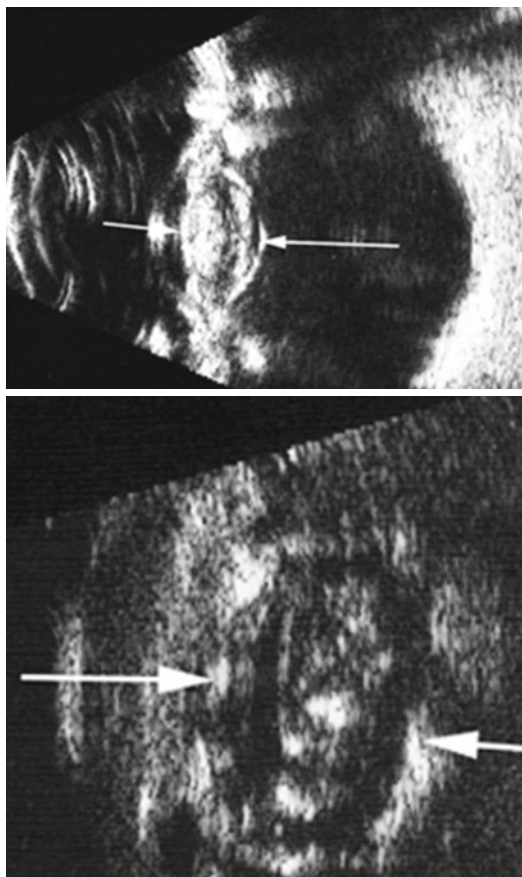

FIG. 2 *Top*: 10-MHz B-scan of lens (*arrows*). *Bottom*: 20-MHz B-scan of intumescent lens (*arrows*)

# Case Study 68

## Accommodative Spasm

SF is a 15-year-old girl with intractable seizures who had been treated with various antiseizure medications, including a new experimental drug. She had not worn lens correction in the past but presented with complaints of a recent dramatic decrease in vision in both eyes. Examination found uncorrected vision OU of 20/400 and a refraction of  $-8.00$  diopters OD and  $-7.50$  diopters OS. Keratometry measured 44.00 by 43.50 in her right eye and 44.50 by 44.00 in her left. A  $-$ scan biometry was performed, and the axial length of the right eye measured 23.49 mm and the left measured 23.25 mm (Fig. 1).

These measurements were not consistent with her highly myopic refraction. She underwent atropine cycloplegic retinoscopy with measurements of  $-0.75$  diopters OD and  $-0.50$  OS. These findings were felt to be diagnostic of accommodative spasm. She was treated with cycloplegics and reading glasses for near work. This resolved her symptoms, but over the

course of a year she developed  $-1.50$  diopters of myopia as confirmed by cycloplegic retinoscopy and was given appropriate contact lens correction.

If a refraction does not result in a satisfactory level of vision for the patient's age and general ocular status, then the pinhole test should be performed. This test is very useful to separate anterior segment problems, such as corneal irregularities or moderate cataract, from posterior segment abnormalities, such as macular degeneration or optic nerve disease. This is best done after the refraction with the prescription in a trial frame, one eye occluded and a pinhole occluder in front of the eye being tested. The room lights are dimmed, and the eye chart is set to a level at which the patient can realistically be expected to see it. He is then told to "move your eye or your head a little until you find the best hole through which to read some letters." He is encouraged to read down the chart as far as possible and given ample time to do this.

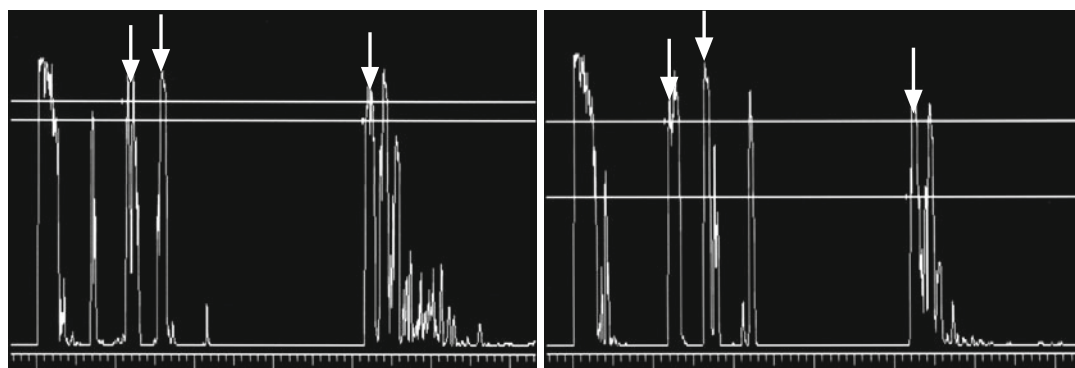

FIG. 1 Left: Axial length of right eye (arrows). Right: Left eye (arrows) (first arrow, cornea; second arrow, lens; third arrow, retina)

The pupils are then examined with attention first drawn to the direct response as the patient looks at a distant target in dim light. A penlight is held about a meter away and a little below eye level and shined directly first at one eye, and the briskness and degree of the constriction to light noted. It is then moved to the other side and the process repeated. Then the swinging flashlight or afferent pupil test is performed in which the light is shined directly into one eye with resultant constriction of the pupil. The light is then quickly moved across to the other eye and the response of the pupil is noted. Normally it will just start to dilate as the light is rapidly moved across from the other side and a slight constriction to direct light is noted. However, if there is an abnormality affecting the optic nerve then there is an absence of constriction and an apparent dilation of the pupil to the light as it is moved across. This seemingly paradoxical response is due to the consensual light reflex where the normal eye receives the light stimulus and through nerve pathways via the nucleus of Edinger–Westphal constricts the other eye's pupil. When the light is quickly moved across to the abnormal side, the direct light response

is not sufficient to hold the pupil at the same degree of constriction as the consensual reflex, and therefore, it seems to relatively dilate. This is not a true dilation to direct light but a relatively lesser degree of constriction.

The role of echography in the evaluation of visual loss is a very important one from the level of daily office practice to specialty referral at the tertiary care center. It complements the clinical examination and provides imaging of the visual system from the anterior segment to the apex of the orbit. It is superior to computed tomography (CT) or MRI in the resolution of intraocular pathology, although immersion techniques may be required to adequately visualize the anterior segment.

Ultrasound is of critical importance in the evaluation of the eye with opaque media of any cause. Sequentially, the anterior most example of media "opacity" starts at the eyelids. A relatively common problem is the squinty patient. Many children and some adults are very photophobic and resist attempts to examine the eye. This can present significant problems when pathology is likely and rarely abnormalities can be missed in a supposedly normal eye.



# Case Study 69

## Posterior Vitreous Detachment with Retinal Tear

AG is a 32-year-old man who was very sensitive to anything around his eyes. He had once tried to wear contact lenses but gave up when he took over an hour to insert them. He never had successfully completed a glaucoma test because he would not keep his eyes open for tonometry or air-puff testing. He noted the onset of light flashes and floaters in his right eye for several days and presented at the ophthalmologist's office at his wife's insistence. His visual acuity was 20/30-2 OD and 20/20 OS with a myopic correction of  $-6.00$  in each eye. His intraocular pressure could not be measured, and the peripheral fundi could not be examined with scleral depression or three-mirror contact lens examination because of the blepharospasm that these procedures precipitated.

Echography was performed through his closed lids and revealed the presence of a total posterior vitreous detachment (PVD) in the right eye with focal vitreoretinal traction with the appearance of an operculum overlying a retinal tear anterior to the 2:00 equator (Fig. 1). He was referred for photocoagulation around the tear with the plan to give him an oral sedative and an injection of lidocaine for a lid block.

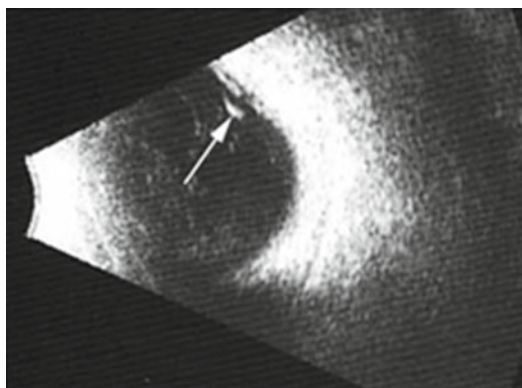

FIG. 1 B-scan of posterior vitreous detachment with traction retinal tear and operculum (arrow)

Echography can be especially useful in the evaluation of ocular trauma where the eyelids are sometimes edematous precluding adequate visualization of the globe. The ultrasound probe can be gently placed against the closed lids even in a case of suspected globe rupture.

# Case Study 70

## Ruptured Globe

MA is a 26-year-old man who ran into a tree while ski racing and suffered multiple facial bone fractures. The eyelids on the right were very edematous and ecchymotic. An attempt to examine the globe in the intensive care unit was done, but the view of the posterior segment was not adequate.

Echography was performed and revealed a ruptured globe on the right with vitreous incarceration at the site of rupture with an apparent choroidal hemorrhage (Fig. 1). It was planned to explore the globe for a rupture site when his medical condition stabilized.

The presence of a choroidal hemorrhage in the presence of trauma is evidence for a rupture of the globe unless proven otherwise.

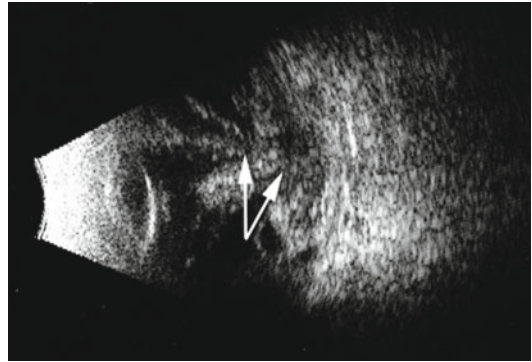

FIG. 1 Ruptured globe with vitreous membranes “pointing” to the site of rupture (*first arrow*) with an associated choroidal hemorrhage (*second arrow*)

# Case Study 71

## Choroidal Hemorrhage

AA is a 25-year-old who was hit in the eye with a paintball while playing without his protective goggles. He experienced immediate loss of vision and was seen by the ophthalmologist on call at the local emergency room. He had a total hyphema and was unable to perceive light. He was taken to the operating room that night and a 5-mm open wound of the globe anterior to and under the medial rectus tendon was repaired. Ultrasound was performed the next day and a massive choroidal hemorrhage was identified (Fig. 1). He was followed every 2 days by echography until the echodense choroidal blood began to become more echolucent after a week consistent with lysis of the clot. Drainage of the choroidal hemorrhage was discussed, but the patient was informed of his poor prognosis, so he elected not to have surgery.

Echography can also be helpful in recently operated eyes to evaluate the status of the globe after surgical complications. The probe should be thoroughly cleaned with alcohol, and care should be taken to not put any pressure on the eye.

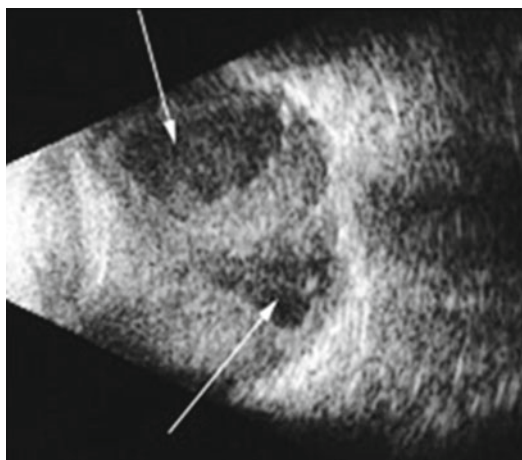

FIG. 1 B-scan of choroidal hemorrhage with partial lysis of clot (*arrows*)

# Case Study 72

## Giant Retinal Tear

AA is a 68-year-old man who underwent cataract surgery which was complicated by capsular rupture with loss of a large piece of the nucleus into the vitreous. The surgeon attempted several maneuvers to retrieve the piece including using a forceps inserted into the vitreous in an attempt to grasp the nucleus without success. An anterior vitrectomy was performed and an anterior chamber lens was inserted. On the post-op exam the next day, there was a cloudy cornea with no view of the posterior segment. The patient could see only light and he

was referred for echography. A high-reflective membrane was detected, but it was difficult to determine where it inserted in the fundus (Fig. 1). This was highly suggestive of a giant retinal tear, and the patient was referred to a retinal surgeon for surgical repair with the instillation of silicone oil.

A careful history is always important if there is any question of penetration of the globe by a foreign body. Individuals who work around power tools or hammer metal without safety glasses are especially at risk for this type of ocular injury.

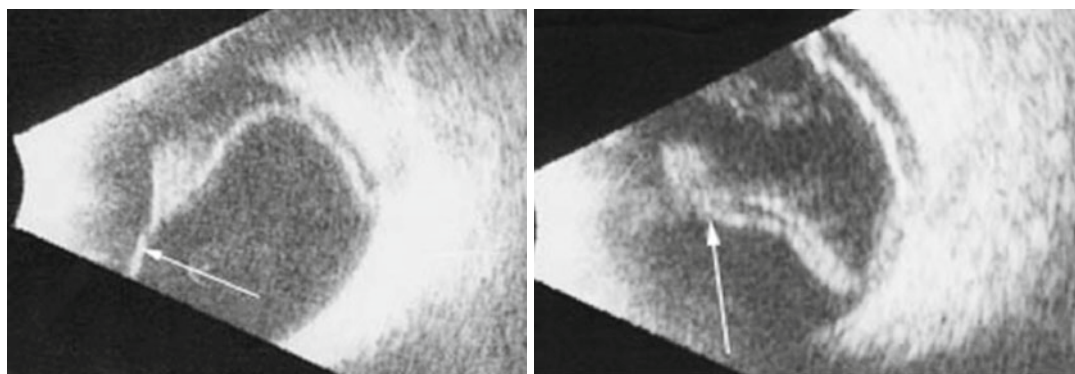

FIG. 1 *Left:* Peripheral view of retinal surface without attachment to the fundus. *Right:* Detached retina draped over the posterior pole

# Case Study 73

## Intrascleral Foreign Body

AA is a 27-year-old man who was hammering metal without safety glasses and felt a sharp pain in his right eye. His vision was somewhat blurred, but he decided to see if it would improve by the next day. However, he awoke in the morning with worsening of his vision, so he decided to seek medical attention and went to an emergency room. An intraocular foreign body was suspected based on the history and a CT of the globe was ordered. It was unclear whether the particle was intraocular or external to the globe so an ultrasound was ordered. The scan showed that the piece of metal was in the outer sclera (Fig. 1), so it was elected to treat the patient conservatively with topical antibiotics and steroids along with systemic antibiotics. The eye became more quiet and the vision returned to normal over 3 weeks. The metal was determined to be stainless steel and the risk of intraocular toxicity was felt to be minimal, so the plan was to follow the patient with periodic electroretinograms (ergs).

Occasionally other types of foreign material can become trapped within intraocular tissue.

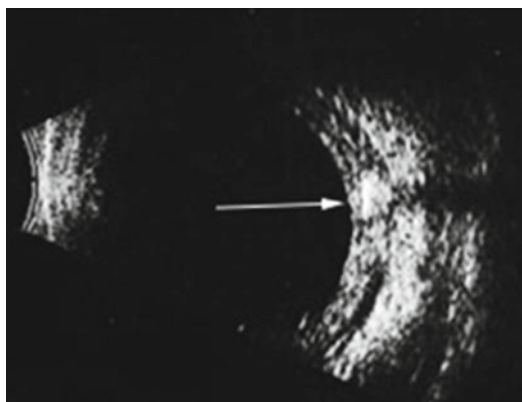

FIG. 1 B-scan of intrascleral foreign body (arrow)

# Case Study 74

## Intrachoroidal Silicone Oil

AA is a 25-year-old was hit in the right eye with a fist and suffered a ruptured globe. He was taken to the operating room where the laceration was repaired. He was followed up in the retina clinic where a retinal detachment was diagnosed both by indirect ophthalmoscopy and by ultrasound. This was repaired with a vitrectomy and the injection of intraocular silicone oil. The oil was later removed and a crystalline lens could not be identified. It was postulated that the lens had become dislocated from the trauma and an ultrasound was requested.

It showed a semiround echolucent structure within the choroid (Fig. 1). It was assumed that this was the lens, but on surgical exploration a pocket of silicone was discovered and no lens could be identified.

The eyelids can be weighed down from the edema of mechanical processes. Swelling resulting from trauma, inflammation, or hemorrhage can cause a tense closure of the lid that makes examination of the intraocular structures difficult. Echography is important in the evaluation of the globe and orbit in such cases.

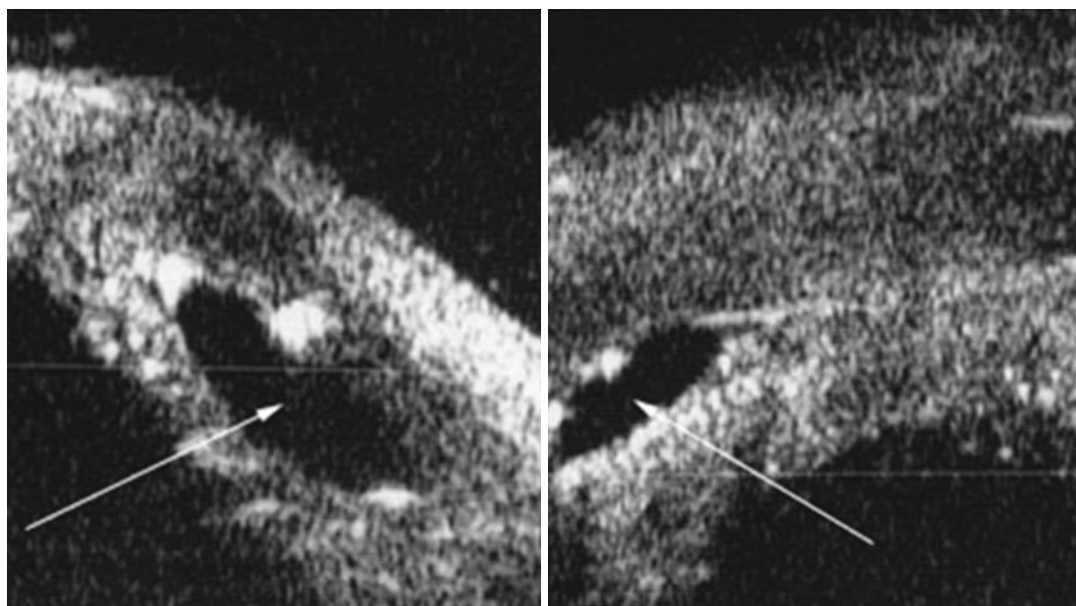

FIG. 1 *Left:* UBM (50 MHz) of silicone oil trapped in choroidal space. *Right:* View of silicone oil from another probe direction



# Case Study 75

## Subperiosteal Hemorrhage

TA is an 11-year-old boy who presented with an ecchymotic and ptotic left upper lid. He had awakened 2 days previously with mild aching around the eye and gradually worsening ptosis since that time with a bluish discoloration. He gave a history of a “helmet bump” to the side of his head while playing football 2 days prior to this occurrence but denied any direct injury to his eye. Examination showed almost complete closure of the lid with 2+ tense ecchymosis and mild tenderness. A partial elevation of the eyelid was performed and the globe appeared grossly normal, but the view was inadequate.

Echography was performed and demonstrated a clear vitreous cavity and attached retina. The orbit was imaged by B-scan and an echolucent, well-outlined subperiosteal space was seen in the superior orbit from 10:30 to 12:30 nasally to temporally and back into the mid-orbit posteriorly (Fig. 1). A-scan revealed very low reflectivity (Fig. 2). The differential diagnosis included a subperiosteal

hemorrhage or an abscess. The lack of clinical signs of inflammation or infection favored the diagnosis of hemorrhage, and the patient was told to return in a few days. He came back with improvement in the ptosis and a normal appearance to the globe.

Congenital eyelid closure includes blepharophimosis that can result in fusion of the eyelids accompanying severe microphthalmos or ultimately anophthalmos. The status of the globe or lack thereof is an important question in infants born with this anomaly.

True anophthalmia in which there is no ocular tissue is extremely rare. It is at the extreme end of the spectrum of microphthalmia, which is defined as an axial length of less than 19.0 mm in a child less than 1 year of age. It may be an isolated occurrence or related to one of several systemic syndromes. If the insult to the embryo occurs before the complete invagination of the optic vesicle, a cyst can form presenting in the newborn as microphthalmos with cyst.

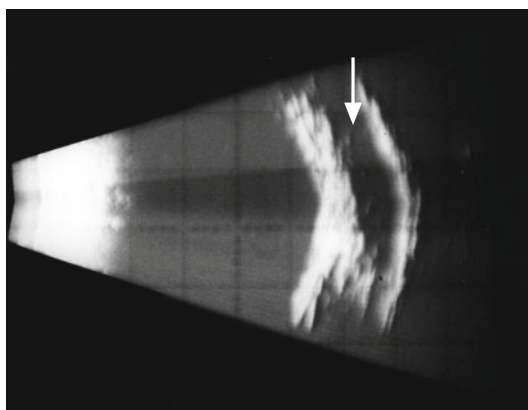

FIG. 1 B-scan of subperiosteal hemorrhage (vertical arrows)

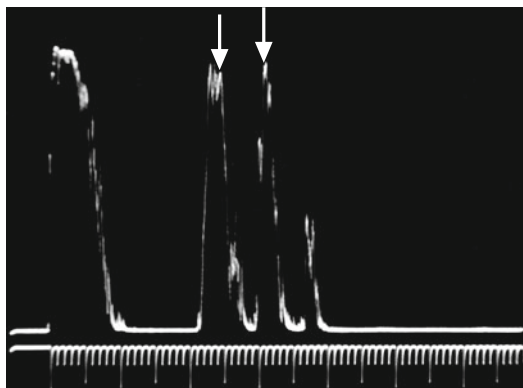

FIG. 2 A-scan of subperiosteal hemorrhage (vertical arrows)



# Case Study 76

## Microphthalmos with Cyst

A newborn baby was noted to have a small eye on the right side with partially fused eyelids. There was an impression of the presence of a globe but clinical examination was difficult.

Echography revealed a small vestigial ocular structure with the presence of a rudimentary lens and a large cystic component posteriorly (Fig. 1). The diagnosis of microphthalmos with cyst was made. There was no visual potential in the eye but the child was referred to oculoplastics for appropriate cosmesis of the lids and socket. The cyst became large enough to require intermittent drainage.

The cornea is the window into the eye, and anything that clouds this structure can interfere with the patient's view outwards and the examiner's view inwards. Corneal opacification can be due to a number of causes, including edema. Such swelling commonly occurs from failure of the endothelial pump system but can also result from fluid that has been forced into the epithelium and anterior corneal stroma secondary to increased intraocular pressure.

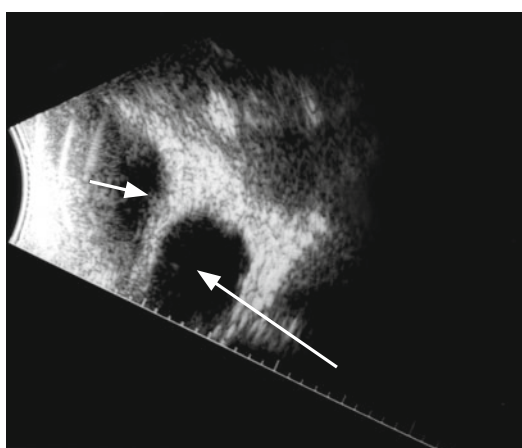

FIG. 1 B-scan of microphthalmos (*small arrow*) with cyst (*large arrow*)

Immersion echography is helpful in imaging the anatomy of the anterior segment in such cases.

# Case Study 77

## Topamax-Induced Angle Closure

LA is a 50-year-old man who presented with complaints of a rapid reduction in vision and moderate aching pain over the past 24 h. He denied any previous history of a similar event. His past medical history was positive for a seizure disorder and a recent increase in vascular headaches. He had taken two doses of Topamax starting 2 days previously. Clinical examination found visual acuity in both eyes of less than 20/400, but this was improved to 20/70 OD with a  $-2.50$  sphere and 20/80 OS with a  $-3.50$  sphere. He had no history of wearing glasses or contact lenses. There was 2+ corneal edema bilaterally and intraocular pressures of 45 OD and 47 OS. The indirect ophthalmoscope could visualize the optic nerves with a cup to disc ratio of 2/10 OU.

Immersion scanning was performed with a 20 MHz probe and then an ultrasound biomicroscope (UBM; 50 MHz). The angle was very narrow and the ciliary processes were rotated anteriorly (Fig. 1). He was treated conservatively with topical pressure lowering agents and the Topamax was discontinued. The pressure returned to normal within

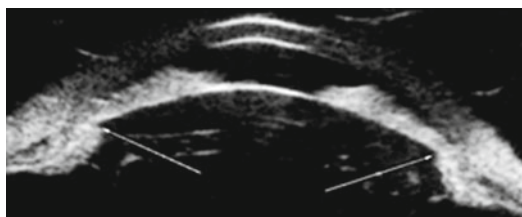

FIG. 1 Ultrasound biomicroscopy (35 MHz) of anterior rotation of ciliary body (*arrows*)

3 days, the corneal edema resolved, and the myopia disappeared.

Uveitic conditions can result in media opacities that obscure a view of the posterior segment. Chronic inflammation may lead to anterior chamber reaction, posterior synechiae with a miotic or, ultimately, an occluded pupil and cataract formation. Such sequelae of uveitis can result in a hazy view of the vitreous cavity and fundus. Such patients often come to cataract surgery and a preoperative ultrasound is mandatory to evaluate the globe.

# Case Study 78

## Cyclitic Membrane

FA is a 45-year-old woman who presented with complaints of poor vision in her right eye for several months. She had waited for her medical insurance to become effective before seeking medical attention. She initially experienced a red, painful eye, but it had become less irritated over time. Examination found visual acuity in the right eye of 20/80 and in the left eye of 20/20. Intraocular pressure measured 2 mm OD and 15 mm OS. Slit-lamp examination demonstrated 2+ mutton-fat keratic precipitates, 270° of posterior synechiae with a fixed pupil, and a 3+ nuclear sclerotic cataract. The posterior segment could not be visualized.

Echography revealed a partial posterior vitreous detachment with mild intravitreal dotlike opacities. On extreme peripheral view with the B-scan, a high-reflective membrane was detected retrolentally. An immersion scan was performed and demonstrated a cyclitic membrane bridging the temporal to the nasal ciliary body (Fig. 1). A shallow traction detachment of the ciliary body was present on immersion UBM (Figs. 2 and 3) that explained the relative hypotony in this eye.

The crystalline lens is remarkable in its ability to focus light on the retina with sufficient plasticity to change shape as the ciliary muscles contract. Lens opacities are ubiquitous as people age and generally require cataract surgery if they interfere with vision. Cataracts that obscure a view of the intraocular contents are an indication for echography. Less-dense opacities with an atypical presentation, such as a sector cataract in a younger patient, should also be investigated by ultrasound.

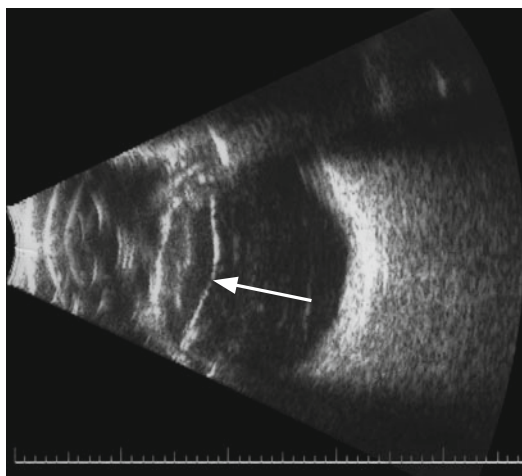

FIG. 1 Immersion scan of cyclitic membrane (arrow)

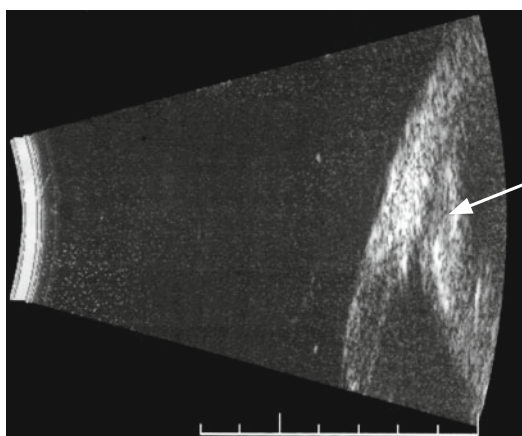

FIG. 2 20-MHz immersion scan of ciliary body detachment (arrow)

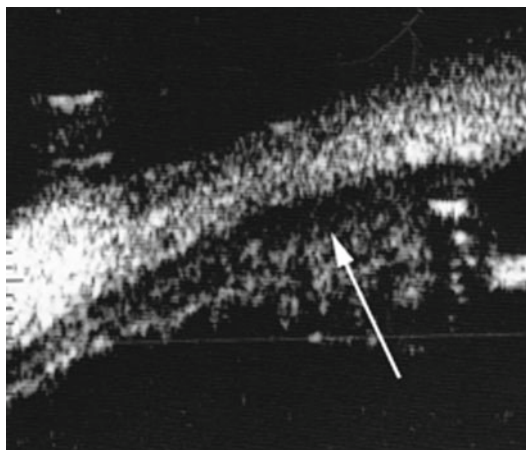

FIG. 3 50-MHz immersion scan of ciliary body detachment (*arrow*)

# Case Study 79

## Ciliary Body Melanoma

TB is a 43-year-old man with complaints of a film over part of the vision in his right eye for several months. It had seemed to descend from the lower part of his visual field and grow upwards into the center of his vision. Examination demonstrated best-corrected vision in his right eye of 20/60-2 and in his left eye of 20/20. His pupils were equal in size and reactive to light without an afferent defect. Slit-lamp examination discovered a sectorial cortical and posterior capsular lens opacity in the superior part of his lens that was encroaching into the visual axis. Dilated fundus examination was unremarkable with a normal retinal periphery. Because of his relatively young age and the unusual nature of the lens opacity, he was referred for immersion ultrasound examination.

Echography revealed a normal posterior segment. Immersion scanning was done using a scleral shell filled with methylcellulose and the anterior segment was visualized. A solid echodense mass was seen in the ciliary body in contact with the inferior pole of the lens (Fig. 1). The diagnosis

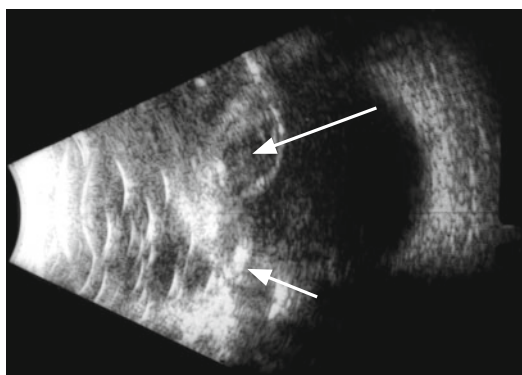

FIG. 1 Immersion scan of melanoma (*small arrow*) touching lens (*large arrow*)

was consistent with a malignant melanoma of the ciliary body.

Difficulty in inserting an IOL at the time of cataract surgery or postoperative malposition of the artificial lens may occasionally be due to a mass in the ciliary body.

# Case Study 80

## Ciliary Body Melanoma and IOL

EO is a 75-year-old woman who underwent uncomplicated cataract removal with intraocular lens implantation on her left eye followed a month later by surgery on her right eye. On her first postoperative visit, she was told that the lens in the right eye was “a little tilted” but this did not represent a problem. She felt that this eye never saw as well as the opposite eye, and she saw distorted images to the right periphery of her vision. One year later, she experienced flashes and floaters in the right eye and was evaluated by her ophthalmologist. He noted the IOL tilt had increased and incidentally diagnosed a posterior vitreous detachment. She dilated poorly, and he could not see the temporal peripheral retina well and referred her to a retinal specialist who thought he could just make out a dark shadow in the peripheral temporal fundus. She was referred for echography.

B-scan revealed a nearly spherical mass in the temporal ciliary body in contact with the temporal haptic of the IOL (Fig. 1). The lesion measured

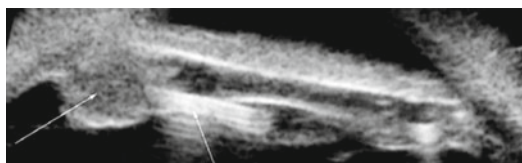

FIG. 1 UBM (35 MHz) of ciliary body tumor (*first arrow*) abutting intraocular lens implant (*second arrow*)

almost 5 mm in thickness by 8.3 mm in basal dimensions. These findings were highly consistent with a malignant melanoma of the ciliary body. The tumor was too large for radiation treatment and the patient underwent an enucleation. Pathology confirmed a spindle B melanoma.

Adults who present with unexplained refractive changes such as increasing astigmatism which are not explained by corneal topography should be evaluated by immersion echography for abnormal lens positions.

## Part IV

### Blurred Vision

Blurred vision is the *sine qua non* of visual system symptoms. Concern about loss or reduction of the ability to see is a fundamental concern to any normal individual. Rarely, a psychotic patient may mutilate his own eye and suffer permanent damage. This can occur because of distorted feelings

of guilt that drive the sufferer to harm himself as punishment for the perceived sin of misuse of his eyes. In the Greek tragedy *Oedipus*, the king puts out his own eyes when he realizes that he has inadvertently killed his father and taken his own mother as wife.



# Case Study 81

## Malignant Melanoma of the Ciliary Body with Lens Displacement

TA is a 56-year-old man who complained of a gradual distortion of the vision in his right eye over the past several months. Examination found vision in his right eye of 20/20 and in the left eye of 20/70 with his current glasses. Refraction documented an increased astigmatism of four diopters at an axis of 60°. Slit-lamp examination initially appeared unremarkable, but after dilation of the pupils, a sectorial cataract at 2:00 was noted. Fundus examination was unremarkable but the cataract blocked an adequate view of the peripheral retina and ciliary body.

B-scan was performed and demonstrated a solid mass lesion in the ciliary body at the 1:00–3:00 position. It was difficult to angle the A-scan perpendicular to the tumor, but the impression was that of a medium irregularly reflective lesion with moderate spontaneous vascularity. It was highly consistent with a malignant melanoma of the ciliary body. Immersion B-scan revealed a tumor that appeared to mechanically press on the lens that was felt to explain the irregular astigmatism (Fig. 1).

Inadequate visualization of the fundus by the ophthalmoscope should prompt an echographic evaluation of the cataractous eye, especially in a patient who has not been followed over time by his doctor

as the cataract progresses. The documentation of a thorough fundus examination within the past couple of years substantially reduces the chances of an unsuspected intraocular melanoma hiding behind a media opacity such as a cataract.

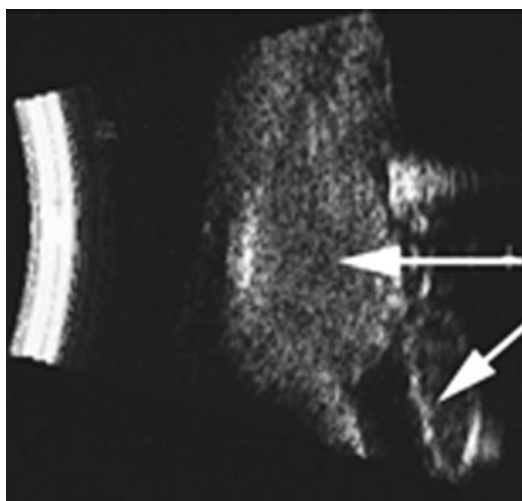

FIG. 1 MHz 20 immersion B-scan of ciliary body melanoma (*top arrow*) pushing on lens (*bottom arrow*)

# Case Study 82

## Choroidal Melanoma

TS is a 67-year-old woman who had not had an eye examination for several years and complained of progressively decreasing vision in her left eye for over a year. Clinical examination demonstrated a moderately dense nuclear sclerotic and cortical cataract that hindered adequate visualization of the entire fundus. Cataract surgery was scheduled and biometry was performed. There was some difficulty in obtaining a consistent axial length, and because the fundus could not be completely examined, she was referred for echography.

Ultrasound revealed a solid mushrooming mass near the temporal equator (Fig. 1). A-scan examination demonstrated low-to-medium, regular internal reflectivity with moderate spontaneous internal vascularity (Fig. 2). These findings were highly consistent with a malignant melanoma of the choroid. Cataract surgery was cancelled, and the patient referred to an ocular oncologist for management of the tumor.

There are a number of reports in the literature of unsuspected intraocular tumors that were not discovered until after cataract surgery. A study by Shields and Augsburger [28] reviewed 21 cases of cataracts that had been removed in the presence of unsuspected choroidal or ciliary body melanomas. They stated, "Since ultrasonography has become readily accessible to most ophthalmologists in countries with advanced medical care, it should be considered as a part of the preoperative evaluation in all patients who have a cataract which is advanced enough to prevent a clear fundus view. It should definitely be performed in patients who have a dense unexplained unilateral cataract." Peter et al. reviewed a series at the Armed Forces Institute of Pathology and found that 5.5 % of enucleated eyes

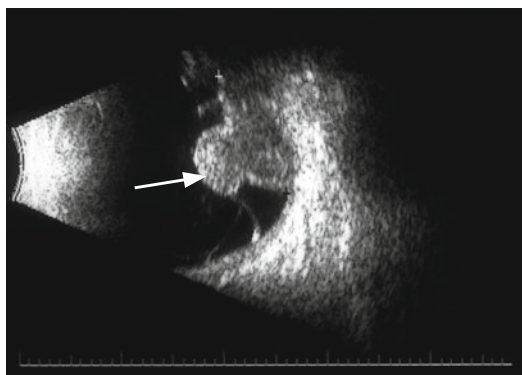

FIG. 1 B-scan of mushrooming melanoma (arrow)

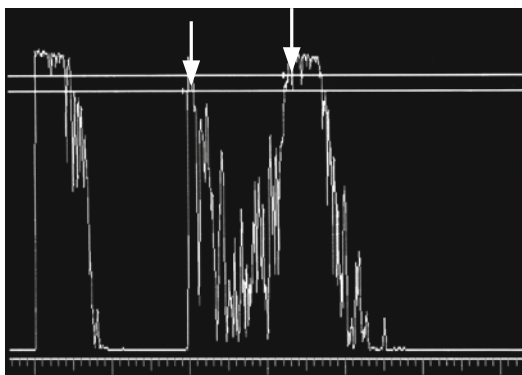

FIG. 2 A-scan of melanoma (vertical arrows)

(35 of 650) for melanoma were aphakic or pseudophakic. They state, "we believe that most of these tumors were large enough at the time of cataract surgery to have been detected if diagnostic ultrasonography had been performed" [29]. Shamma and Blodi [30] state that "a considerable delay in diagnosis and treatment of more than 10 % of eyes

containing advanced melanomas may result from an inability to visualize the tumor.” The possibility of such a potentially life-threatening lesion merits echographic imaging of an eye with a cataract or other media opacity that precludes adequate visualization of the posterior segment.

A subgroup of patients with media opacities masking an unsuspected intraocular tumor is those with long-standing blind or nearly blind eyes with

some degree of ocular discomfort. A study from the Armed Forces Institute of Pathology in 1963 found that 10 % of blind painful eyes harbored malignant melanomas or other tumors. Char states that this percentage of malignancies in such eyes still holds true [31]. Many of these eyes had experienced previous trauma or surgery. It is the standard of care in such an eye to perform diagnostic echography.

# Case Study 83

## Choroidal Melanoma in a Blind Painful Eye

DW is a 67-year old man with a 30+ year history of herpetic corneal scarring in his right eye. He had gradually lost the sight in that eye, and it had become blind and painful with bullous keratopathy. He was scheduled for evisceration, but the surgeon ordered an ultrasound to eliminate any intraocular tumors.

Echography revealed an inferior dome-shaped mass measuring  $3.63 \times 6.04 \times 8.76$  mm on B-scan. A-scan demonstrated medium-to-low internal reflectivity (Fig. 1) with a medium angle kappa (sloping internal signals from higher to lower as the sound beam passed through the lesion). Spontaneous vascularity was not seen.

The surgeon was informed that the lesion was suspicious for melanoma and he changed the surgical plan from evisceration to enucleation because of the concern of possible dissemination of a malignant tumor. Pathology confirmed a spindle B melanoma.

A type of media opacity inherent to current cataract surgical techniques is opacification or wrinkling of the posterior lens capsule. After extracapsular cataract surgery, the posterior capsule may become opacified and wrinkled over time. This occurs in 10–50 % of cases and is usually treated by YAG laser capsulotomy. One of the potential complications of this procedure is retinal tear and detachment. This is a relatively rare occurrence, but young myopic males are reported to be of higher risk than other groups of patients. It is useful to know if a patient being considered for YAG capsulotomy has a preexisting PVD that would put him at lower risk for a retinal tear because of the absence of vitreoretinal traction.

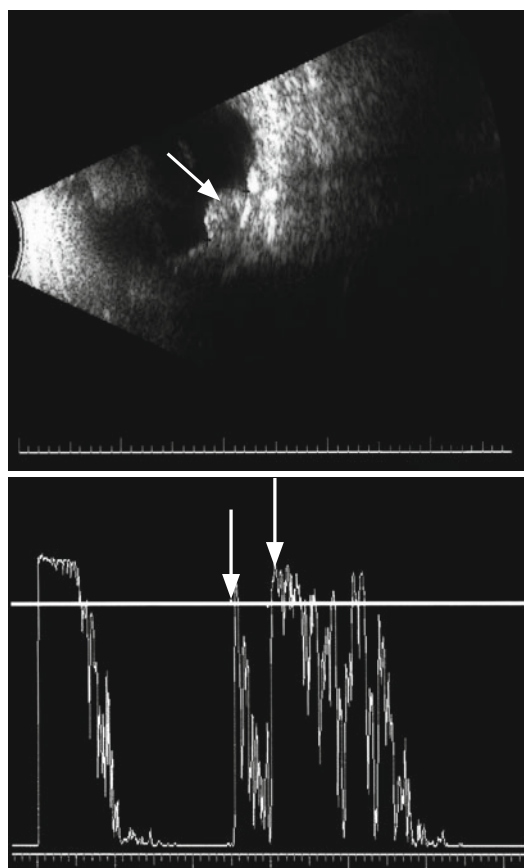

FIG. 1 Top: B-scan of the lesion (arrow). Bottom: A-scan of choroidal melanoma (arrows)

# Case Study 84

## Posterior Vitreous Detachment

CG is a 52-year-old man who had undergone cataract surgery in both eyes 2 years prior to presentation. Prior to intraocular lens implantation, he was highly myopic with a refraction OD of  $-10.00$  and OS of  $-9.50$ . He now complained of decreased vision in his right eye and visual acuity was measured at 20/70 in that eye and the left eye at 20/25. Slit-lamp examination showed moderate opacification of the posterior lens capsule in the right eye and slight opacification in the left eye. He was advised to undergo YAG laser capsulotomy on his right eye, but he seemed concerned about potential complications and asked a number of questions concerning the possibility of retinal detachment. His father had gone blind in one eye from a retinal detachment after cataract surgery.

The presence of a posterior vitreous detachment could not be verified on clinical examination because of the opacified posterior capsule. Echography was performed and demonstrated a total PVD (Fig. 1) with no evidence of vitreoretinal traction. He felt reassured that the possibility of a rhegmatogenous retinal detachment was minimal and proceeded with the laser procedure with resultant vision of 20/20 in that eye.

The existence of a PVD is also protective in patients with proliferative diabetic retinopathy. The neovascular scaffold that grows from the retina onto the posterior hyaloid face can undergo traction as the vitreous separates in a PVD and result in vitreous hemorrhage.

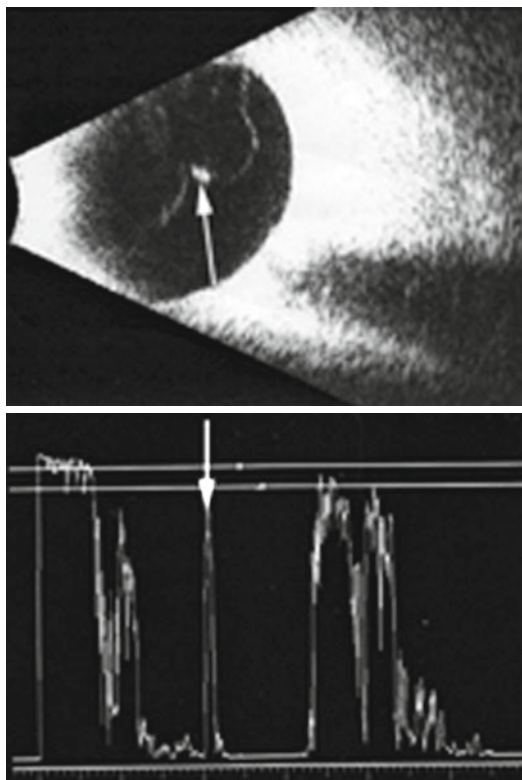

FIG. 1 Top: B-scan of posterior vitreous detachment with Weiss ring (arrow). Bottom: A-scan of PVD (arrow)

This chapter contains video segments that can be found by accessing the following link: <http://www.springerimages.com/videos/978-1-4614-7081-6>.

# Case Study 85

## Vitreous Traction

El is a 54-year-old woman with a 20-year history of type 1 diabetes. She had undergone panretinal photocoagulation in her right eye for proliferative retinopathy and scatter photocoagulation in her left eye for diabetic macular edema. She presented with a sudden loss of vision in her left eye which started as “seeing dots and streamers in my vision followed by almost total darkness.” Examination showed vision in her right eye of 20/30 and left eye finger count at 1 m. The fundus of the left eye could not be visualized by the ophthalmoscope (direct or indirect).

Echography was performed and revealed a partial PVD with apparent focal traction on a neovascular scaffold on the optic disc (Fig. 1). This finding prompted a recommendation by her ophthalmologist to proceed with vitrectomy within the next several days instead of waiting 6 months for the hemorrhage to clear spontaneously. The concern was that of recurrent hemorrhage with the vitreous-neovascular membrane traction that would reduce the chance of restoration of vision in that eye.

Media opacities, such as vitreous hemorrhage, can hide fundus lesions that are only detectable by echography. The sudden onset of flashes and floaters is often suggestive of a posterior vitreous

detachment, and this is associated with a retinal tear from 6 to 15 % of the time [32]. This is usually detectable on indirect ophthalmoscopy, but the presence of vitreous hemorrhage can preclude adequate visualization.

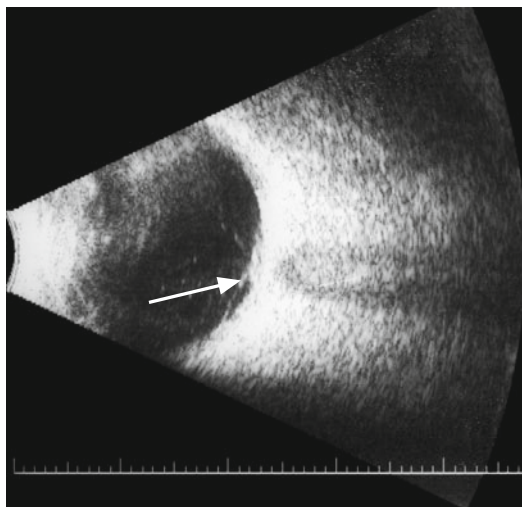

FIG. 1 B-scan of posterior vitreous detachment with traction on neovascular tuft (arrow)

# Case Study 86

## Retinal Tear

DJ is a 34-year-old man who noted flashes of light in the right eye for 2 days and then a “lacy cobweb with lots of little black specks” on the day of presentation at his ophthalmologist’s office. Examination revealed visual acuity of 20/200 with some variability as he moved his eye around. Ophthalmoscopy found a 2+ vitreous hemorrhage that obscured visualization of the peripheral inferior temporal fundus. Some vitreous membrane formation was noted, but retinal detail was hazy.

Echography was performed and demonstrated a total posterior vitreous detachment with moderate intravitreal hemorrhage. An area of vitreoretinal traction was noted at the 5:00 position anterior to the equator. There was the appearance of a flap tear but the adjacent retina was not elevated and no subretinal fluid could be detected (Fig. 1). He was carefully followed by daily echography to verify that the retina was not detaching. When the vitreous hemorrhage had cleared to allow a reasonable view of the fundus, photocoagulation around the tear was performed.

Echography can detect subretinal fluid in the presence of a retinal tear, and this provides

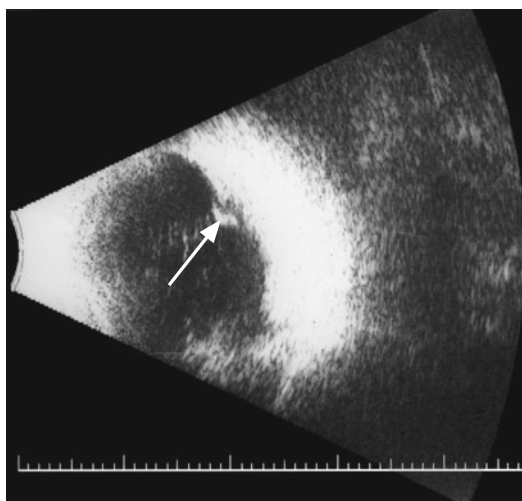

FIG. 1 B-scan of posterior vitreous detachment with vitreous traction on flap tear (arrows)

the retinal surgeon with information to assist in optimizing treatment options from laser to a scleral sponge.



# Case Study 87

## Retinal Tear with Subretinal Fluid

KP is a 32-year-old moderately myopic man who presented with the history of several days of flashing lights and “cobwebs with lots of tiny little dots” in his right eye. His vision was somewhat impaired by the floaters. Examination showed best-corrected vision in his right eye of 20/50 by moving his eye back and forth to see through the floaters. The visual acuity in the left eye was 20/20. Fundus examination found a mild vitreous hemorrhage in the right eye with a Weiss ring in the anterior vitreous. There was some clumping of blood inferiorly with the obscuration of the view of the retina in the inferotemporal quadrant.

Echography revealed a partial posterior vitreous detachment with moderate intravitreal opacities consistent with hemorrhage. A focal area of vitreo-retinal traction was noted at the 7:00 equator consistent with an elevated flap tear with focal subretinal fluid (Fig. 1). This was discussed with the patient, and he was advised to reduce physical activity, stop nonsteroidal anti-inflammatory drugs, and return every few days for repeat echography until the vitreous hemorrhage cleared enough to allow treatment of the retinal tear with careful monitoring of the degree of subretinal fluid.

Other causes of vitreous opacification include asteroid hyalosis. This condition is usually idio-

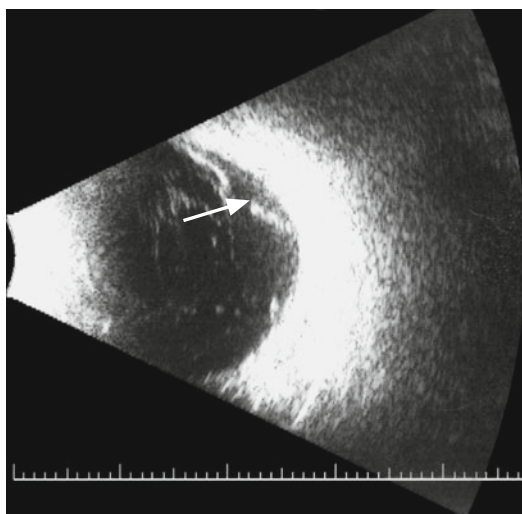

FIG. 1 B-scan of posterior vitreous detachment with vitreous traction and subretinal fluid (arrow)

pathic and often unilateral. It can be dense enough to preclude visualization of the fundus, but the patient generally has surprisingly good vision. The reason for this optical paradox is not understood. A patient presenting for the first time to the examiner is best served by an ultrasound evaluation of the eye to rule out fundus pathology.

# Case Study 88

## Choroidal Melanoma and Asteroid Hyalosis

GP is a 55-year-old woman who presented for a routine eye examination. She stated that for years she had not seen quite as well in her left eye as her right and noticed some floaters against a non-contrast background, such as a blue sky or white wall. Her visual acuity was measured at 20/20 OD and 20/30 OS. Ophthalmoscopy found moderately dense asteroid hyalosis in the left eye and the fundus was poorly seen.

Echography revealed a solid mass lesion near the equator. A-scan demonstrated low-to-medium internal reflectivity with mild spontaneous vascularity. The lesion measured 3.9 mm in height, 6.7 mm in circumferential basal dimension, and 7.2 mm in radial basal dimension (Fig. 1). It was highly consistent with a malignant melanoma of the choroid. A systemic workup was negative for metastases. Options were discussed with the patient and she elected to undergo treatment with a radioactive iodine plaque.

Inflammatory conditions, such as intermediate and posterior uveitis, can opacify the vitreous cavity. This may be idiopathic such as in pars planitis or due to a specific entity, such as toxoplasmosis. Echography is essential in the evaluation of the posterior segment in such conditions. The status of the retina and choroid can best be evaluated by A- and B-scan.

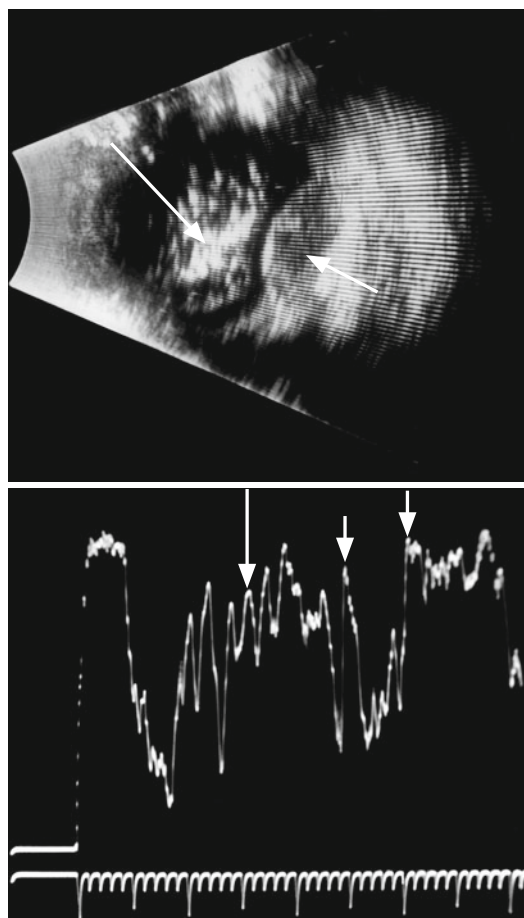

FIG. 1 *Top*: B-scan of choroidal melanoma (*small arrow*) behind asteroid hyalosis (*large arrow*). *Bottom*: A-scan of choroidal melanoma (*small arrows*) behind asteroid hyalosis (*large arrow*)

# Case Study 89

## Ocular Toxoplasmosis

MB is a 26-year-old woman who had a history of a “spot” in her left eye since childhood. Her vision had always been good, and she was seen by an optical chain store optometrist every few years to update her contact lens prescription. Dilated fundus examination had not been performed during the last several years. She noted the onset of a “film” over her left eye for several days. This progressed to the point where she could only make out vague shapes and forms. She had no complaints of pain or tenderness. Examination by an ophthalmologist found best-corrected vision OD of 20/20 and of hand motions at 1 m in the left eye. There was a mild anterior chamber reaction with trace flare and cells and dense vitreous cells. Indirect ophthalmoscopy suggested the presence of a lesion just above the macula (“headlight in the fog”). Other fundus details were obscured by the vitreous opacities.

Echography demonstrated 2+ vitreous dot-like opacities and a small solid lesion just above the macula. A- and B-scan of the lesion showed high internal reflectivity and no vascularity (Fig. 1). Calcification was not detected. The differential diagnosis included toxoplasmosis and the patient was begun on therapy with triple sulfa and trimethoprim. The vitreous inflammation cleared steadily over several weeks and allowed a view of the fundus with the ophthalmoscope. A yellowish elevated lesion adjacent to an area of chorioretinal scarring was seen which was typical for toxoplasmosis.

Neoplastic intraocular lesions can incite vitreous reaction. Such vitreous debris can mask the inciting malignancy. Echography is essential in detecting and differentiating such an entity.

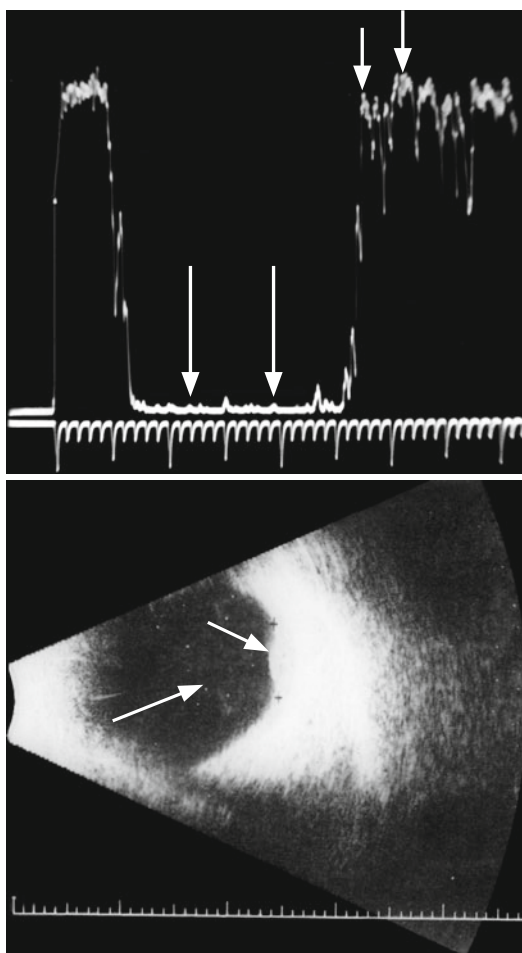

FIG. 1 Top: A-scan of toxoplasmosis lesion (small arrows) with vitreous cells (large arrows). Bottom: B-scan of toxoplasmosis lesion (small arrow) with vitreous cells (large arrow)

Another example of a malignant process with vitreous involvement is the central nervous system (CNS) large-cell lymphoma. There is a strong correlation between intraocular non-Hodgkin's lymphoma and involvement of the CNS. The vitreous opacities are distinctively larger than other

cellular infiltrates that can invade this cavity. This condition is not uncommonly misdiagnosed as chronic uveitis, but a high level of suspicion should exist for lymphoma when a patient over 40 presents with what appears to be intermediate uveitis.

# Case Study 90

## Ocular Large-Cell Lymphoma

MT is a 52-year-old man who presented with complaints of “spots” in his vision and generalized blurring. His past medical history was unremarkable. Examination of the eye documented visual acuity of 20/20 in the right eye and 20/70 in his left eye. No keratoprecipitates were noted on the corneal endothelial surface and the anterior chamber was clear. The vitreous was hazy with larger yellowish cells floating within it. The diagnosis of pars planitis with intermediate uveitis was made and he was treated with topical and oral steroids. The process was not changed after 2 weeks of treatment, so an injection of subtenon’s triamcinolone was given. He was seen in another 2 weeks with no improvement.

Echography was performed and 3+ vitreous opacities were noted with focal thickening of the retinochoroid layer (Fig. 1). This finding was felt to be unusual for uveitis, so a vitreous biopsy was recommended. Cytology demonstrated large-cell lymphoma. A spinal tap was performed and showed lymphoma cells in the cerebrospinal fluid. An MRI scan showed enhancement of the brain’s meningeal coverings.

A potentially devastating cause of vitreous opacification is endophthalmitis. This can occur via endogenous sources, such as an infection at a distant site in the body. It more commonly is associated with an exogenous seeding of microorganisms, such as penetrating trauma or surgery. The combination of reduced vision, eye pain, and a red angry eye is highly suggestive of infectious endophthalmitis, but the presence of one or more of these findings should raise suspicions for the entity. It is critically important to diagnose endophthalmitis at the earliest stage. This potentially blinding

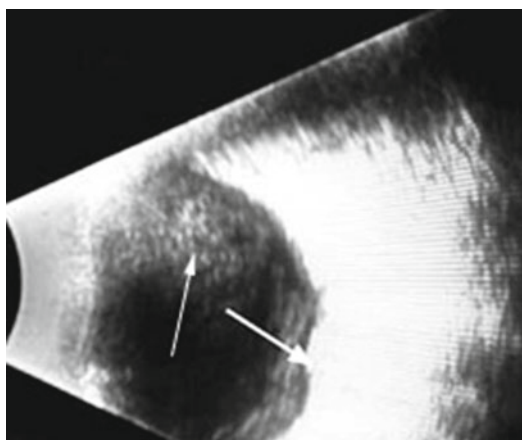

FIG. 1 B-scan of choroidal large-cell lymphoma with vitreous cells (*first arrow*) and choroidal lesion (*second arrow*)

condition can progress over hours, necessitating the institution of appropriate treatment promptly. Mild vitreous opacities may be difficult to detect if the anterior segment is not clear. A patient who has recently undergone intraocular surgery is at risk for endophthalmitis and rapid diagnosis is critical. The classic signs of pain and decreased vision may be subtle especially in the immediate postoperative period when the vision is not expected to be perfectly clear because of mild corneal edema and anterior chamber reaction.

B-scan is useful in demonstrating the formation of membranes and dotlike vitreous opacities, but this is usually a later finding as the process advances to the level of a vitreous abscess. A-scan is helpful in the early stages. The probe is placed

against the eye and the gain is increased by 6 dB above the tissue sensitivity setting ( $T+6$ ), which significantly increases system sensitivity. The vitreous cavity is examined for tiny vertical deflections above the baseline, which can be the first sign of vitreous reaction. As the process advances, the echographic findings become more

pronounced. The cellular reaction coalesces into membranes with more prominent opacities on B-scan and higher spikes on A-scan. The retino-choroid layer is thicker as it becomes edematous from the generalized inflammation and in some cases from direct invasion of the tissue by the infectious organism.

# Case Study 91

## Endophthalmitis

AB is a 72-year-old man who underwent cataract surgery in the right eye and was seen in the office the next day for a postoperative checkup. The cataract was a stage 4 sclerotic nucleus, and phacoemulsification had been performed for a prolonged period of time because of the density of the nucleus. He complained of a mild aching pain during the night and blurry vision. Examination found visual acuity of 20/400 in the right eye with a moderate amount of corneal edema and 2 to 3+ cells and flare in the anterior chamber. The vitreous and fundus could not be well seen because of the anterior segment changes of corneal swelling and anterior chamber reaction. He was sent home and instructed to use topical antibiotic and steroid drops. He called 4 days later and stated that his symptoms were worse and he was concerned. He was brought back to the office, and the clinical findings were about the same with possibly a slight increase in the anterior chamber reaction.

The B-scan showed a partial posterior vitreous detachment. However, the A-scan gain was set at T+6 and demonstrated multiple tiny blips in the vitreous cavity (Fig. 1). This was interpreted as early vitreous reaction with a differential diagnosis including hemorrhage or inflammatory cells. In the clinical setting of recent cataract surgery, the diagnosis of endophthalmitis was made, and he was referred to a retinal specialist for a vitreous tap and the injection of intraocular antibiotics. As recommended by the collaborative endophthalmitis study,

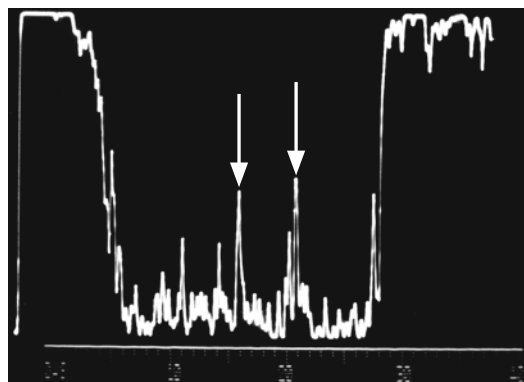

FIG. 1 A-scan of vitreous opacities in aggressive endophthalmitis (arrows)

vitrectomy was not performed because the patient had vision at the 20/400 level. If it had been hand motions or worse, then vitrectomy would have been indicated [33].

He was followed daily over a week with serial A-scans to monitor the vitreous reaction. His clinical symptoms improved concurrently, and an adequate view of the fundus could be obtained at this time. He ultimately improved to a visual acuity of 20/40 as the vitreous reaction cleared and the corneal edema resolved. The final culture report was read as “significant *Staphylococcus epidermidis*.”

Endophthalmitis can follow an indolent course as a low-grade iritis that does not respond to treatment with anti-inflammatory medications.



# Case Study 92

## *Propionibacterium acnes* Endophthalmitis

AA is a 76-year-old woman who had experienced recurrent bouts of iritis in her right eye since her cataract surgery 8 months prior to evaluation. These responded to topical steroids with remission of her symptoms as long as she took the drops, but they recurred within 2–3 weeks when she stopped them. Her intraocular lens appeared well centered, and there was no evidence of white plaques on her lens or in the bag. Immersion ultrasound with a 20-MHz probe showed amorphous material in the capsular bag (Fig. 1).

This was suggestive of inflammatory or infectious material, so a 50-MHz scan was performed for higher resolution of the bag and the intraocular lens implant (Fig. 2). This was felt to be most consistent with an infectious agent such as *Propionibacterium acnes* (*P. acnes*). The material was aspirated during surgery and then the bag was irrigated thoroughly and intracameral antibiotics were injected. Aspirated material was sent for culture and grew out *P. acnes*. Her symptoms rapidly resolved.

In some cases of severe endophthalmitis, the purulent reaction to the invading organism can result in the vitreous cavity becoming a sequestered pus pocket.

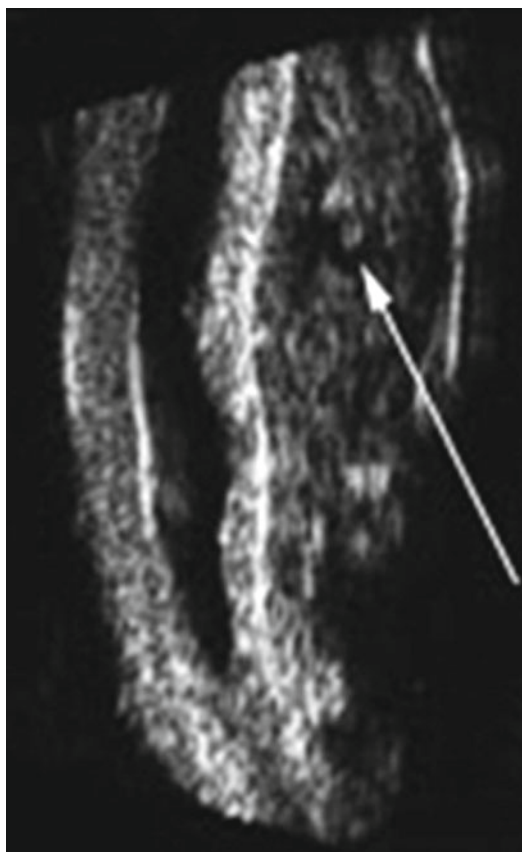

FIG. 1 Capsular bag containing diffuse opacities (arrow)

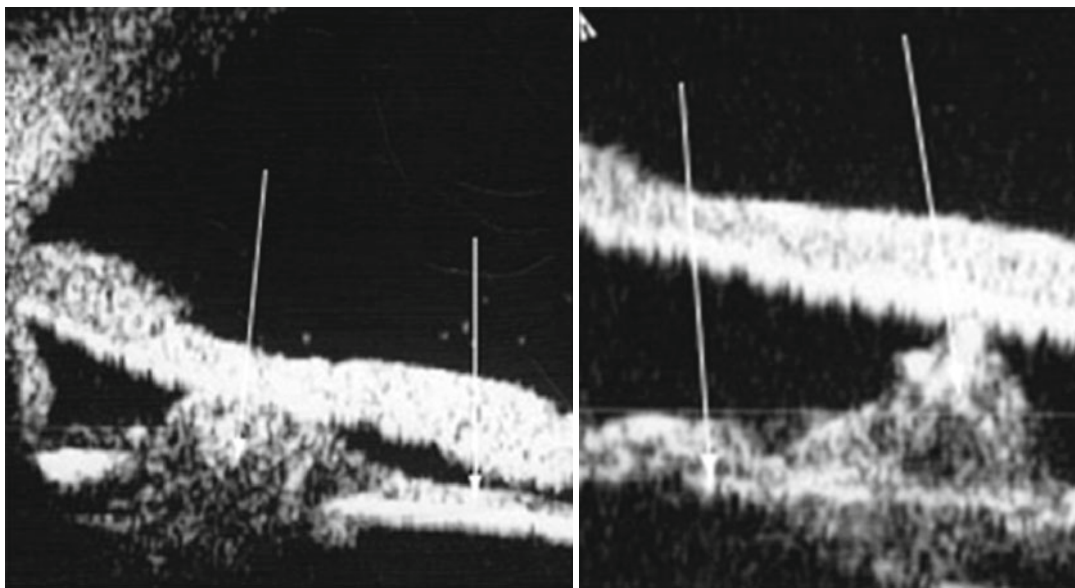

FIG. 2 *Left*: UBM (50 MHz) of *P. acnes* growing on intraocular lens (*arrows*). *Right*: Another area of *P. acnes* growth

# Case Study 93

## Vitreous Abscess

AA is a 7-year-old child who complained to his parents about a red painful right eye. His mother took him to her ophthalmologist who diagnosed iritis and started treatment with topical steroids and cycloplegics. He returned a few days later without improvement in his symptoms. The frequency of topical steroids was increased and the boy returned with worsening of his symptoms and a hypopyon was noted. He was referred to the uveitis clinic at the university medical center and an examination under anesthesia was scheduled. Ultrasound showed dense vitreous opacities and a focal condensation consistent with a vitreous abscess (Fig. 1). A foreign body was not distinguishable from the dense vitreous membranes on

B-scan, but A-scan showed a high spike consistent with an intraocular foreign body. On the basis of this information, a vitrectomy was performed and intraocular antibiotics were infused. The boy's parents were questioned more thoroughly, and the mother finally remembered that her son had been playing with a hairbrush 2 days before his eye became inflamed. Analysis of the vitrectomy aspiration found a thin fiber consistent with a hairbrush bristle.

Other causes of high-reflective vitreous membranes include a detached posterior hyaloid face with blood deposited on it from a vitreous hemorrhage. This increases reflectivity on A- and B-scan and can simulate detached retina.

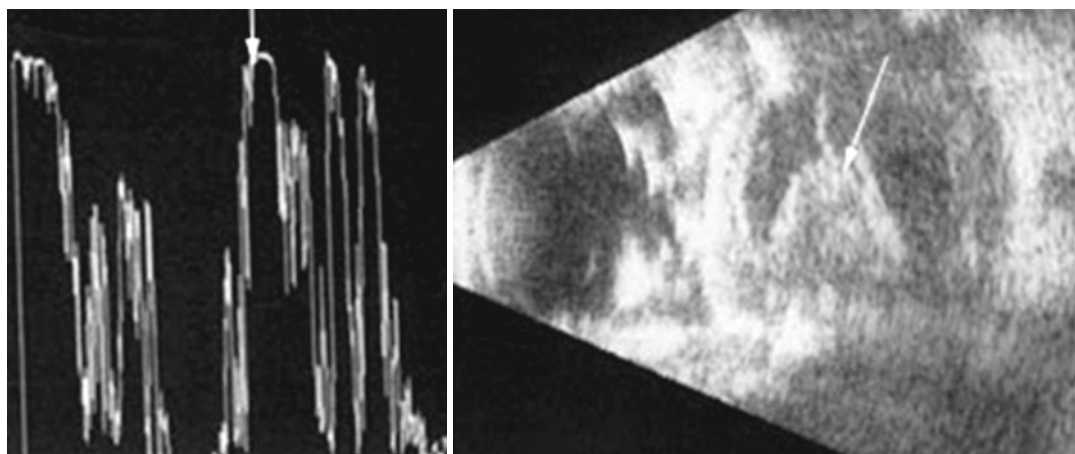

FIG. 1 *Left:* A-scan with high spike consistent with foreign body (arrow). *Right:* B-scan with vitreous abscess (arrow)

# Case Study 94

## Vitreous Hemorrhage

MV is a 75-year-old man with a history of dry macular degeneration treated with oral antioxidants. He noted some distortion of the vision in his left eye but delayed making an appointment with his ophthalmologist. He was seen on an emergency basis 3 weeks later with the complaint of loss of central vision in that eye. His visual acuity was 20/25 OD and he could only count fingers in the left eye. Clinical examination found moderate vitreous hemorrhage with an obscured view of the posterior pole.

B-scan showed a high-reflective membrane that was suspicious for retinal detachment, but it seemed to arise from an area of subretinal hemorrhage (Fig. 1). A-scan demonstrated a preretinal vitreous membrane that was about 80 % high compared to the initial signal (Fig. 2) and was relatively mobile on eye movements. This was consistent with detached vitreous with blood on the posterior hyaloid face. The patient was told to return in 3 weeks and the subretinal blood had mostly resolved.

The most common cause of vitreous hemorrhage is diabetic retinopathy with other causes including retinal vein occlusion, vitreous detachment, break-through bleeding from subretinal neovascularization, and trauma.

Anterior segment causes of blurred vision include abnormalities of the crystalline lens. Abnormalities of lens position can occur such as its displacement by a cyst of the iris and ciliary body

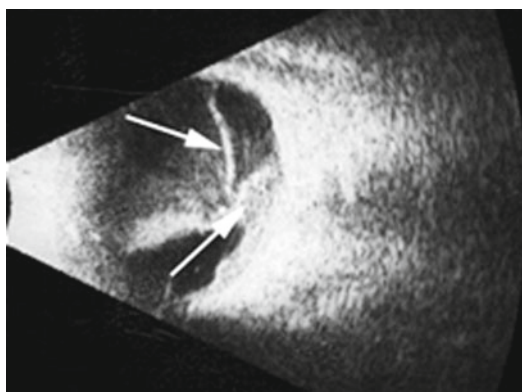

FIG. 1 B-scan of posterior hyaloid (*top arrow*) and subretinal hemorrhage (*bottom arrow*)

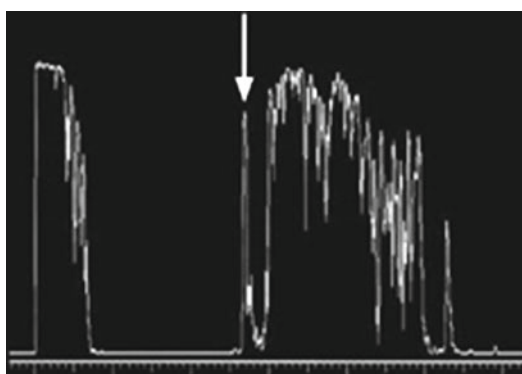

FIG. 2 A-scan of posterior hyaloid (*arrow*)

that has become large enough to push on the lens. In these cases, a bulge in the iris is often noticed in slit-lamp examination. The only way to accurately characterize such a cyst is by immersion echography.

This chapter contains video segments that can be found by accessing the following link: <http://www.springerimages.com/videos/978-1-4614-7081-6>.

# Case Study 95

## Ciliary Body Cyst

DH is a 25-year-old woman who saw her optometrist because of blurred vision in her left eye over several months. Examination was unremarkable except for a 2-diopter increase in astigmatism in that eye and a temporal iris bulge.

An ultrasound biomicroscope (UBM) with a 50-MHz probe visualized the anterior segment and detected multiple iris and ciliary body cysts (Fig. 1). The largest ones were contiguous with the lens. This was felt to be the basis for the increase in astigmatism.

Such cysts have been reported to cause angle closure glaucoma by forward pressure on the iris. Iris and ciliary body cysts are benign lesions, but they can rarely be mimicked by cavitary changes in a malignant melanoma of the ciliary body. It is postulated that some melanomas undergo internal necrosis as they outstrip their own blood supply. This necrotic semiliquefied tissue has internal reflectivity on echography similar to that of vitreous tissue and thus appears cystic on A- and B-scan (Fig. 2).

Another category of "lens tilt" astigmatism is zonular dehiscence or laxity. This can be caused by congenital conditions such as Marfan's syndrome, familial ectopia lentis, and homocystinuria in the phakic patient. The ophthalmologist is often called upon to evaluate patients for such conditions by examining the lens with the slit lamp for the presence of subluxation

or displacement. Pseudoexfoliation of the lens can occur later in life. These patients may have weakening of the zonules that puts them at higher risk for complications in cataract surgery with the implantation of an intraocular lens implant (IOL). In pseudophakic patients with a history of pseudoexfoliation, there are increasing reports of late zonular dehiscence with subluxation of the IOL that was placed in the capsular bag at the time of surgery. In some cases, the IOL may float backward and forward into the vitreous with one haptic acting as a hinge.

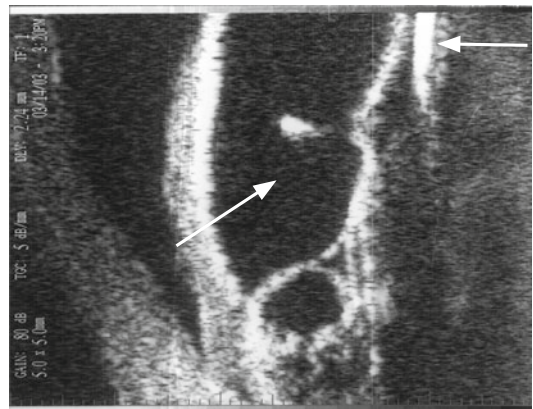

FIG. 1 Immersion scan of large ciliary body cyst (*bottom arrow*) pushing on lens (*top arrow*)

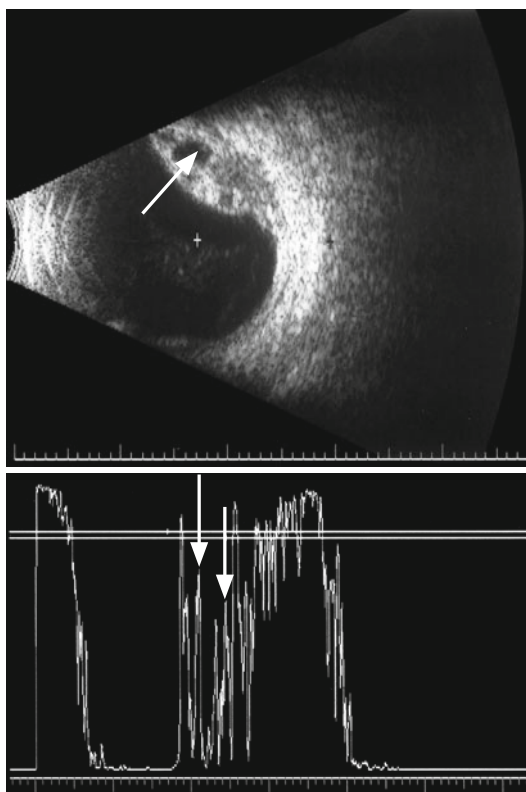

FIG. 2 *Top*: B-scan of cavitary changes (*arrow*) in ciliary body melanoma. *Bottom*: A-scan of cavity (*arrows*)



# Case Study 96

## Dislocated Intraocular Lens Implant

SA is a 66-year-old woman with a history of pseudoexfoliation who underwent cataract surgery with the implantation of an intraocular lens implant (IOL) 6 years before presenting to her ophthalmologist with the complaints of fluctuating vision. There was the impression of instability of the IOL on examination but it did not appear to be subluxated.

Immersion B-scan was performed, and the IOL was demonstrated to move excessively back and forth into the vitreous with the superior haptic hinged in the ciliary sulcus (Fig. 1). The patient was scheduled for an IOL removal and replacement with an anterior chamber lens.

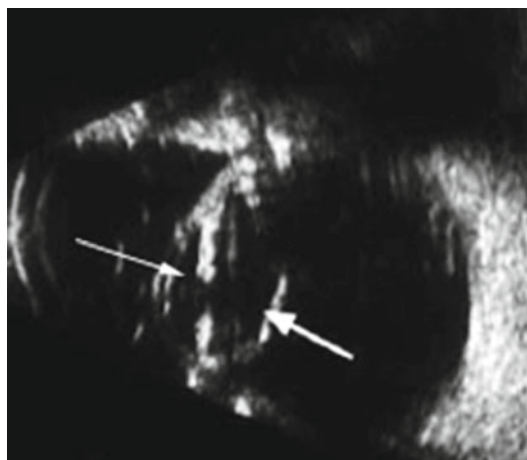

FIG. 1 B-scan of intraocular lens implant dislocated into vitreous (*second arrow*), iris (*first arrow*)

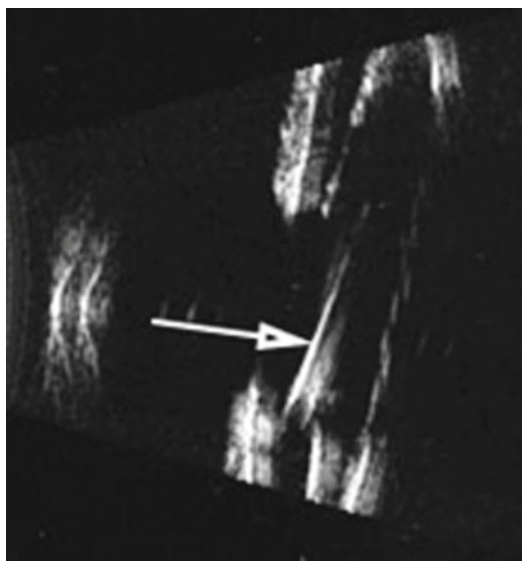

FIG. 2 Immersion B-scan (20MHz) of a tilted IOL (*arrow*)

Immersion ultrasound is useful in determining the IOL position in patients where it is difficult to do so clinically. It is not uncommon for one haptic to be in the capsular bag and the other haptic in the ciliary sulcus. This can sometimes result in optical distortions and could potentially be a cause of the UGH syndrome (uveitis–glaucoma–hyphema). Figure 2 shows such a case of a tilted IOL.

The crystalline lens capsule can be injured with ocular trauma, and echography can be useful in determining its status and can assist in determining the optimal IOL placement.



# Case Study 97

## Ruptured Anterior Lens Capsule

AA is a 26-year-old man who was trimming bushes and turned his head and was poked in the right eye with a branch. He recoiled from the pain and noted rapid reduction of vision in that eye. He was seen in an emergency room and was felt to have a possible corneal laceration. The ophthalmologist on call confirmed the laceration and also noted lens opacification. The patient was scheduled for surgery that evening and a small central stellate laceration was sutured shut. The anterior chamber was thoroughly irrigated and a “white fluffy” material was noted which was sent for culture. Vancomycin was injected into the anterior chamber, and the patient was started on systemic and topical antibiotics. Echography was performed 2 days later and showed a normal posterior segment, but an anterior segment exam with a glove sleeve over the probe suggested a rupture of the anterior capsule (Fig. 1). Because of this, it was elected to schedule him for an aspiration of the lens with an insertion of a posterior chamber IOL.

Posterior lens capsule defects are not uncommon in polar cataracts. These dense white central capsular opacities are one of the presentations of congenital cataracts. Vasavada and Singh- reported a 36 % incidence of posterior capsular rupture at cataract surgery in 22 cases of polar cataracts [34]. These defects can be masked by the opacity, but it is very helpful to diagnose the defect preoperatively, so appropriate modifications of the cataract surgery can be made such as minimal or no hydrodissection.

AA is a 42-year-old woman who had been told years ago that she had a “spot” in the lens of her

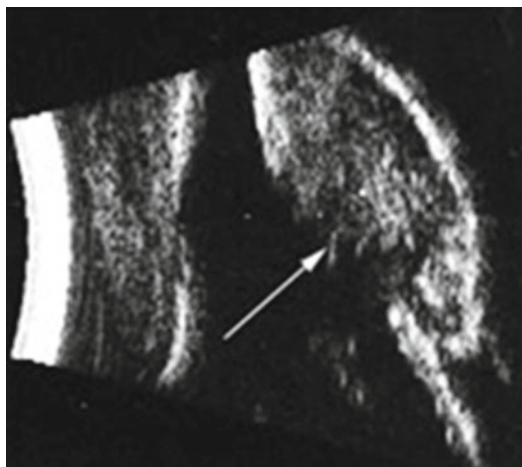

FIG. 1 Rupture of the anterior lens capsule (arrow)

right eye. This had not affected her visual function until during the last few months she noted a significant drop in vision in that eye. Examination found best-corrected vision in that eye of 20/100 with a significant posterior subcapsular cataract which included a round paracentral fibrotic plaque. She was anxious to have cataract surgery, but her surgeon was concerned about a possible polar cataract with a posterior capsular defect which would significantly increase the risk of posterior capsular rupture during surgery. Immersion ultrasound with a 20-MHz probe demonstrated a focal capsular defect (Fig. 2), so the patient was informed of the increased risk of complications and proceeded with surgery. Meticulous surgical technique with minimal hydrodissection resulted in the preservation of

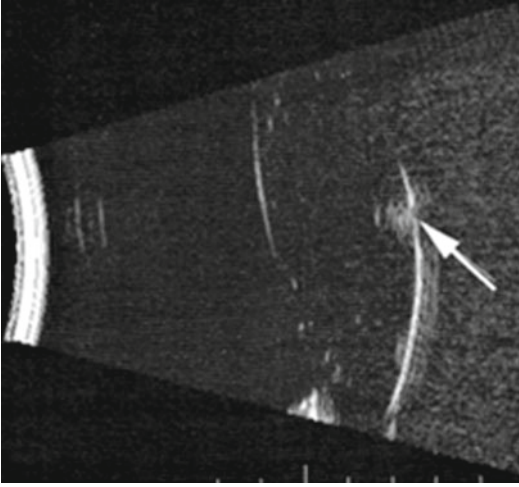

FIG. 2 Defect in posterior capsule (*arrow*)

the posterior capsule and successful implantation of a posterior chamber lens in the capsular bag.

Many types of posterior segment pathology can result in decreased vision. The retina is composed of the rod and cone photoreceptor cells with complex interconnections between them and the bipolar and retinal ganglion cells. This neural tissue is subject to numerous insults from a variety of sources. Many of these are directly visible by means of the direct and indirect ophthalmoscope, but echography is a useful tool when the problem is less apparent.

# Case Study 98

## Shallow Retinal Detachment

TT is a 57-year-old commercial pilot with a history of high myopia. His right eye had suffered penetrating trauma a number of years ago that had been successfully repaired by repair of a corneal laceration and removal of a cataractous lens with implantation of an intraocular lens. He presented to his ophthalmologist with complaints of flickering lights and a shadow in the upper part of his right visual field. Examination found best-corrected vision in that eye of 20/20-2. The anterior segment was unremarkable by slit-lamp examination except for an old inferior corneal scar with iris to the cornea. The fundus appeared normal by ophthalmoscopy. He was referred to a neuro-ophthalmologist, who could not find a cause for the symptoms. He returned to his primary ophthalmologist, who performed echography.

B-scan revealed a very shallow detachment of the inferior retina. A-scan confirmed a maximally high and steeply rising spike consistent with the retina (Fig. 1). This separation of the retina had been difficult to visualize because of the corneal scar. He was referred to a retinal specialist for surgical repair.

Shallow retinal detachments can be difficult to see because of the subtle degree of elevation above the underlying choroid. An important clue is the complaint by the patient of seeing a “shape” or “curving surface” to one side of the field of vision. This history necessitates a very careful fundus examination.

Many types of posterior segment pathology can result in decreased vision. The retina is composed of the rod and cone photoreceptor cells with complex interconnections between them and the bipolar and retinal ganglion cells. This neural tissue is subject to

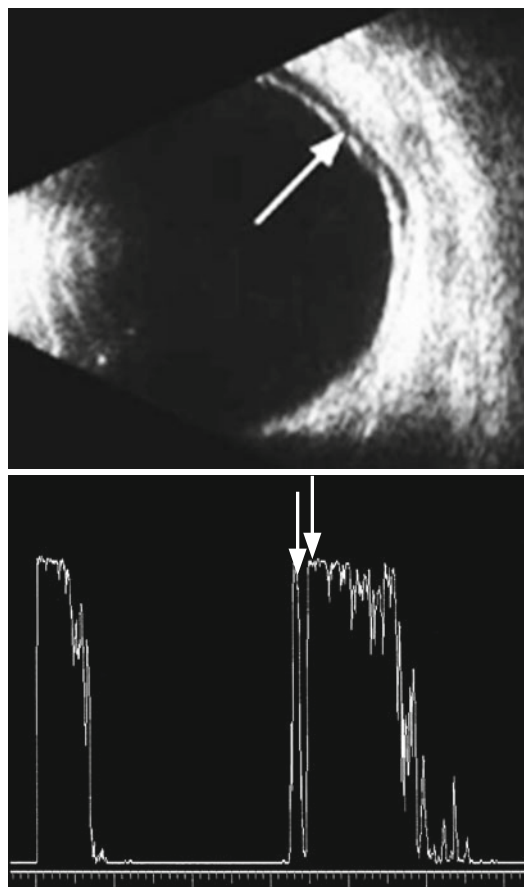

FIG. 1 *Top*: B-scan of shallow retinal detachment (arrow). *Bottom*: A-scan of the detachment (arrows)

numerous insults from a variety of sources. Many of these are directly visible by means of the direct and indirect ophthalmoscopes, but echography is a useful tool when the problem is less apparent.

Another cause of visual acuity problems is macular hole formation. Donald Gass theorized that horizontal vitreoretinal traction forces at the fovea can initiate hole formation [35]. Such traction can be missed even with contact lens retinal biomicroscopy. The imaging capability of echography can demonstrate partial separation of the posterior hyaloid that is not visible on clinical

examination. Optical coherence tomography (OCT) technology is challenging ultrasound this area and can demonstrate subtle posterior hyaloid separation that is not observable by the standard 10-MHz B-scan. High-frequency 15- to 20-MHz B-scan probes focused on the posterior pole are being introduced that will further increase resolution.

# Case Study 99

## Macular Traction

MT is a 70-year-old woman who complained of blurriness of her right eye. She said that sometimes lines appeared wavy. Examination found 2+ nuclear sclerosis bilaterally and mild retinal pigment epithelial changes in both maculae. A fluorescein angiogram was performed and showed a few focal retinal pigment epithelial (RPE) window defects bilaterally but no other abnormalities.

Echography was performed, and B-scan demonstrated partial separation of the posterior hyaloid face at the macula (Fig. 1). An impending macular hole was diagnosed, and she was carefully followed for further evolution of the process. When she returned in 3 months, her symptoms had subsided and repeat echography revealed complete separation of the vitreous. She was reassured that the risk of a macular hole was minimal because of the release of tractional forces.

A new therapeutic agent, ocriplasmin is now available which can induce a PVD in some patients. This is postulated to be advantageous in certain high-risk patients, such as those with vitreoretinal traction at the macula, diabetics with high-risk characteristics for proliferative retinopathy, and high myopes with peripheral lattice degeneration. Echography is the ancillary modality in documenting the anatomy of the vitreoretinal interface in one such study.

The choroid contains most of the blood supply to the outer retina. Various disease processes can

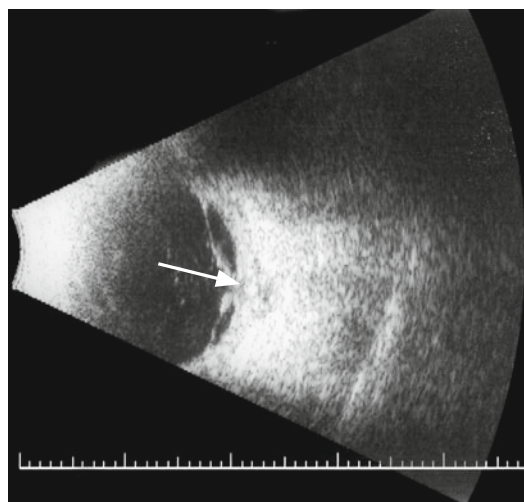

FIG. 1 B-scan of posterior vitreous detachment with macular traction (*arrow*)

affect this tissue with resultant decrease in vision. Echography is able to document thickening of the choroid whether due to the edema of an inflammatory process, such as Vogt–Koyanagi–Harada syndrome, or the solid thickening of a malignant process, such as en plaque melanoma.

Inflammatory cells as part of several diseases can invade the choroid. The adjacent retina and sclera can also be involved.

# Case Study 100

## Sympathetic Ophthalmia

KG is a 43-year-old Hispanic migrant worker who had been struck in the right eye by a piece of metal as he was hammering on a metal rod. He did not seek medical care for several days because of his nonresident status, but finally the pain became intense and he went to the local emergency room. The small hospital in the rural area where he worked did not have an ophthalmologist on staff. The emergency room doctor put the patient on both oral and topical antibiotics and advised the patient to seek out a specialist in a city about 50 miles away. He delayed this for several more days and was finally seen by an ophthalmologist more than a week after the initial injury.

He was found to have a corneal-scleral laceration with iris to the wound. He was taken to surgery, where the laceration was repaired and necrotic uveal tissue was excised. He was noted to have a dense cataract and moderate anterior chamber reaction. The intraocular pressure in that eye was 5 mm and 16 mm in the left eye.

The fundus was imaged with echography, and he was found to have diffuse retinochoroidal edema (Fig. 1). It was suggestive of early phthisis bulbi, and only palliative treatment with topical anti-inflammatory drugs and cycloplegics was prescribed.

He was lost to follow up for several months but then returned to the ophthalmologist with complaints of some aching in his opposite eye with blurry vision. Examination found a phthisical right eye with no light perception and 20/50 in the left eye. Slit-lamp examination of the left eye found a mild flare in the anterior chamber and a slightly hazy vitreous. The retinochoroid layer appeared edematous, and two foci were noted of yellowish infiltrates.

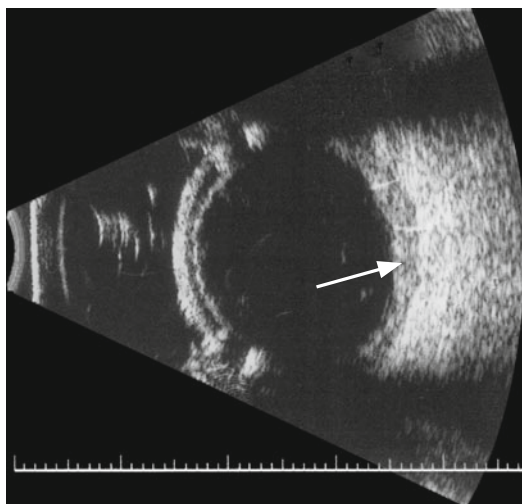

FIG. 1 B-scan of choroidal thickening in pre-phthisis (arrow)

Echography was performed and mild thickening of the choroid was revealed with medium-to-high internal reflectivity (Fig. 2). This differential diagnosis first included sympathetic ophthalmia. The patient was immediately started on high-dose topical and systemic steroids with resolution of the process over several weeks and decreased choroidal thickening.

The optic nerve is derived from the axons of the retinal ganglion cells and is subject to some of the same inflammatory and malignant processes near its exit though the sclera. Its retrobulbar portion can be involved by orbital disease entities that do not involve the intraocular tissues. A common feature of optic nerve pathology is reduced vision, and the visual deficit is usually a central scotoma. A helpful

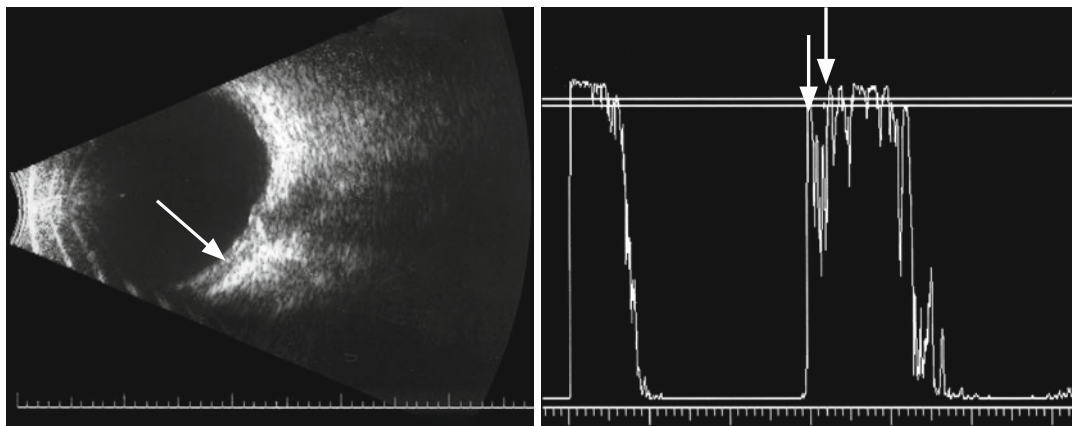

FIG. 2 *Left:* B-scan of choroid in sympathetic ophthalmia (*arrow*). *Right:* A-scan of choroid (*arrows*)

test of optic nerve disease is to shine a penlight first in the normal eye and then the abnormal one. The patient is asked to grade the light intensity in each eye on a scale of 1–10. Color vision is a very sensitive test in the early phases of optic nerve dysfunction, so the same eye-to-eye comparison can be made with a red target such as a mydriatic bottle cap. These findings in association with an afferent

pupil defect are highly characteristic of optic nerve involvement by a disease process.

The major processes that can involve the optic nerve are vascular, inflammatory, and neoplastic. Echography is especially helpful with the latter two, but specialized ultrasound techniques such as color Doppler are required to evaluate blood flow abnormalities.



## Part IV

### Blurred Vision

Blurred vision is the *sine qua non* of visual system symptoms. Concern about loss or reduction of the ability to see is a fundamental concern to any normal individual. Rarely, a psychotic patient may mutilate his own eye and suffer permanent damage. This can occur because of distorted feelings

of guilt that drive the sufferer to harm himself as punishment for the perceived sin of misuse of his eyes. In the Greek tragedy *Oedipus*, the king puts out his own eyes when he realizes that he has inadvertently killed his father and taken his own mother as wife.

# Case Study 101

## Central Retinal Artery Embolus

TH is a 51-year-old man who presented to the emergency room with a history of a sudden loss of vision in his right eye 3 h previously. He was found to have vision in that eye of light perception with 20/20 in his left eye. An ophthalmology consult was requested and documented a 3+ afferent defect on the right and a cherry red spot in the fovea consistent with marked retinal edema. No emboli were seen.

B-scan was performed the next day and revealed embolic material posterior to the lamina cribrosa lodged in the central retinal artery (Fig. 1). This observation prompted a workup for a source. Carotid duplex scanning showed only a focal atherosclerotic plaque that was considered nonsignificant. Transesophageal echocardiography was performed, and a calcific plaque was noted on the aortic valve. He was scheduled for open heart surgery with valve replacement.

The most common solid tumors of the optic nerve include gliomas in children and meningiomas in adults.

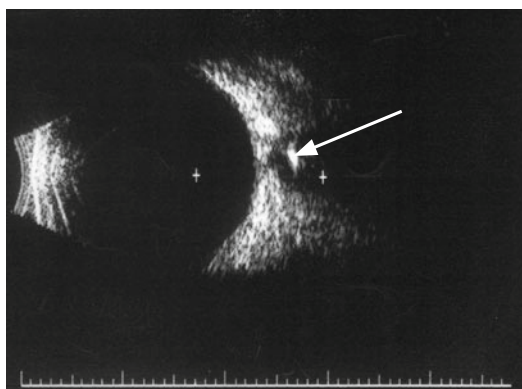

FIG. 1 B-scan of embolic material in central retinal artery (arrow)

# Case Study 102

## Optic Nerve Sheath Meningioma

JB is a 37-year-old woman with complaints of gradually decreasing vision over the past 9 months in her right eye. It seemed to fluctuate, and at first she ascribed the symptom to overuse of her eyes on the computer. However, it continued when the stress of work had decreased and she became concerned enough to seek attention.

Examination found vision in the right eye of 20/30-1 and the left eye of 20/20. Exophthalmometry measured 2 mm of proptosis of the right eye. Intraocular pressures and the anterior segment were normal in both eyes. A 1+ afferent pupil defect was noted in the right eye. Fundus examination revealed engorged vessels on the surface of the right optic disc. A visual field examination demonstrated a central scotoma on the right and a normal field on the left.

An A-scan revealed thickening of the right nerve that measured 9.4 mm compared to 3.8 mm on the left. The nerve sheaths were abnormally thickened relative to the optic nerve (Fig. 1). A 30° test was negative on the right, which suggested a solid thickening of the nerve and was evidence against excess optic nerve sheath fluid as the cause.

An MRI scan demonstrated thickening of the optic nerve sheath consistent with optic nerve sheath meningioma (Fig. 2). The echographic and MRI findings were felt to be diagnostic and obviated the need for a nerve sheath biopsy. She was observed, and as the vision declined, she was referred for radiation therapy.

A rare cause of infiltration of the optic nerves in older individuals is central nervous system lymphoma. It may result in fulminant disc and parapapillary swelling which is a form of papilledema not caused by increased intracranial pressure.

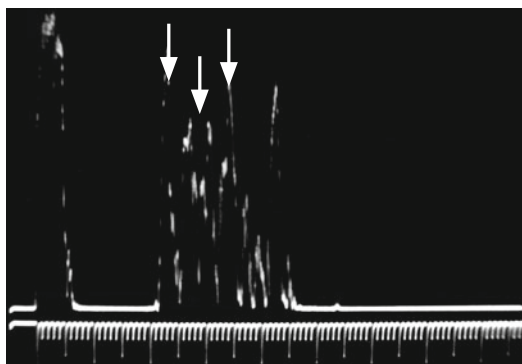

FIG. 1 A-scan of optic nerve sheath meningioma (vertical arrows contacting nerve sheath and small middle arrow touching nerve parenchyma)

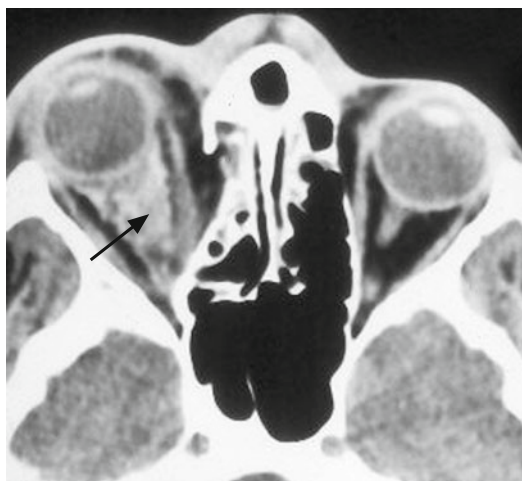

FIG. 2 CT scan of optic nerve sheath meningioma (arrow)

# Case Study 103

## Optic Nerve Lymphoma

RT was an 82-year-old man who noted blurred vision in both eyes for several weeks. He was seen by an optometrist who documented vision of 20/80 OD and 20/100 OS. Slit-lamp examination was unremarkable except for mild nuclear sclerotic cataracts. Fundus examination showed bilateral optic disc edema (Fig. 1). The patient was referred for neurological workup, and an MRI scan was obtained. It showed no abnormalities in the brain but some enhancement of both optic nerves with gadolinium injection (Fig. 2).

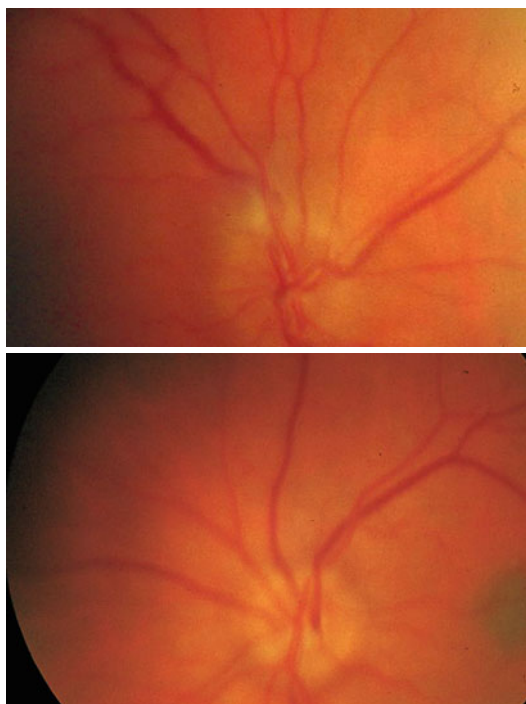

FIG. 1 Optic disc edema. *Top*: right disc. *Bottom*: left disc

Echography showed thickening of both optic nerves, with the right measuring 4.73 mm and the left 6.98 mm (Fig. 3). There was a negative 30° test bilaterally that ruled out increased optic nerve sheath fluid and was suggestive of cellular infiltration of the nerves.

Lumbar puncture was performed, and a few large B cells were found on microscopic examination of the spinal fluid. The diagnosis of CNS large cell lymphoma was made, and the patient was referred for radiation therapy. His vision improved to 20/30 OD and 20/40 OS with almost total resolution of the optic disc swelling. Repeat echogra-

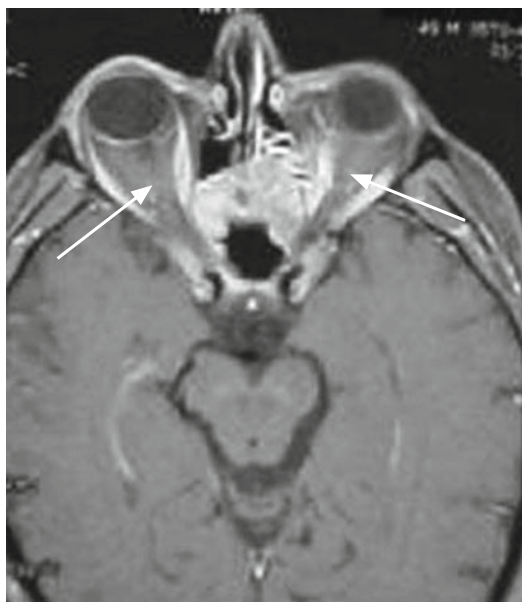

FIG. 2 Magnetic resonance imaging of lymphoma of optic nerves (*arrows*)

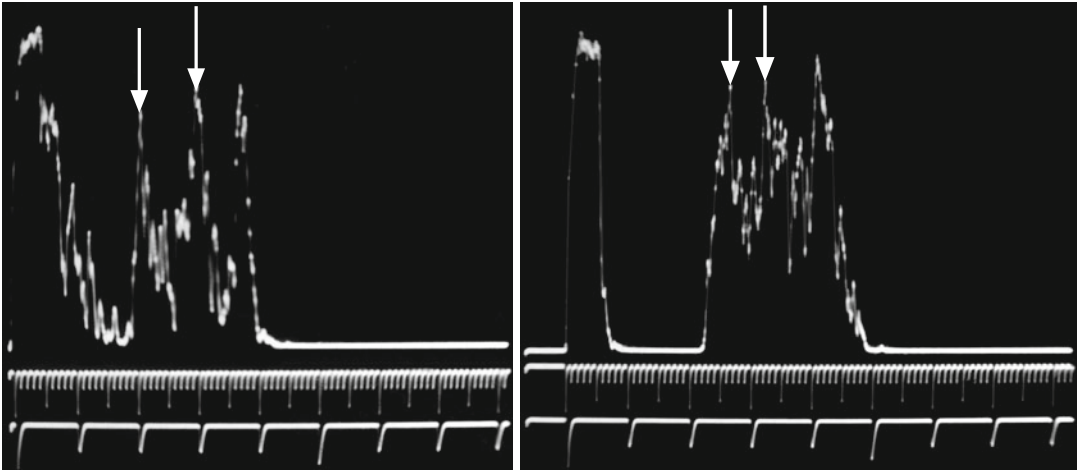

FIG. 3 *Left:* A-scan of lymphoma of right optic nerve (*arrows*). *Right:* A-scan of left optic nerve (*arrows*)

phy verified reduction of the optic nerve thickness. He remained in remission for several months, but then the lymphoma recurred and he expired shortly afterwards.

The optic nerve is subject to mechanical compression by processes other than neoplasms. Orbital hemorrhage subsequent to trauma can compress the nerve and result in visual loss.

# Case Study 104

## Optic Nerve Sheath Hemorrhage

HA is a 25-year-old man who was struck by a car while riding his bike. He was thrown onto the pavement and suffered head injury with a concussion. He was evaluated in the emergency room with CT scanning, and no skull fracture was noted. He was admitted for overnight observation in the hospital. The next morning he complained of hazy vision in his right eye. An ophthalmology consult was obtained, and the examination found vision OD of 20/80 and OS of 20/20. A 2+ afferent pupil defect was noted in the right eye. Slit-lamp and fundus examinations were unremarkable. The CT scan was reviewed and showed widening of the right optic nerve sheaths (Fig. 1).

Echography showed thickening of the right nerve that was measured at 5.4 mm versus 3.2 mm on the

left (Fig. 2). The nerve sheath appeared to be thickened. There was a mildly positive 30° test with reduction of the right nerve sheath-to-sheath diameter to 4.1 as he looked to the right. In the clinical setting of trauma, these findings were felt to be most consistent with optic nerve sheath hemorrhage. The patient was carefully observed for 24 h with frequent monitoring of his visual acuity. The plan was to perform optic nerve sheath decompression if his vision did not improve. The vision recovered to 20/25 over the next several days and was 20/20 by 2 weeks. Ultrasound was repeated several times during this period, and the optic nerve sheath reduced to a diameter of 3.5 mm.

Computed tomography and MRI are exquisite methods to image the optic nerve in its course as it exits the globe until it reaches the chiasm. However,



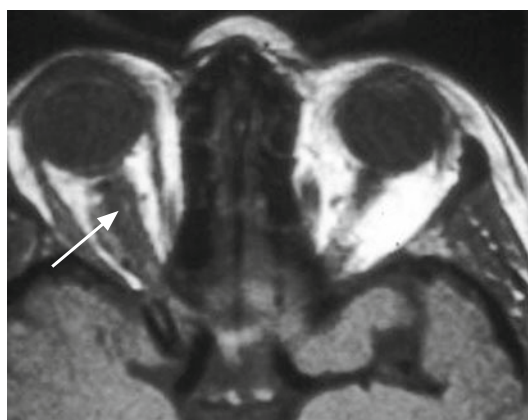

FIG. 1 Computed tomography scan of widened optic nerve sheath (arrow)

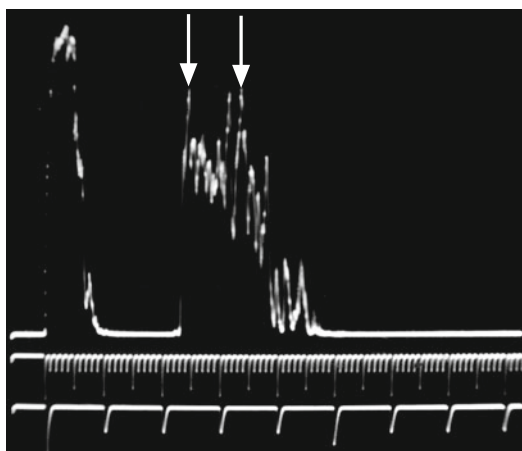

FIG. 2 A-scan of optic nerve sheath hemorrhage (small vertical arrows point to optic sheath)

subtle degrees of thickening can be missed. Echography has the advantage of quantifying the nerve thickness, and by means of the 30° test, it is possible to differentiate excess nerve sheath fluid from solid thickening of the sheaths and nerve parenchyma.

Pseudotumor cerebri is defined as increased intracranial pressure in the absence of

mechanical obstruction to cerebrospinal fluid outflow. These patients are commonly women in the 20-to-mid-40 age group who are obese with a history of headaches. Radiologic imaging studies show normal to undersized ventricles. They are found to have papilledema on clinical examination and may give a history of visual grayouts or blackouts [36].



# Case Study 105

## Optic Nerves in Pseudotumor Cerebri

BA is a 34-year-old moderately obese woman with a 6-month history of increasingly severe headaches and intermittent obscurations of vision in the right eye. Her primary care physician noted bilateral papilledema and referred her to an ophthalmologist.

Ophthalmologic examination documented vision in both eyes of 20/25 and moderate papilledema on fundus evaluation. Visual field studies revealed bilateral blind spot enlargement worse on the right and moderate peripheral constriction. An MRI scan was obtained, and no mass lesion was detected. The ventricles were of normal size, and the optic nerve diameters were interpreted as qualitatively normal.

Echography was performed, and A-scan revealed optic nerve thickness of 4.5 mm OD and 4.98 mm

OS (Fig. 1). A 30° test was performed and was positive for excess sheath fluid bilaterally with reduction OD to 3.48 mm and OS to 3.72 mm (Fig. 2). The diagnosis was felt to be consistent with pseudotumor cerebri, and she was referred for optic nerve sheath fenestration because of the visual field defects and increasing amaurotic symptoms.

A change in vision is the most common presenting complaint of patients seeking attention for ocular problems. A good clinical history and examination can clarify most of these, but echography provides a rapid and cost-effective ancillary technique to assist in the workup of less obvious pathology in the globe and orbit.

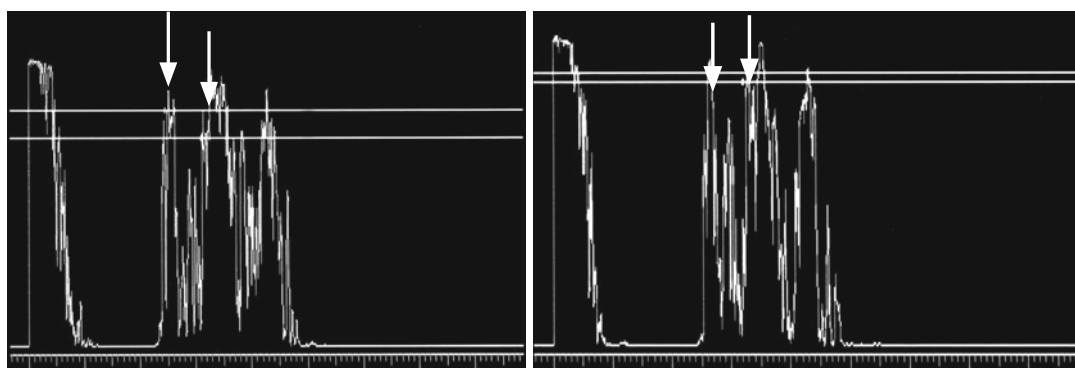

FIG. 1 *Left:* A-scan of increased optic nerve sheath fluid in pseudotumor cerebri right eye. *Right:* left eye (vertical arrows)

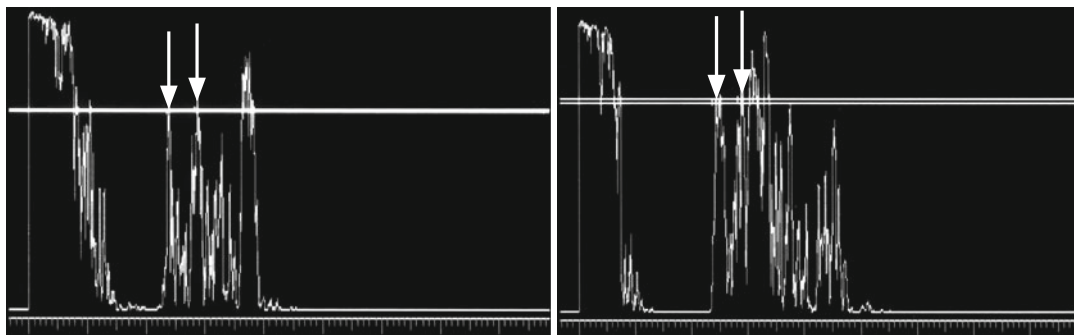

FIG. 2 *Left*: A-scan of right optic nerve after 30° test (*arrows*). *Right*: A-scan of left optic nerve after 30° test (*arrows*)

# Part V

## Bulgy Eyes

Echography is a valuable diagnostic technique for the evaluation of orbital pathology. The incredible advances in computerized imaging capability with computed tomography (CT), magnetic resonance imaging (MRI), and positron emission tomography (PET) scanning have seemingly supplanted the role of ultrasound in orbital diagnosis, but this modality has much to offer. B-scan still occupies an important niche especially in the anterior half of the orbit, but A-scan brings a unique capability to the orbit by providing quantitative data for the evaluation of orbital lesions. The ability to accurately measure structures, such as the optic nerves, extraocular muscles, and lacrimal glands, in conjunction with tissue pattern analysis of tumors and other lesions

complements the morphological analysis provided by the other imaging modalities.

Orbital diagnosis requires a systematic and methodical approach including a careful history, physical examination, and the judicious and cost-effective use of imaging technology. A common presentation of many kinds of orbital pathology is proptosis. This term is usually applied to space-occupying lesions, whereas exophthalmos generally applies to the protrusion of the eyes seen in Graves' orbitopathy.

Patients with prominent eyes are encountered commonly in general ophthalmic practice. The patient herself or a family member may have noticed the change in eye position, or the practitioner may be the first to bring it to the attention of the patient.

# Case Study 106

## Optic Nerve Glioma

TR was a 6-year-old child who had been treated with glasses and patching for anisometropic amblyopia and accommodative esotropia over several years. His vision in the right eye was 20/25 on the most recent examination and the left had improved with therapy to 20/50. His family had changed their health insurance, and because their ophthalmologist was not on the plan, they elected to seek consultation with a different doctor. He noted that the patient's left eye appeared prominent under amplification by the high-plus spectacle lenses the child was wearing. Hertel exophthalmometry was performed and showed a measurement of the right eye of 15 mm and the left of 18. He also documented the presence of a subtle afferent pupil defect on the left side.

Echography was performed and revealed thickening of the left optic nerve of 6.98 mm compared to 3.4 mm on the right. The nerve substance was thickened and the optic nerve sheaths appeared normal (Fig. 1). The 30° test was negative, which sup-

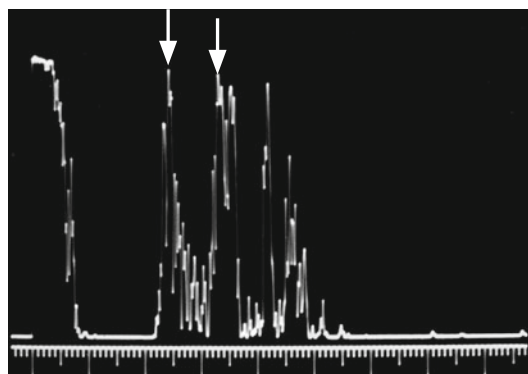

FIG. 1 A-scan of optic nerve glioma (arrows)

ported a solid process of the left optic nerve as opposed to excess optic nerve sheath fluid. The echographic findings were consistent with an optic nerve glioma.

This diagnosis was supported by MRI scanning that demonstrated fusiform optic nerve enlargement on the left back towards the optic chiasm (Fig. 2). The chiasm appeared uninvolved by the tumor. It was elected to follow the child without treatment with serial MRI scans to ensure that the neoplasm was not growing posteriorly. The

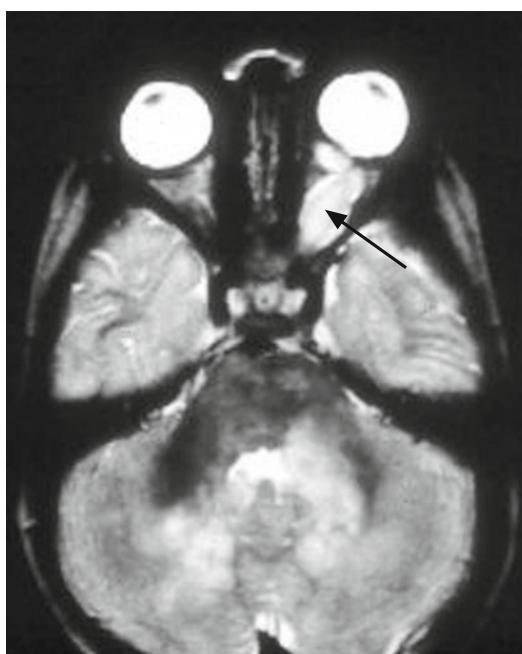

FIG. 2 Magnetic resonance imaging of optic nerve glioma (arrow)

treatment of the amblyopia with glasses and patching was continued.

Exophthalmos can be simulated by retraction of the upper lids. Their normal position is just above the superior limbus, and elevation above this level can give the appearance of prominence of the globe. The most common cause of retraction is thyroid-related eye disease. The causes of this finding are multifactorial and according to Doxanas and Anderson [37] include sympathetically innervated muscle contraction, infiltration of the levator muscle by glycoproteins and mucopolysaccharides, and

overaction of the levator palpebrae/superior rectus muscle complex in response to a fibrotic inferior rectus muscle that tethers the globe with resultant hypotropia.

The spectrum of Graves' disease ranges from simple hyperkinetic lid retraction to congestive ophthalmology with conjunctival chemosis and edema of orbital tissues. It is possible to image the levator/superior rectus complex by echography, and thickening of these structures may be an early echographic sign of Graves' orbitopathy.

# Case Study 107

## Levator/Superior Rectus Complex in Graves' Disease

SB is a 43-year-old woman with a history of radioactive iodine treatment of hyperthyroidism 10 years before she presented to her ophthalmologist with the complaint that “my eyes seem bigger.” She stated that her thyroid hormone levels had recently been checked and were normal. Examination revealed vision in both eyes of 20/20 and normal slit-lamp examination. There was 1 mm of scleral show bilaterally and mild lid lag. Hertel exophthalmometry was performed and measured 18 mm OD and 19 mm OS.

A-scan demonstrated normal to upper limits of extraocular muscle quantitative measurements bilaterally. However, B-scan qualitatively showed thickening of the levator/superior rectus complex (Fig. 1). She was diagnosed with early congestive Graves' ophthalmopathy and was advised to be followed up in 6 months or to return sooner if she noted symptoms, such as reduced vision or diplopia.

The spectrum of Graves' disease ranges from the hyperkinetic signs such as lid lag and stare to

the congestive signs including chemosis and proptosis with overlap of these findings in many patients.

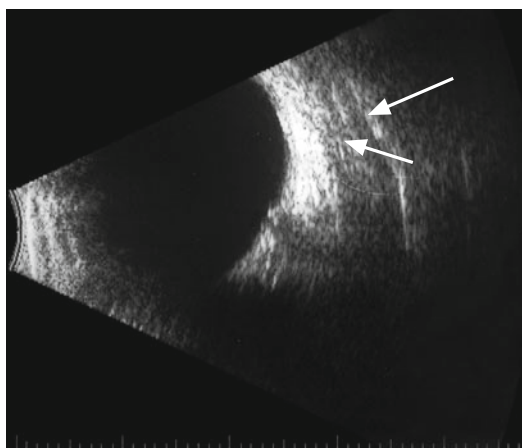

FIG. 1 B-scan of superior rectus (*small arrow*)/levator (*large arrow*) complex in Graves' disease

# Case Study 108

## Noncongestive Graves' Disease

CJ is a 53-year-old woman with a history of hyperthyroidism who noted prominence of her eyes over several months. She was referred to an endocrinologist who diagnosed Graves' orbitopathy and referred her for echographic confirmation. This showed several thickened extraocular muscles bilaterally, which was consistent with her diagnosis. She was lost to follow-up for several years and then presented to her endocrinologist with the concern that her left eye was "bulging out more." Exophthalmometry measurements were basically unchanged from the previous ones (OD 20 mm and OS 22 mm). An MRI scan showed borderline enlargement of several muscles, but no mass lesion was detected. An orbital surgeon was consulted and recommended orbital decompression.

She sought a second opinion and was referred for echography, which showed that the muscle measurements had actually decreased from the ones

taken 3 years ago (Fig. 1). Her increasing eye prominence was felt due to increased lid retraction and not from extraocular muscle thickening. She was given the option for a relatively simple levator recession operation to lower the left upper lid and advised not to undergo orbital decompression with its greater risk of complications.

If the examiner suspects proptosis, it is recommended that he stand behind the seated patient without leaning forward and look down at the top of her head. Then her head is gently tilted back, and normally her supraorbital ridges should first be seen followed by the malar prominences. The corneas are not normally seen unless proptosis is present. This is especially apparent if the eyes are asymmetric in their protrusion forward. Another technique is to place a card so it simultaneously touches the supraorbital ridge and malar prominence. The eyeball should not be in contact with the

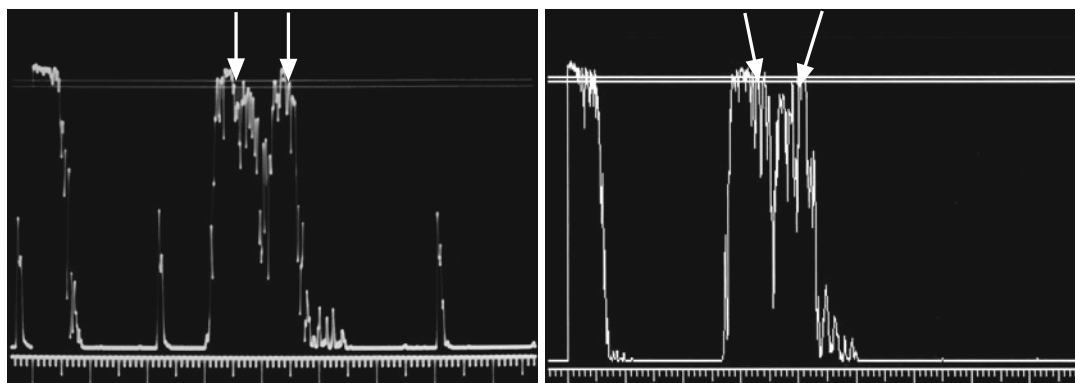

FIG. 1 *Left*: A-scan of superior rectus muscle (arrows). *Right*: same muscle 4 years later (arrows)



card unless it is proptotic. The impression of proptosis should be confirmed by exophthalmometry measurements.

In some cases of orbital pathology, the globe is not proptosed, but is displaced in the horizontal plane. Inferior displacement suggests a lesion in the lacrimal gland or superior orbit such as lymphoma, lateral displacement is suspicious for a lesion in the ethmoid or sphenoid sinus, medial displacement suggests lacrimal gland enlargement, and superior displacement suggests a lesion in the maxillary sinus.

The 30-cc space comprising the orbit is subject to a wide variety of pathological states. An accurate differential diagnosis is dependent upon a combination of clinical history and examination

in conjunction with appropriate imaging studies. In spite of such careful analysis, the clinician is not uncommonly surprised at the final pathological diagnosis.

This is especially true with axial proptosis, which often is not evident unless someone besides the patient views the eyes off angle. The globe can be pushed forward to a considerable degree before it is recognized. Exophthalmometry is an important tool to quantitate the amount of proptosis. Migliori [38] studied normal subjects and found that Caucasian males had average exophthalmometry measurements of 16.5–21.5 mm and females averaged 15.5–20 mm. Black adults averaged about 2 mm more than whites for both men and women.

# Case Study 109

## Cavernous Hemangioma

TP is a 43-year-old woman who presented with the complaint that her eyelashes were brushing against her glasses for the past several weeks. Examination found vision in the right eye of 20/25 and the left of 20/20. She had full range of extraocular movements and no horizontal or vertical displacement of the eye. Hertel exophthalmometry was performed and OD measured 24 mm with OS at 17 mm. Her driver's license photo had been taken 5 years previously, and there was no apparent proptosis of the right eye when the picture was inspected with a magnifying lens. Fundus examination was remarkable for the presence of choroidal folds in the right eye.

Echography was performed, and an intraconal well-outlined mass was noted on B-scan. A-scan revealed medium internal reflectivity and angle

kappa with a “sawtooth” pattern consistent with a cavernous hemangioma (Fig. 1). The lesion decreased from 15 to 13 mm upon compression by the probe through the closed lid for over a minute. No spontaneous vascularity was noted.

The patient underwent an excision of the tumor, which was easily removed in toto with the aid of a cryoprobe. The pathological diagnosis was a cavernous hemangioma (Fig. 2) with characteristic large blood-filled cystic spaces.

Another tumor that may be found in the retrobulbar space with resultant axial proptosis is the hemangiopericytoma. This potentially malignant lesion has been confused with cavernous hemangioma on imaging studies, but A-scan characteristics are usually quite helpful in distinguishing between these two entities.

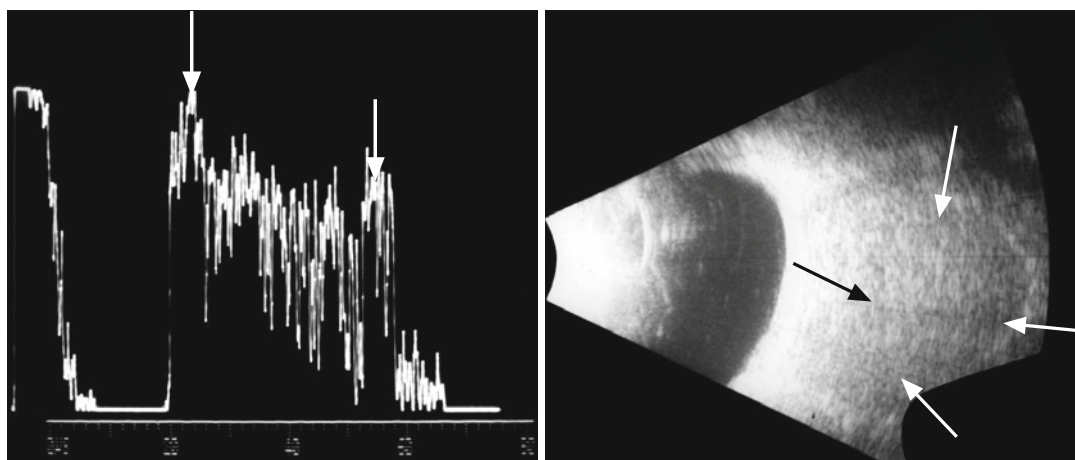

FIG. 1 Left: A-scan of cavernous hemangioma (vertical arrows). Right: B-scan of the lesion (arrows)

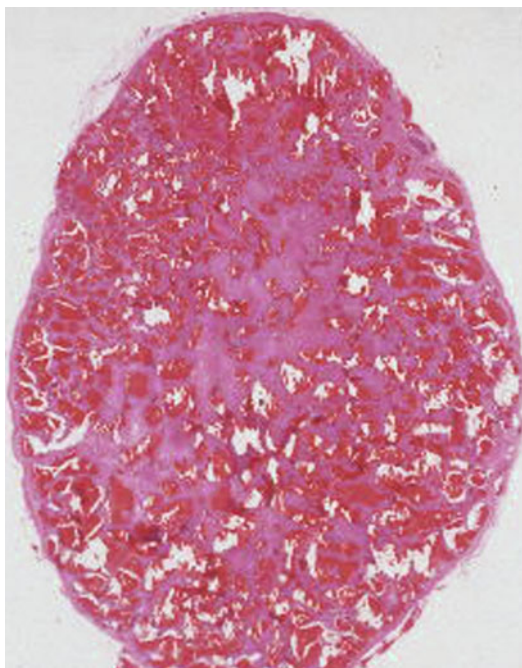

FIG. 2 Microscopic structure of cavernous hemangioma

# Case Study 110

## Hemangiopericytoma

HO is a 42-year-old woman who presented with the complaint that her left eye appeared larger than her right. She was not exactly certain when the problem started but felt it was probably over several months. Examination found vision in both eyes of 20/20 and 5 mm of left proptosis on Hertel exophthalmometry. Fundus examination was normal and no choroidal folds were noted. CT scanning revealed a rounded isodense lesion behind the globe that mildly enhanced after the injection of a contrast agent. The differential diagnosis included a cavernous hemangioma.

Echography showed an encapsulated moderately echolucent tumor on B-scan with irregular low-to-medium reflectivity and moderate vascularity on A-scan (Fig. 1). The regular “sawtooth” pattern typical of cavernous hemangioma was not appreciated, so the ultrasound findings were inconsistent with this diagnosis and more typical for other well-circumscribed lesions, such as hemangiopericytoma, neurilemmoma (Antoli A-type schwannoma), neurofibroma, or histiocytoma.

Because of the malignant potential of this tumor, a total excision of the lesion was performed and pathology confirmed a hemangiopericytoma. The patient was followed up every 3 months with clinical examination and echography for the first year with plans to increase the time interval to every 6 months, the second year, and then annually.

Other lesions that can have this cavernous-like structure on A-scan include orbital cavernous hemangioma, capillary hemangioma, and very rarely the lymphoid lesion Castleman’s disease (Fig. 2).

Lesions in the medial orbit such as frontal ethmoidal mucocoeles tend to displace the globe laterally as they grow. A mass effect is created

as it pushes into the orbit behind a very thin layer of bone on the surface. Internally a mucous membrane-lined cavity filled with mucinous material is found.

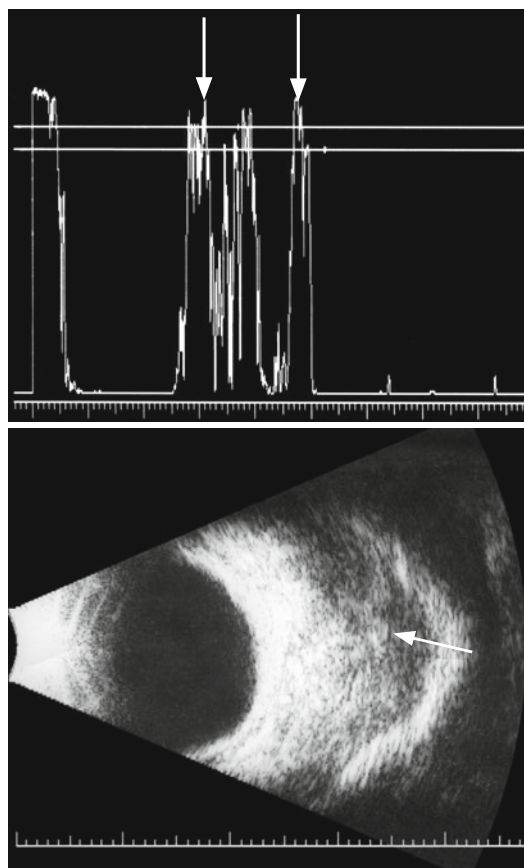

FIG. 1 Top: A-scan of hemangiopericytoma (vertical arrows). Bottom: B-scan of the lesion (arrow)

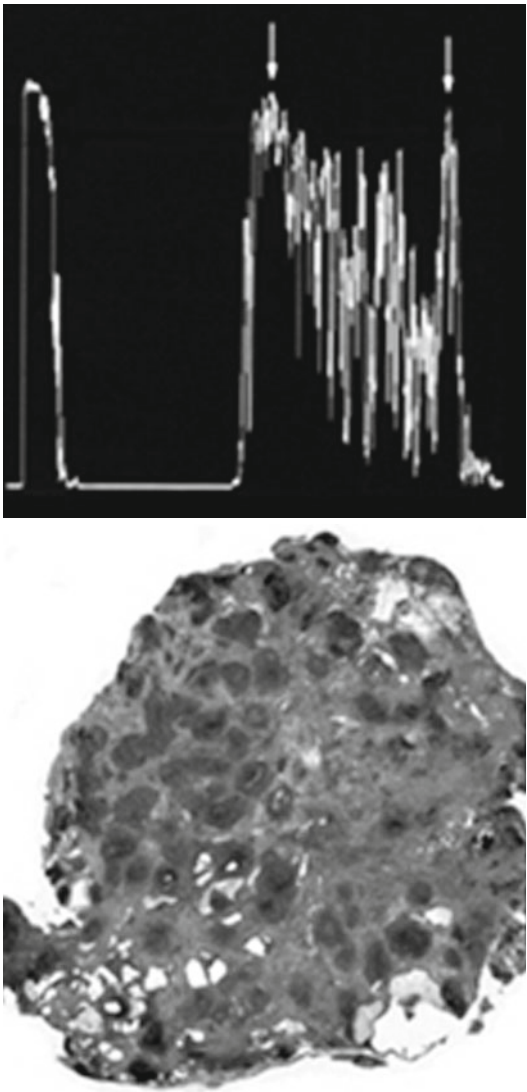

FIG. 2 *Top*: A-scan of orbital Castleman's disease (arrows). *Bottom*: microscopic section of Castleman's

# Case Study 111

## Mucocele

GB is a 52-year-old woman with a history of chronic sinus disease who visited her daughter whom she had not seen for almost a year and was noted to have a left eye that “was pushed way off to the left.” The patient had not been aware of this but did notice it after her daughter’s comments. She presented to an ophthalmologist who measured lateral displacement of the left eye of 5 mm compared to the right. This measurement was performed by placing one end of a millimeter ruler on the middle of the nose on the same horizontal level as the center of the pupil. This measurement was then repeated for the opposite eye. The patient had a full range of motility and had experienced no diplopia.

Echography was performed and revealed an encapsulated lesion in the left superior nasal orbit. B-scan demonstrated a high-reflective surface suggestive of calcification. A-scan showed low internal reflectivity. The probe was placed on the inferotemporal globe and directed to the 11:00 orbit. As it was angled over the lesion, a high spike “jumped up” and then disappeared as the probe was angled a little further. This phenomenon was consistent with a bone defect in the lateral wall of the frontal ethmoid sinus. The first spike was reflected from the normal medial orbital wall, but this disappeared when the defect was encountered. The second spike then arose as a reflection of the sound beam from the medial wall of the sinus because the beam passed into the sinus without hindrance. As the probe was angled further, the sound beam once again was reflected by the orbital bone that bounded the sinus cavity (Fig. 1). These findings were very consistent with a mucocele causing a bone defect. Echo spikes were also detected from the right

ethmoid sinus cavity and both maxillary sinuses, consistent with chronic sinusitis.

A CT scan confirmed the presence of a large cystic lesion with a thin bony rim as it extended into the orbit (Fig. 2). The patient was referred

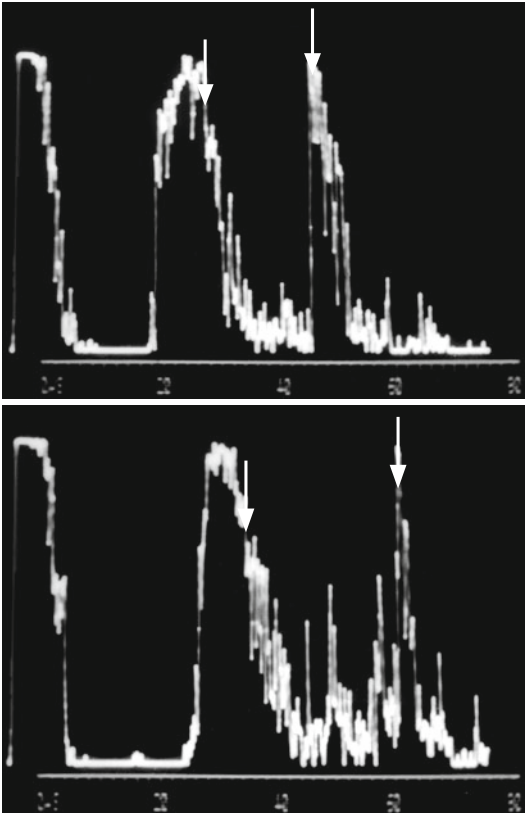

FIG. 1 *Top:* A-scan of orbital portion of mucocele (vertical arrows). *Bottom:* A-scan of extension of mucocele into sinus (vertical arrows)

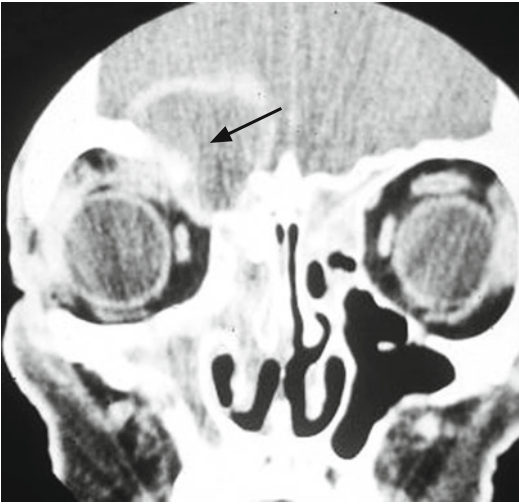

FIG. 2 Computed tomography scan of mucocele (*arrow*)

to an otolaryngologist for sinus surgery and removal of the mucocele. Surgery was performed in conjunction with an orbital surgeon and the eye soon returned to its normal position.

Lid swelling and displacement of the globe may include symptoms such as the pain of acute sinusitis or a more indolent pressure pain as occurs in chronic sinus disease. The paranasal sinuses are a common source of discomfort around the eyes. Patients often describe a pressure sensation that is made worse on bending over. There is frequently a history of previous sinus disease, but paraocular pain may be the first sign of sinus infection.



# Case Study 112

## Acute Sinusitis

QH was a 13-year-old child who presented to her pediatrician with complaints of eye pain. He did not appreciate any abnormalities of her eyes, but there was mild swelling of the eyelids. An x-ray was obtained and was interpreted as normal. She was referred to an ophthalmologist for a consultation that day. The globes were normal, but A-scan revealed marked signals from both ethmoid sinuses consistent with sinusitis (Fig. 1). She was started on antibiotics and decongestants with resolution of her symptoms over several days.

Downward displacement of the globe is seen with lesions such as lacrimal gland tumors. Traditional teaching has been that 50 % of lacrimal gland lesions are nonepithelial, such as lymphomas and inflammatory infiltrations. The other 50 % are epithelial tumors, such as pleomorphic adenomas (benign mixed tumors) and adenocystic carcinomas. This concept has been challenged by Goder [39], who found that inflammatory and lymphoid

lesions are two to three times more common than epithelial tumors.

The pleomorphic adenoma is the most common “benign” neoplasm of the lacrimal gland, although this lesion has malignant potential if it is not completely excised. These tumors usually grow slowly and painlessly with proptosis and downward displacement of the eye.

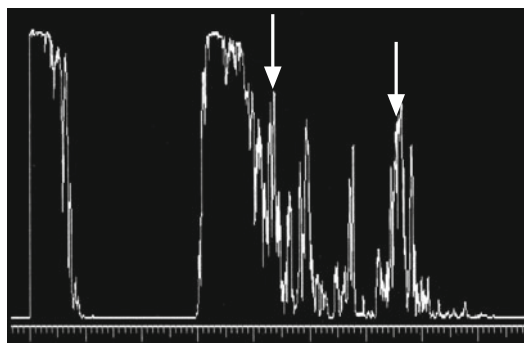

FIG. 1 A-scan of ethmoid sinus signals (*vertical arrows*)

# Case Study 113

## Pleomorphic Adenoma of Lacrimal Gland

HH is 42-year-old man who presented with the complaint of some swelling of the right upper eyelid over several months. Examination by an ophthalmologist found vision in both eyes of 20/20 and mild temporal edema of the right upper lid. Exophthalmometry was performed with the OD measuring 21 mm and OS 19 mm. There was also found to be 4 mm of inferior displacement of the right eye. Palpation of the orbit found a firm mass in the area of the right lacrimal gland.

Echography demonstrated an encapsulated tumor of the right lacrimal gland on B-scan and medium reflectivity with a moderate angle kappa on A-scan (Fig. 1). Minimal spontaneous vascularity was noted. The differential diagnosis included a

pleomorphic adenoma and a cavernous hemangioma, but the superotemporal location outside of the muscle cone was most consistent with a tumor of the lacrimal gland with the echographic features of a benign mixed tumor. CT scan demonstrated a mass in the superotemporal orbit with mild molding of the bone, but no bone destruction.

The patient was referred to an orbital surgeon for an en bloc excision of the tumor. Biopsy was not recommended because of the danger of violating the capsule with potential malignant recurrence of the lesion.

The lacrimal glands can be a source of globe displacement and lid swelling due to infection or non-specific inflammation.

FIG. 1 *Left: A-scan of pleomorphic adenoma (vertical arrows). Right: B-scan of lesion (arrows)*

# Case Study 114

## Dacryoadenitis

BS is a 23-year-old woman who complained of moderately severe pain around her left eye for 2 days. She had gone to a local emergency room and a CT scan was performed with no apparent abnormalities. She was sent home on pain pills and told to follow up with her eye doctor. She presented the next day to an ophthalmologist with worsening of the pain. Examination found vision in both eyes of 20/25 and a normal anterior segment by slit-lamp examination. Subtle s-shaped swelling of the left upper lid was noted, and there was some tenderness to palpation in the superotemporal orbit.

Echography was performed, and the right lacrimal gland measured 11.47 mm and the left measured 13.4 mm (Fig. 1). A-scan showed medium-to-high reflectivity bilaterally, but there was a relatively low area centrally in the left gland. The diagnosis of a probable dacryoadenitis was made, and she was started on a course of oral antibiotics with resolution of her symptoms in a few days. Repeat echography in 3 weeks demonstrated left lacrimal gland thickness of 12 mm.

Orbital pseudotumor, including that involving the lacrimal gland, is rare in children. Infectious or idiopathic dacryoadenitis is more common and is usually self-limited with mild symptoms of temporal upper lid swelling and tenderness. Echography provides a rapid and cost-effective method to evaluate the lacrimal gland in an office setting.

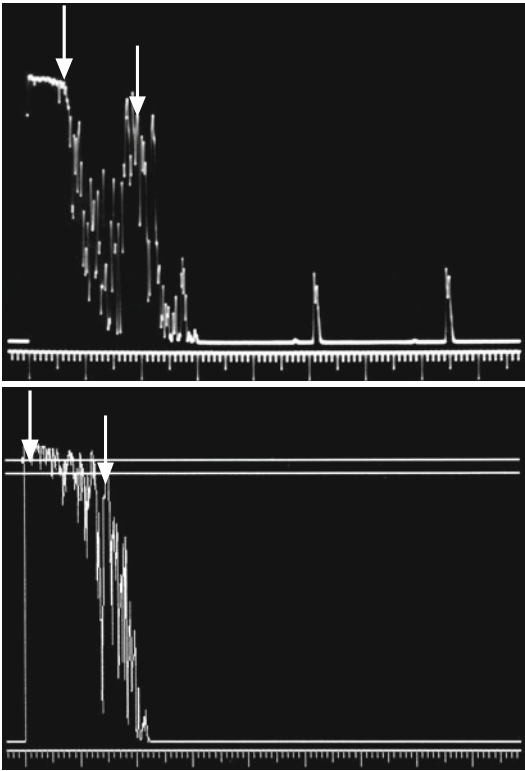

FIG. 1 *Top*: A-scan of lacrimal pseudotumor (vertical arrows). *Bottom*: normal opposite gland (vertical arrows)

# Case Study 115

## Chronic Dacryoadenitis

MS is a 4-year-old child with a history of progressive left upper lid swelling over several weeks. Examination of the eyes was unremarkable except for moderate nontender edema of the lid. The parents stated that the child had not complained of pain in that area at any time. A CT scan showed enlargement of the left lacrimal gland without apparent involvement of the orbital bone. The differential diagnosis included a solid tumor such as a pleomorphic adenoma, lymphoma, and pseudotumor. An oculoplastic surgeon was consulted and was concerned that the lack of pain and tenderness supported a solid tumor of the gland as compared to an inflammatory process.

Echography revealed an enlarged left lacrimal gland with low-to-medium and relatively regular internal reflectivity (Figs. 1 and 2). The findings were most consistent with an inflammatory process, such as pseudotumor, with malignant conditions, such as lymphoma, included in the differential.

The surgeon was very reluctant to perform an excisional biopsy of a possible pleomorphic adenoma because of the risk of converting the lesion to a more aggressive malignancy, but largely on the basis of the echographic findings, the biopsy was performed. The pathology report stated that the final diagnosis was “chronic or smoldering pseudotumor of the lacrimal gland (dacryoadenitis).”

Globe displacement with pain secondary to a neoplastic process is generally an ominous symptom suggestive of perineural infiltration by a malignancy. Such symptoms may be associated with adenocystic carcinoma. It is the most common malignant tumor of the lacrimal gland, and pain occurs in up to 80 % of these patients.

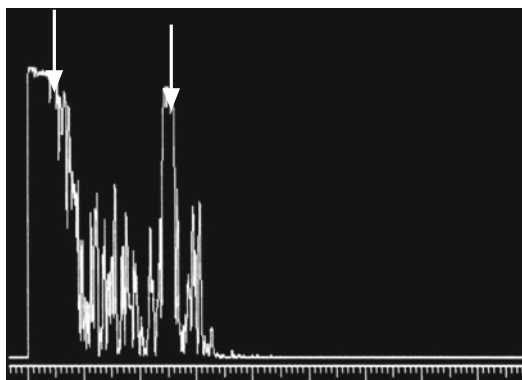

FIG. 1 A-scan of lacrimal gland (arrows)

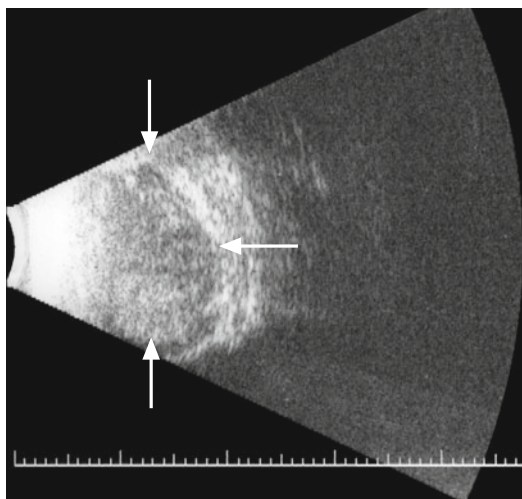

FIG. 2 B-scan of gland (arrows)

# Case Study 116

## Adenocystic Carcinoma of the Lacrimal Gland

SC is a 27-year-old man who presented with complaints of an intermittent boring pain for several months around his left eye. Examination revealed fullness in the superotemporal orbit and some tenderness to palpation. Otherwise, the examination was unremarkable. A plain film x-ray was obtained and showed some evidence of erosion of the bone on that side. CT was performed and demonstrated a lacrimal mass with bone invasion. Echography was performed, and A-scan showed irregular internal reflectivity with a central low area (Fig. 1). Mild spontaneous vascularity was detected. The findings were consistent with a lacrimal gland malignancy with the differential diagnosis including adenocystic carcinoma. This was later confirmed on biopsy, and orbital exenteration was advised.

Another cause of globe malposition and lid swelling with orbital pain is orbital pseudotumor. Various series report the incidence of this inflammation to occur in 5–7 % of orbital disease processes [40]. Modern imaging techniques have allowed the subcategorization of orbital pseudotumor into the

inflammation of specific orbital structures, such as the extraocular muscles. Acute pain made worse by moving the eye is suggestive of inflammatory myositis.

Orbital pseudotumor can sometimes present without significant pain, and the reflectivity pattern on A-scan can be helpful in the diagnosis.

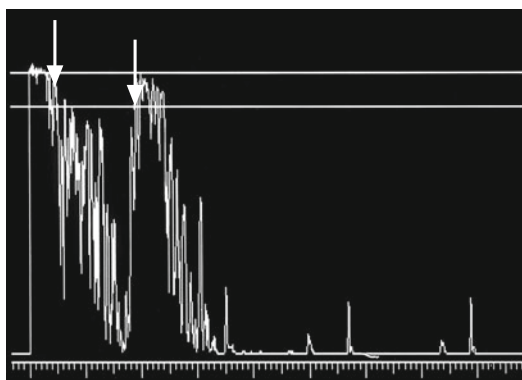

FIG. 1 A-scan of adenocystic carcinoma of lacrimal gland (vertical arrows)

# Case Study 117

## Pseudotumor

AA is a 36-year-old woman who presented with bulging of her right eye over several weeks. She denied pain or double vision. Examination found exophthalmometry measurements of 21 mm OD and 16 mm OS. A CT scan showed a probable mass lesion, and an excisional biopsy was scheduled. An ultrasound consultation was ordered, and the findings were reported as most consistent with orbital pseudotumor based on low internal reflectivity (Fig. 1). The lesion did not have the molding effect commonly seen with orbital lymphoma. The patient

was started on high-dose oral steroids based on this report and was reexamined the day before surgery. The lesion could not be detected at that time, and this supported the diagnosis of pseudotumor.

Various series report the incidence of orbital pseudotumor to occur in 5–7 % of orbital disease processes [39]. The general category of orbital pseudotumor is more specifically defined by the orbital structure involved. The extraocular muscles are not commonly involved by the idiopathic inflammatory process defined as myositis.

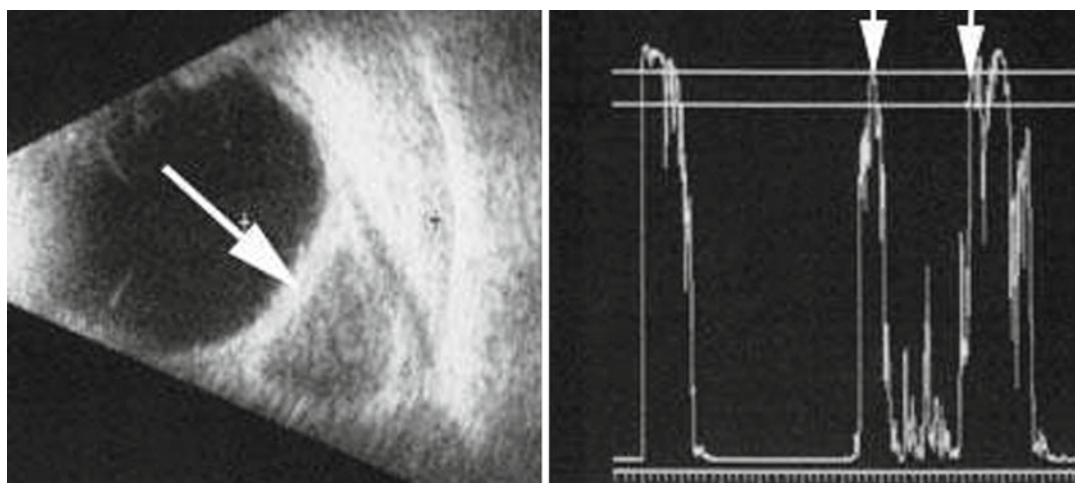

FIG. 1 *Left:* B-scan of orbital pseudotumor (arrow). *Right:* A-scan of lesion (arrows)



# Case Study 118

## Orbital Myositis

AC was a 21-year-old woman who lived in the Amana colonies in Iowa. She presented to the emergency room with the complaint of severe pain in her left eye starting the previous day. She stated that it was made worse on looking to the left and she also experienced double vision when she did this. Examination showed normal vision in both eyes with some swelling of the left eyelids with mild



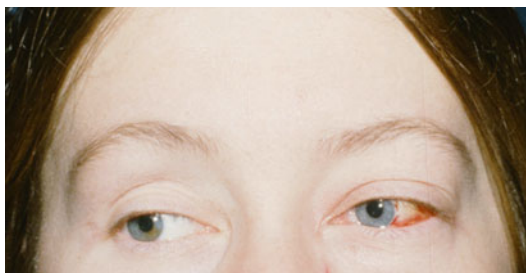

FIG. 1 Restricted adduction of the left eye

proptosis. The nasal conjunctiva showed moderate injection, especially over the insertion of the medial rectus muscle (Fig. 1).

Only first-generation CT scans were available at that time, and the patient was scanned with that modality. The radiologist reported “nonspecific left orbital fullness.” She was referred to the eye department for echographic evaluation. The right orbit was normal, and the left orbit revealed thickening of the medial rectus muscle and tendon on B-scan and low internal reflectivity on A-scan (Fig. 2).

The diagnosis of medial rectus myositis was made, and she was started on high-dose prednisone with rapid improvement in her symptoms over several days. A complete systemic workup was performed to rule out an inflammatory process, such as collagen vascular disease, but all of the tests were normal.

Subtle displacement of the globe can be missed in the early stages even by experienced observers.

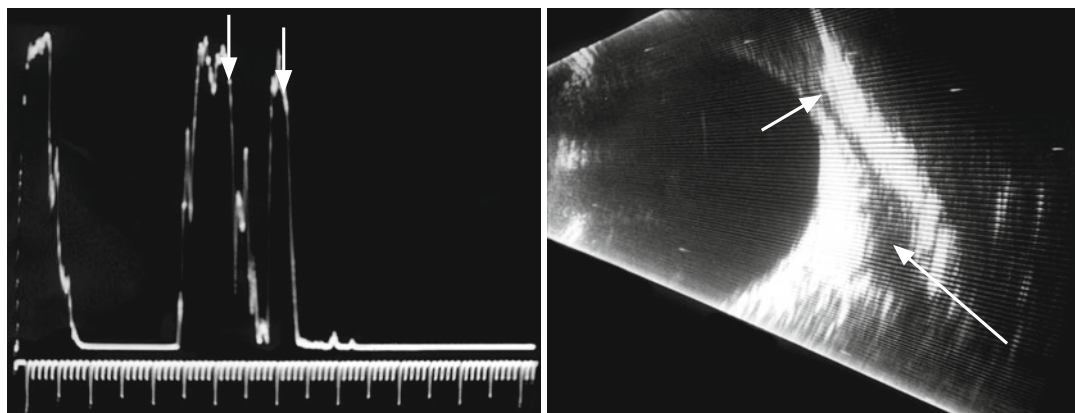

FIG. 2 *Left:* A-scan of thickened extraocular muscle (vertical arrows). *Right:* B-scan of muscle tendon (small arrow) and muscle belly (large arrow)



# Case Study 119

## Sinus Squamous Cell Carcinoma

EW was a 62-year-old engineer who noted difficulty in closing his left eye starting 4 months prior to presentation. Numerous specialists, including a neurologist, for the evaluation of an atypical Bell's palsy, had seen him. He had undergone three MRI scans, two CT scans, two lumbar punctures, and numerous blood tests, including serology, to rule out Lyme disease. He had recently noted a further reduction of vision in his left eye and had consulted with his local ophthalmologist, who diagnosed an inferior retinal detachment and referred him to a retinal specialist for surgery. The retinologist did not feel the retina was detached but suspected a choroidal detachment and referred him for echography.

Examination prior to the ultrasound found moderate lagophthalmos of the left eye and 2 mm of superior displacement of the globe. B-scan showed a 24 mm orbital mass indenting the eye inferiorly. A-scan revealed a very low-reflective orbital lesion with a bone defect in the orbital floor with a maxillary sinus component to the lesion (Fig. 1). Because of these findings, the patient was asked about any skin lesions, and he pointed out a lesion under his moustache that had lately been growing.

The echographic findings were suspicious for either a primary sinus carcinoma invading the orbit or a perineural spread of a squamous cell carcinoma of the skin. The diagnosis of squamous cell was confirmed on orbital biopsy.

Another symptom of orbital disease associated with globe displacement is diplopia. The workup of this symptom starts with evaluation of the extraocular musculature and proceeds intracranially if a more proximate cause is not found.

Most causes of diplopia originating in the orbit result from mechanical difficulties with the extraocular muscles, such as infiltration, compression,

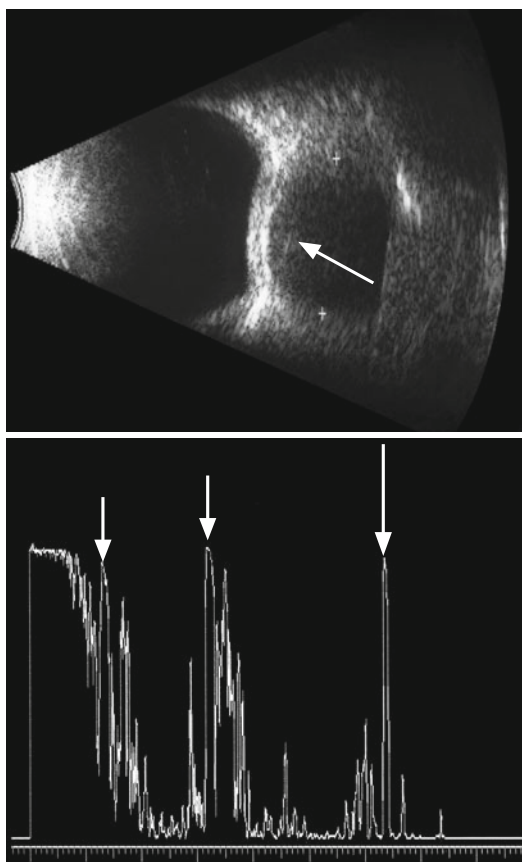

FIG. 1 *Top*: B-scan of orbital lesion compressing globe (arrow). *Bottom*: A-scan of orbital component (*small arrows*) and sinus component (between *second and third arrows*)

or entrapment. The most common entity causing muscle dysfunction in the orbit is Graves' disease. Initially the muscles may show inflammatory changes and later can become fibrotic and noncontractile. They may not appear enlarged on imaging studies at this stage.

According to Gorman [41], the pathophysiology of Graves' disease involves muscle swelling caused by the accumulation of inflammatory cells and water-binding glycosaminoglycans (GAGs)

followed by subsequent muscle fibrosis. It is believed to be an autoimmune disease where CD4 T lymphocytes become sensitized to an antigen common to thyroid and orbital tissue [42]. The most common antibody in Graves' patients binds with the thyrotropin receptor (TSH-R). There are two distinct subtypes of thyroid orbitopathy: congestive with retrobulbar deposits of GAGs and myopathic with impaired extraocular muscle function.

# Case Study 120

## Graves' Disease

JN is a 16-year-old boy who presented with double vision on looking to the right for several weeks. Examination found vision in both eyes of 20/20 and mild proptosis of the left eye compared to the right. There was mild lid lag of the left eyelid. He was found to have 15 prism diopters of exotropia on right gaze. Forced duction testing was positive for restriction of adduction on the right. He had no history of diabetes or thyroid abnormalities.

Echography was performed and demonstrated thickening of the left lateral rectus muscle, which measured 5.2 mm compared to 3.8 mm for the right lateral rectus. A-scan demonstrated irregular internal reflectivity (Fig. 1). Thyroid function testing was normal, and the clinical findings were atypical for Graves' disease with abnormality of only the lateral rectus muscle.

Because he was orthotropic in primary gaze, it was elected to observe him and repeat an examination in 3 months. At that time, his clinical findings were unchanged, but repeat echography showed thickening of several other extraocular muscles

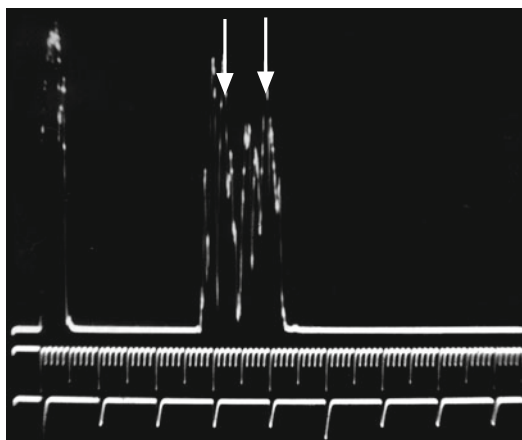

FIG. 1 A-scan of lateral rectus muscle in Graves' disease (vertical arrows)

bilaterally, which supported the diagnosis of Graves' disease.

Other infiltrative processes of the extraocular muscles include malignant processes such as lymphoma and metastatic tumor.

# Part V

## Bulgy Eyes

Echography is a valuable diagnostic technique for the evaluation of orbital pathology. The incredible advances in computerized imaging capability with computed tomography (CT), magnetic resonance imaging (MRI), and positron emission tomography (PET) scanning have seemingly supplanted the role of ultrasound in orbital diagnosis, but this modality has much to offer. B-scan still occupies an important niche especially in the anterior half of the orbit, but A-scan brings a unique capability to the orbit by providing quantitative data for the evaluation of orbital lesions. The ability to accurately measure structures, such as the optic nerves, extraocular muscles, and lacrimal glands, in conjunction with tissue pattern analysis of tumors and other lesions

complements the morphological analysis provided by the other imaging modalities.

Orbital diagnosis requires a systematic and methodical approach including a careful history, physical examination, and the judicious and cost-effective use of imaging technology. A common presentation of many kinds of orbital pathology is proptosis. This term is usually applied to space-occupying lesions, whereas exophthalmos generally applies to the protrusion of the eyes seen in Graves' orbitopathy.

Patients with prominent eyes are encountered commonly in general ophthalmic practice. The patient herself or a family member may have noticed the change in eye position, or the practitioner may be the first to bring it to the attention of the patient.

# Case Study 121

## Metastasis to Extraocular Muscle

KB was a 54-year-old woman who presented to her ophthalmologist with a history of increasing diplopia over several months. Examination found proptosis of her right eye of 4 mm compared to her left. She had 2 mm of left upper lid ptosis. Her driver's license photo taken 3 years previously did not show these changes. CT scan showed marked enlargement of several extraocular muscles.

Echography was performed and demonstrated thickening of the right superior rectus (9.3 mm) and the right medial rectus (8.4 mm) and borderline thickening of the left superior rectus (5.8 mm) and the left lateral rectus (4.5 mm). However, reflectivity on A-scan was low to medium and regular in the right superior and medial recti (Fig. 1).

The finding of low internal reflectivity in a markedly thickened extraocular muscle in conjunction with minimal pain was not typical for Graves' disease, so a biopsy of the right superior rectus was performed. The pathological diagnosis was consistent with malignancy probably due to metastasis. Systemic evaluation found an infiltrative ductal carcinoma of the left breast.

Other malignant processes, such as lymphoma, can sometimes invade the extraocular muscles as part of systemic disease, but in some cases, it acts as a local process confined to the orbit.

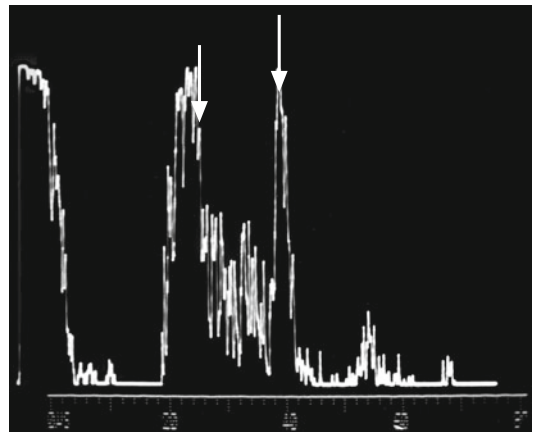

FIG. 1 A-scan of markedly thickened muscle in metastatic cancer (vertical arrows)

# Case Study 122

## Lymphoma of Extraocular Muscle

AG is an 81-year-old woman with a 3-month history of double vision on looking to the left. She reported minimal discomfort when she moved the eye horizontally. Examination found mildly reduced abduction of the left eye and focal injection at the insertion of the left lateral rectus tendon. The remainder of the ocular examination was unremarkable except for cataract formation consistent with her age.

Echography was performed and demonstrated thickening of the left lateral rectus muscle measuring 5.4 mm with low reflectivity on A-scan (Fig. 1). The tendon was not abnormally thickened. The differential diagnosis included an infiltrative process by inflammatory or malignant cells.

A systemic evaluation by her primary care physician was unremarkable. A conjunctival biopsy performed at the lateral rectus tendon was positive for B-cell lymphoma. She was treated with local radiation to the orbit and followed closely by an oncologist for the development of any systemic signs of lymphoma.

The incidence of relapse at a distant site in the body is 20–25 % for low-grade lymphoma of the ocular adnexae and 40–60 % for higher grades [43]. The probability of systemic lymphoma is relatively low when it is confined to the conjunctiva and increases when the eyelids are involved. According to Coupland et al., lymphomas of the ocular adnexa represent about 8 % of all extranodal lymphomas [44]. The incidence of systemic involvement summarized from several series is 35 % for lymphoma of the orbit, 20 % for that of the conjunctiva, and 67 % for lymphoma of the eyelid. Lymphoma occurs systemically in 35 % of cases where there is bilateral orbital involvement.

Orbital biopsy of lymphoid lesions may be read by the pathologist as “lymphoid hyperplasia” or “atypical lymphoid hyperplasia,” which is categorized as a benign process. This low-grade lesion is at one end of a spectrum with highly aggressive monoclonal lymphoma at the other end. However, the incidence of eventual systemic involvement is reported to be 25–30 % for these “benign” lesions [45]. The probability of systemic occurrence by lesions classified as reactive lymphoid hyperplasia is a function of the monoclonality of the B cells.

Diplopia and proptosis can be due to vascular congestion that can cause extraocular muscle thickening and dysfunction simulating Graves’ disease. A high-flow arteriovenous fistula is usually readily diagnosable by its rapid onset with pulsating exophthalmos, an audible bruit, and a red eye with arterialization of the conjunctival and episcleral veins. They are often related to traumatic head injury and are responsible for about 75 % of high-flow carotid cavernous fistulas.

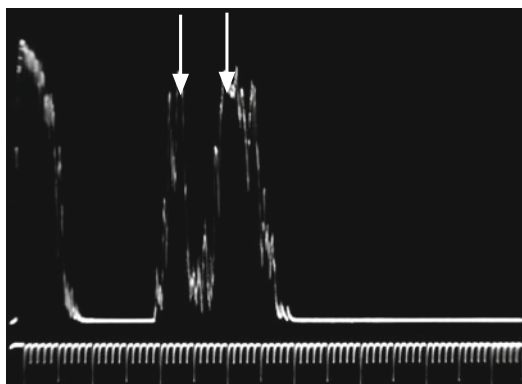

FIG. 1 A-scan of lymphoma of extraocular muscle (vertical arrows)

# Case Study 123

## Superior Ophthalmic Vein in Carotid Cavernous Fistula

AM is a 52-year-old man who was knocked to the ground by falling canisters and bumped the back of his head on the cement floor. He did not recall losing consciousness and was cleared by the emergency room to return to work the next day. He was asymptomatic for a few months but then began to experience severe headaches. He was diagnosed with migraines and treated with beta blockers with partial relief. In the following year, he began to see double and was seen by an ophthalmologist, who prescribed prisms in his glasses that allowed him to see without diplopia in primary gaze. During this time, he also noted that his right eye was red much of the time. He did not appreciate any unusual noises in his head.

He returned to his ophthalmologist, who suspected the patient had Graves' disease and ordered a thyroid workup and referred him for echography. A-scan revealed diffuse thickening of most of his

extraocular muscles with heterogeneous reflectivity consistent with Graves' orbitopathy. However, B-scan demonstrated a markedly dilated right superior ophthalmic vein with spontaneous vascularity (Fig. 1). This finding was confirmed with orbital color Doppler that demonstrated reversal of flow with arterialization of the vein with a flow velocity of 13.68 cm/s on the pulse tracing (Fig. 2). The other orbit appeared normal.

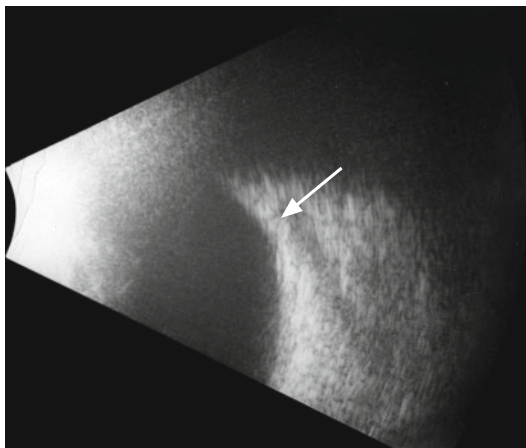

FIG. 1 B-scan of dilated superior ophthalmic vein in carotid cavernous fistula (arrow)

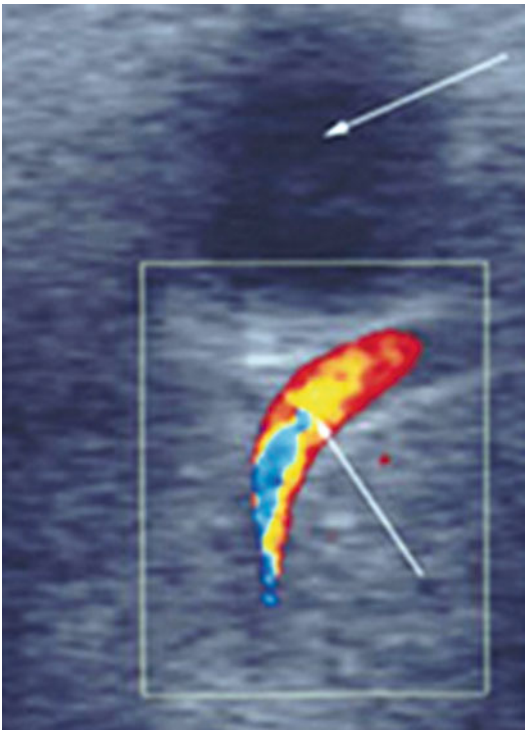

FIG. 2 Color Doppler of superior ophthalmic vein (bottom arrow) and globe (arrow)



A stethoscope was applied to the eye through closed lids, and a faint bruit could be heard. Blood was noted in Schlemm's canal on gonioscopy, and the intraocular pressure was 20 mm OD and 15 mm OS. He was referred for angiography with the plan

to close the fistula by the injection of embolic material through the catheter.

Dural sinus fistulas are generally subtler and may occur spontaneously in middle-aged women.

# Case Study 124

## Superior Ophthalmic Vein in Dural Sinus Fistula

SJ is a 58-year-old woman who presented with intermittent diplopia over several months. She also mentioned that her eyes were always red with a mild aching sensation. She denied hearing her “pulse” at night while lying in bed. There was no history of trauma to her head. She had undergone radioactive iodine therapy for hyperthyroidism 10 years previously, and her thyroid levels were maintained at normal levels by medication. Examination found vision in both eyes of 20/25 and intraocular pressures of 23 mm OD and 24 mm OS. Slit-lamp examination showed tortuous dilation of conjunctival vessels bilaterally (Fig. 1). A stethoscope was applied to both globes through closed eyelids, and no bruit was appreciated.

Echography revealed diffuse thickening of her extraocular muscles bilaterally with irregular reflectivity on A-scan (Fig. 2).

Dilation of the superior ophthalmic veins bilaterally was detected. Orbital color Doppler imaging substantiated venous dilation and showed reversal of flow with low-flow arterial pulse waves of 3 cm/s in the superior ophthalmic veins (Fig. 3).

Because of the elevated intraocular pressure and diplopia, the patient was advised not to wait for spontaneous closure of the fistula but to proceed with angiography. The diagnosis of a dural sinus fistula was confirmed, and embolic material was injected through the catheter to close the fistula with resolution of her diplopia and reduction of her

intraocular pressure to under 20 in both eyes. Low-flow dural sinus fistulas may close spontaneously without intervention.

Another symptom of orbital pathology in association with proptosis is reduction of visual acuity due to lesions that directly involve the optic nerve, such as glioma, or invade the optic nerve sheaths, as with meningioma.



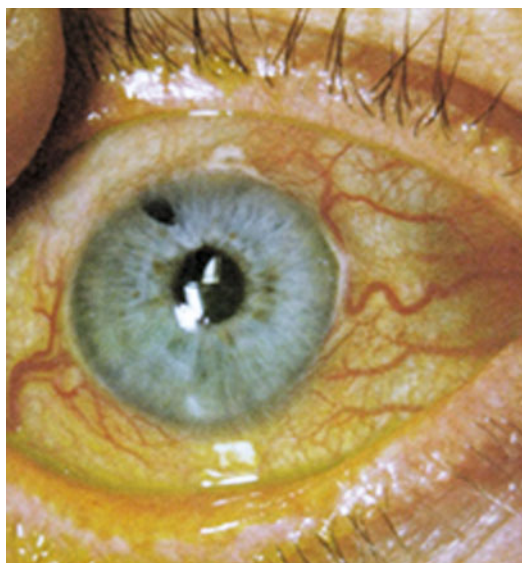

FIG. 1 Eye of patient with dural sinus fistula with arterialized conjunctival vessels

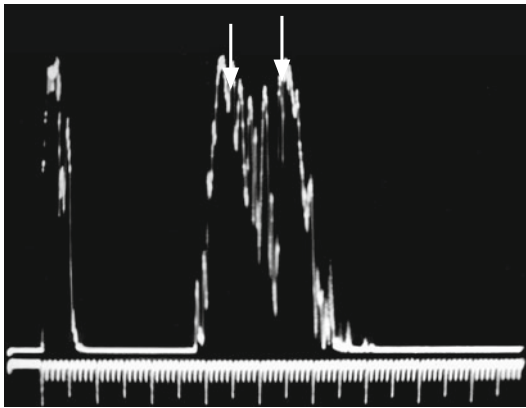

FIG. 2 A-scan of extraocular muscle in carotid cavernous fistula (*vertical arrows*)

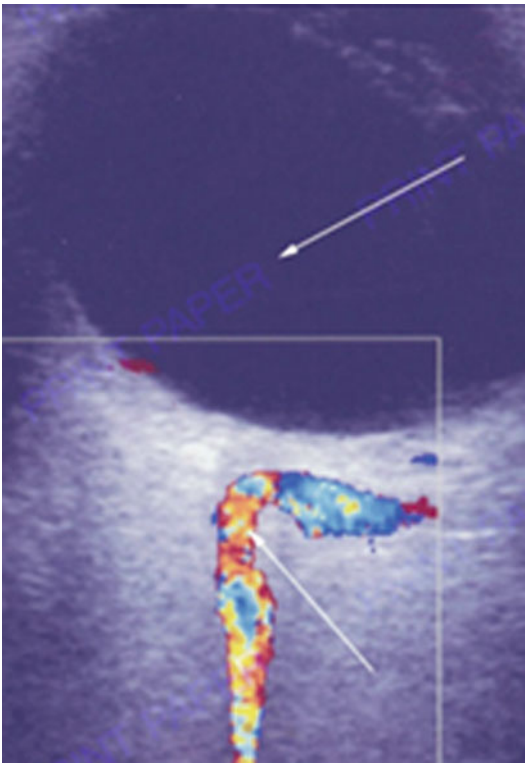

FIG. 3 Color Doppler of dilated superior ophthalmic vein in low-flow fistula (*lower arrow*) and globe (*upper arrow*)

# Case Study 125

## Optic Nerve Sheath Meningioma During Pregnancy

SB is a 40-year-old woman who noted some reduction in vision in her left eye during pregnancy. Examination was performed and found visual acuity OD of 20/20 and OS of 20/40-1. A 1+ afferent pupil defect was present in the left eye, and Hertel exophthalmometry showed 2 mm of proptosis on that side. Fundus examination on the left found slight pallor of the optic disc with a possible retinochoroidal “shunt” vessel at the inferior margin. It was considered inadvisable to do CT scanning, with its attendant radiation exposure, during her pregnancy. She was given the option for an MRI scan but did not want to risk the unknown effects of a strong magnetic field on her developing fetus and was referred for echography.

B-scan showed a possible widening of the optic nerve shadow, but this was not definitive. Calcification of the left nerve sheath could not be detected. A-scan measured optic nerve thickness on the right of 2.51 mm and on the left of 7.40 mm with widening of the optic nerve sheaths and a normal optic nerve parenchyma width (Fig. 1). The 30° test was negative for increased optic nerve sheath fluid, so the differential diagnosis included a solid lesion of the nerve, such as meningioma, glioma, lymphoma, and metastatic tumor.

Her age at presentation and the appearance of the optic disc were most consistent with meningioma. It was elected to observe her without treatment and reevaluate after she delivered the baby. A CT scan was performed at that point and showed calcification of the optic nerve sheath that was highly consistent with nerve sheath meningioma.

Her vision was stable at 20/40, and there was no evidence of posterior extension intracranially, so no treatment was offered, but radiation was planned in the future if the vision decreased.

Optic nerve sheath meningiomas are generally slow-growing tumors and can be observed unless the vision progressively deteriorates. Nerve sheath biopsy to confirm the diagnosis is hazardous and often results in profound loss of vision. Echography provides a cost-effective and safe technique to correlate the clinical findings with growth of the tumor.

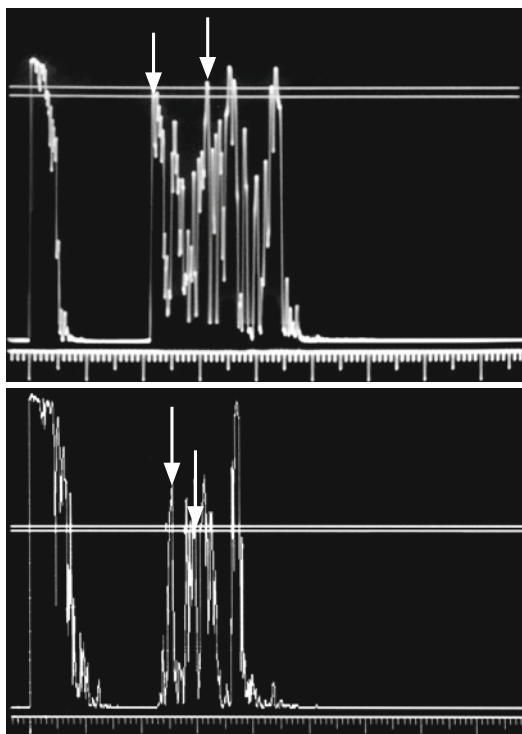

FIG. 1 *Top*: A-scan of optic nerve sheath meningioma (vertical arrows). *Bottom*: normal contralateral optic nerve (vertical arrows)

# Case Study 126

## Optic Nerve Sheath Meningioma

VA is a 75-year-old woman who noted some blurring of her right eye over several months. Examination found vision OD of 20/50 and OS of 20/25. She had a 2+ afferent pupil defect in her right eye and 2 mm of proptosis. Fundus exam found slight pallor of the right optic disc.

Echography showed thickening of the right optic nerve sheath with a sheath-to-sheath diameter of 7.7 mm (Fig. 1) compared to 3.2 mm for her left nerve. The findings were consistent with an optic nerve sheath meningioma and were confirmed on CT scan with calcification of the nerve sheath (Fig. 2).

She was followed up with every 3 months without treatment but was noted after 12 months to have reduction of vision to 20/70 on the right. Echography demonstrated further thickening of the sheath to 7.6 mm. She was referred for stereotactic radiation therapy with improvement in visual acuity to 20/30.

A- or B-scan is not reliable in demonstrating calcification of the optic nerve sheaths in the orbit because of the high reflectivity of adjacent orbital tissue. This is not the case in the globe, where the high reflectivity of calcified lesions stands out in distinct relief against the low-reflective vitreous gel. MRI scans are also not helpful in detecting sheath calcification. The imaging technique of choice to display orbital calcification is CT scanning.

An uncommon process that involves the nerve sheaths is an idiopathic process referred to in the literature by various names, such as perioptic hygroma, optic hydrops, or meningocele [46]. In this condition, there is increased cerebrospinal fluid in the intra-sheath space of unknown etiology. These patients may present with symptoms of reduced vision and can have fundus findings including atrophy of the optic disc, disc swelling, and choroidal folds.

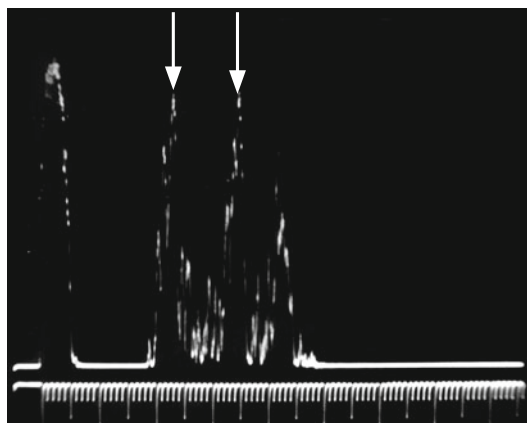

FIG. 1 A-scan of optic nerve sheath meningioma (vertical arrows)



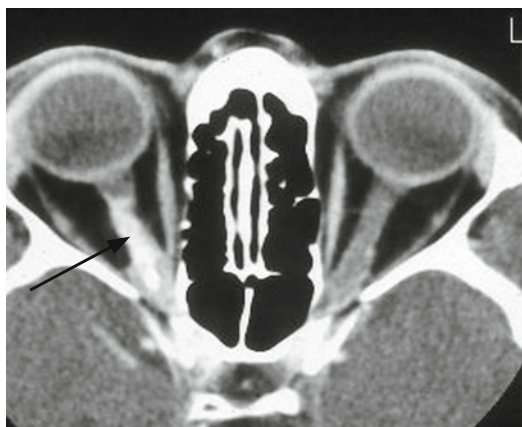

FIG. 2 Computed tomography scan of optic nerve sheath meningioma (arrow)

# Case Study 127

## Optic Nerve Sheath Hygroma

HH is a 9-year-old child who failed his vision test in school. He had first noted problems the previous summer that he characterized as difficulty in seeing in dim light. His parents took him to an optometrist who documented vision in the right eye of 20/25 and the left of 20/20. Cycloplegic refraction was +1.00 OD and +0.50 OS. The fundus exam showed mild choroidal folds on the right, while the optic discs had a normal appearance. Exophthalmometry measured 18 mm bilaterally.

Echography showed bilateral increased optic nerve sheath diameter with a slightly widened subarachnoid space on A-scan. B-scan demonstrated patulous retrobulbar optic nerve sheaths (Fig. 1).

A CT scan was performed and showed dilatation of the optic nerve sheaths. A spinal tap was performed and showed normal opening pressure. The diagnosis of optic nerve sheath meningocele was made, and it was elected to follow the child with biannual eye exams and echography. His vision and optic nerve sheath diameter were unchanged over 5 years.

Choroidal folds are a variable finding in this condition. They are possibly due to a masslike effect of the increased nerve sheath fluid pushing on the posterior globe. However, choroidal folds are not generally found in other cases of excess sheath fluid, such as the papilledema associated with pseudotumor cerebri. Their presence on fundus examination should always prompt an investigation of the orbit to eliminate a mass lesion. This can easily be

accomplished in the office as part of the initial examination.

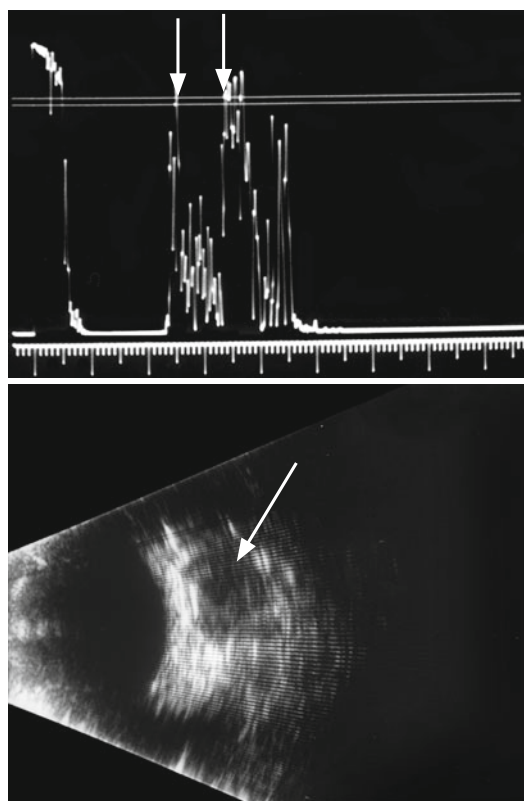

FIG. 1 *Top*: A-scan of optic nerve sheath hygroma (vertical arrows). *Bottom*: B-scan of dilated optic nerve (arrow)

# Case Study 128

## Orbital Hematic Cyst

JJ is a 26-year-old man who complained of reduced vision in his left eye over several weeks. Examination by his ophthalmologist found uncorrected vision OD of 20/20 and OS of 20/60, but this eye could be refracted to 20/20 with a +2.50 lens. Hertel exophthalmometry showed 2 mm of proptosis OS. Fundus examination found choroidal folds in this eye.

Echography was performed at this time and showed a low-reflective well-outlined lesion in the retrobulbar space (Fig. 1). The differential diagnosis included cystic lesions, such as a hematic cyst, dermoid, or lymphangioma. The patient gave no history of trauma. He opted for surgical removal of the lesion, and a cystic structure was found with

blood breakdown products consistent with a hematic cyst. The patient experienced a complete resolution of his symptoms after surgery.

Hematic cysts are rare orbital lesions that are most often subperiosteal and may or may not be related to trauma [47]. A fibrous capsule surrounds an area of inflammatory reaction to blood or blood breakdown products, such as hemosiderin.

Mass lesions in the orbit that are separate from the optic nerve can cause reduced vision by direct compression of the optic nerve. This is more common with slowly growing tumors that enlarge over time to the degree that they can press on the nerve with varying degrees of proptosis.

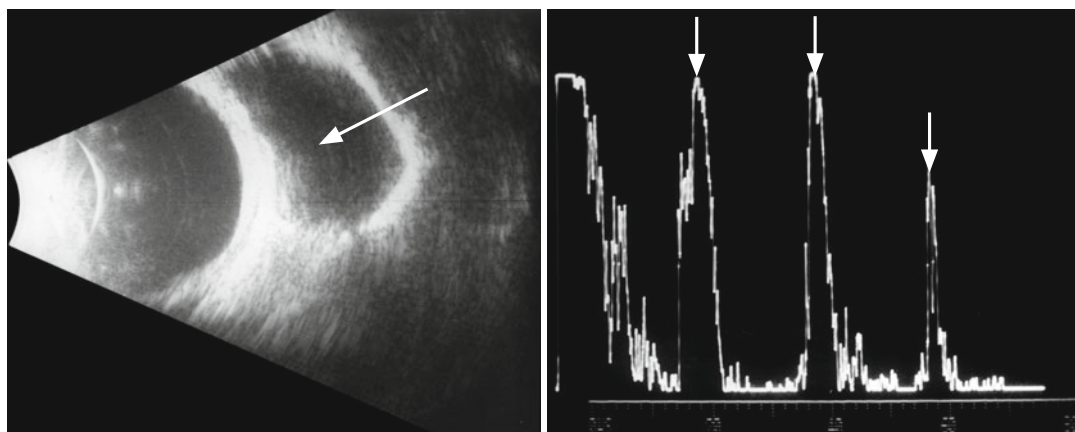

FIG. 1 *Left*: B-scan of hematic cyst (arrow). *Right*: A-scan of lesion (first two arrows). Multiple signal (third arrow)



# Case Study 129

## Cavernous Hemangioma

BC is a 10-year-old boy who failed his vision test in school and was referred to an optical shop to be fitted for glasses. The optometrist found visual acuity OD of 20/20 and OS of 20/40+2. Fundus examination revealed some swelling of the left optic disc, so he was then referred to an ophthalmologist. Optic disc edema was confirmed, and the presence of choroidal folds was also noted. Exophthalmometry measured 15 mm OD and 18 mm OS.

Echography was performed, and B-scan revealed a round, well-outlined lesion in the muscle cone with some indentation of the posterior sclera. A-scan measured the lesion to be 9.92 mm in greatest diameter with medium internal reflectivity with a cavernous pattern. There was a moderate angle kappa (Fig. 1). Spontaneous vascularity was not detected. The lesion decreased in diameter by 2 mm with mild sustained pressure of the probe against the globe for 2 min through closed lids. These findings were highly characteristic of a cavernous hemangioma.

Computed tomography scan confirmed a round, well-outlined lesion in the muscle cone consistent with a hemangioma. He was referred to an orbital surgeon who completely removed the lesion with the aid of a cryoprobe. Follow-up examination found a reduction in the optic disc edema and improvement in visual acuity to 20/25+2.

The A-scan reflectivity of a cavernous hemangioma is based on the tissue architecture. The relatively large blood-filled cystic spaces provide a

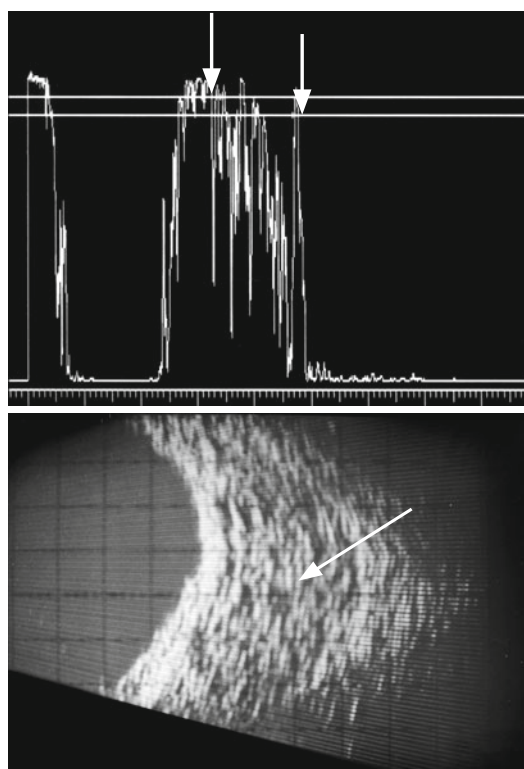

FIG. 1 *Top*: A-scan of cavernous hemangioma with angle kappa (arrows) (I). *Bottom*: B-scan of lesion (arrow)

homogenous medium for the sound beam to traverse, so the height of the echo spikes begins to

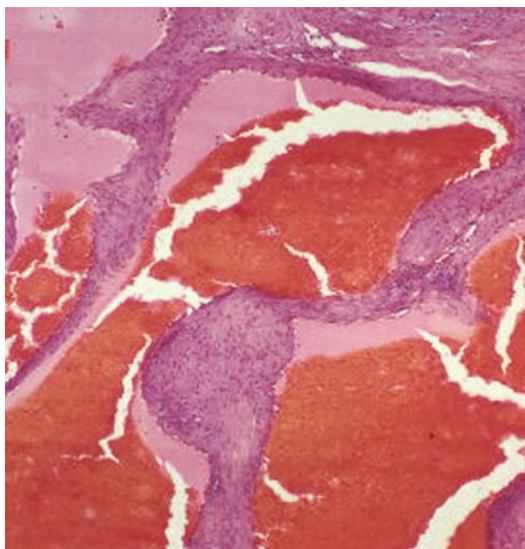

FIG. 2 Microscopic anatomy of cavernous hemangioma

drop towards baseline. However, the sound beam then encounters a septum and becomes high due to the interface reflection. This pattern is repeated as it travels through the lesion and gives a characteristic 'sawtooth' or 'honeycomb' pattern sometimes referred to as 'cavernous', as correlated to the microscopic structure of the tissue (Fig. 2). The

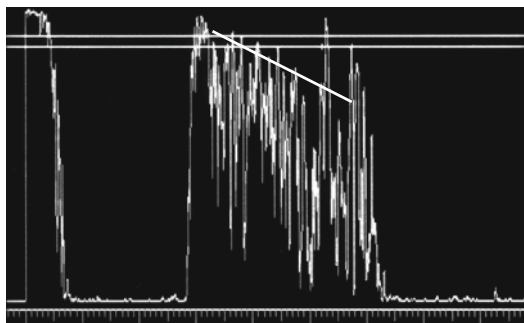

FIG. 3 Diagram of angle kappa

angle kappa, as described by Ossoinig, refers to the slope of a line drawn along the tops of the vertical spikes within the lesion (Fig. 3). These tumors have a significant angle kappa because sound energy is absorbed and scattered as the beam travels through the tumor.

Another vascular lesion that can put pressure on the optic nerve is a lymphangioma. This lesion can entwine itself around orbital structures and will sometimes undergo spontaneous hemorrhage into its cystic spaces with marked expansion of the cyst with resultant pressure on orbital tissue.

# Case Study 130

## Orbital Lymphangioma

CM is a 7-year-old girl who presented to her pediatrician with sudden proptosis of her left eye over the course of one day. Examination found marked proptosis and numerous tiny serous-filled cysts of the conjunctiva in the inferior fornix. She was urgently referred to an ophthalmologist for evaluation. He found vision in her right eye of 20/20 and her left eye of 20/50-2 with a 2+ afferent pupil defect. Hertel exophthalmometry measured the anterior position of the right eye at 11 mm and the left at 17 mm.

Echography was performed with B-scan showing a large, low-reflective lesion adjacent to the optic nerve with multiple smaller cysts adjacent to it. A-scan revealed an 11 mm encapsulated cystic structure with very low internal reflectivity (Fig. 1). Spontaneous vascularity was not detected. The optic nerve thickness was thicker on the left, measuring 4.2 mm compared to the right, which measured 3.4 mm. There was a mildly positive 30° test with the left nerve reducing to 3.6 mm when she looked to the left. The diagnosis of an orbital lymphangioma with spontaneous hemorrhage was made. A multicystic lesion was confirmed on MRI scan (Fig. 2).

Because of the concern about optic nerve compression, an orbital surgeon was contacted, and needle aspiration of the cyst was performed under ultrasound guidance. Ten cubic centimeters of blood was extracted, and the eye immediately became less proptotic on the operating table. Examination in the office the next day showed an exophthalmometry measurement of 14 mm and improvement in visual acuity to 20/25. It was elected to not attempt surgical removal of the tumor because of its extensive entanglement with the optic nerve and extraocular muscles but to manage the patient conservatively by

aspiration of cyst fluid contents as needed to protect the optic nerve and to help maintain facial cosmesis.

Another cause of optic nerve compression is “malignant” Graves’ disease with pressure on the

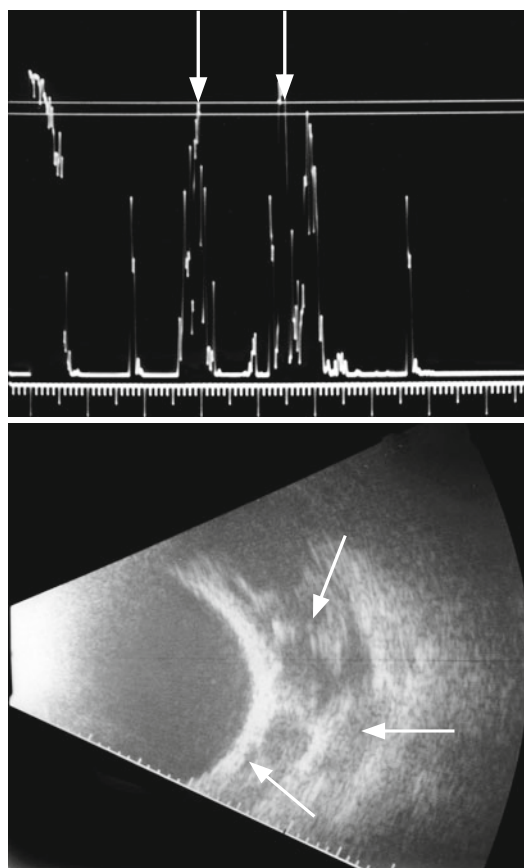

FIG. 1 *Top*: A-scan of orbital lymphangioma (vertical arrows). *Bottom*: B-scan of lymphangioma with large cyst and several smaller cysts (arrows)

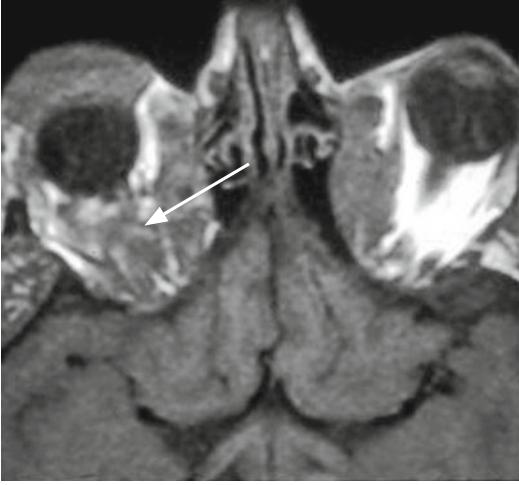

FIG. 2 Magnetic resonance imaging scan of lymphangioma (*arrow*)

nerve in the orbital apex from massively enlarged extraocular muscles. About one third of patients with Graves' orbitopathy experience a more aggressive disease course, with signs of inflammation, progressively reduced ocular motility, and possible optic nerve compression [48]. This fulminant course occurs more commonly in elderly patients who smoke. Some studies have suggested a male predominance, but this finding is not consistent.

# Case Study 131

## Graves' Orbitopathy

HN is an 80-year-old male who presented with rapidly progressive proptosis and reduced vision over the period of a month. He gave a long history of smoking and no past history of thyroid disease. Examination found visual acuity OD of 20/100 and OS of 20/200. Intraocular pressures were 23 mm in the right eye and 24 mm in the left. Hertel exophthalmometry measured 22 OD and 23 mm OS. He had moderate lid edema and conjunctival chemosis. Slit-lamp examination showed mild corneal epithelial stippling bilaterally with poor tear film coverage. Fundus examination was unremarkable except for age-related macular drusen and retinal pigment epithelial changes. Visual field testing showed moderate peripheral depression.

Echography was performed with B-scan showing diffuse enlargement of the extraocular muscles. A-scan found significant enlargement of both superior recti with the right measuring 7.75 mm and the left 7.5 mm. The other muscles were diffusely enlarged. Internal reflectivity was generally heterogeneous, but the superior recti were relatively medium reflective (Fig. 1). The optic nerves measured 4.5 mm OD and 4.3 mm OS with an equivocal 30° test on the right and a negative test on the left. CT scan demonstrated obvious thickening of the extraocular muscles at the orbital apex with apparent compression of the optic nerve.

He was urgently referred to an orbital surgeon, started on high-dose intravenous (IV) steroids, and scheduled for surgery the next day. Orbital decompression was performed, and the patient noted improvement in his vision later that evening. The IV steroids were continued for several days, and he was discharged on oral prednisone after his visual

acuity had been documented to substantially improve in both eyes.

Optic nerve dysfunction can occur in the setting of Graves' disease by other mechanisms than compression by enlarged extraocular muscles.

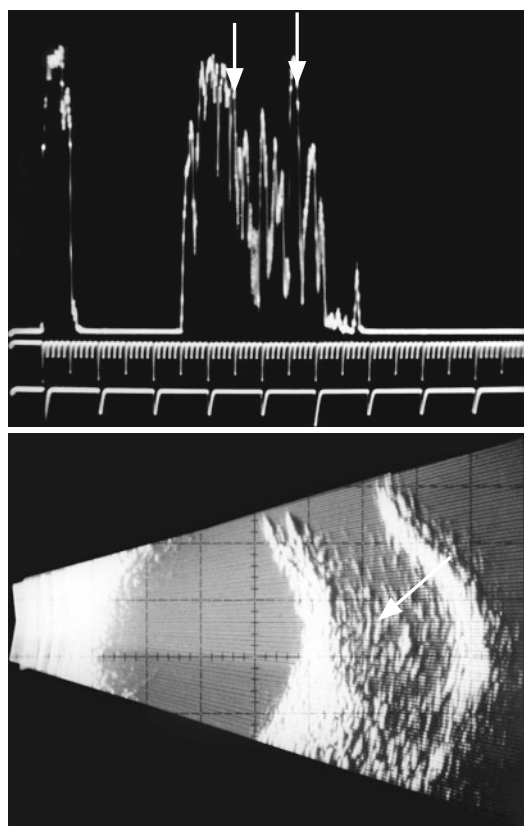

FIG. 1 *Top*: A-scan of markedly enlarged extraocular muscle (vertical arrows). *Bottom*: B-scan of muscle (arrow)



# Case Study 132

## Increased Orbital Fat in Graves' Disease

GB is a 26-year-old woman who presented with complaints of reduced vision in her right eye over several weeks. Examination showed moderate lid lag and stare bilaterally with mild exophthalmos of 19 mm OD and 18 mm OS. Visual acuity was 20/50 OD and 20/25 OS with a 1–2+ afferent pupil defect on the right.

Echography was performed and demonstrated essentially normal extraocular muscle and optic nerve measurements bilaterally. There was an increase in the orbital fat volume on A-scan examination (Figs. 1 and 2), more on the right than on the left. CT scan confirmed an increase in orbital fat volume and showed straightening of the optic nerve (Fig. 3).

It was concluded that she had an optic nerve “on stretch” due to relative exophthalmos from increased orbital fat and connective tissue volume without significant extraocular muscle involvement. An orbital decompression was performed to reduce orbital volume and reduce the tension on the optic nerve. Her visual acuity was noted to improve.

Orbital inflammatory processes can involve the optic nerve directly, as in optic neuritis, or secondary to the involvement of other ocular tissues. Echography is most helpful in imaging the retrobulbar portion of the nerve with the appearance of the “T” sign when the nerve sheaths merge with inflamed sclera. Otherwise, ultrasound is less useful in demonstrating inflammatory changes of the orbital portion of the nerve, which is better shown

on MRI scanning after injection of enhancing agents (Fig. 4).

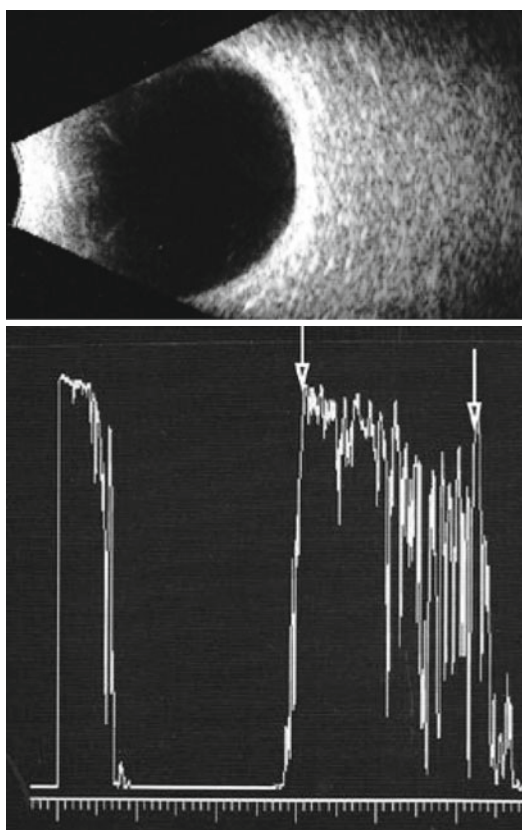

FIG. 1 Top: B-scan of increased orbital fat. Bottom: A-scan of orbital fat (arrows)

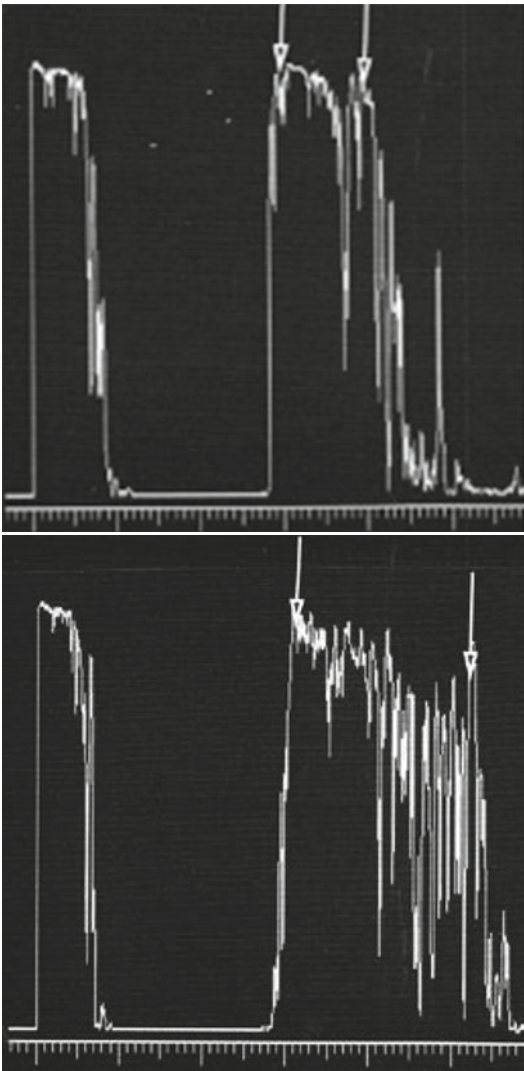

FIG. 2 *Top*: A-scan of normal orbital fat (*arrows*).  
*Bottom*: A-scan of increased orbital fat (*arrows*)

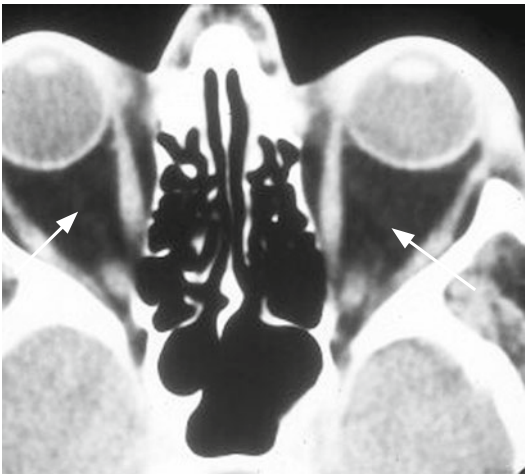

FIG. 3 *Left*: computed tomography scan of increased orbital fat (*arrows*)



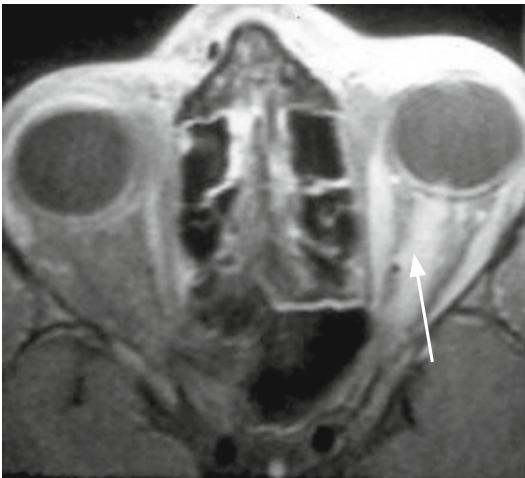

FIG. 4 MRI of optic nerve enhancement in optic neuritis (*arrows*)



# Case Study 133

## T Sign in Retrobulbar Neuritis

CW is a 25-year-old woman who presented with complaints of pain and reduced vision in her left eye for about a week. Examination found visual acuity of 20/20 OD and of 20/60-2 OS with a 3+ afferent pupil defect. The left eye was mildly proptotic. Fundus examination showed a normal right optic disc and moderate edema of the left disc with several focal hemorrhages. Some perivascular sheathing was noted peripherally.

Echography of the left orbit revealed increased lucency of subtenon's space and the optic nerve sheaths with the appearance of a T sign (Fig. 1). A-scan measured the right optic nerve to be 3.2 mm and the left 3.4 mm, which was within normal limits for optic nerve thickness.

Magnetic resonance imaging scan showed optic nerve sheath enhancement after contrast injection, but no white plaques were noted in the brain as would be expected in demyelinating disease, such as multiple sclerosis. Systemic evaluation found a significantly positive antinuclear antibodies (ANA), which supported the diagnosis of systemic lupus erythematosus. She was treated with high-dose IV steroids with improvement in her vision in the left eye to 20/25. She subsequently experienced recurrences of her optic neuritis with response to steroids, but she began to have similar episodes in the right

optic nerve. She eventually suffered some atrophy of both nerves but maintained functional vision.

Idiopathic inflammation at the orbital apex, such as in the Tolosa-Hunt syndrome, can result in reduction of vision in conjunction with motility disturbances. This syndrome usually presents with the abrupt onset of painful ophthalmoplegia involving the third, fourth, and sixth nerves. There is often associated hypesthesia of the skin in the distribution of the first division of the fifth trigeminal nerve.

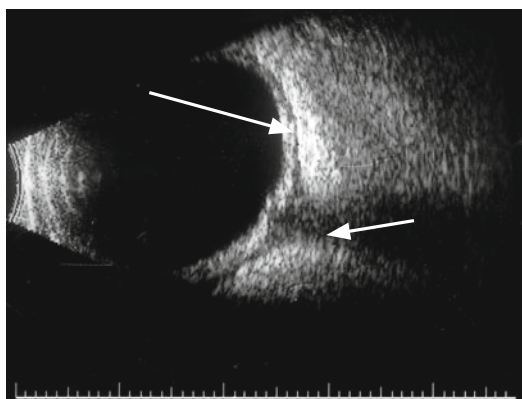

FIG. 1 T sign—scleral thickening (*large arrow*) and adjacent optic nerve thickening (*small arrow*)

# Case Study 134

## Tolosa–Hunt Syndrome

JC is a 71-year-old woman who presented with the complaints of pain and reduced vision in her right eye for several days. Examination found visual acuity of 20/70 OD with a 3+ afferent pupil defect and acuity of 20/25 OS. Two millimeters of proptosis of the right eye was measured. She was also noted to have almost total ophthalmoplegia and reduced sensitivity of the periorbital skin. The remainder of the examination was normal except for mild nuclear sclerotic cataracts in both eyes.

Echography with B-scan was normal, but A-scan revealed thickening in the orbital apex in the area of the superior orbital fissure (Fig. 1). The extraocular muscles and optic nerve in the mid- and anterior orbit were of normal thickness. MRI scan was performed and showed enhancement of the cavernous sinus and superior orbital fissure (Fig. 2). A systemic workup was negative except for mild elevation of her sedimentation rate.

She was diagnosed with the Tolosa–Hunt syndrome and treated with high doses of oral prednisone. Her painful ophthalmoplegia rapidly improved, as did her visual acuity. She had only slight residual sixth nerve palsy after 2 weeks, and the steroids were slowly tapered over another 3 weeks.

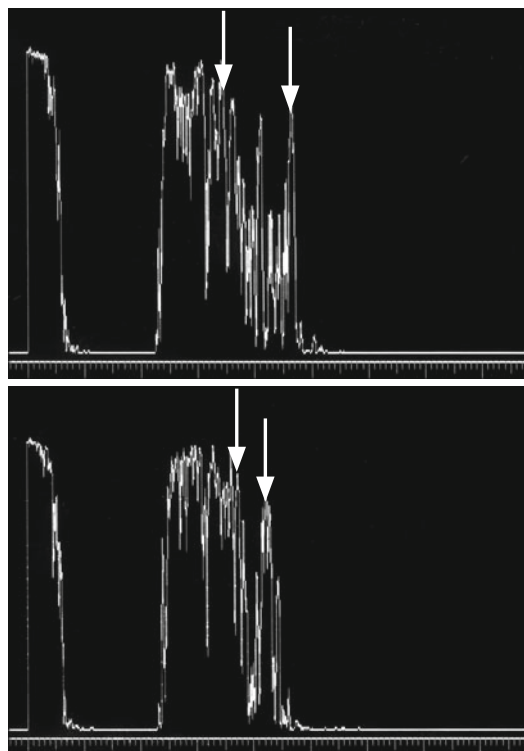

FIG. 1 *Top*: A-scan of thickened orbital apex in the right eye (arrows). *Bottom*: A-scan of normal apex in the left eye (arrows)

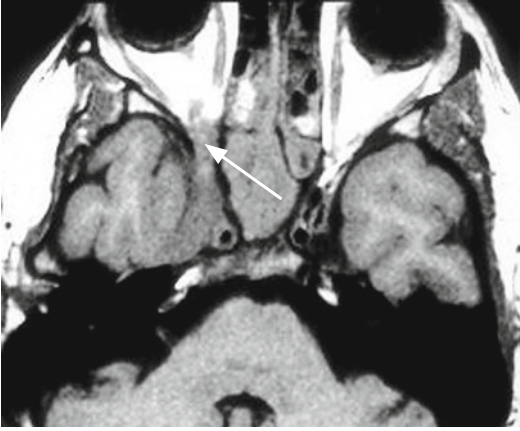

FIG. 2 Magnetic resonance imaging scan of orbital apex (*arrow*)

Pathology of the anterior orbit can cause visible abnormalities of the eyelids or periorbital tissue. A change in appearance of these areas even in the absence of other symptoms, such as pain, visual loss, or diplopia, can be the basis for presentation to the ophthalmologist.

# Case Study 135

## Orbital Infantile Hemangioma in a Newborn

CB is a 1-year-old boy who was noted by his parents to have some bluish swelling of the left upper eyelid shortly after birth. They attributed it to birth trauma but became alarmed when the swelling increased dramatically over 2 weeks. They observed that the lid became more swollen and reddish when the baby cried vigorously. The pediatrician, who obtained a CT scan that same day that was interpreted as showing diffuse orbital swelling, saw the child. A mass such as rhabdomyosarcoma could not be ruled out. The patient was referred to a pediatric ophthalmologist with the operating room on call for a possible emergency biopsy that evening.

A-scan revealed an orbital lesion that occupied the mid- and anterior orbit. A-scan showed heterogeneous internal reflectivity with areas of medium-to-high reflectivity interspersed with a relatively low area (Fig. 1). Rapid spike movements were detected consistent with arterial blood flow. This was confirmed when a handheld obstetrical Doppler unit with a special probe adapted for the orbit was held against the lid. There was a moderately loud sound of arterial blood flow that persisted when the probe was angled in different directions. This was consistent with a highly vascular lesion. The combination of irregular internal reflectivity and arterial blood flow was most consistent with a hemangioma of the infantile type, or capillary hemangioma (benign hemangioendothelioma).

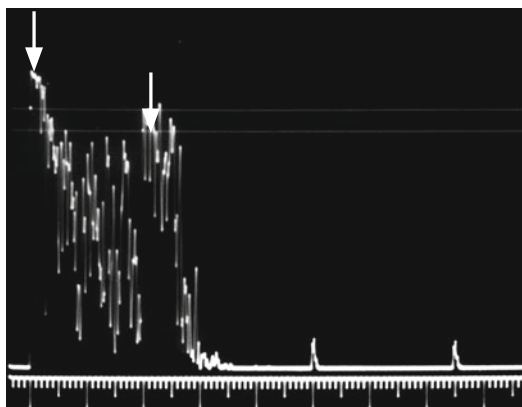

FIG. 1 A-scan of infantile hemangioma (vertical arrows)

Biopsy was cancelled, and the child was treated with high-dose oral steroids with reduction in size of the tumor over several weeks. The parents were advised that the lesion would spontaneously involute over the next year or two, and treatment should only be considered if the vision was threatened by amblyogenic factors, such as a ptotic lid occluding the visual axis or asymmetric astigmatism caused by pressure of the lesion on the globe.

Treatment of capillary hemangiomas often involves the use of the intralesional injection of steroids that reduces the systemic side effects versus a higher risk with the oral route. Systemic beta blockers are now included as one of the treatment options for the treatment of these lesions.

# Case Study 136

## Orbital Infantile Hemangioma

RC is a 2-year-old girl with a history of a vascular lesion involving the left upper lid and anterior orbit. It was diagnosed as a capillary hemangioma, and intralesional injection of steroids was recommended to the parents because the tumor was enlarging rapidly and threatening to obstruct the visual axis. The child was referred for echography to substantiate the diagnosis and direct the steroid injection.

Echography by A-scan showed a 17 mm lesion with irregular internal reflectivity and marked vascularity on examination with an obstetrical Doppler unit. A low-reflective area with marked spontaneous vascularity was noted (Fig. 1), and a marking pen was used to outline this highly vascular area. A triamcinolone injection of 1 cc was performed with avoidance of the area with the highest blood flow to reduce the possibility of retrograde injection of steroid into the retinal arterial vasculature. The injection was accomplished without difficulty,

and the lesion regressed significantly over the next several weeks.

Varices can occur in the orbit but sometimes present as more visible lesions in the paraocular area.

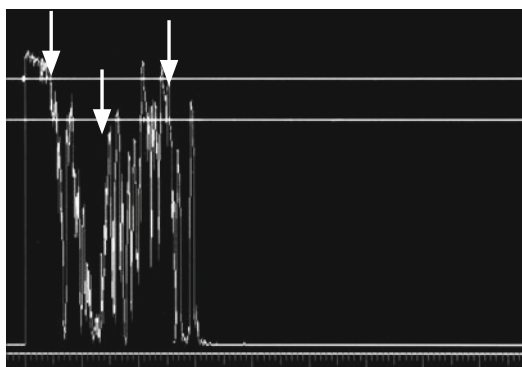

FIG. 1 A-scan of low-reflective high-flow area (*middle arrow*) in infantile hemangioma (*small vertical arrows*)

# Case Study 137

## Orbital Varix

PC is a 72-year-old man whose wife noted a lump in the corner of his left eye that extended onto the nose. His ophthalmologist noted a serpiginous lesion under the skin that collapsed under gentle pressure. The conjunctiva was moderately injected nasally, but not temporally. Echography was performed and showed a low-reflective soft lesion (Fig. 1). An obstetrical Doppler unit was applied, and transmitted sounds from the nasal artery were heard but not from the vascular lesion. This was consistent with a varix without arterialization of blood flow.

Orbital varices can also occur in the mid- and anterior orbit as either primary vessel wall anomalies or secondary to vascular malformations. They may present with intermittent proptosis as they dilate secondarily to Valsalva-induced increased venous pressure. They may remain undetected for years.

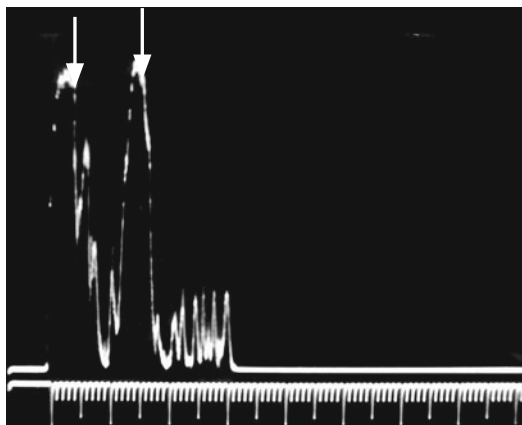

FIG. 1 A-scan of orbital varix (vertical arrows)

# Case Study 138

## Orbital Arteriovenous Malformation

RG is a 25-year-old man who presented with the history of bulging of his right eye when he felt increased pressure in his head when lifting weights or bending over and picking up heavy objects. Examination found vision in both eyes of 20/20 and normal intraocular pressures. Proptosis of his right eye was measured at 23 mm when he performed a Valsalva maneuver, and his left eye exophthalmometry measurement was normal at 18 mm.

Echography showed a normal right orbit before Valsalva and a low-reflective encapsulated lesion in

the mid-orbit after he increased venous pressure by bending over and bearing down (Fig. 1).

The most common marginal lid lesion encountered in clinical practice is the chalazion (stye). This often starts as a focal tender bump at the lid margin that may come to a head and involute spontaneously or with the application of warm compresses. However, it may evolve into a more chronic form called a chalazion. Generally, echography has little or no role in these lesions except in atypical presentations.

FIG. 1 Left: B-scan of orbital arteriovenous malformation before Valsalva. Right: B-scan after Valsalva (arrow)



# Case Study 139

## Lymphoma of Eyelid

CT is a 35-year-old man with a reddish focal swelling in his right lower lid that fluctuated in size over several months. He was seen by his primary care doctor and diagnosed with a chalazion. He had tried hot packs and oral antibiotics and was seen by an ophthalmologist who injected steroids into the lesion, but it persisted.

Echography was performed and showed a 1 cm encapsulated lesion with medium internal reflectivity on A-scan (Fig. 1). The differential diagnosis included an inflammatory infiltrate, but a lymphoid lesion could not be ruled out. Because of this possibility and the persistence of the tumor, a biopsy was performed.

The pathological diagnosis was a B-cell lymphoma, and a systemic workup was initiated with no evidence of lymphoma at other sites. Nevertheless, the patient was informed that the probability of a distant focus of lymphoma was 60–70 % because of the involvement of the ocular adnexa.

Low reflectivity of an eyelid lesion on A-scan is often consistent with some type of infiltrative

process. A densely homogenous cellular infiltrate such as found in inflammatory or neoplastic processes should be suspected with this type of reflectivity pattern.

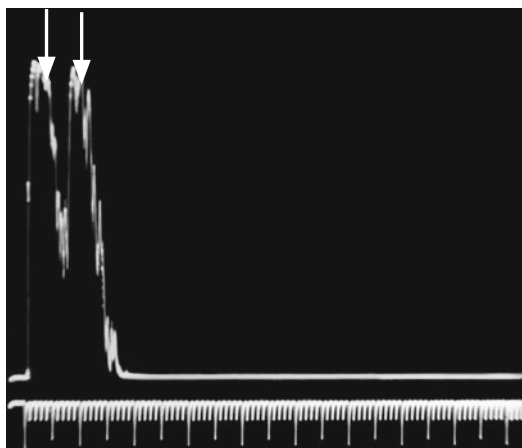

FIG. 1 A-scan of atypical chalazion (*vertical arrows*)

# Case Study 140

## Leukemic Infiltrate

A 4-month-old baby was referred for echography to evaluate a lesion in the right lower lid that was clinically consistent with a capillary hemangioma. Ultrasound examination found a diffuse lesion that was relatively low reflective with regular internal structure, and no spontaneous vascularity was detected on A- or B-scan or by Doppler (Fig. 1) These findings were not consistent with a hemangioma, and an infiltrative process was suspected with the differential diagnosis including rhabdomyosarcoma, neuroblastoma, and leukemic infiltrate (granulocytic sarcoma or chloroma). The referring pediatric ophthalmologist had left the country for a 2-week humanitarian trip, but the ultrasound findings prompted urgent referral for CT and MRI (Fig. 2) scans. These showed a diffusely infiltrating lesion in both the orbital and extraorbital spaces with the same differential as suggested by echography. A biopsy was performed the next day, and a lesion with a green color was identified. Pathology was reported as a leukemic granulocytic sarcoma, and subsequent bone marrow biopsy confirmed the diagnosis of acute myelogenous leukemia.

The child underwent chemotherapy with a rapid remission of the infiltrate.

Bulges in the nasal canthus are often related to pathology of the nasolacrimal system. Obstruction of the nasolacrimal duct is quite common in newborns and is generally a self-correcting problem, but it can be treated by probing when necessary. Rarely, an infant is born with a tense cystic bulge in the area of the nasolacrimal fossa. This is called a dacryocystocele or lacrimal sac mucocele. It may be of the regurgitatory type when mucous and fluid can be expressed through the punctum when the examiner presses on the sac. If secretions cannot be expressed due to obstruction or kinking of the common canaliculus, then it is of the nonregurgitating type and can result in marked distention of the lacrimal sac.

Echography is useful in such cases by demonstrating a well-outlined and low-reflective structure without vascularity. The A-scan can be placed inside the nose. If the mucocele descends into the nasal cavity, it is best treated by a myringotomy blade from the nasal end because it may not respond to probing of the system performed through the punctum.

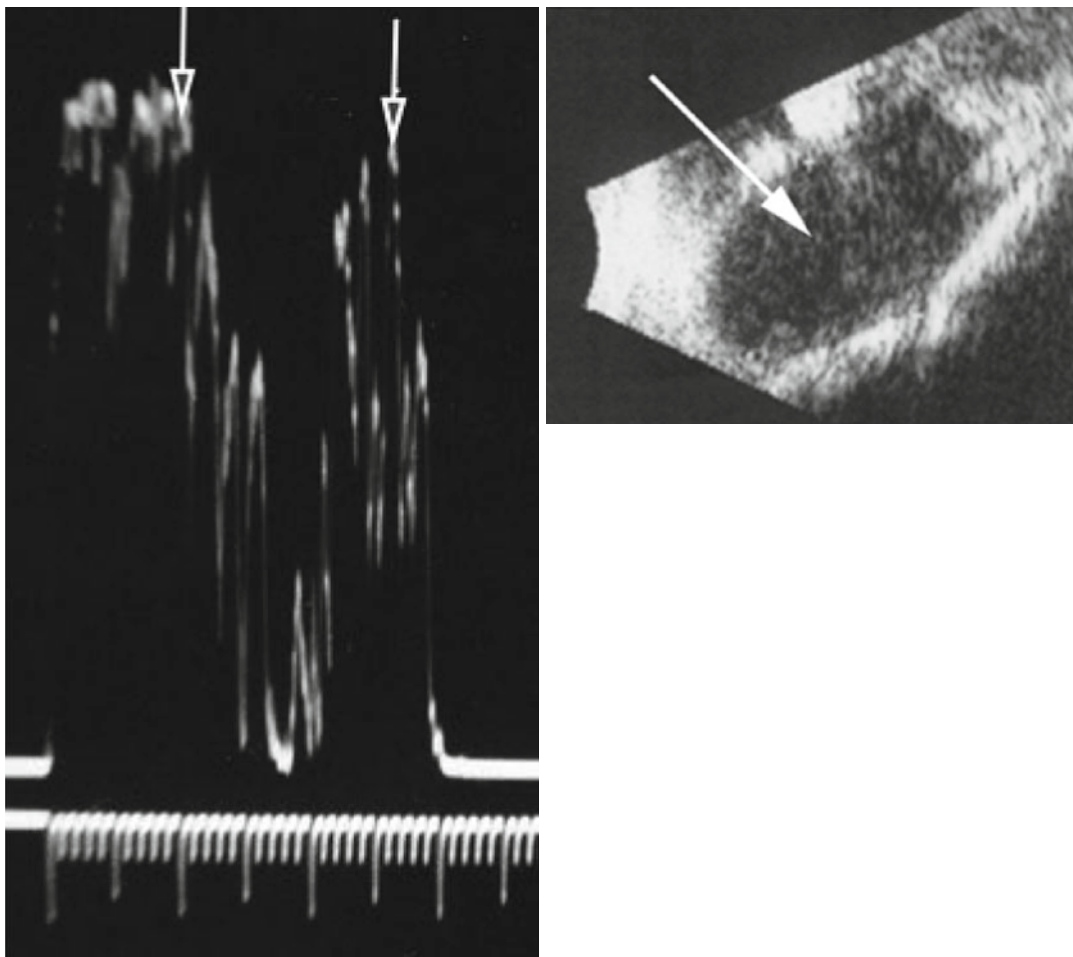

FIG. 1 *Left: A-scan of leukemic infiltrate (arrows). Right: B-scan of infiltrate (arrow)*

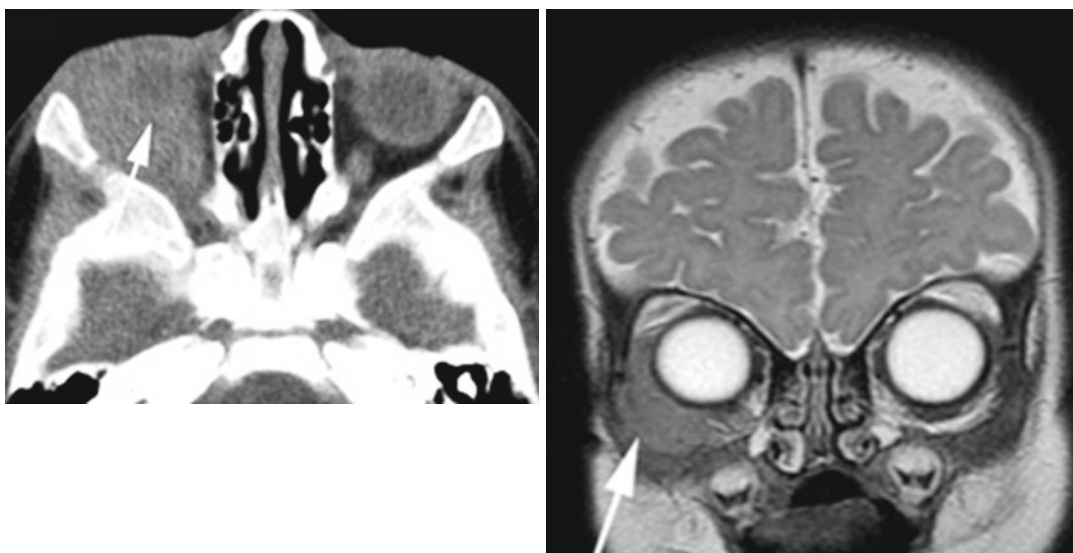

FIG. 2 *Left: CT scan of leukemic infiltrate (arrow). Right: MRI scan of lesion (arrow)*

# Part V

## Bulgy Eyes

Echography is a valuable diagnostic technique for the evaluation of orbital pathology. The incredible advances in computerized imaging capability with computed tomography (CT), magnetic resonance imaging (MRI), and positron emission tomography (PET) scanning have seemingly supplanted the role of ultrasound in orbital diagnosis, but this modality has much to offer. B-scan still occupies an important niche especially in the anterior half of the orbit, but A-scan brings a unique capability to the orbit by providing quantitative data for the evaluation of orbital lesions. The ability to accurately measure structures, such as the optic nerves, extraocular muscles, and lacrimal glands, in conjunction with tissue pattern analysis of tumors and other lesions

complements the morphological analysis provided by the other imaging modalities.

Orbital diagnosis requires a systematic and methodical approach including a careful history, physical examination, and the judicious and cost-effective use of imaging technology. A common presentation of many kinds of orbital pathology is proptosis. This term is usually applied to space-occupying lesions, whereas exophthalmos generally applies to the protrusion of the eyes seen in Graves' orbitopathy.

Patients with prominent eyes are encountered commonly in general ophthalmic practice. The patient herself or a family member may have noticed the change in eye position, or the practitioner may be the first to bring it to the attention of the patient.

# Case Study 141

## Dacryocystocele

TE is a 3-day-old infant who was noted to have a moderately firm swelling in the corner of the left eye. This increased over the next 2 days so the parents sought ophthalmic consultation. The doctor was relatively certain the lesion was a lacrimal sac mucocele. The differential diagnosis included a meningoencephalocele, but the lack of pulsations made this unlikely.

Echography demonstrated a well-outlined echolucent lesion on B-scan with regular low reflectivity on A-scan. The A-scan probe was placed inside the nose, and a high-reflective membrane was encountered that was consistent with a mucocele of the sac (Fig. 1). An otolaryngologist performed an incision with a myringotomy blade, and under the same anesthesia, an

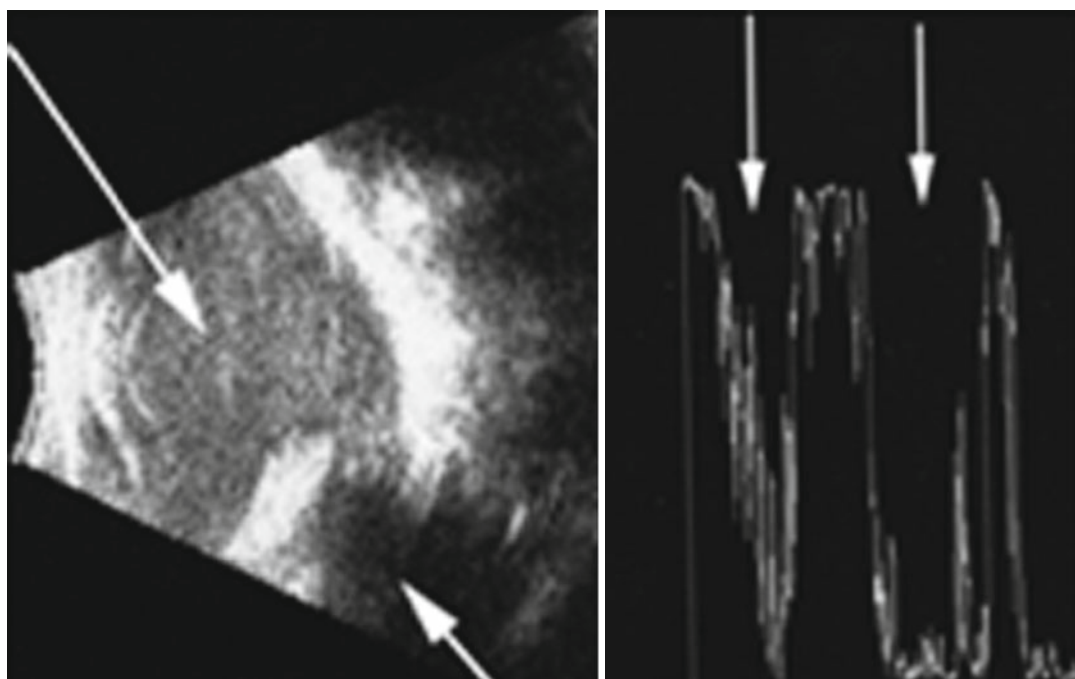

FIG. 1 *Left*: B-scan of distended lacrimal sac (*top arrow*) and intranasal component (*bottom arrow*). *Right*: A-scan of lacrimal sac (*first arrow*) and intranasal component (*second arrow*)

ophthalmologist performed nasolacrimal probing. Mucinous fluid gushed out and the distended lacrimal sac was decompressed.

Rarely, tumors can originate from the lacrimal sac. When a patient presents with the complaint of

tearing, the sac on the involved side should be palpated. Bloody tears are especially suggestive of a neoplasm. Firmness may indicate dacryoliths in the sac that may require surgical removal but also may indicate a neoplasm.

# Case Study 142

## Hemangiopericytoma of Lacrimal Sac

JR is a 34-year-old man who presented with complaints of epiphora on the left side for several months. He had been given antibiotics and decongestant nasal sprays by his primary care physician without relief of the tearing. He was referred to an ophthalmologist, who noted some fullness in the nasolacrimal fossa and found a firm lesion on palpation.

Echography revealed a moderately echodense encapsulated lesion on B-scan and a regular medium reflective growth with moderate spontaneous vascularity on A-scan (Fig. 1). CT scan showed an isodense process in the lacrimal sac without bone destruction or invasion. The patient was referred for a dacryocystorhinostomy with the plan to perform a concurrent excisional biopsy of

the lesion. A reddish firm tumor was found at surgery.

Pathology demonstrated a cellular lesion with vascular elements consistent with a hemangiopericytoma of the lacrimal sac. The patient was followed with serial ultrasounds to monitor for recurrence of the tumor.

Other tumors can also rarely involve the lacrimal sac and include epithelial tumors, such as squamous cell carcinoma, adenocarcinoma, and oncocytoma. Nonepithelial tumors, such as rhabdomyosarcoma, lymphoma, plasmocytoma, and leukemia, can also be found.

Epiphora can be the first sign of an extensive process invading the medial orbital bony wall and may even extend intracranially.

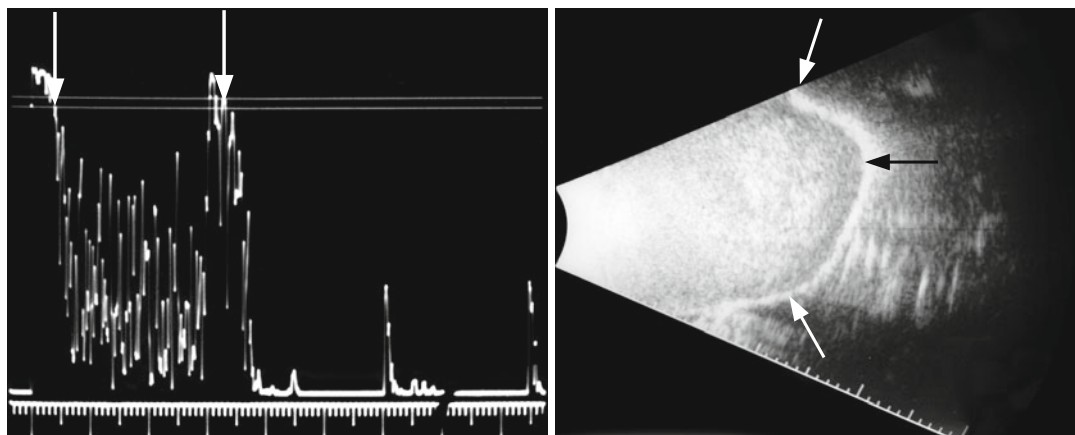

FIG. 1 *Left:* A-scan of hemangiopericytoma of lacrimal sac (*vertical arrows*). *Right:* B-scan of lesion in lacrimal sac (*arrows*)



# Case Study 143

## Orbital Meningioma

CW is a 43-year-old woman who gave a history of tearing and “sinus pressure” on her left side for several months. Examination found firmness in the entire medial bony orbit. The left eye was displaced medially about 3 mm compared to the right eye.

Echography showed numerous A-scan spikes emanating from the area of the lacrimal sac and deep ethmoid/sphenoid sinus complex (Fig. 1). CT scan revealed an extensive bony intracranial lesion that involved the greater wing of the sphenoid that

was very suspicious for a meningioma (Fig. 2). This diagnosis was confirmed on biopsy.

The differential diagnosis of proptosis and other malpositions of the eye is a long one. Echography provides a rapid and inexpensive method to quickly diagnose many of these entities in an office setting. The quantitative ability of the A-scan can provide a focused differential diagnosis in most cases and can correctly characterize the lesion in many cases.

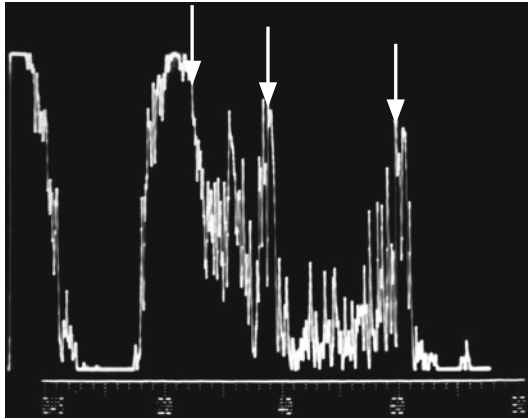

FIG. 1 A-scan of meningioma invading lacrimal sac (*first two vertical arrows*) and paranasal sinuses (*between second and third arrows*)

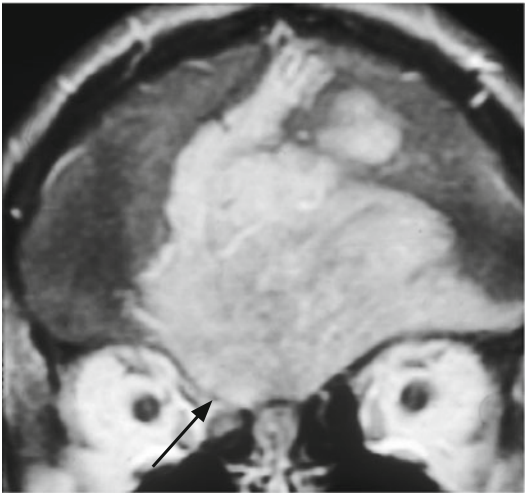

FIG. 2 Computed tomography of meningioma invading nasal orbit (*arrow*)

# Part VI

## Lumps and Bumps

Echography is extremely valuable in the evaluation of lumps and bumps in and around the eye. It is the most valuable of the various imaging techniques in the evaluation of intraocular lesions. The approach to intraocular tumors has changed dramatically in the last 25 years. Prior to that time, eyes were often enucleated because of the suspicion of intraocular melanoma. Ferry published a major intraocular tumor pathology study from the Armed Forces Institute of Pathology (AFIP) in the 1960s and found that 20 % of eyes enucleated with the diagnosis of malignant melanoma harbored other mostly nonmalignant lesions. This study was criticized because it was performed before indirect ophthalmoscopy and fluorescein angiography were widely used in the evaluation of intraocular tumors. Ferry repeated the study in the 1970s when these modalities were part of routine practice, and the same 20 % misdiagnosis rate was found [49].

The list of lesions misdiagnosed as choroidal melanomas with their incidence in the pathology series includes:

Choroidal nevi	20 %
Retinal pigment epithelial hypertrophy	10 %
Metastatic tumor	8 %
Subretinal hemorrhage	7 %
Disciform scar	7 %
Choroidal detachment	6 %
Retinal detachment	5 %
Choroidal hemangioma	4 %
Retinal hamartoma	3 %
Vortex veins	1 %
Posterior scleritis	1 %
Reactive lymphoid hyperplasia	1 %

This part contains video segments that can be found by accessing the following link: <http://www.springerimages.com/videos/978-1-4614-7081-6>.

Many of these lesions can be readily diagnosed by careful ophthalmoscopy, but this becomes more difficult as a direct function of the opacity of the ocular media. Such obscurations to the passage of the light from the ophthalmoscope are not inhibitory to the sound beam of the echographer. This modality is essential in the accurate characterization of a number of intraocular lesions. The most difficult clinical differentiation is among solid tumors of the fundus, such as metastatic tumors, hemangiomas, and large nevi, even when they are not obscured by media opacification. A-scan allows tissue differentiation that is especially valuable in separating choroidal melanomas from the various mimickers.

Since the second AFIP study, echography has dramatically impacted the accuracy of the evaluation of intraocular tumors. This technique began to be used more extensively in the 1980s, and the rate of specificity for the diagnosis of choroidal melanoma increased significantly. The latest data from the Collaborative Ocular Melanoma Study (COMS) documents a diagnostic accuracy of 99.7 %, although atypical lesions were not included [50]. Standardized echography was the primary ancillary tool used in this study. Ultrasound has become the standard in detecting and diagnosing intraocular tumors. According to Trubo, “the gold standard in evaluating ocular tumors remains ocular ultrasound, including both A- and B-scan ultrasound.” He quotes Timothy Murray who states, “it is clearly better than the best MRI scan, the best CT scan or the best PET scan that we have [51].” This level of reliability approaches that of microscopic tissue sections as studied by the pathologist. Echography is unable to differentiate cell types, but the tissue architecture created by collections of cells has a

direct correlation to the reflectivity patterns on A-scan. This is especially important in an organ, such as the eye, in which biopsy may be hazardous.

Current radiologic techniques, such as magnetic resonance imaging (MRI) and computed tomography (CT), rely mostly on gross morphology and are not able to differentiate tissue at the resolution of ultrasound. Positron emission tomography (PET)/CT technology does its imaging in the biochemical realm. It displays the concentration of radioactively tagged glucose and other molecules as they are metabolized in different tissues. Finger et al. reviewed two cases of intraocular melanoma in which the first evidence of liver metastases was focal hot spots on PET/CT scanning [52]. This finding was noted before liver function tests became abnormal. However, this technology is not widely available and is relatively expensive. The usefulness of PET scans for the characterization of intraocular tumors has not been established.

B-scan echography is similar to MRI and CT scanning as it provides valuable morphologic information about the size and shape of ocular and orbital lesions. Lesions such as ocular melanomas often have an almost pathognomonic mushroom shape on B-scan (Fig. 1). This shape is due to the constriction of the “neck” of the tumor as it erodes and breaks through Bruch’s membrane into the subretinal space.

Rarely, a rapidly growing metastatic tumor breaks through Bruch’s membrane. B-scan also allows an overview of the local surround of a lesion. It can demonstrate subretinal fluid and the extent of any retinal detachment (Fig. 2). It provides a picture of tumor proximity to the optic nerve, which is an important prognostic factor (Fig. 3). B-scan is essential in measuring the basal dimensions of a lesion, which enables the calculation of total tumor volume when combined with the very precise thickness measurements attainable by A-scan.

The use of A-scan enables a peek inside the tissue being studied. Histological characteristics are directly correlated to the characteristics of the spikes. The major A-scan criteria for the diagnosis of choroidal melanoma include a solid tumor surface spike, low-to-medium and regular internal reflectivity, and spontaneous vascularity. The internal features of reflectivity are determined by the cellular architecture of the lesion. Melanomas are densely cellular in a relatively homogenous

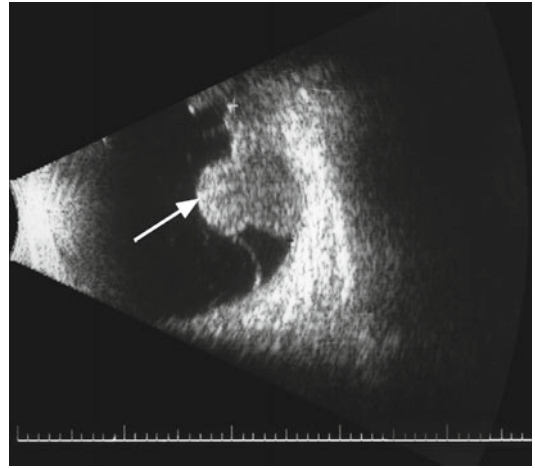

FIG. 1 B-scan of choroidal melanoma with mushrooming shape (arrow)

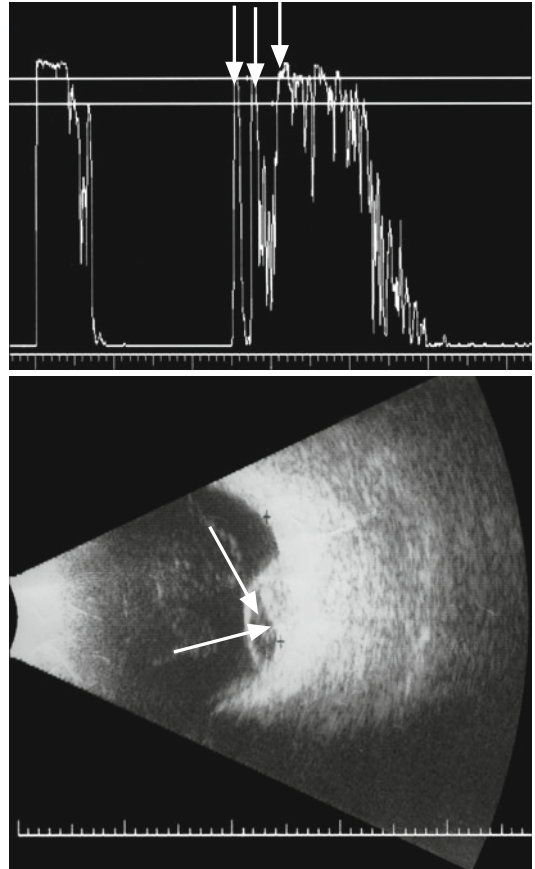

FIG. 2 *Top*: A-scan of subretinal fluid (first two arrows) over choroidal melanoma (second and third arrows). *Bottom*: B-scan of subretinal fluid (vertical arrow) over melanoma (horizontal arrow)

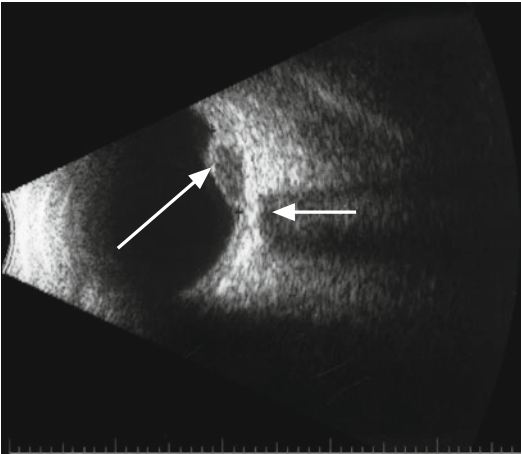

FIG. 3 B-scan of proximity of choroidal melanoma (large arrow) to optic nerve (small arrow)

pattern of distribution. There are some interfaces largely due to the presence of blood vessels, especially arterioles (Fig. 4). This rather uniform structure with few interfaces results in the sound wave traveling through the tissue with relatively minor reflection of sound back to the probe. The average height of the spikes ranges from almost baseline up to about 60 % compared to the lesion surface spike (Fig. 5). The spikes do not vary significantly in vertical extension with rare exceptions (Fig. 6). Ciliary body melanomas tend to be medium reflective with more irregularity of the spikes as compared to more posterior lesions. This is due to the bumpier shape of this area of the uveal tract. Also, some melanomas have necrotic or cystic areas, and this does affect the regularity of the echo signals as the sound beam traverses these regions (Fig. 7).

Vascularity with arterial blood flow is generally present in choroidal melanomas and is a major differential feature in the echographic criteria. The detection of spontaneous vascularity is difficult in lesions under 2.5 mm in thickness because of the limitations upon the examiner in resolving subtle movements in such a relatively small space. An increase in thickness with the appearance of spontaneous vascularity usually indicates a more aggressive nature of the tumor, with conversion from a choroidal nevus to a melanoma. This characteristic is also useful in determining the response of a melanoma to radiation treatment by either plaque therapy or proton beam irradiation. The disappearance of vascularity on echography in

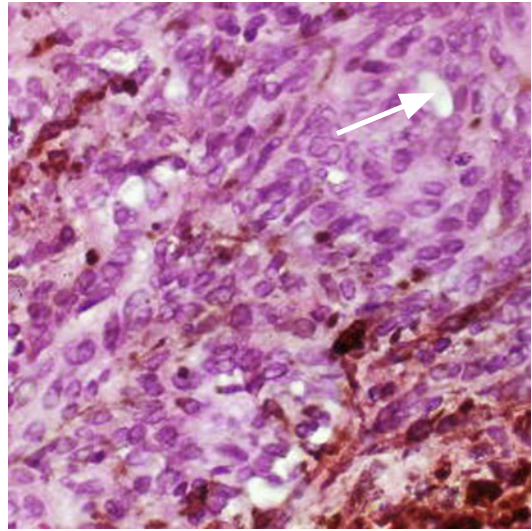

FIG. 4 Path slide of vessel in a melanoma (arrow)

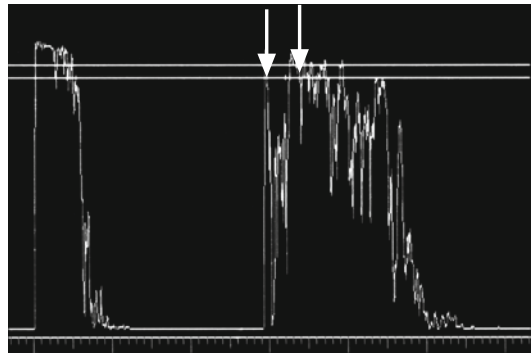

FIG. 5 A-scan reflectivity of choroidal melanoma of 50 % (first arrow) surface of melanoma and (second arrow) on sclera

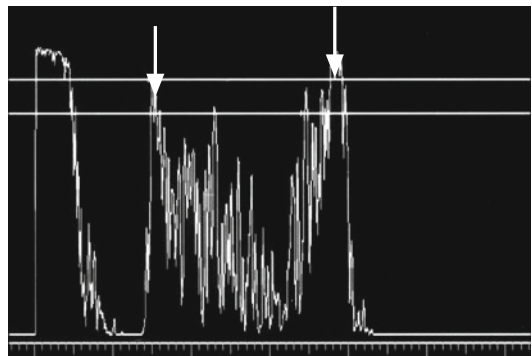

FIG. 6 A-scan of irregular choroidal melanoma reflectivity (first arrow) surface of melanoma and (second arrow) on sclera

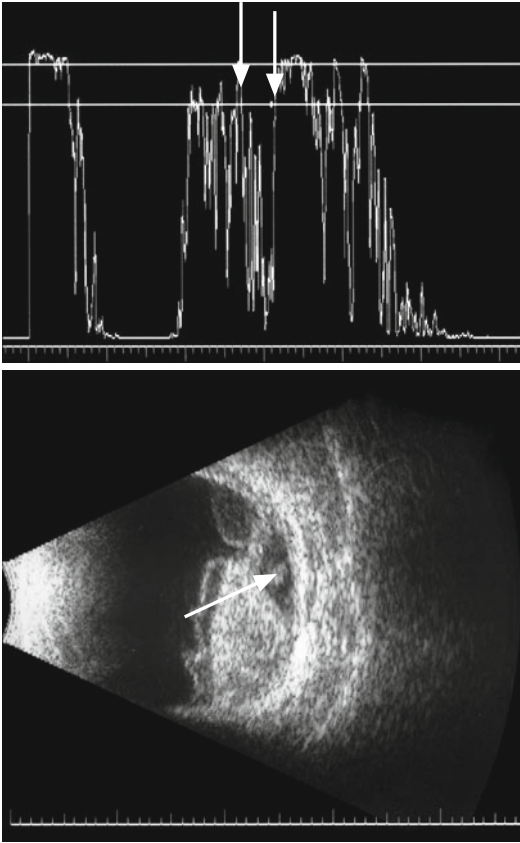

FIG. 7 *Top*: A-scan of ciliary body melanoma with cavitary changes (*vertical arrows*). *Bottom*: B-scan cavity (*arrow*)

conjunction with a change to more irregular internal reflectivity is evidence that there has been response to therapy. The rapid flickering movements of the spikes on A-scan have their counterpart in the dancing pixels on the B-scan. The resolution of vascularity is directly dependent on the sensitivity of the A- and B-scan unit. It is difficult or even impossible to evaluate in vector A-scans and some B-scans. The examiner should first look for spontaneous vascularity on B-scan by increasing the size of the image on the screen. During this time, the tumor is centered in the middle of the display and the probe is held steady while the examiner moves forward to carefully study it. These movements can also be seen on the A-scan as rapid vertical movements independent from microsaccadic eye movements. They should be graded in intensity on a scale of 1–4.

The presence of all of these characteristics (low-to-medium reflectivity, spontaneous vascularity, and mushroom shape) results in the diagnostic accuracy of 99.7 % for choroidal melanoma. Such capability approaches histology and is exceptional among the various disciplines of imaging technology. The advantages of such sensitivity and specificity are invaluable in clinical practice, as illustrated in the following case study.



# Case Study 144

## Choroidal Melanoma Treated with Radioactive Plaque

WP is a 52-year-old man who complained of a shadow in his right eye for several months. He went initially to an optometrist, who could not improve his vision with refraction and documented a depression on automated perimetry in his temporal field of vision. Ophthalmoscopy revealed a darkly pigmented nasal tumor. The patient was referred for echography.

Ultrasound demonstrated a solid, low-reflective, and regular lesion with marked spontaneous vascularity that measured 6.53 mm in thickness (Fig. 1). B-scan revealed a mushroom-shaped tumor that measured 11.9 by 12.1 mm in basal dimensions. Subretinal fluid extending inferiorly was noted (Fig. 2). The patient was evaluated systemically with liver function tests, a chest x-ray, and a thorough skin examination. No evidence of metastatic disease was found. Therapeutic options were discussed with the patient, and he elected to have a radioactive iodine  $^{131}$  plaque applied to the tumor.

He was seen for follow-up echography in 6 months, and the tumor volume was slightly reduced from the pretreatment measurements. However, on A-scan, the internal reflectivity was higher and more irregular than before radiation (Fig. 3). Only slight spontaneous vascularity was noted. On B-scan, an echolucent area was noted in subtenon's space corresponding to the location of the plaque (Fig. 4).

It is not uncommon after radiation treatment for melanomas to be the same size or larger than before

treatment. This usually does not indicate growth, but is probably due to necrosis and edema caused by the radiation damage to the malignant cells.

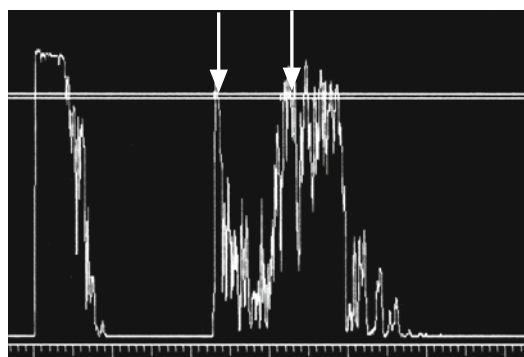

FIG. 1 A-scan of typical choroidal melanoma (*vertical arrows*)

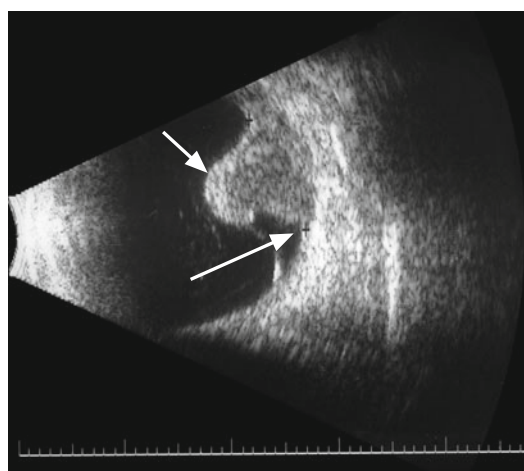

FIG. 2 B-scan of melanoma (*small arrow*). Subretinal fluid (*large arrow*)

This chapter contains video segments that can be found by accessing the following link: <http://www.springerimages.com/videos/978-1-4614-7081-6>.

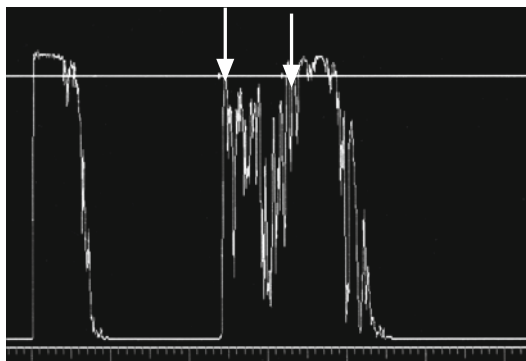

FIG. 3 A-scan of postradiation changes in choroidal melanoma (*vertical arrows*)

Such changes may persist for up to 6 months. After this time, there is generally some reduction in the volume of the tumor, but it rarely disappears completely. The patient should be reassured that persistence of a lesion is not evidence of failure of the treatment to destroy the tumor, but is simply a scar that has little chance of growing.

The echographic criteria that support the diagnosis of choroidal melanoma are equally valuable in eliminating this malignant tumor from the other differential considerations of fundus lesions.

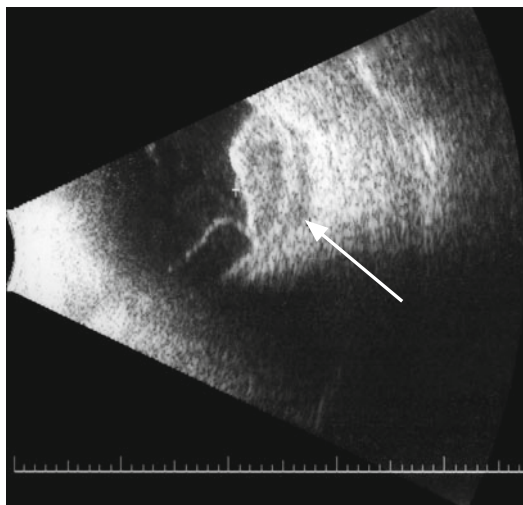

FIG. 4 B-scan of subtenon's echolucency postradiation treatment of choroidal melanoma (*arrow*)

Internal reflectivity that is higher than 60 % of the initial spike height is inconsistent with the diagnosis of melanoma. Occasionally an interface within the tumor resulting from an area of cavitation or necrosis may result in a spike or two that is at this 60 % level, but the average spike height will remain below this threshold.



# Case Study 145

## Pseudomelanoma

TD is a 52-year-old man who was seen for a routine eye exam by his optometrist and found to have a lightly pigmented fundus lesion near the nasal equator of his left eye. It was assumed to be a melanoma, and the patient was so informed. He was referred to a retinal specialist for the initiation of therapy. The retinologist agreed that it was most likely a choroidal melanoma, but before treatment was begun, a fluorescein angiogram was performed and the man was sent for echographic examination.

Ultrasound was performed, and A-scan demonstrated medium-to-high internal reflectivity with mild irregularity (Fig. 1). Spontaneous vascularity was not detected. The differential diagnosis was most consistent with a choroidal hemangioma, but a metastatic tumor could not be ruled out. Melanoma was considered to be unlikely. The retinologist proceeded on the assumption it was a melanoma in spite of the echographic findings and scheduled the patient for radioactive plaque therapy but first performed a fine needle biopsy of the lesion. The initial pathology report was suspicious for melanoma, so the plaque placement proceeded. The final cytology report ruled out melanoma, but a specific tissue diagnosis could not be given. Echography was repeated and showed no change in the volume of the lesion. The patient was followed over several years with serial ultrasound exams, and no change in size or internal reflectivity characteristics was noted.

Many suspected nevi and small melanomas are followed over time without treatment. The conversion of choroidal nevi to malignant melanomas is

projected to be relatively rare [53]. About 7 % of individuals are estimated to harbor nevi, and with an incidence in the USA of about 3,000 new cases a year, the conversion rate would be about 1/8,000 to 1/9,000. However, some clinicians argue that most melanomas arise *de novo* and do not originate from preexisting nevi. It is reasonable to obtain fundus photos and baseline echography for a nevus documented for the first time by the examiner in a given patient. This is especially true if it meets one or more of the criteria for suspicious nevi as outlined by Shields et al. [54].

These criteria include subretinal fluid, orange pigment, thickness greater than 2 mm, symptoms of a shadow or surface in the patient's field of vision, and proximity to the optic nerve. The probability of growth by a suspicious choroidal lesion (under 2 mm in thickness) is about 4 % if none of these risk factors are present. There is a 34 % chance if one risk factor is present and 63 % chance if three

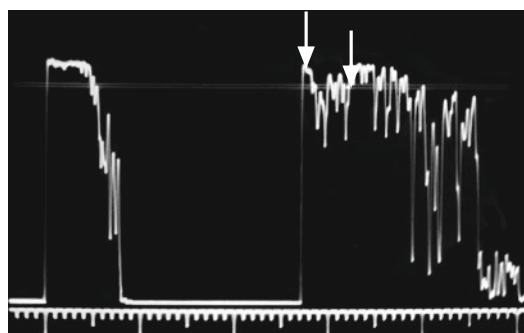

FIG. 1 A-scan of pseudomelanoma (vertical arrows)

or more are present. COMS found that about 31 % of the entire group of small ocular melanomas had grown to medium or large size after 5 years.

Besides its value in following suspected nevi over time for an increase in thickness, A-scan is particularly useful for characterizing changes in the internal structure of a specific lesion. A change in

the height and regularity of the A-scan reflectivity pattern typical for a nevus to one more consistent with a melanoma is very suggestive of the transition to a more aggressive type of tumor. The patient should be informed of this change and given the option to continue following the lesion or the choice of different treatment modalities.

# Case Study 146

## Conversion of Nevus to Melanoma

BP is a 56-year-old woman who was incidentally noted to have a pigmented temporal choroidal lesion in her right eye on a routine examination by her ophthalmologist. It was moderately pigmented and estimated to be just over 2 mm in thickness and about 5 mm in basal diameter. Baseline echography was performed and documented a lesion measuring 1.55 mm in thickness by 5.2 mm by 5.8 mm in basal dimensions. It was medium-to-high reflective on A-scan with slight irregularity of the echo spikes (Fig. 1). These findings were felt to be consistent with a nevus, and the patient was instructed to return in 6 months for follow-up. The lesion appeared unchanged clinically at that time.

Echography was repeated and demonstrated a mild increase in overall volume of the lesion to 1.98 mm by 5.5 mm by 5.8 mm. However, internal reflectivity on A-scan was now more medium reflective than noted on the initial examination (Fig. 2). This change in reflectivity was suspicious for an increase in cellular infiltration of the choroid consistent with conversion from a nevus to a melanoma. The situation was discussed with the patient, and she elected to return in 3 months for repeat echography. That examination revealed a further small increase in tumor volume and the appearance of spontaneous vascularity. She elected to undergo radioactive plaque treatment after a systemic workup, including liver function tests, chest x-ray, and dermatologic survey, found no evidence of metastases.

Benign nevi can grow over time, and a slight increase in thickness alone would not necessarily be a reason to initiate therapy. However, the value

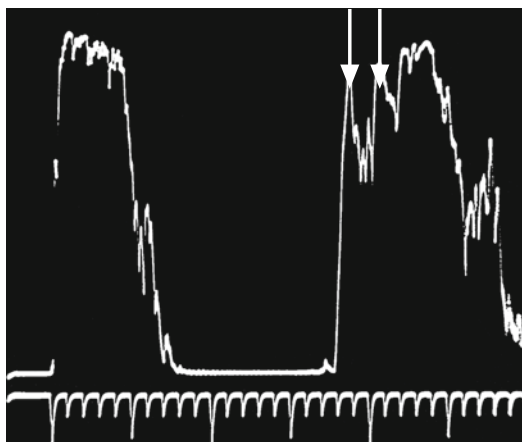

FIG. 1 A-scan of large nevus (vertical arrows)

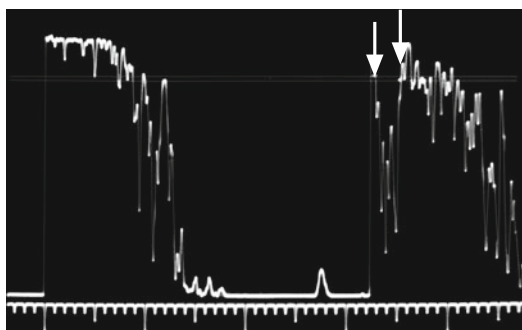

FIG. 2 A-scan of the nevus with lower reflectivity over time (vertical arrows)

of A-scan is to demonstrate changes in internal reflectivity suggestive of a change in the mitotic activity of the cells.

# Case Study 147

## Nevus Transforming to Melanoma

DF is a 56-year-old man who complained of slight visual distortion in his right eye on presentation to his optometrist. Examination showed visual acuity of 20/20-2 in that eye and 20/20 in his left eye. The anterior segment examination was normal, but fundus examination showed a lightly pigmented submacular lesion. Fluorescein angiography was ordered, and the lesion demonstrated initial hypofluorescence with delayed spotty leakage and staining. Echography was performed and displayed a high-reflective lesion measuring 1.11 mm in thickness and just under 5 mm in basal diameter. The patient was seen a year later with no change in symptoms or echographic findings.

He presented a year from that examination with complaints of further distortion and reduction of vision in the right eye. Clinical examination showed a reduction in vision to 20/60-2 with distortion of the central lines on Amsler grid testing. Fundus examination was not definitive for an increase in size of the lesion, but there was some question of subretinal fluid overlying the growth. The patient was told that his visual symptoms were possibly due to “leakage of fluid” from the growth.

Echography was performed and demonstrated an increase in thickness to 2.5 mm and basal dimensions of 6.1 mm. A-scan now showed medium and slightly irregular internal reflectivity (Fig. 1). It was

concluded the lesion was transforming from a nevus to a melanoma. The options were presented to the patient with further observation of an enlarging melanoma or radioactive plaque treatment with loss of his central vision. After a negative systemic workup, he elected to proceed with radiation treatment.

Melanomas will sometimes invade the sclera without significant anterior growth over time. The incidence of scleral infiltration is higher in larger tumors. Shammass and Blodi reported a 12.6 % incidence in tumors with basal diameters less than 10 mm and 32.3 % in lesions with diameters greater than 10 mm [55]. Rarely, a relatively small lesion with borderline thickness of around 2 mm is actually a malignant melanoma growing posteriorly with extrascleral extension. There is no way to detect such posterior growth other than by imaging studies. Echography is the most sensitive and least expensive of these diagnostic techniques, although it cannot reliably detect microscopic invasion of the sclera. However, Ossoinig feels that a “ragged” posterior tumor spike is suggestive of scleral invasion (Fig. 2). An echolucency in the retroscleral space on B-scan and low reflectivity on A-scan are suggestive of posterior extension. Ultrasound can be more sensitive than CT or MRI in detecting this occurrence.

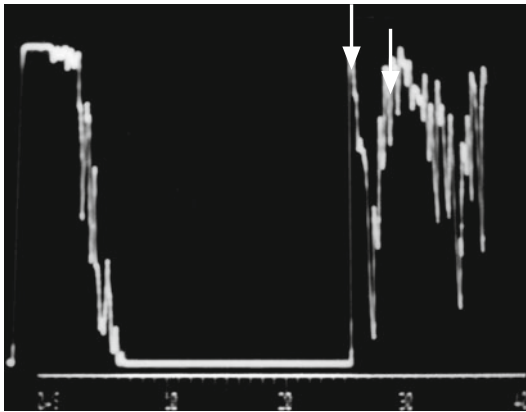

FIG. 1 A-scan of nevus (*vertical arrows*) enlarging with lower internal reflectivity

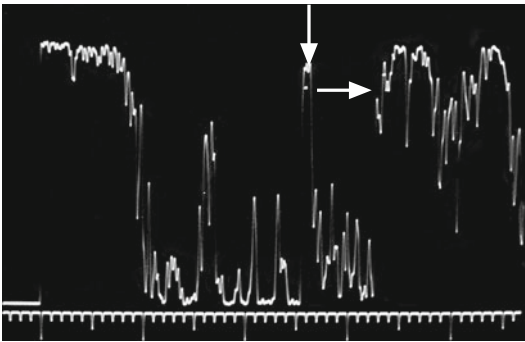

FIG. 2 A-scan of choroidal melanoma (*vertical arrow*) with scleral irregularity suggestive of tumor invasion (*horizontal arrow*)

# Case Study 148

## Choroidal Melanoma with Extrascleral Extension

ON is a 73-year-old man who was noted to have a lightly pigmented choroidal lesion in the right eye on a routine examination by his ophthalmologist. Fundus photographs were taken, and the patient was instructed to return in a year. He came back almost 2 years later with no new symptoms. Fundus examination and photographs were consistent with no change in the choroidal lesion, and he was told to return in another year. The patient was in another state on vacation several months later and was advised to see his son's ophthalmologist when he complained about some loss of vision in the opposite eye. Examination revealed a branch vein occlusion in the left eye with mild macular edema and visual acuity of 20/50. The right eye had visual acuity of 20/30, and the original choroidal lesion was noted. Because the previous records were not available, echography was performed.

B-scan demonstrated an elevated choroidal lesion with basal dimensions of 5.3 mm by 6.1 mm. There was an echolucency in subtenon's space directly posterior to the growth (Fig. 1). A-scan revealed a thickness of 5.27 mm and medium, regular internal reflectivity. Moderate spontaneous vascularity was detected. These findings were very suspicious for a malignant melanoma with extraocular extension. The patient was referred for enucleation with possible exenteration that was to be determined by the presence or absence of an intact subtenon's capsule

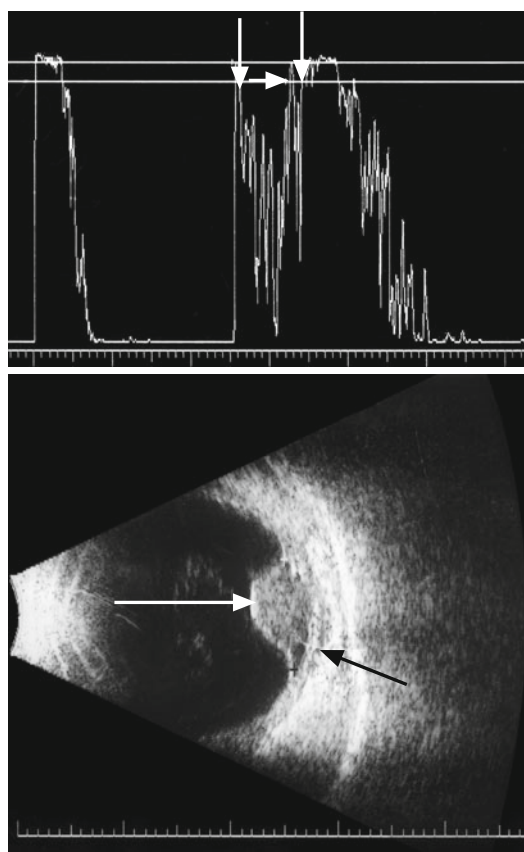

FIG. 1 *Top*: A-scan of choroidal melanoma (*first vertical arrow*) with extrascleral extension (between *horizontal* and *second vertical arrows*). *Bottom*: B-scan of extrascleral extension (*small arrow*)

This chapter contains video segments that can be found by accessing the following link: <http://www.springerimages.com/videos/978-1-4614-7081-6>.

at the time of surgery. A tumor with extension through the sclera but encapsulated by an intact subtenon's capsule was identified. It was elected to only enucleate and not exenterate the orbit. The patient showed no evidence of recurrence after 2 years of follow-up.

Choroidal melanomas rarely cause vitreous hemorrhage. Figures 2 and 3 demonstrate a case where a melanoma has broken through Bruch's membrane causing such a hemorrhage. This was most consistent with a melanoma because of the regular internal structure with medium height demonstrated on A-scan. However, a subretinal hemorrhage can simulate the A-scan appearance of a melanoma. It is important in such cases to carefully evaluate the initial spike of the lesion on A-scan. It will have a "shaky" appearance in a nonsolid lesion such as a subretinal hemorrhage but will not show this vertical jiggle in a solid lesion such as a melanoma. The ultrasound should be repeated in a few weeks. Subretinal hemorrhage should decrease over time, and the A-scan pattern becomes more irregular. Rarely choroidal melanomas can be a cause of subretinal hemorrhage.

Choroidal melanoma will rarely invade the optic nerve, as reported in 0.6–3.7 % of cases. Shields states, "most uveal melanomas have little tendency to invade the optic disc. Even tumors that are adjacent to the disc tend to stop abruptly at the optic disc margins." He adds that some melanomas with a diffuse growth pattern have a tendency to grow into the substance of the nerve and can be confused with papilledema. Such tumors have an extremely poor prognosis [56]. This frequency of nerve

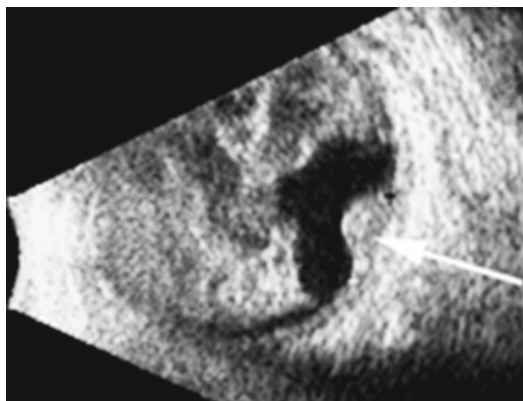

FIG. 2 B-scan of vitreous hemorrhage overlying a choroidal melanoma (*arrow*)

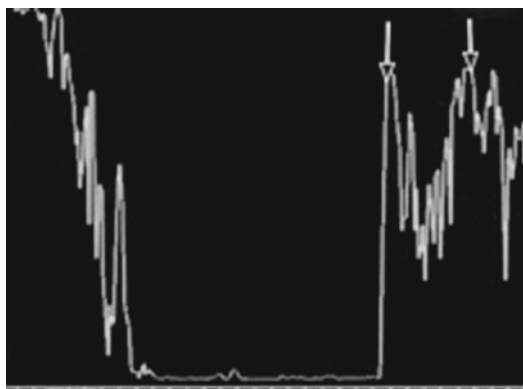

FIG. 3 A-scan of malignant melanoma (*arrows*) with vitreous hemorrhage (blips in vitreous cavity)

invasion is in contrast to retinoblastoma, in which an incidence of 29 % is reported [57].



# Case Study 149

## Choroidal Melanoma with Optic Nerve Invasion

NA is a 67-year-old woman who noted a drop in the vision in her right eye but delayed seeking medical attention for several months. She was finally seen by an ophthalmologist who documented vision in that eye of 20/70-2 and 20/30 in the left eye. A 2+ afferent pupil defect was noted. Fundus examination showed a darkly pigmented lesion adjacent superiorly to the optic nerve. Echography was performed and revealed a low-to-medium reflective tumor measuring 4.2 mm in thickness and 13.8 mm in basal diameter (Fig. 1). The optic nerve was measured by A-scan to be 2.66 mm, which is within normal limits.

Because of the poor visual acuity and the presence of an afferent defect, the patient was referred for an MRI scan of the optic nerve. It demonstrated slight nonspecific enhancement after the administration of a contrast agent. The patient chose to have the eye enucleated as opposed to exenteration. Every effort was made to obtain a long segment of the retrobulbar optic nerve. The pathological report showed that the surgical margin at the distal end of the optic nerve segment was clear and only the anterior part was invaded by melanoma cells.

Choroidal melanomas will uncommonly present as a diffuse process and not a solid tumor. This is reported to occur in 4–5 % of cases and has a metastatic risk of 24 % at 5 years. According to Shields et al., the risk of metastasis is higher in a lesion with a large basal diameter and poorly defined margins [58]. Such lesions are misdiagnosed about half of the time.

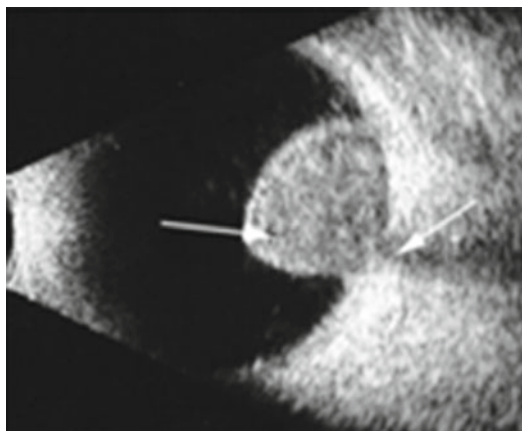

FIG. 1 B-scan of choroidal melanoma (*arrow*) and overlying optic nerve (*second arrow*)

# Case Study 150

## Diffuse Choroidal Melanoma

TY is a 25-year-old man who was noted on routine examination to have a dark choroidal lesion with poorly defined margins. Echography revealed low-reflective choroidal thickening in the area of the lesion on A-scan and an irregular surface on B-scan (Fig. 1). The differential diagnosis included an infiltrative process either by inflammatory or neoplastic cells. A systemic workup for malignancy was negative. He returned for follow-up in 3 months, and the lesion had increased in size. Because of the high probability of diffuse melanoma, the eye was enucleated and pathology confirmed the diagnosis of epithelioid melanoma.

The low-to-medium and regular internal reflectivity of melanomas as imaged by the A-scan is the result of a dense, homogenous cell population with

relatively few tissue interfaces to reflect the sound waves. On the other hand, choroidal nevi have a less dense population of melanocytes that are loosely interspersed within the normal choroid. This results in multiple interfaces from which the sound beam is reflected resulting in higher reflectivity than is seen in melanomas on the A-scan (Fig. 2).

Another pigmented choroidal tumor with high internal reflectivity on A-scan is the melanocytoma (Fig. 3). This lesion is generally dome-shaped on B-scan, but a case of a “mushrooming” melanocytoma has been reported [59]. These lesions most often originate from pigmented cells within the optic disc, although they can occur anywhere in the uveal tract. They generally are heavily pigmented, with a jet-black appearance with a feathered edge that extends into the adjacent retina. Their clinical appearance allows an accurate diagnosis in most cases. Their malignant potential is very low,

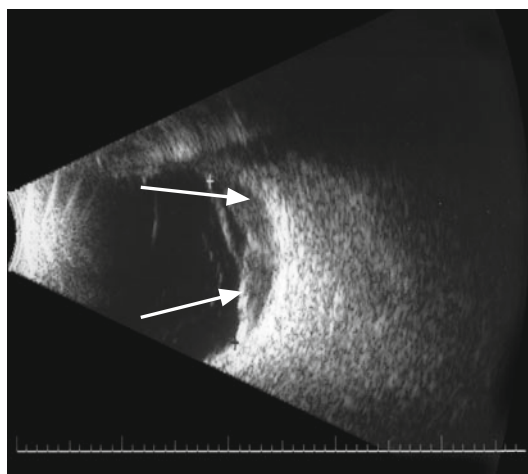

FIG. 1 B-scan of bumpy choroidal melanoma (arrows)

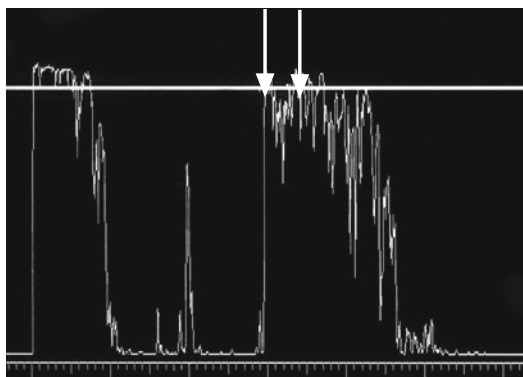

FIG. 2 A-scan of choroidal nevus (arrows)

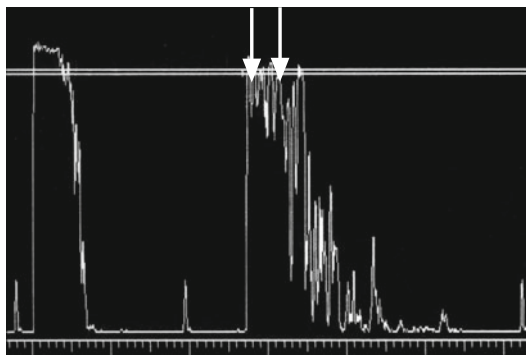

FIG. 3 A-scan of melanocytoma (arrows)

but there have been reports of transformation to a melanoma. They do not replace the choroid with a dense homogenous population of cells as the case with melanomas but infiltrate the choroidal tissue in a less compact distribution.

An analogous situation on the cellular level occurs as metastatic tumors invade the choroid. These lesions invade the uveal tract in a sporadic pattern with areas of dense tumor cells and “fingers” of partial choroidal infiltration by the malignant cells. A-scan performed on these tumors will be irregular, with low spikes corresponding to the more homogenous areas of malignant infiltration and higher spikes corresponding to the more heterogeneous areas (Fig. 4). The lower reflective and regular areas can be confused with a choroidal melanoma if only that part of the lesion is imaged. The entire tumor must be scanned with particular attention to more irregular portions. The overall echographic picture of metastatic tumors usually

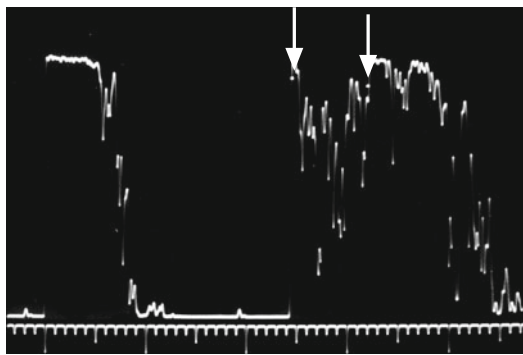

FIG. 4 A-scan of metastatic tumor to the choroid (arrows)

includes irregular internal reflectivity with high and low echo spikes on A-scan.

An important differential point is the rarity of echographically detectable spontaneous vascularity in metastatic tumors. These lesions are relatively flat compared to choroidal melanomas, which causes difficulty in visualizing the rapidly moving vertical spikes on A-scan. In addition, these tumors often lack the larger arterioles that are seen in melanomas. The examiner must carefully analyze the ultrasound screen for the rapid flickering movements visible on standardized A-scan and many B-scan units. It is helpful to enlarge the image with the zoom control and to look at the screen at a distance of a few inches. The degree of vascularity can be graded on a scale of 1–4+. The higher degrees of spontaneous movement are generally seen in larger melanomas. Their absence in a choroidal tumor over 3 mm in thickness should bring the diagnosis of melanoma into question.

# Case Study 151

## Metastasis to Choroid

HA is a 57-year-old woman with a history of breast cancer 5 years prior to her presentation. The tumor was first detected as a small nodule and was resected via a lumpectomy. She received a short course of chemotherapy and no radiation. She had been followed with annual exams by her oncologist, and no evidence of recurrence or systemic spread of the tumor was noted.

She saw her ophthalmologist complaining of some distortion in vision in the right eye for the previous 3 weeks. His examination documented vision 20/30-2 OD and 20/20 OS. A paramacular yellow-orange lesion was noted, and she was referred for echography. B-scan revealed a dome-shaped high-reflective lesion near the macula. A-scan demonstrated a thickness of 2.17 mm and medium-to-high reflectivity (Fig. 1). Spontaneous vascularity was not observed. The differential diagnosis first included metastatic tumor, but a subretinal disciform lesion could not be ruled out. Fluorescein angiography did not demonstrate choroidal new vessels. Her primary ophthalmologist informed the patient that there was a possibility that she had a metastatic breast lesion in her eye. Echography was repeated in a month, and no change in the size or internal structure of the lesion was noted. This fact was more consistent with a neoplasm than subretinal blood.

Since her initial diagnosis of breast cancer, the patient had been actively participating in healthy lifestyle choices, including good nutrition with an emphasis on antioxidants, exercise, and stress reduction. She was involved in the American Cancer Society and ran a support group for cancer survivors. She had a very difficult time accepting the diagnosis of metastatic disease. She sought

other opinions nationally and was seen by several prominent ocular oncologists.

She finally underwent a fine needle biopsy of the ocular lesion that substantiated the diagnosis of metastatic breast cancer. A systemic workup had failed to reveal any other lesions, so she underwent chemotherapy and focal radiation treatment to the

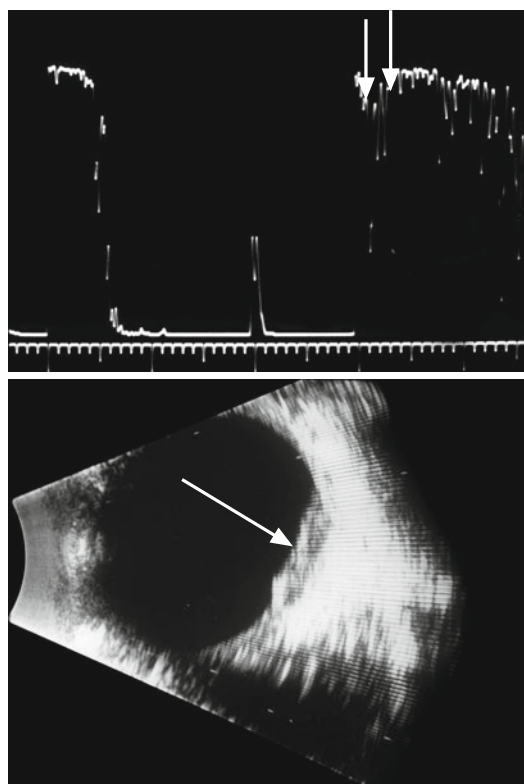

FIG. 1 Top: A-scan of choroidal metastatic tumor (arrows). Bottom: B-scan of tumor (arrow)

choroidal lesion with a partial loss of central vision. There was no evidence of recurrent metastatic lesions to the eye or elsewhere over a 2-year follow-up.

Metastatic lesions to the globe and orbit commonly occur in systemically ill cancer patients with a known primary tumor that has already metastasized elsewhere in the body. They are often undetected in this location because such patients are usually preoccupied with the cancer treatment and its side effects and do not seek ophthalmologic care unless there are significant problems with vision. They frequently die from the cancer before the ocular metastasis is diagnosed. Several studies of autopsy series of patients who succumbed to metastatic cancer of various types found a 4–8 % incidence of metastatic lesions in the eye and orbit [60]. Most of these had been undiagnosed while the patients were alive. It was concluded that metastatic tumors to the globe and orbit are the most common malignancies that invade these structures. The rich vascular supply of the choroid predisposes it to invasion by metastatic cells. According to Madhavi and Finger [61], this tissue has a metastatic efficiency index that is the highest for any site in the body that has been investigated.

According to Shields et al., the most common metastatic tumors to the choroid are breast carcinomas in women [62]. These lesions are bilateral in about 33 % of cases and tend to be multifocal. They are relatively flat on the average, measuring about 2 mm. The next most common cancers that invade the eye are from the lung and are more often found in men. These tumors not infrequently present in the eye before the primary in the lung is diagnosed. Other less common primary cancers that metastasize to the eye are from the gastrointestinal tract, kidney, thyroid gland, and skin. Shields found no primary site in 51 % of the cases in his series.

The diagnostic accuracy of metastatic tumors to the choroid by echography is less than that of malignant melanoma. This is mainly due to the relative lack of thickness when these lesions are first detected because internal structure cannot be adequately analyzed in a lesion in the range of 2 mm or less. Usually only a differential diagnosis can be given by the echographer, with a specificity of about 80 %. In fact, some metastatic tumors will behave like melanomas by aggressively invading the choroid with a densely homogenous cell population. Such lesions can be misdiagnosed on A-scan. Examples include metastatic lung carcinomas, testicular carcinomas, and carcinoid tumors.

# Case Study 152

## Metastasis to Choroid

TS is a 56-year-old man with a long history of smoking. His medical history was positive for mild hypertension and borderline cholesterol. He presented to his optometrist with complaints of a shadow in the nasal field of vision in his right eye. His visual acuity measured 20/20 in both eyes, and the external segment examination was normal. Fundus examination found a cream-colored, dome-shaped lesion near the temporal equator. He was referred for fluorescein angiography, which revealed an area of choroidal hypofluorescence in the area of the lesion with adjacent pinpoint hyperfluorescence.

The patient was referred for echography, and a solid lesion measuring 5.6 mm in thickness by 9.83 mm by 7.6 mm in basal dimensions was detected. A-scan revealed medium and regular internal reflectivity without evidence of spontaneous vascularity (Fig. 1). The differential diagnosis first included choroidal melanoma. His primary care physician performed a systemic evaluation, and a chest x-ray detected a suspicious nodule in the apex of the left upper lobe of the lung. Bronchoscopy was performed, and biopsy of an apical lesion was determined to be poorly differentiated lung carcinoma. He was treated with a lobectomy of the left upper lobe and followed up by his ophthalmologist several months later. A second choroidal lesion was detected in the right eye superonasally. This strongly supported the diagnosis of metastatic lung carcinoma in spite of the initial echographic findings.

The most common entities in the differential diagnosis of metastatic choroidal tumors are

subretinal disciform lesions and choroidal hemangiomas. Fluorescein angiography is essential in the diagnosis of active subretinal neovascularization (Fig. 2) but is less secure in burned-out disciform

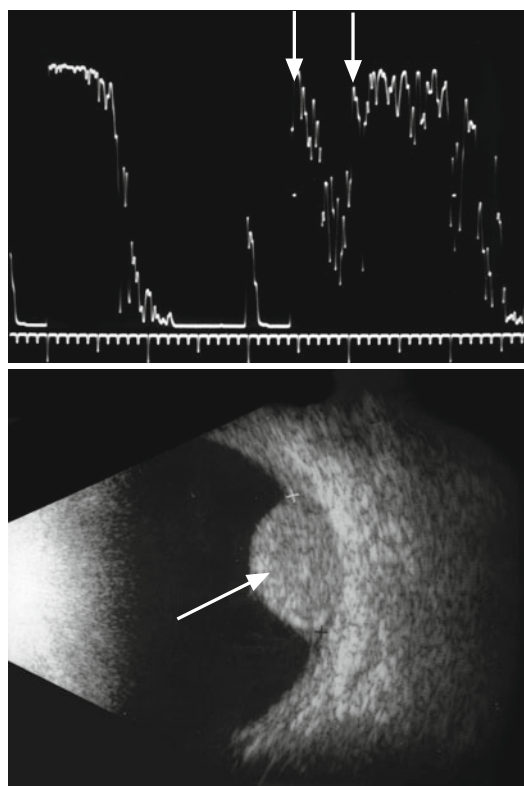

FIG. 1 *Top*: A-scan of metastatic tumor to the choroid (arrows) simulating a choroidal melanoma. *Bottom*: B-scan of the tumor (arrow)



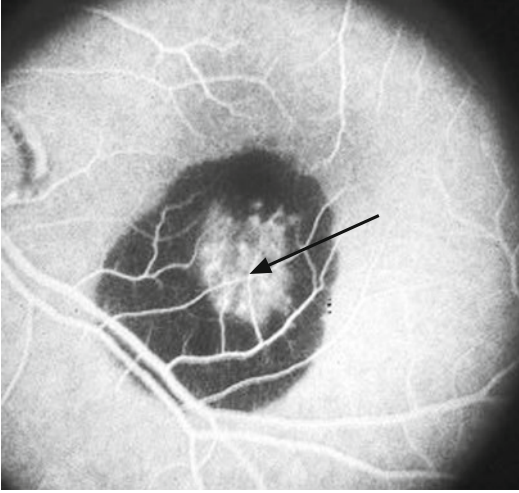

FIG. 2 Fluorescein angiogram of a subretinal disciform lesion (*arrow*)

lesions with gliotic scarring. Echography in such lesions usually demonstrates one or more medium-to-high spikes probably reflected from a scarred Bruch's membrane, and this irregularity of internal structure cannot be distinguished from metastatic tumor. It is important to repeat the ultrasound in a few weeks. Generally, recent subretinal hemorrhage will organize as the blood reabsorbs, and the thickness of the lesion will decrease. A malignant process will tend to increase in dimension over time.



# Case Study 153

## Subretinal Hemorrhage

WA is a 72-year-old man who presented with the complaint of a rapid decrease in vision of his left eye. Examination found visual acuity of 20/30-2 OD and 20/80+1 OS. Fundus examination of the right eye showed only mild macular pigmentary changes. The left macula was seen to have a bulging dark lesion with adjacent subretinal hemorrhage. A neoplasm could not be ruled out. Fluorescein angiography showed mostly hypofluorescence throughout the macular area.

B-scan revealed a dome-shaped lesion with moderate spontaneous internal vascularity. A-scan demonstrated thickness of 4.9 mm and regular internal reflectivity (Fig. 1). The pattern was suspicious for subretinal hemorrhage, but a malignant lesion could not be ruled out. The patient was asked to return for repeat ultrasound in 3 weeks. On the return visit, A-scan measured the thickness at 1.50 mm with a high internal spike (Fig. 2). This was interpreted as a resolving subretinal hemorrhage with formation of a disciform scar.

Disciform lesions are easier to diagnose when they are submacular than when they are more peripheral. Age-related macular degeneration is the most frequent cause of irreversible visual loss in the elderly. Statistically it is much more likely that a macular lesion in this age group is due to subretinal neovascularization than to a metastatic lesion or melanoma. However, peripheral disciform lesions

are much less common than the submacular process, which makes the distinction less certain in this location. Fluorescein angiography is helpful if

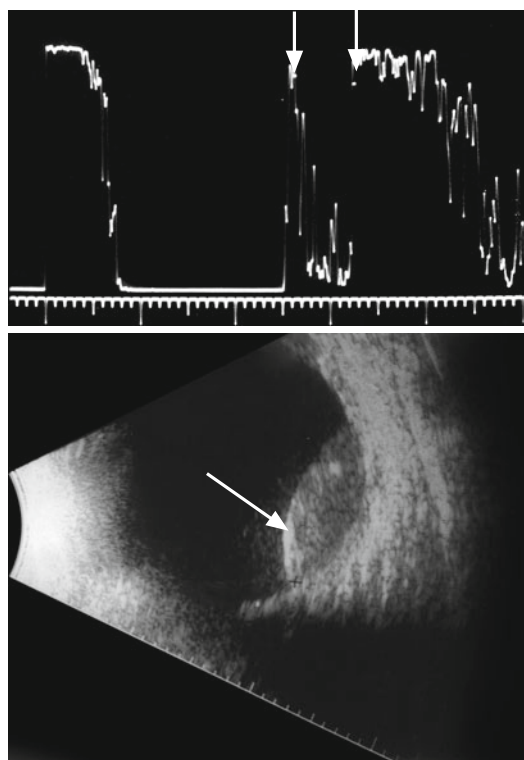

FIG. 1 Top: A-scan of acute subretinal hemorrhage (arrows). Bottom: B-scan of the process (arrow)

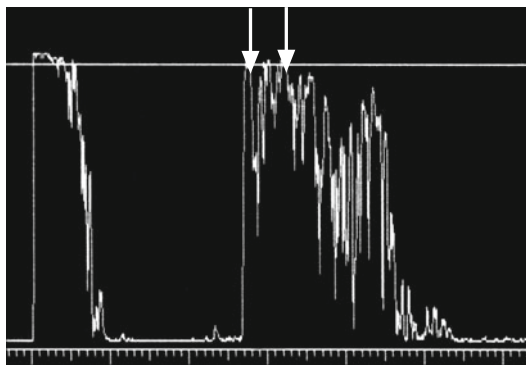

FIG. 2 A-scan of resolving subretinal neovascularization (arrows)

active subretinal neovascularization with leakage of vessels is present.

The echographic findings can be equivocal, which necessitates follow-up ultrasound in a few weeks to see if the lesion is increasing or decreasing in size. A subretinal hemorrhage will generally partially resolve with a reduction in thickness. A-scan will often concurrently demonstrate increased irregularity of the internal structure. If such changes do not occur, then a tumor should be suspected.

# Case Study 154

## Subretinal Disciform Scar

SG is a 78-year-old woman who had a history of mild dry macular degeneration bilaterally. Her medical history included a history of breast cancer 8 years prior to presentation that had been in remission after a mastectomy, radiation therapy, and a course of chemotherapy. She was seen for a routine annual examination by her ophthalmologist, who noted a raised grayish lesion in the right temporal fundus near the equator. She had no subjective symptoms due to this process, but the clinician referred her for echography to rule out a neoplasm.

A-scan revealed a 3.1-mm lesion near the temporal equator with moderately irregular internal reflectivity, including a high internal spike (Fig. 1). The differential included an eccentric subretinal disciform lesion, metastatic tumor to the choroid, and a choroidal hemangioma.

The patient was reevaluated by her primary care physician with a systemic workup, including a bone scan that did not show evidence of metastatic tumor. She was scheduled for repeat ophthalmic examination and echography 2 months after the initial exam. Clinical evaluation showed no apparent change in the lesion and ultrasound measured the same thickness and demonstrated no change in internal reflectivity. She was scheduled for another follow-up exam 3 months later, and again no change in thickness or reflectivity was noted. The dormancy of this lesion was most consistent with a gliotic subretinal disciform scar, and it was planned to follow her on a biannual basis.

The other major differential considerations in the evaluation of possible choroidal metastatic disease

include hemangiomas and atypical melanomas. Choroidal hemangiomas have a microscopic structure that is honeycomb-like with multiple blood-filled cystic spaces (Fig. 2). As the sound beam travels through this tissue, it is reflected by the septa between the blood-containing cavities. If the cystic spaces were larger, the reflectivity of the A-scan spikes would become lower as the sound wave was propagated through the homogenous blood. This does occur in orbital cavernous hemangiomas. However, the spaces in hemangiomas of the choroid are small enough relative to the sound beam that there is not enough time for the reflectivity to become very low before it strikes another septum and results in a high-reflective spike. Therefore, the A-scan characteristics of a choroidal hemangioma are relatively high spikes with a regular structure (Fig. 3).

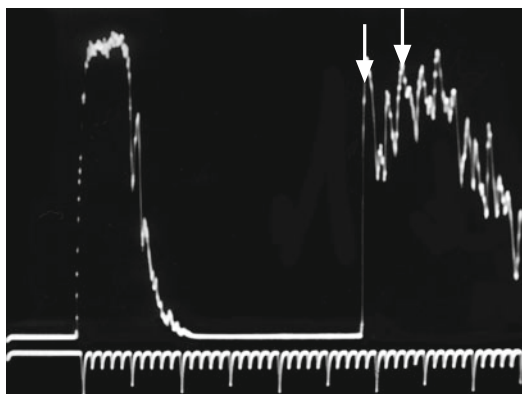

FIG. 1 A-scan of an eccentric disciform lesion (arrows)



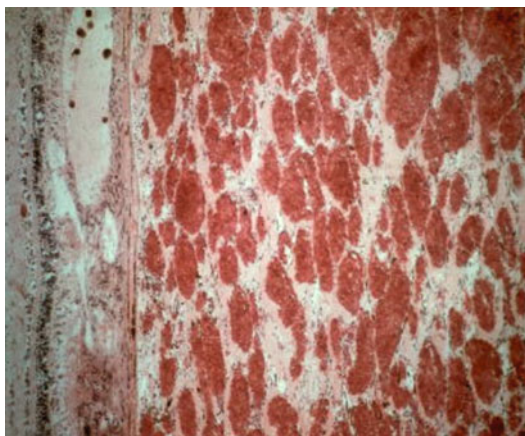

FIG. 2 Microscopic anatomy of a choroidal hemangioma

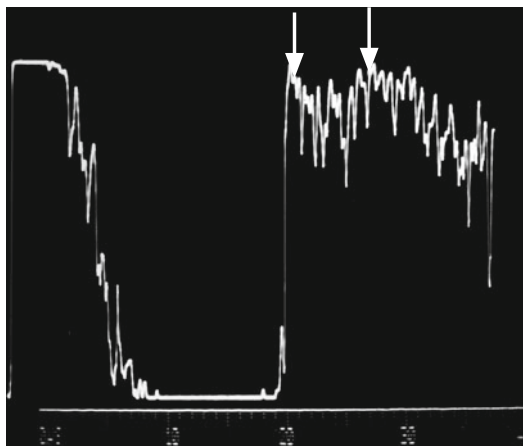

FIG. 3 A-scan of a choroidal hemangioma (*arrows*)

# Case Study 155

## Choroidal Hemangioma

TA is a 52-year-old man who complained of some visual distortion in his right field of vision for several weeks. He was seen by an ophthalmologist who documented visual acuity of 20/30-2 OD and 20/20 OS. Ophthalmoscopic examination found a yellow-orange elevated lesion just below the macula. Fluorescein angiography was performed and demonstrated mottled leakage of dye within the lesion that increased over several minutes. These findings were consistent with a choroidal hemangioma, but an amelanotic melanoma or metastatic tumor could not be eliminated completely.

B-scan showed a dome-shaped highly reflective lesion (Fig. 1). A-scan demonstrated high, regular internal reflectivity (Fig. 2) that was very consistent with a choroidal hemangioma. The patient was referred for photodynamic therapy (PDT) by a retina specialist with a good response and resolution of the visual distortion.

Occasionally, a hemangioma will show an atypical pattern of internal reflectivity. This makes the distinction from a metastatic lesion much more difficult.

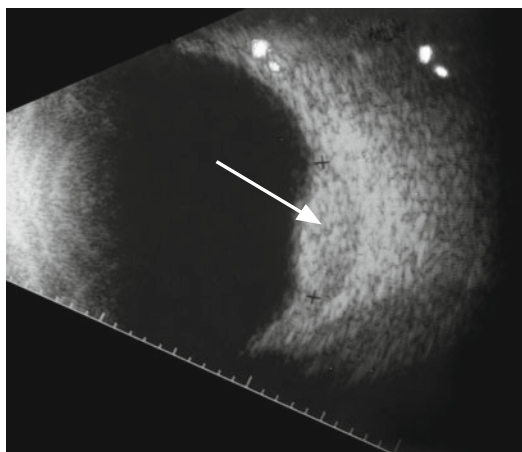

FIG. 1 B-scan of a choroidal hemangioma (arrow)

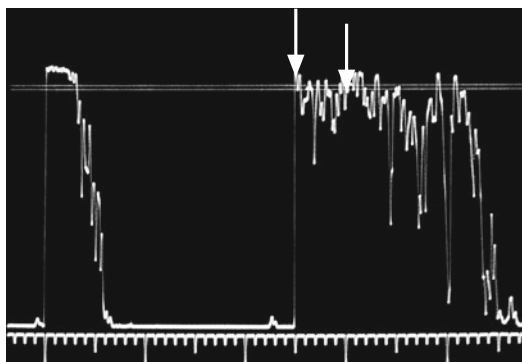

FIG. 2 A-scan of a choroidal hemangioma (arrows)

# Case Study 156

## Carcinoid Tumor

AA is a 45-year-old man with a history of flushing of his skin and diarrhea complained of distortion of vision in his left eye. Examination showed an orange-tinted tumor just temporal to the macula. Echography showed a dome-shaped lesion on B-scan, and A-scan showed low-to-medium internal reflectivity with some irregularity and mild spontaneous vascularity (Fig. 1). It was suspicious for a melanoma, but the irregularity was atypical. Systemic workup included a chest CT scan which found a mass in the left lower lobe of the lung. A 24-h urine test for metabolites of serotonin was performed and was positive for 5-HIAA. The diagnosis of a carcinoid tumor of the lung with choroidal metastasis was made. This lesion is relatively rare cause of choroidal metastasis. Patients with metastatic carcinoid have a relatively long survival rate compared to other metastatic malignancies [63].

Systemic non-Hodgkin's lymphoma can rarely present as an intraocular tumor. It may invade the choroid as a solitary orange mass or as diffuse choroidal thickening.

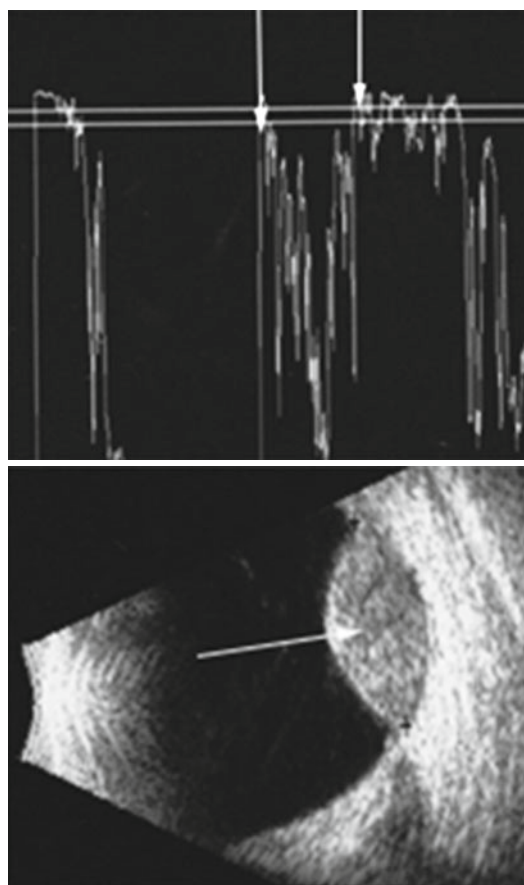

FIG. 1 Top: A-scan of carcinoid tumor (arrows). Bottom: B-scan of tumor (arrow)

# Case Study 157

## Ocular Lymphoma

KE is a 62-year-old man who presented to his ophthalmologist with the complaint of decreased vision in his right eye over several weeks. He had a history of systemic lymphoma that had been treated 18 months previously, resulting in remission. Examination found the visual acuity in his right eye to be 20/100 and his left eye 20/30. The slit-lamp examination was unremarkable, but evaluation of the fundus demonstrated a yellow-orange diffuse thickening of the posterior pole.

Echography revealed choroidal thickening (Figs. 1 and 2). He was diagnosed as having posterior scleritis and started on high-dose oral prednisone. His vision improved and the echographic

findings showed resolution of the thickening. However, the symptoms and signs of infiltration of the posterior pole recurred in a few weeks, and he was found to have infiltration of the liver and spleen on CT scan. A lumbar puncture was performed and was negative for malignant cells. He died shortly after, and autopsy demonstrated non-Hodgkin's lymphoma.

Inflammatory infiltrates, such as in posterior scleritis, can simulate amelanotic neoplastic lesions. The sclera becomes thickened with edema of adjacent tissue, such as the choroid and subtenon's space. This condition is usually quite painful, but in cases with lesser degrees of pain, the lesion can be confused with a tumor.

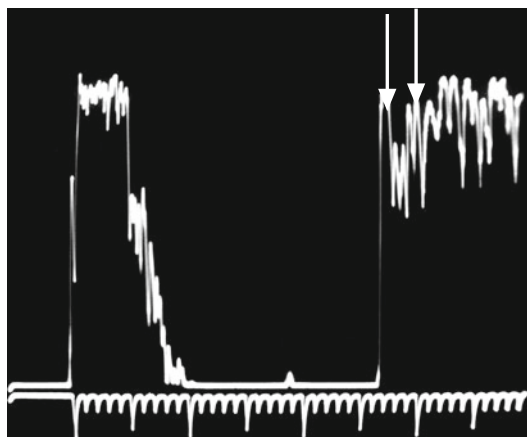

FIG. 1 A-scan of lymphoma of the choroid (arrows)

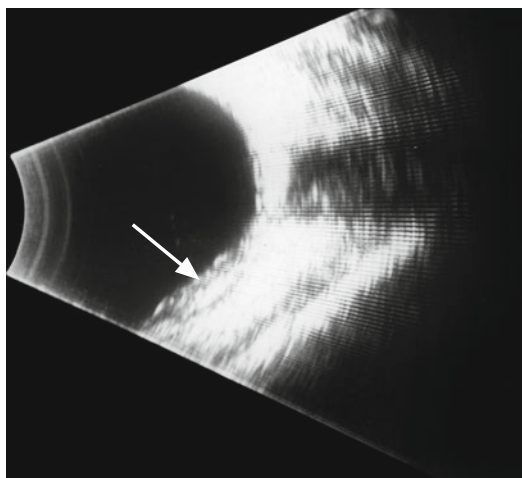

FIG. 2 B-scan of choroidal thickening (arrow)



# Case Study 158

## Posterior Scleritis

DF is a 26-year-old man who complained of mild aching behind his left eye and some blurring for several weeks. He presented to an optometrist who documented vision of 20/20 OD and 20/30+2 OS. Slit-lamp examination revealed mild injection of the conjunctiva of the right eye and a clear anterior chamber without flare or cells. Fundus examination revealed a creamy yellow lesion temporal to the macula. Echography demonstrated a dome-shaped lesion on B-scan with low-to-medium irregular reflectivity on A-scan with some high-reflective scleral thickening (Figs. 1 and 2). The differential diagnosis included an inflammatory choroidal edema secondary to posterior scleritis. He was treated with topical steroids and systemic nonsteroidal anti-inflammatory medication with resolution of his symptoms and the fundus lesion over 2 weeks.

Some fundus lesions contain calcium, and echography is quite sensitive in detecting calcification. Choroidal osteoma or osseous choristoma is a choroidal tumor with dense bone formation. A series of cases were originally published by Don Gass et al. in 1978 [64]. A case study appeared with a pathological description in 1981 by Williams and colleagues [65]. They report a patient who was examined with a choroidal tumor that was suspicious for a malignant melanoma. A P32 (radioactive phosphorous) test was performed with uptake of the radioactive nucleotide consistent with melanoma. The eye was enucleated, and microscopy demonstrated a heavily ossified tumor consistent with a choroidal osteoma. A number of case reports

describing this entity have since been published. It generally is found in women in the 20–40 age group and is unilateral in about 75 % of cases. It may result in reduction of visual acuity if the macula is

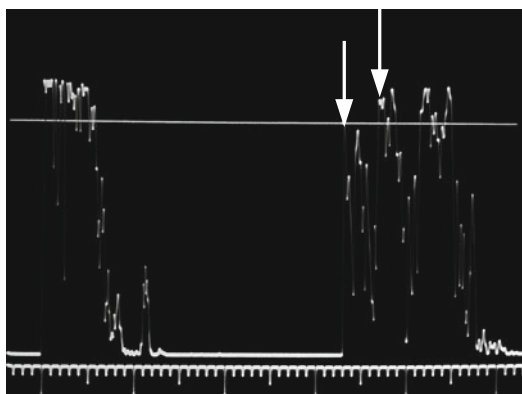

FIG. 1 A-scan of nodular postscleritis (arrows)

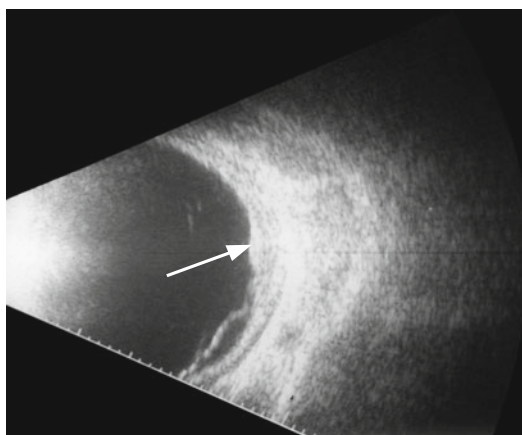

FIG. 2 B-scan of the same area (arrow)

involved. It has no malignant potential but can be associated with subretinal neovascularization that can be a cause of visual loss and is amenable to laser treatment.

Plain film radiography and CT scan can detect the bone in this tumor. Echography is a highly accurate, readily accessible, and cost-effective method to evaluate this lesion. The extremely high reflectivity is most evident when the gain is reduced

to display the lesion in comparison to the adjacent normal choroid. It appears in a flat plaque-like configuration, as opposed to the lumpier, irregular appearance of optic disc drusen. Choroidal osteomas tend to markedly shadow the sclera and orbital tissue posterior to the lesion. Dystrophic calcification is not as thick and is located superotemporally versus the more central location of choroidal osteoma.

# Case Study 159

## Choroidal Osteoma

TD is a 28-year-old woman who presented to her ophthalmologist with the complaint of distortion of the vision in her left eye over several months. Examination found visual acuity in the right eye of 20/20 and in the left of 20/50. Fundus examination demonstrated a reddish-orange lesion just above the macula with sharply defined borders. Fluorescein angiography revealed diffuse leakage from the tumor and an area of subretinal neovascularization at the temporal border.

Echography was performed, and a very high-reflective lesion was demonstrated on both B- and A-scans (Fig. 1). The thickness was difficult to determine because of the high spike on A-scan that shadowed out the sclera and made exact measurements impossible. Basal dimensions were 5.2 mm by 6.1 mm on B-scan. These findings in conjunction with the clinical appearance were highly consistent with a choroidal osteoma. The patient was referred to a retinal specialist for the application of photocoagulation to the neovascularization.

Choroidal melanomas rarely contain calcium. This usually appears on B-scan as one or two focal calcium deposits (Fig. 2). It is easily missed on A-scan because of its localization to a small area of the tumor. The rest of the lesion will meet the A-scan criteria of low-to-medium and regular internal reflectivity.

A relatively common cause of calcium deposits in the eye is calcified drusen of the optic disc that are easily detectable by ultrasound. They are reported to occur in 0.34–3.7 % of the general population. They are bilateral in up to 75 % of cases, and there is a family history in approximately 3–4 % [66]. Large drusen can compress optic nerve fibers with resultant visual field defects. They are

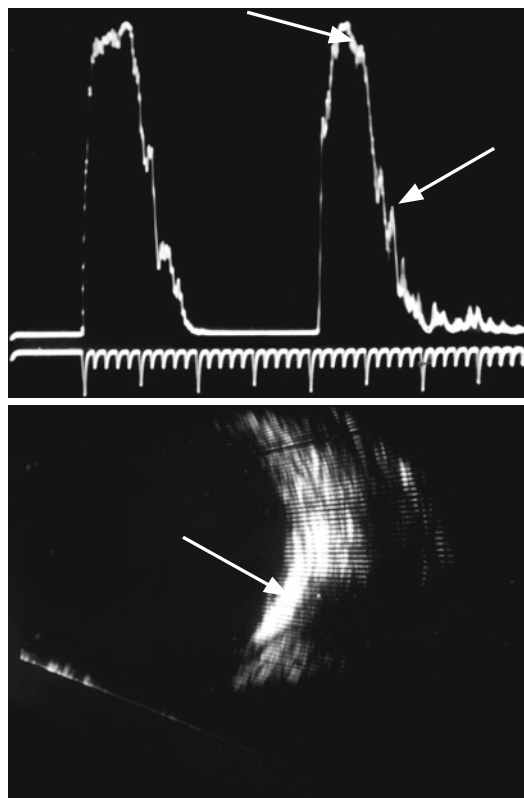

FIG. 1 *Top*: A-scan of a choroidal osteoma (first arrow) and orbital shadowing (second arrow). *Bottom*: B-scan of the lesion (arrow)

often mistaken for papilledema when buried beneath the surface of the nerve. It is important to recognize these lesions as the cause of apparent optic disc swelling to avoid an extensive and costly neurological workup. B-scan is more sensitive than A-scan in their detection. The probe is placed

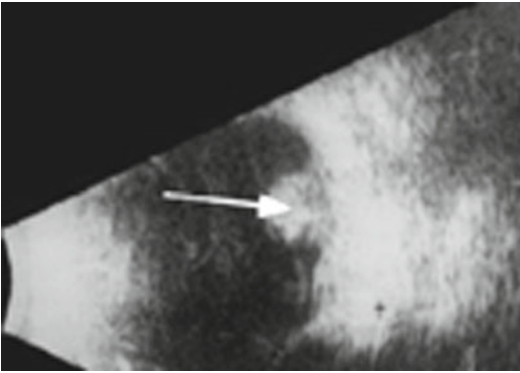

FIG. 2 Calcium deposit in a choroidal melanoma (*arrow*)

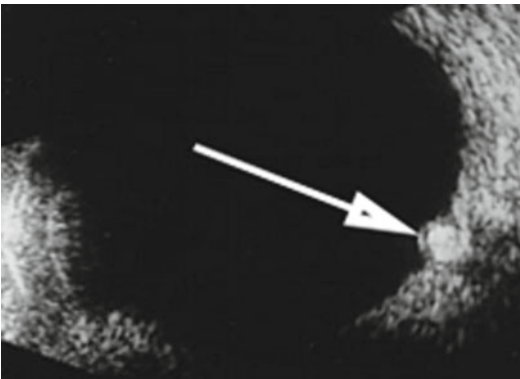

FIG. 3 Calcified optic disc drusen (*arrow*)

temporally on the globe with the white dot superiorly (transverse view) and angled anteriorly or posteriorly until the optic nerve shadow is displayed. The tip of the optic nerve is imaged and the gain is decreased. Any bright reflections are carefully analyzed (Fig. 3).

To insure that this reflection is not an artifact, the nerve is reexamined in either a horizontal view, with the probe perpendicular to the temporal limbus and the white dot nasally, or a longitudinal view, with the probe on the superotemporal globe and the white dot directed downward towards the optic nerve (Fig. 4). The high reflectivity should also be visible in this view, and its

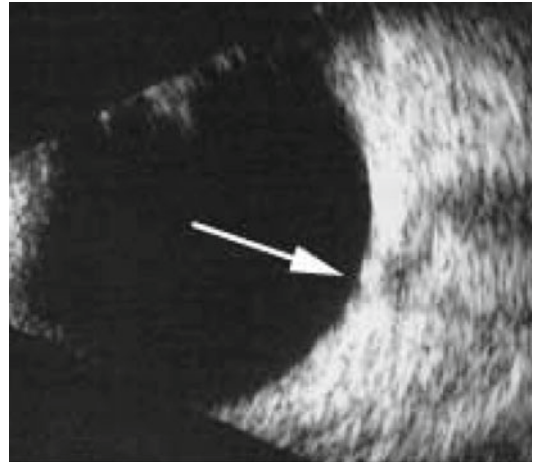

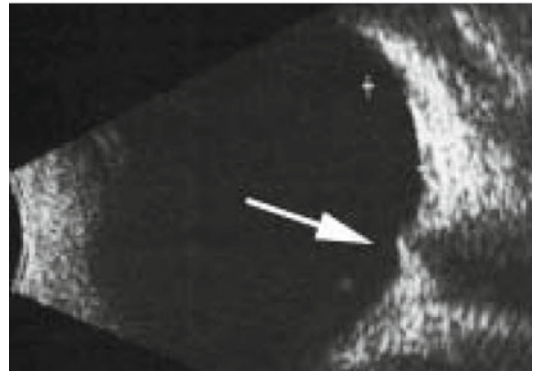

FIG. 4 *Top*: false impression of optic disc drusen obtained in a transverse view (*arrow*). *Bottom*: drusen not seen when the probe was angled in another direction (*arrow*)

absence is evidence against the presence of drusen.

A common scenario in many communities is the presentation of a teenage girl to her primary care doctor with the complaint of increasing headaches. She is referred to an eye doctor who notes blurred optic nerve heads and orders an MRI scan, not uncommonly followed by a neurological consultation and a spinal tap. A timely demonstration of calcified drusen by echography would obviate and otherwise extensive and costly workup.

# Case Study 160

## Optic Nerve Drusen

BC is a 13-year-old girl who saw an optometrist with the complaint of headaches and difficulty in seeing the board in school. She was found to be slightly myopic, but he noted swelling of the optic nerves on examination (Fig. 1) and referred her for an MRI scan and scheduled a neurology consultation.

The MRI scan was reported to be normal, as was the neurological examination. The neurologist made a presumptive diagnosis of pseudotumor cerebri and performed a spinal tap, which showed a slightly elevated opening pressure. She was begun on oral Diamox but discontinued it after a week due to the side effects. Another carbonic anhydrase inhibitor was tried with the same result. She was then given Lasix without improvement of her headaches and no change in the optic nerve elevation. She was finally seen by a neuro-ophthalmologist who requested an ultrasound.

Echography revealed small calcified drusen in the right optic disc and medium drusen in the left (Fig. 2). The optic nerve diameters in both orbits were normal with OD measuring 2.6 mm and OS 2.7 mm without evidence of increased optic nerve sheath fluid. The Lasix was stopped and she was told to follow up in a year.

Other calcified lesions include dystrophic calcification of the choroid. This is generally an idiopathic and harmless deposition of calcium usually found in the temporal fundus near the equator. The other eye should be carefully examined with the B-scan in the corresponding area of the fundus as this process is often bilateral. Rarely such calcium deposition is the result of parathyroid dysfunction, chronic renal failure, or vitamin D intoxication with the so-called malignant calcification with widespread deposition of calcium in ocular and distant body tissues.

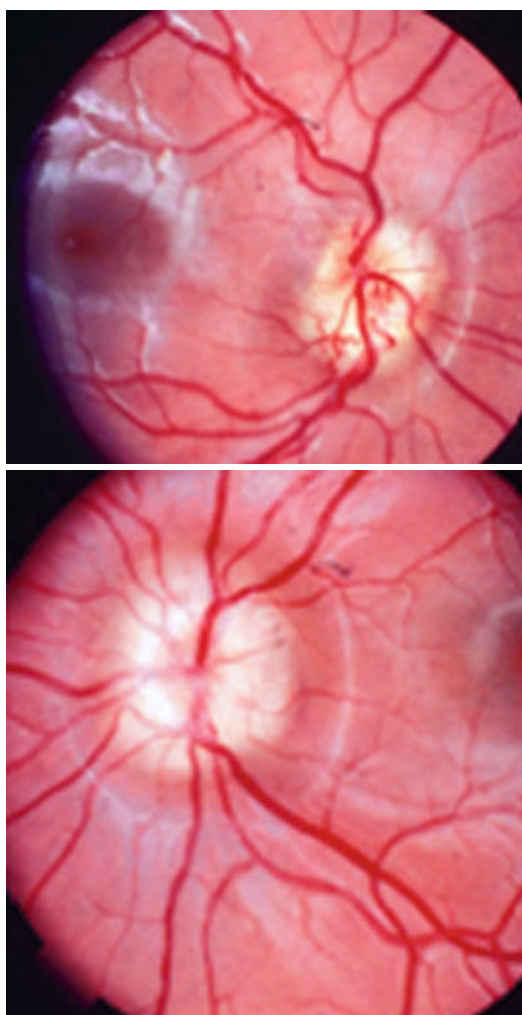

FIG. 1 Elevated optic nerve heads. *Top*: right optic disc. *Bottom*: left optic disc

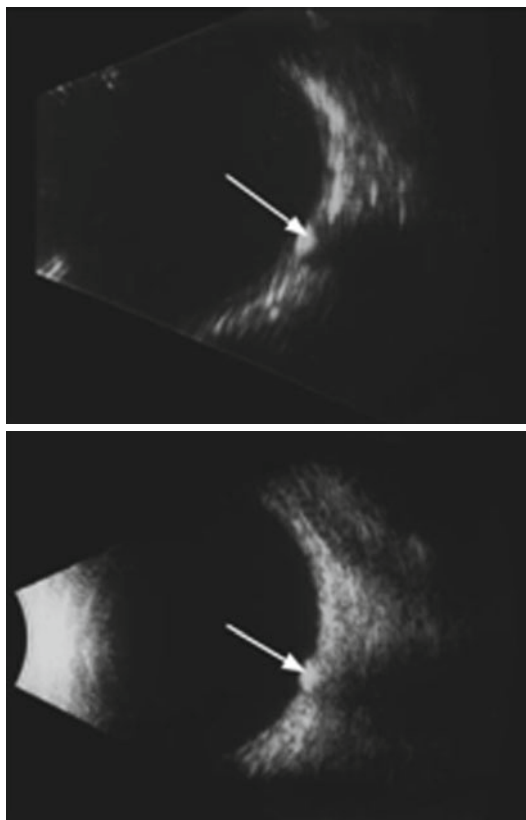

FIG. 2 *Top*: B-scans of right optic disc drusen (*arrow*).  
*Bottom*: B-scan of left optic disc drusen

# Part VI

## Lumps and Bumps

Echography is extremely valuable in the evaluation of lumps and bumps in and around the eye. It is the most valuable of the various imaging techniques in the evaluation of intraocular lesions. The approach to intraocular tumors has changed dramatically in the last 25 years. Prior to that time, eyes were often enucleated because of the suspicion of intraocular melanoma. Ferry published a major intraocular tumor pathology study from the Armed Forces Institute of Pathology (AFIP) in the 1960s and found that 20 % of eyes enucleated with the diagnosis of malignant melanoma harbored other mostly nonmalignant lesions. This study was criticized because it was performed before indirect ophthalmoscopy and fluorescein angiography were widely used in the evaluation of intraocular tumors. Ferry repeated the study in the 1970s when these modalities were part of routine practice, and the same 20 % misdiagnosis rate was found [49].

The list of lesions misdiagnosed as choroidal melanomas with their incidence in the pathology series includes:

Choroidal nevi	20 %
Retinal pigment epithelial hypertrophy	10 %
Metastatic tumor	8 %
Subretinal hemorrhage	7 %
Disciform scar	7 %
Choroidal detachment	6 %
Retinal detachment	5 %
Choroidal hemangioma	4 %
Retinal hamartoma	3 %
Vortex veins	1 %
Posterior scleritis	1 %
Reactive lymphoid hyperplasia	1 %

This part contains video segments that can be found by accessing the following link: <http://www.springerimages.com/videos/978-1-4614-7081-6>.

Many of these lesions can be readily diagnosed by careful ophthalmoscopy, but this becomes more difficult as a direct function of the opacity of the ocular media. Such obscurations to the passage of the light from the ophthalmoscope are not inhibitory to the sound beam of the echographer. This modality is essential in the accurate characterization of a number of intraocular lesions. The most difficult clinical differentiation is among solid tumors of the fundus, such as metastatic tumors, hemangiomas, and large nevi, even when they are not obscured by media opacification. A-scan allows tissue differentiation that is especially valuable in separating choroidal melanomas from the various mimickers.

Since the second AFIP study, echography has dramatically impacted the accuracy of the evaluation of intraocular tumors. This technique began to be used more extensively in the 1980s, and the rate of specificity for the diagnosis of choroidal melanoma increased significantly. The latest data from the Collaborative Ocular Melanoma Study (COMS) documents a diagnostic accuracy of 99.7 %, although atypical lesions were not included [50]. Standardized echography was the primary ancillary tool used in this study. Ultrasound has become the standard in detecting and diagnosing intraocular tumors. According to Trubo, “the gold standard in evaluating ocular tumors remains ocular ultrasound, including both A- and B-scan ultrasound.” He quotes Timothy Murray who states, “it is clearly better than the best MRI scan, the best CT scan or the best PET scan that we have [51].” This level of reliability approaches that of microscopic tissue sections as studied by the pathologist. Echography is unable to differentiate cell types, but the tissue architecture created by collections of cells has a



direct correlation to the reflectivity patterns on A-scan. This is especially important in an organ, such as the eye, in which biopsy may be hazardous.

Current radiologic techniques, such as magnetic resonance imaging (MRI) and computed tomography (CT), rely mostly on gross morphology and are not able to differentiate tissue at the resolution of ultrasound. Positron emission tomography (PET)/CT technology does its imaging in the biochemical realm. It displays the concentration of radioactively tagged glucose and other molecules as they are metabolized in different tissues. Finger et al. reviewed two cases of intraocular melanoma in which the first evidence of liver metastases was focal hot spots on PET/CT scanning [52]. This finding was noted before liver function tests became abnormal. However, this technology is not widely available and is relatively expensive. The usefulness of PET scans for the characterization of intraocular tumors has not been established.

B-scan echography is similar to MRI and CT scanning as it provides valuable morphologic information about the size and shape of ocular and orbital lesions. Lesions such as ocular melanomas often have an almost pathognomonic mushroom shape on B-scan (Fig. 1). This shape is due to the constriction of the “neck” of the tumor as it erodes and breaks through Bruch’s membrane into the sub-retinal space.

Rarely, a rapidly growing metastatic tumor breaks through Bruch’s membrane. B-scan also allows an overview of the local surround of a lesion. It can demonstrate subretinal fluid and the extent of any retinal detachment (Fig. 2). It provides a picture of tumor proximity to the optic nerve, which is an important prognostic factor (Fig. 3). B-scan is essential in measuring the basal dimensions of a lesion, which enables the calculation of total tumor volume when combined with the very precise thickness measurements attainable by A-scan.

The use of A-scan enables a peek inside the tissue being studied. Histological characteristics are directly correlated to the characteristics of the spikes. The major A-scan criteria for the diagnosis of choroidal melanoma include a solid tumor surface spike, low-to-medium and regular internal reflectivity, and spontaneous vascularity. The internal features of reflectivity are determined by the cellular architecture of the lesion. Melanomas are densely cellular in a relatively homogenous

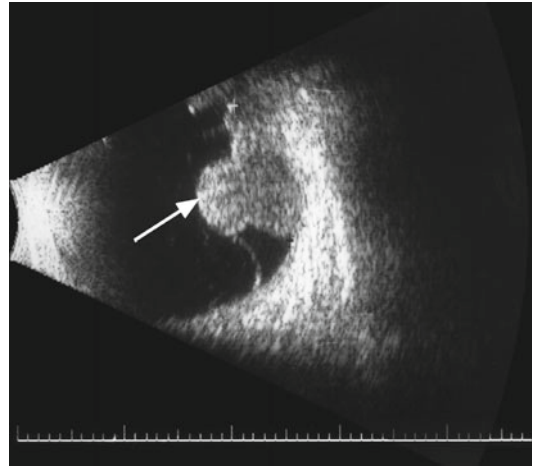

FIG. 1 B-scan of choroidal melanoma with mushrooming shape (arrow)

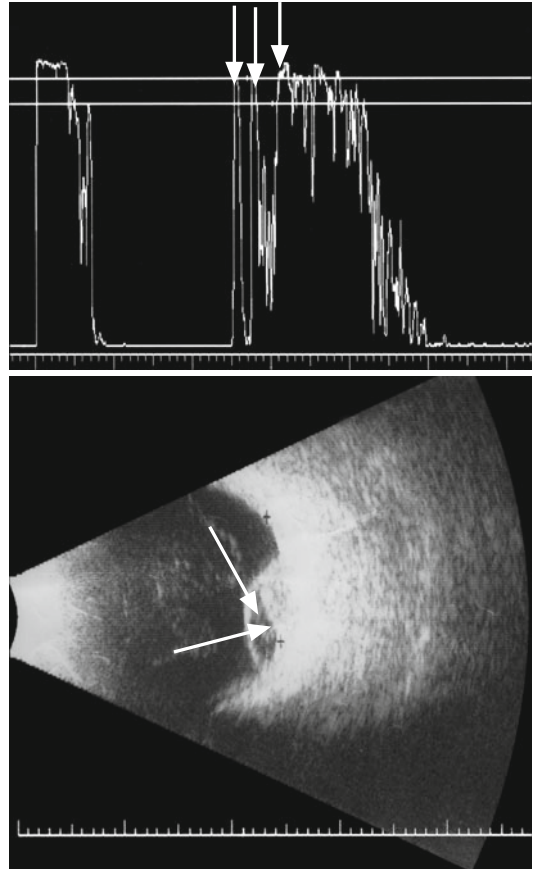

FIG. 2 *Top*: A-scan of subretinal fluid (first two arrows) over choroidal melanoma (second and third arrows). *Bottom*: B-scan of subretinal fluid (vertical arrow) over melanoma (horizontal arrow)

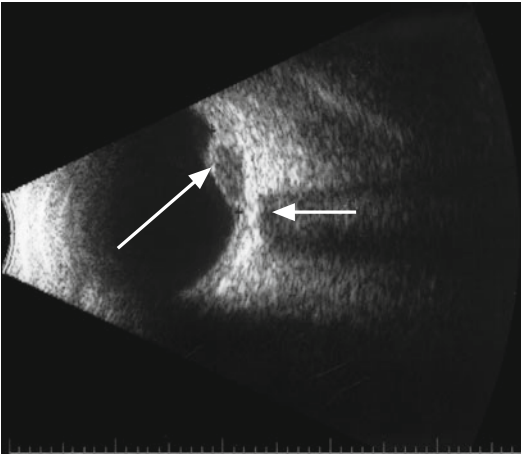

FIG. 3 B-scan of proximity of choroidal melanoma (large arrow) to optic nerve (small arrow)

pattern of distribution. There are some interfaces largely due to the presence of blood vessels, especially arterioles (Fig. 4). This rather uniform structure with few interfaces results in the sound wave traveling through the tissue with relatively minor reflection of sound back to the probe. The average height of the spikes ranges from almost baseline up to about 60 % compared to the lesion surface spike (Fig. 5). The spikes do not vary significantly in vertical extension with rare exceptions (Fig. 6). Ciliary body melanomas tend to be medium reflective with more irregularity of the spikes as compared to more posterior lesions. This is due to the bumpier shape of this area of the uveal tract. Also, some melanomas have necrotic or cystic areas, and this does affect the regularity of the echo signals as the sound beam traverses these regions (Fig. 7).

Vascularity with arterial blood flow is generally present in choroidal melanomas and is a major differential feature in the echographic criteria. The detection of spontaneous vascularity is difficult in lesions under 2.5 mm in thickness because of the limitations upon the examiner in resolving subtle movements in such a relatively small space. An increase in thickness with the appearance of spontaneous vascularity usually indicates a more aggressive nature of the tumor, with conversion from a choroidal nevus to a melanoma. This characteristic is also useful in determining the response of a melanoma to radiation treatment by either plaque therapy or proton beam irradiation. The disappearance of vascularity on echography in

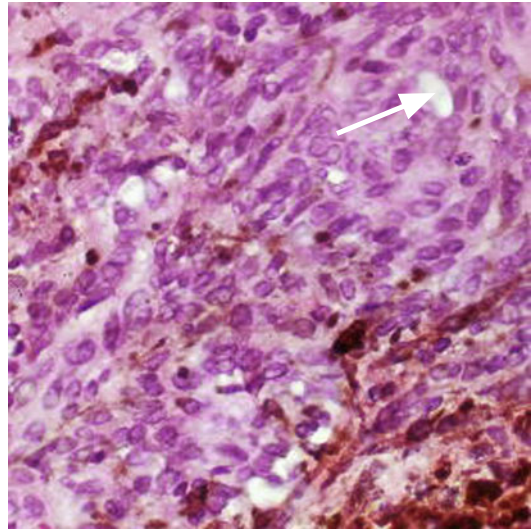

FIG. 4 Path slide of vessel in a melanoma (arrow)

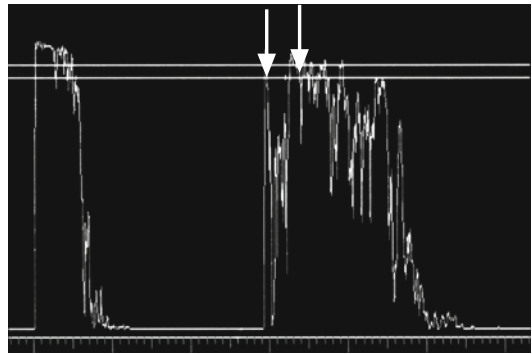

FIG. 5 A-scan reflectivity of choroidal melanoma of 50 % (first arrow) surface of melanoma and (second arrow) on sclera

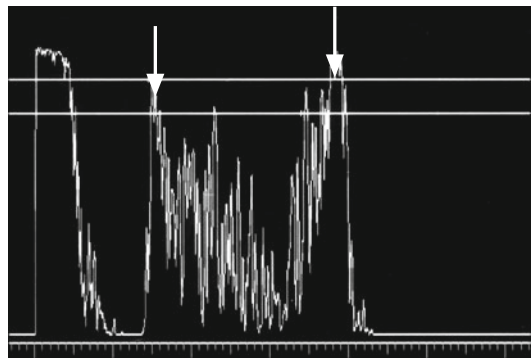

FIG. 6 A-scan of irregular choroidal melanoma reflectivity (first arrow) surface of melanoma and (second arrow) on sclera

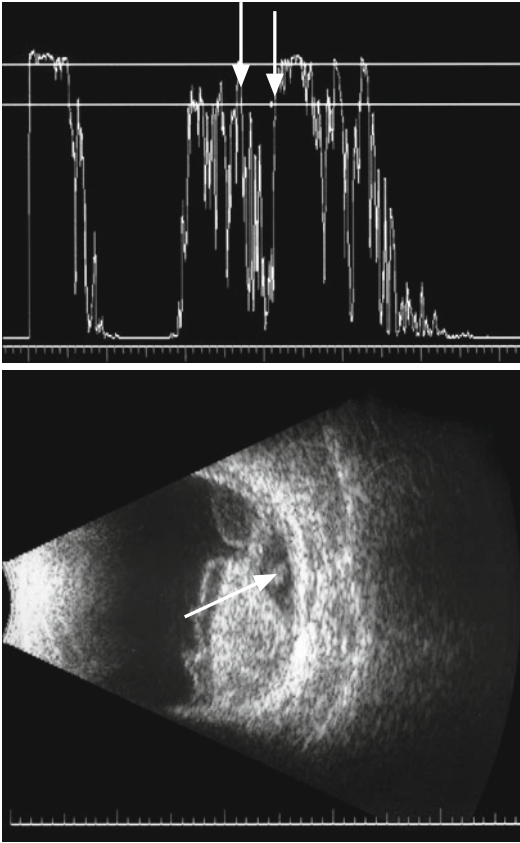

FIG. 7 *Top*: A-scan of ciliary body melanoma with cavitary changes (*vertical arrows*). *Bottom*: B-scan cavity (*arrow*)

conjunction with a change to more irregular internal reflectivity is evidence that there has been response to therapy. The rapid flickering movements of the spikes on A-scan have their counterpart in the dancing pixels on the B-scan. The resolution of vascularity is directly dependent on the sensitivity of the A- and B-scan unit. It is difficult or even impossible to evaluate in vector A-scans and some B-scans. The examiner should first look for spontaneous vascularity on B-scan by increasing the size of the image on the screen. During this time, the tumor is centered in the middle of the display and the probe is held steady while the examiner moves forward to carefully study it. These movements can also be seen on the A-scan as rapid vertical movements independent from microsaccadic eye movements. They should be graded in intensity on a scale of 1–4.

The presence of all of these characteristics (low-to-medium reflectivity, spontaneous vascularity, and mushroom shape) results in the diagnostic accuracy of 99.7 % for choroidal melanoma. Such capability approaches histology and is exceptional among the various disciplines of imaging technology. The advantages of such sensitivity and specificity are invaluable in clinical practice, as illustrated in the following case study.

# Case Study 161

## Idiopathic Choroidal Calcification

MT is a 72-year-old man who saw his optometrist for a routine eye examination. His best corrected visual acuity was 20/25 in both eyes with mild cataract formation. Fundus examination found a partially pigmented lesion in the right fundus superior temporal to the macula. The patient was told he may have a malignant tumor, and he was referred for echography.

B-scan revealed a highly reflective lesion of the choroid in the right superior temporal fundus that measured just over 5 mm in basal dimensions. The left eye was carefully scanned, and a small high-reflective area was found in the superior temporal quadrant (Fig. 1). A-scan showed a high foreign body-type signal. The diagnosis of idiopathic choroidal calcification was made. It was suggested to the referring optometrist that serum calcium be obtained to rule out the remote possibility of a systemic calcium disorder. This was later reported to be normal.

Choroidal and retinal calcification can be a non-specific finding in prephthical or phthical eyes from any cause, including trauma, chronic iritis, or neovascular glaucoma. This process usually occurs in an extensive platelike calcification of most of the choroid or unevenly in one or more areas of the fundus (Fig. 2).

Choroidal melanomas rarely contain calcium. This usually appears on B-scan as one or two focal calcium deposits (Fig. 2 in Chap. 144). It is easily missed on A-scan because of its localization to a small area of the tumor. The majority of the lesion will meet the A-scan criteria of low-to-medium internal reflectivity.

Lesions of the anterior segment usually require an immersion technique with any of the B-scan probes, but the highest resolution is obtained with

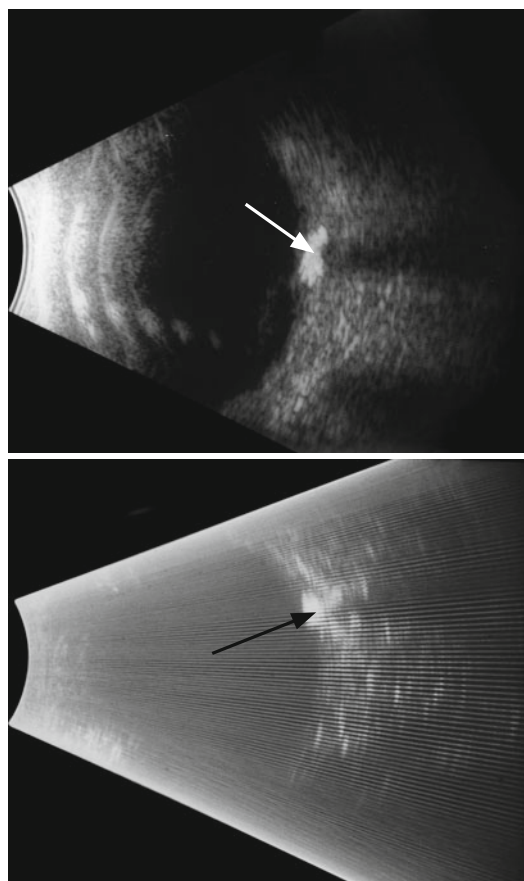

FIG. 1 *Top*: B-scan of right eye dystrophic calcification (arrow). *Bottom*: B-scan of left eye with dystrophic calcification

the higher frequencies such as 20, 35, or 50 MHz. The most common neoplasms in this part of the globe are melanomas of the conjunctiva, iris, and

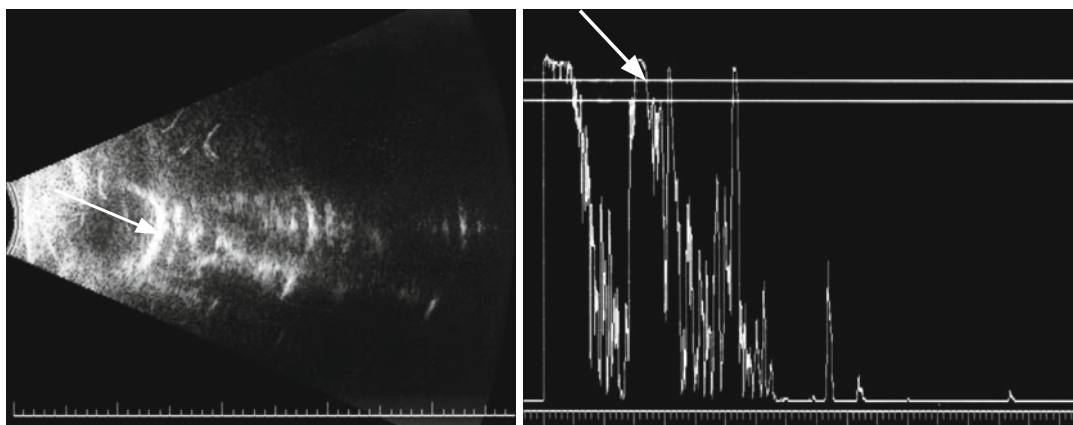

FIG. 2 *Left:* B-scan of choroidal calcification in a phthisical eye (*arrow*). *Right:* A-scan of calcium (*arrow*)

ciliary body. Conjunctival melanomas tend to be invasive and can penetrate the globe, which makes surgical excision impossible with rare exceptions.

Choroidal melanomas rarely contain calcium. This usually appears on B-scan as one or two focal

calcium deposits (Fig. 2 in Chap. 144). It is easily missed on A-scan because of its localization to a small area of the tumor. The majority of the lesion will meet the A-scan criteria of low-to-medium internal reflectivity.



# Case Study 162

## Conjunctival Melanoma

WN is a 53-year-old woman who noticed a pigmented area on her right eye. She neglected it for several months because of other health problems but finally consulted an ophthalmologist. On examination, she was found to have a darkly pigmented conjunctival lesion next to the temporal limbus. He diagnosed conjunctival melanoma and recommended enucleation pending evidence of intraocular extension.

Echography was performed with 20- and 50 MHz immersion scanning. There was an obvious demarcation line over halfway into the sclera where the lesion invaded, but there was no evidence of intraocular invasion (Fig. 1). Microscopic invasion of the sclera could not be ruled out. The options were discussed with the patient, and she elected to undergo a lamellar resection with cryotherapy to the bed of the lesion. Pathology found an epithelioid conjunctival melanoma with clear scleral margins. She has been free of recurrence of tumor for more than 2 years.

Conjunctival nevi are relatively common and rarely convert to malignant melanoma. Shields et al. [67] found the average age of initial manifestation of the lesion of 32 years, but the lesions can appear in early childhood and sometimes in the elderly. They are more common in Caucasians with brown irises and are often found on the bulbar conjunctiva (72 %), caruncle (15 %), and plica semilunaris (11 %). They most frequently occur in the horizontal meridian (temporally in 46 % and nasally in 44 %). Biomicroscopic examination with the slit lamp reveals cystic changes in 65 %. Immersion high-frequency echography can be quite helpful in detecting these cystic changes (Fig. 2).

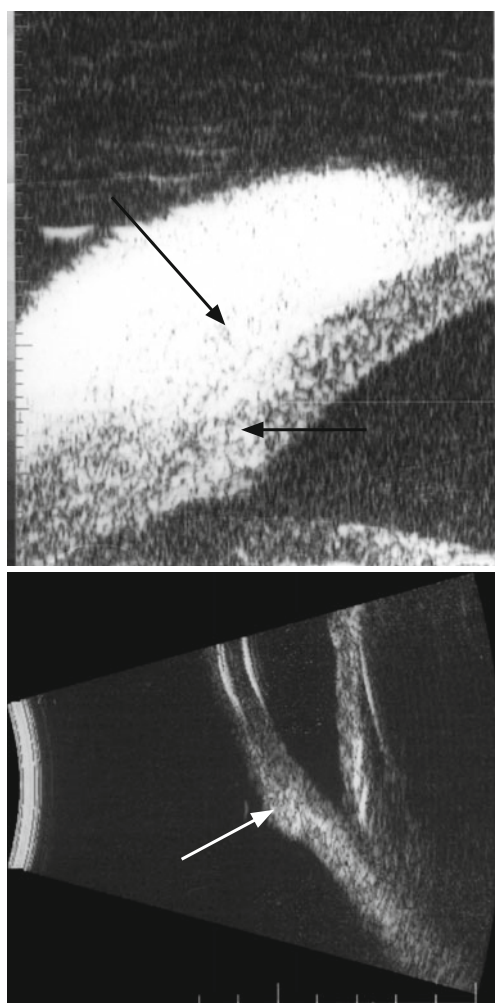

FIG. 1 *Top*: ultrasound biomicroscopy of conjunctival melanoma (*large arrow*) with scleral invasion (*small arrow*). *Bottom*: immersion scan of lesion with 20-MHz probe (*arrow*)

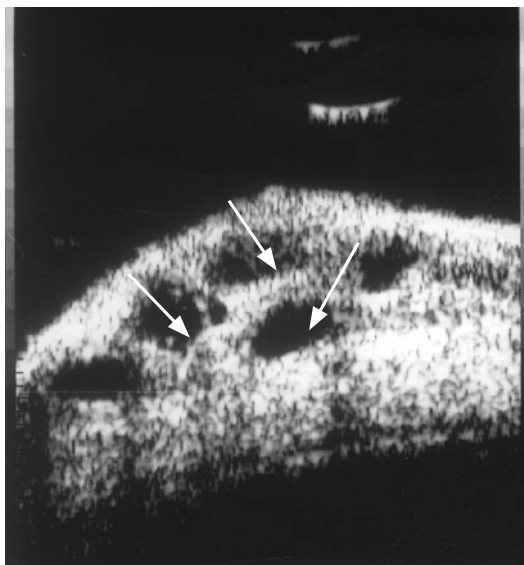

FIG. 2 Ultrasound biomicroscopy of cystic changes in conjunctival nevus (*arrows*)

An iris nevus is a solid lesion of the iris that can have a fusiform or focal nodular shape as imaged by immersion (Fig. 3). Occasionally, disruption of the iris pigment epithelium or pigment deposition can be seen. These lesions can safely be followed over time with slit-lamp photographs and high-frequency immersion ultrasound. If growth is observed, then an iris melanoma must be suspected.

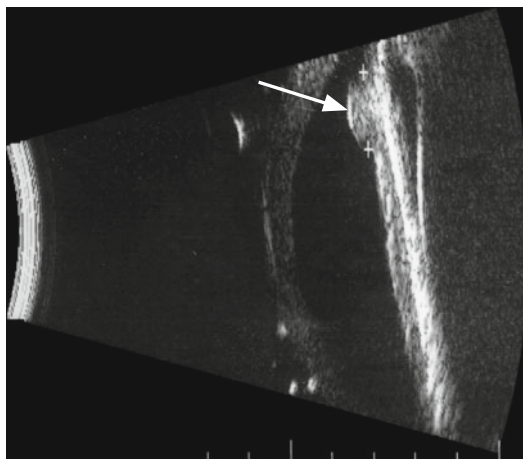

FIG. 3 Immersion scan (20-MHz) of iris nevus (*arrow*)

Clinically suspicious findings include iris distortion, ectropion uveae, and sector cataract. If these changes are observed in an actively growing lesion, then treatment options, such as sector iridectomy, should be offered to the patient. The ciliary body must be carefully imaged with ultrasound biomicroscopy (UBM) to eliminate macroscopic invasion that would necessitate iridocyclectomy. The overall mortality rate for melanoma of the iris is 4–8 %, according to Harbour et al. [68].

Diffuse and ring melanomas are rarer presentations of iris melanomas and have a higher metastatic potential.



# Case Study 163

## Ring Melanoma

AT is a 26-year-old man who was noted to have a pigmented lesion of his right iris on examination 2 years previously. UBM had been performed on his initial visit and was consistent with an iris nevus of the temporal iris (Fig. 1). He was instructed to return for follow-up in 6 months but came back 2 years later when he noted increased iris pigmentation. At this time, slit-lamp examination demonstrated pigmentary deposition in the angle from the 4:00 meridian around to 12:30. Some pigmented cells were noted in the anterior chamber. His intraocular pressure in that eye was 26 mm versus 17 mm in his left eye.

Immersion scanning with a 20-MHz probe demonstrated thickening of the iris root in the area of the pigmentary changes (Fig. 2). This finding was consistent with a ring melanoma, and the patient was referred to an oculoplastic surgeon for enucleation after a systemic workup for metastases was performed.

The prognosis for ciliary body melanomas is worse than in any other part of the uveal tract. This is due to the undetected growth of these tumors in this symptomatically silent area and their proximity to emissary canals, which can allow extraocular egress of malignant cells. These tumors are suspected clinically if iris bulging, sector cataracts, lens displacement, or sentinel vessels (engorged episcleral vessels) are noted.

A- or B-scan echography can usually image at least the posterior part of these lesions if the probe is

placed on the sclera against the orbital rim and rotated anteriorly towards the ciliary body. Internal reflectivity by A-scan may be more medium reflective and somewhat more irregular than posterior choroidal melanomas. This is due to the normal “bumpy” surface of the ciliary body. These lesions can sometimes be found to have cystic spaces internally that correspond to empty cavities or fluid-containing spaces. UBM is quite useful in displaying the entire tumor with its most anterior extension.

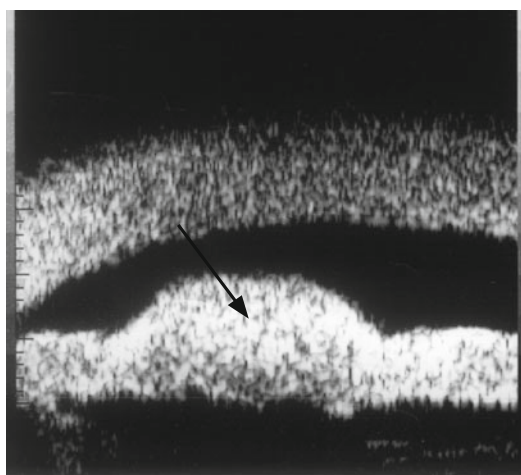

FIG. 1 Ultrasound biomicroscopy (50 MHz) of iris nevus (arrow)

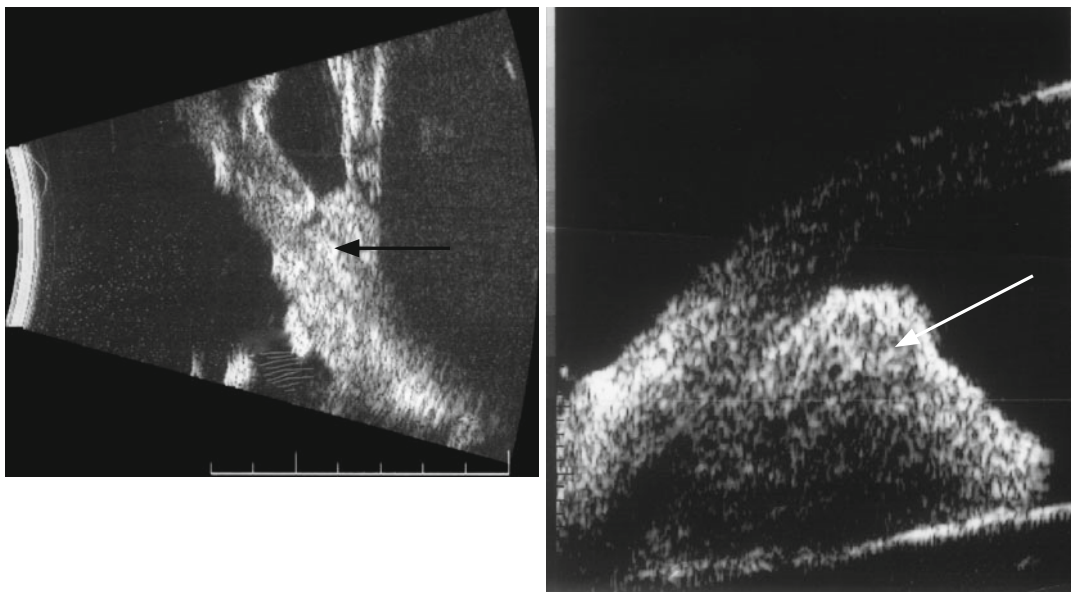

FIG. 2 *Left*: immersion scan of diffuse melanoma (*arrow*). *Right*: ultrasound biomicroscopy (50 MHz) of diffuse spread of lesion (*arrow*)

# Case Study 164

## Ciliary Body Melanoma

EH is a 61-year-old man followed annually at the Veteran's Administration Hospital for a mild cataract. Different ophthalmology residents on each examination usually saw him as they rotated through the eye clinic. He came in for his annual exam, and the resident noted an injected episcleral vessel on the inferior right globe (Fig. 1). The visual acuity was 20/40 in this eye, compatible with a moderate degree of nuclear sclerosis and peripheral cortical opacity. Fundus examination was unremarkable, but the periphery could not be well visualized because of the peripheral cataract. The patient was referred to the university hospital for echography.

Ultrasound revealed a solid lesion in the area of the inferior ciliary body. The tumor could not be imaged in its entirety because of the peripheral location and the difficulty in angling the probe in the direction of the inferior periphery because of the interference by the superior orbital rim. It was also partly visualized by placing the probe directly at the 6:00 limbus and examining the globe just under the probe, although part of it was hidden in the initial spike (Fig. 2). The reflectivity on A-scan was medium and regular with moderate spontaneous internal vascularity.

Immersion scanning was performed with a 10 MHz probe, and a solid lesion of the inferior

ciliary body measuring 5.5 mm in height by 16 mm in basal diameter was visualized (Fig. 3). The diagnosis of a ciliary body melanoma was made, and the patient elected to undergo radioactive plaque therapy after a systemic workup showed no evidence of metastatic tumor.

Anterior segment tumors can be simulated by very peripheral views of a cataractous lens. When the B-scan probe is placed on the temporal sclera and angled very anteriorly, the opacified crystalline lens can be imaged with the artifactual appearance of a tumor.



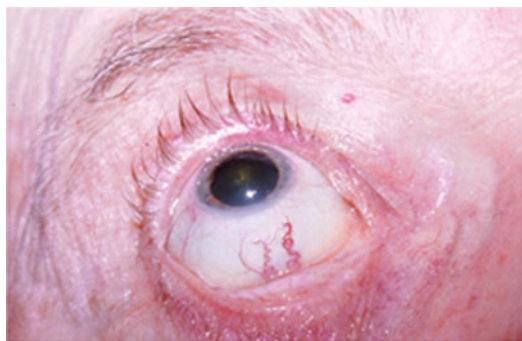

FIG. 1 Dilated episcleral vessel

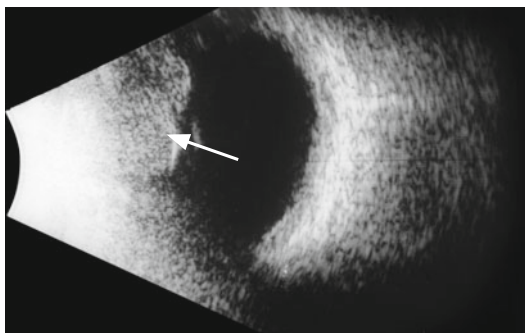

FIG. 2 Contact B-scan of ciliary body melanoma directly under probe (*arrow*)

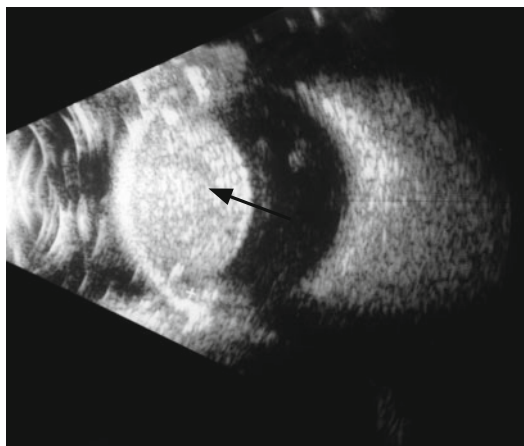

FIG. 3 Immersion scan (10 MHz) of ciliary body melanoma (*arrow*)

# Case Study 165

## Pseudomelanoma and Cataract

AM is a 75-year-old woman who was scheduled for cataract surgery on a 4+ nuclear sclerotic lens. The ophthalmologist had difficulty visualizing the fundus and performed a B-scan examination. When the probe was placed on the posterior temporal sclera against the orbital rim and aimed towards the cornea, a dome-shaped mass was imaged (Fig. 1). The diagnosis of a probable ciliary body melanoma was made, and the patient was referred to an oncologist to be evaluated for systemic metastases. The workup was negative for tumor, and a discussion was instituted regarding treatment options, including enucleation. This greatly concerned the patient and she sought a second opinion.

Immersion echography was performed, and a dense cataractous lens was imaged but no mass lesion was identified (Fig. 2). The diagnosis of a lens artifact simulating a tumor was discussed with the patient to her great relief.

This situation is relatively common with different appearances of the lens/tumor artifact (Fig. 3). Helpful clues to eliminate a tumor include the inability to image the lesion when the probe is placed on the sclera directly over the area of the “tumor,” the symmetrically round shape, and the absence of subretinal fluid. If the diagnosis remains in doubt, then an immersion scan can be performed

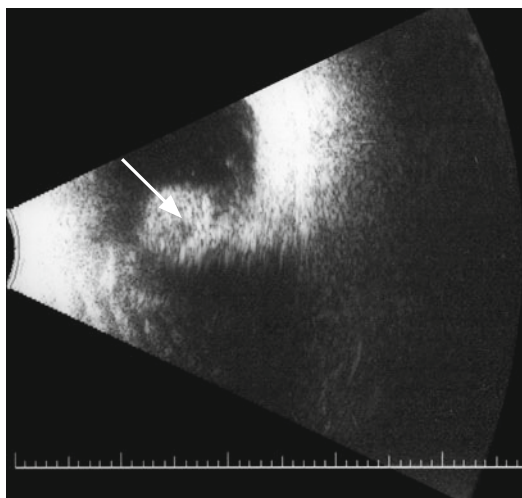

FIG. 1 B-scan with peripheral view of cataractous lens (arrow)

that will demonstrate a cataractous lens and the absence of a tumor.

Another lens tumor-simulating artifact is a dislocated cataractous lens that rests on the posterior retina. This can be particularly deceiving in a patient with opaque media, such as a cloudy cornea in which the presence or absence of the lens in its normal retroiridial position cannot be determined on slit-lamp examination.

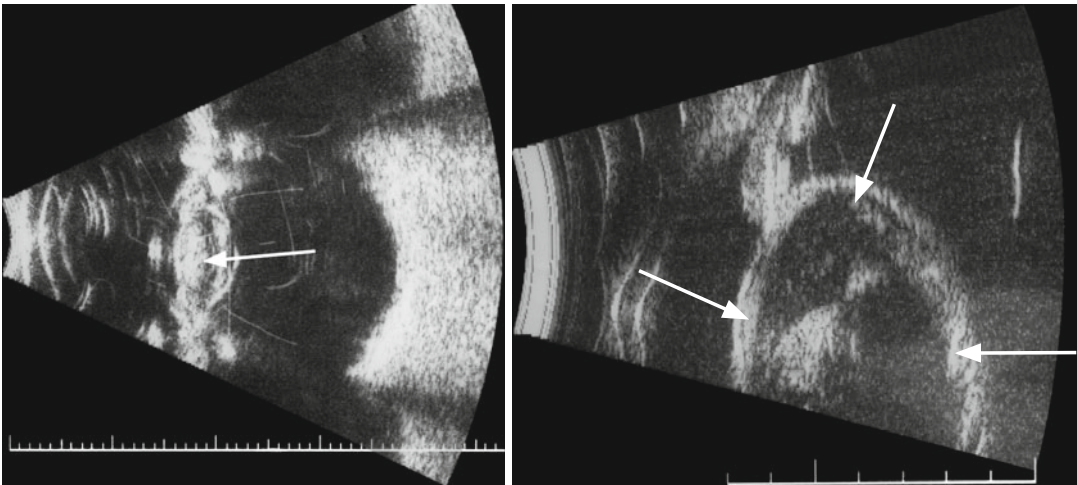

FIG. 2 *Left*: immersion scan of cataractous lens with 10-MHz probe (*arrow*). *Right*: immersion scan of lens with 20-MHz probe (*arrows*)

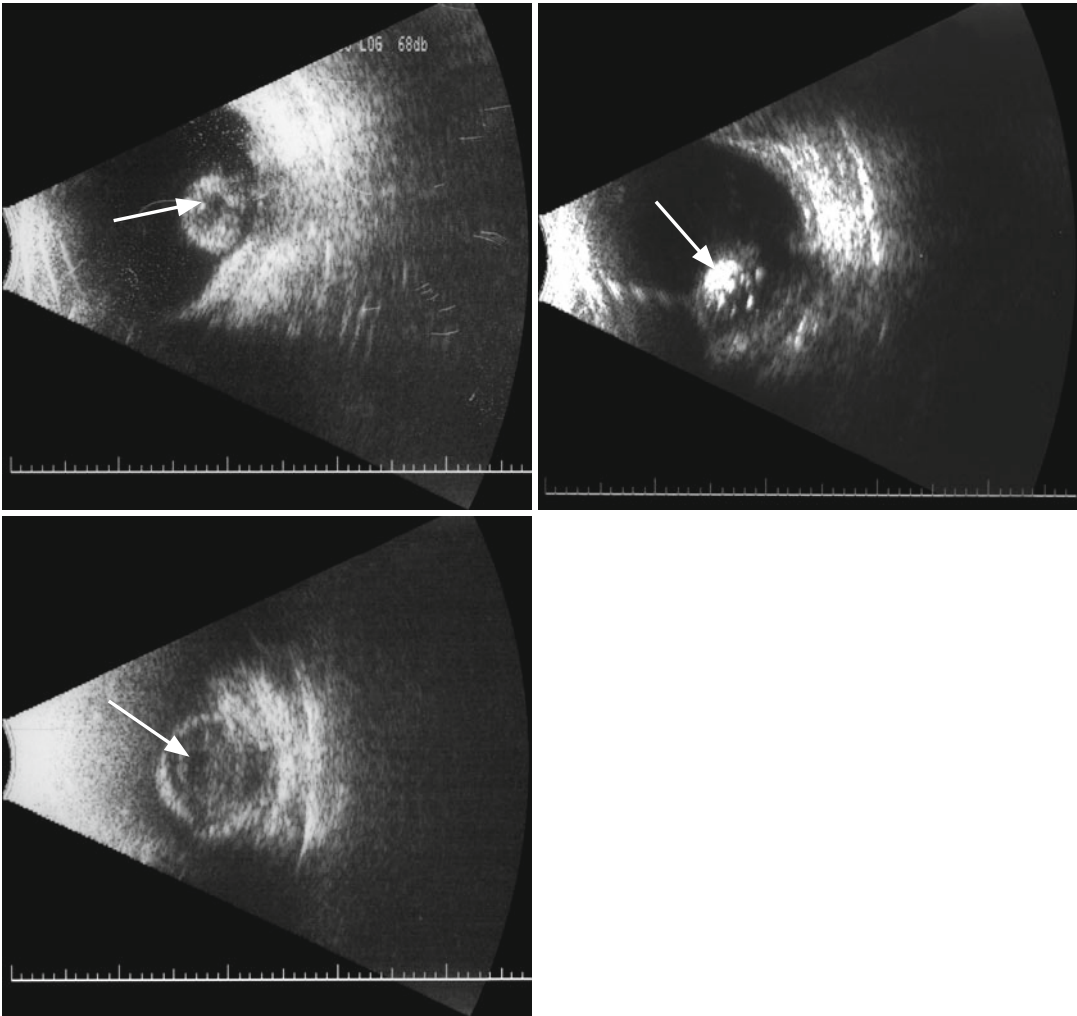

FIG. 3 *Left top and bottom*: B-scans of peripheral views of cataractous lens (*arrows*). *Right*: simulates a retinoblastoma (*arrow*)



# Case Study 166

## Pseudomelanoma and Dislocated Lens

CD is a 43-year-old man with a history of a serious infection in his left eye years ago that resulted in some decreased sight in that eye. His vision had decreased slowly since that time and was very poor at the time of presentation to an optometrist. Examination found vision in that eye of counting fingers at 1 m and 20/30 in the right eye. Slit-lamp examination showed scarring of the left corneal stroma with a poor view of the anterior chamber and lens.

The fundus could not be visualized, so B-scan was performed with the appearance of a mass near the inferior equator. B-scan showed a round symmetrical lesion on the posterior pole (Fig. 1). This lesion was solid with low internal reflectivity on A-scan (Fig. 2).

However, when the patient was asked to move his eye, the lesion rolled along the fundus to a new position with the resultant diagnosis of a dislocated lens, and the patient was reassured that he did not have cancer. It was elected to defer treatment unless he decided at some point to undergo penetrating keratoplasty. A combined procedure with a fragmatome lensectomy and vitrectomy would then be the operation of choice.

The differential diagnosis of anterior segment tumors includes such entities as ciliary body cysts, medulloepitheliomas, leiomyomas, and adenomas of the nonpigmented ciliary epithelium. Cystic lesions are the most common of these entities and are readily detected on immersion imaging by high-frequency ultrasound. Primary cysts are of neuroepithelial origin and are usually located at the iridociliary junction. They are often detected on routine slit-lamp examination as a focal bulge in the iris. Single cysts

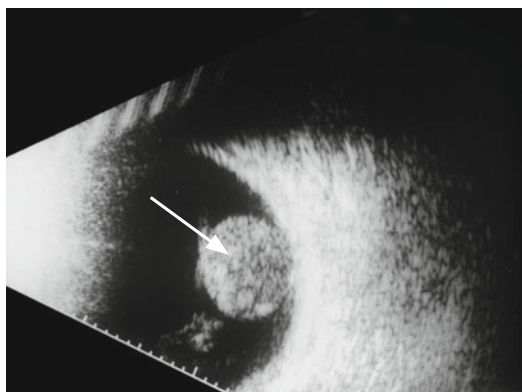

FIG. 1 B-scan of dislocated cataractous lens (arrow)

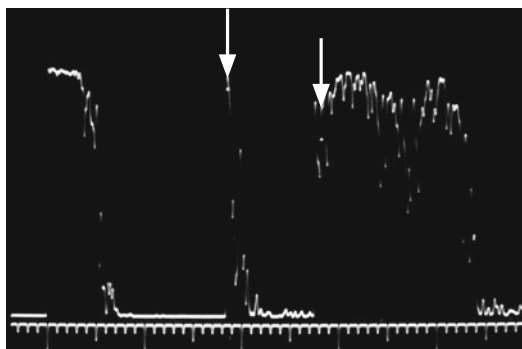

FIG. 2 A-scan of dislocated cataractous lens (arrows)

are most common, but multiple cysts are found in over one-third of the cases according to Marigo et al. [69]. Immersion ultrasound scanning with a standard 10-MHz B-scan probe can detect cysts over 1 mm in diameter. The resolution is much better with higher frequency probes (20, 35, and 50 MHz), with the ability to detect very small cysts in the 30- $\mu$ m range.

This chapter contains video segments that can be found by accessing the following link: <http://www.springerimages.com/videos/978-1-4614-7081-6>.



# Case Study 167

## Iris Cysts

RP is a 22-year-old woman who was seen by her optometrist for a routine eye examination. She was noted on slit-lamp inspection to have a bulge in the left temporal iris. Her pupil was dilated, and no retrolental or ciliary mass could be detected. Transillumination was performed and no pigmented lesion was seen.

Immersion echography was performed with both 20- and 50-MHz probes. One larger and several smaller iris cysts were seen (Fig. 1). The patient was reassured that this was a benign lesion without any evidence of malignancy.

Large pigment epithelial cysts may displace the iris anteriorly resulting in angle-closure glaucoma. They mechanically push the iris forward and narrow the angle. Marigo et al. state that when multiple cysts involve more than 180° of the iris, then angle closure with elevated intraocular pressure may develop [69]. This occurs in about 10 % of patients with these cysts.



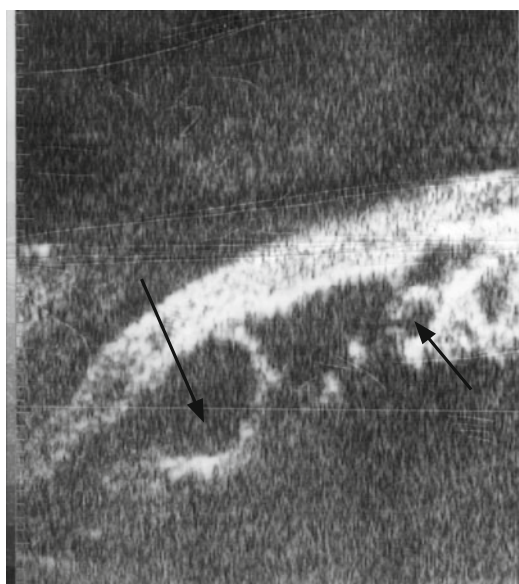

FIG. 1 Ultrasound biomicroscopy of large ciliary body cyst (*large arrow*) and several smaller cysts (*small arrow*)

---

This chapter contains video segments that can be found by accessing the following link: <http://www.springerimages.com/videos/978-1-4614-7081-6>.

# Case Study 168

## Iris Cyst with Angle Closure

TA is a 43-year-old man who presented to his ophthalmologist with complaints of intermittent pain and blurred vision in his right eye. The visual acuity was 20/20 in both eyes, and intraocular pressure was measured to be 21 mm in the right eye and 16 mm in the left. Slit-lamp examination showed narrowing of the temporal angle of the right eye, and gonioscopy confirmed a closed angle temporally but a 2+ open angle superiorly, nasally, and inferiorly. The opposite eye had a 2 to 3+ open angle for 360°.

Immersion ultrasound using a 50-MHz probe demonstrated large ciliary and retroiridial cysts that bowed the iris anteriorly and closed the temporal angle (Fig. 1). Because of the chronic nature of the problem in this patient, it was elected to treat him with topical medication to lower the pressure and defer surgical intervention pending uncontrollable pressure from further angle closure.

Focal angle closure can also be a result of epithelial “pearl” formation and retained cortex in the capsular bag. This can create a mass effect with mechanical pressure on the iris that bows it forward and narrows the angle.



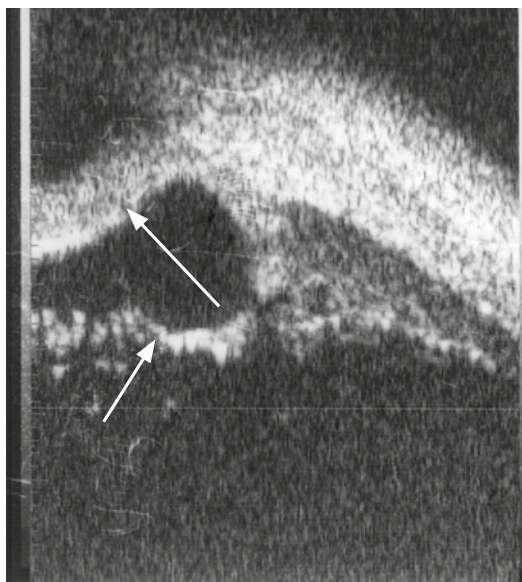

FIG. 1 Ultrasound biomicroscopy of ciliary body cyst (bottom arrow) with iris bowing (top arrow)

# Case Study 169

## Epithelial Cyst of Posterior Capsule

JE is a 43-year-old man who was born with congenital cataracts. He underwent bilateral lens needling procedures as a teenager. He had vision in the 20/80 range in both eyes until a few months before presentation to an ophthalmologist with complaints of a reduction of vision in his right eye. Examination showed vision of 20/100 in that eye and 20/80 in the left eye. The pupils were under 3 mm, updrawn, and minimally reactive to direct light. Slit-lamp examination showed a bulge in the temporal iris with the appearance of a pigmented mass on transillumination. The posterior pole could be visualized on fundus examination, but the peripheral retina and ciliary body could not be seen.

Echography demonstrated the posterior lens capsule with the appearance of a solid lesion arising from it and bowing the iris forward by direct pressure (Fig. 1). This image was consistent with lens epithelium and cortex organized into a retroiridial mass with focal angle closure, but a neoplastic process, such as melanoma, could not be totally eliminated. The patient was instructed to return for repeat immersion scanning in 4 months.

Rare tumors of the anterior segment include adenoma of the iris pigment epithelium that can erode through the stroma and become visible on slit-lamp examination. According to Shields et al. [70] these

lesions can be differentiated from ciliary body melanomas on the basis of transillumination and careful slit-lamp examination with gonioscopy. They have a solid appearance on echography.

Other lesions, such as adenoma and adenocarcinoma of the nonpigmented ciliary body epithelium (NPCE), are acquired, versus medulloepitheliomas, which are congenital tumors derived from the NPCE. Shields states that they can be distinguished from ciliary body melanomas by a complete lack of pigment, lack of sentinel vessels, and a generally smaller size than melanomas. The echographic findings are nonspecific.

Rarely, leiomyomas can involve the ciliary body and peripheral choroid. Shields [70] reports that they are most common in women in the third decade of life. An important echographic feature in some cases is a normal choroidal layer, suggesting that this tumor is located in the supracapsular space. This fact is significant in the surgical treatment of these lesions. They could potentially be removed from the suprachoroidal space without disruption of the adjacent choroid with a good visual result.

Lesions categorized under the heading of leukocoria include intraocular tumors, inflammatory lesions, and developmental conditions.

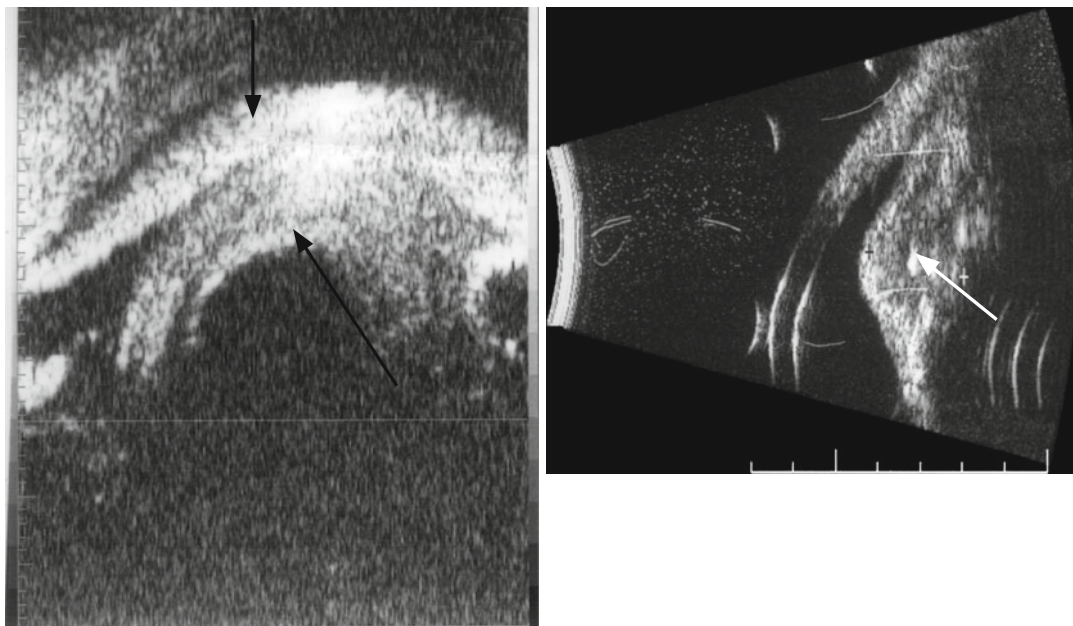

FIG. 1 *Left*: immersion scan with 50-MHz probe of posterior capsule pearls (*bottom arrow*) with iris bulge (*top arrow*). *Right*: 20-MHz image of the same lesion (*arrow*)

# Part VII

## Leukocoria

Leukocoria (white pupil) refers to a diverse group of conditions generally in the pediatric age group that can pose diagnostic challenges for the clinician. Shields [71, 72] reviewed a series of 500 patients referred with the clinical diagnosis of possible retinoblastoma. Retinoblastoma was confirmed in 288 patients (58 %), but simulating lesions (non-retinoblastoma) were found in 212 patients (42 %). The most common entities that simulated retinoblastoma were PHPV (persistent hyperplastic primary vitreous) in 28 %, Coats' disease in 16 %, and ocular toxocariasis in 16 %. Less common entities in the series included congenital cataracts, retinopathy of prematurity, chorioretinal coloboma, and

retinal dysplasia. Echography plays a major role in the differential diagnosis of these conditions.

The correct diagnosis of retinoblastoma is critical to direct timely and appropriate therapy. The average age of patients with this lesion is under 2 years but they have been reported in adults. Even though it is rare, the differential diagnosis of an amelanotic mass in an adult should include retinoblastoma. Biswas et al. [73] reported on three cases of adults with retinoblastomas and summarized 20 cases from the literature. Two of their cases were noncalcified. Most of the patients reported in the literature had posterior lesions, but this tumor can rarely present peripherally.

# Case Study 170

## Retinoblastoma in an Adult

AH is a 35-year-old man who presented to his ophthalmologist with the complaint of floaters and reduced vision in his right eye for several months. Examination documented vision of 20/40 in that eye and 20/20 in the left eye. Slit-lamp examination revealed trace cells in the anterior chamber and an inferior sector cataract. Fundus examination showed 1+ vitreous cells and what appeared to be inflammatory debris near the 6:00 pars plana.

B-scan demonstrated a probable mass in the inferior peripheral fundus (Fig. 1). Internal reflectivity was difficult to characterize because of the very peripheral location of the lesion. Several probable calcium flecks were detected within the lesion on B-scan. An immersion scan was not performed at that time. The differential diagnosis included melanoma, medulloblastoma, and other solid tumors.

A needle biopsy was performed, and malignant cells consistent with retinoblastoma were documented on cytological analysis. The patient elected to have his eye enucleated, and a retinoblastoma was confirmed. Although retinoblastoma is rare in adults, it is the most common malignant ocular tumor in children, where it often presents as leukocoria.

The role of echography in the workup of leukocoria is invaluable. The various entities in the differential diagnosis that can be elucidated by echography include retinoblastoma, medulloepithelioma, toxocara, Coats' disease, retinal detachment (including that seen in incontinentia pigmenti and Norrie's disease), persistent hyperplastic primary vitreous (PHPV), and retinopathy of prematurity (ROP).

The most serious entity in the differential of leukocoria is retinoblastoma, which is a potentially life-threatening tumor for which timely diagnosis and treatment are mandatory. The prognosis for survival has improved dramatically with modern treatment, including radiation and chemotherapy, with a survival rate approaching 95 % in developed countries. Unfortunately, these tumors are a significant cause of mortality in developing countries because many patients are not seen for medical care until relatively late in the progress of the disease. The incidence of retinoblastoma is about the same in blacks and Asians as among Caucasians. This is opposed to choroidal melanomas that are much more common among fair-skinned populations in a ratio of 18:1 [74].

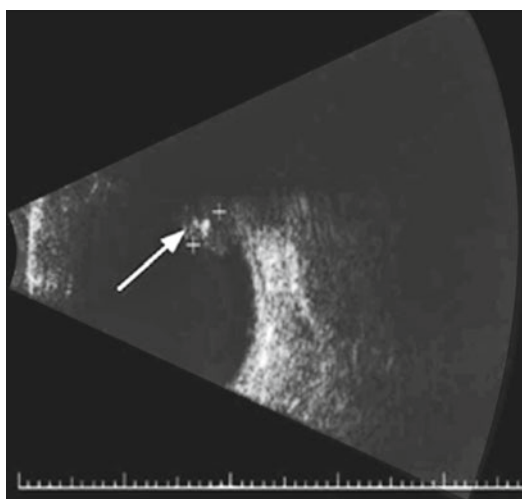

FIG. 1 B-scan of peripheral lesion containing calcium (arrow)

Ultrasound has made the challenging evaluation of leukocoria a much easier task than in the past.

The ability of echography to detect calcium is the major differential feature that enables the diagnosis

of retinoblastoma with a 98 % degree of accuracy when calcification is present. It is estimated that about 90–95 % of these tumors contain calcium that is often scattered in clumps within the tumor.



# Case Study 171

## Bilateral Retinoblastoma

ML is a 2.5-year-old girl who was included in a family photo sent out as a Christmas card. An ophthalmologist acquaintance received one of the cards and noticed that the child had a bilateral white pupillary reflex caught in the camera flash. He contacted the parents and suggested they seek immediate consultation. The girl was seen the next day by a pediatric ophthalmologist who verified bilateral leukocoria and made a tentative diagnosis of retinoblastoma.

She underwent an examination under anesthesia the next day and echography was performed. Bilateral subretinal masses were detected with the one in the right eye almost filling the globe (Figs. 1 and 2) and the left measuring just over 8 mm. High reflectivity on A- and B-scan consistent with calcium deposits was documented in both lesions. The right eye (with the larger tumor) was enucleated and the left was treated by radiation. This was standard treatment for retinoblastoma at the time, but current therapy usually includes chemotherapy with an attempt to reduce the tumor mass.

The presence of calcium in an intraocular mass in a child is almost pathognomonic of retinoblastoma; however, about 5–10 % of these malignant tumors do not contain calcium.

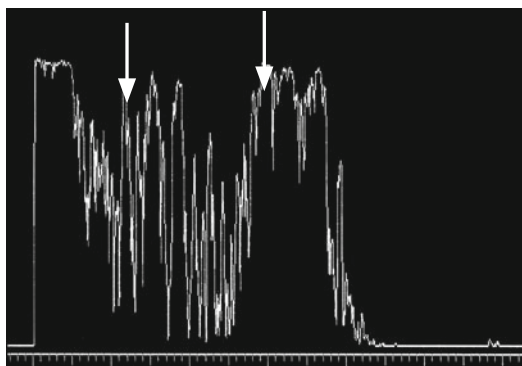

FIG. 1 A-scan of retinoblastoma (arrows)

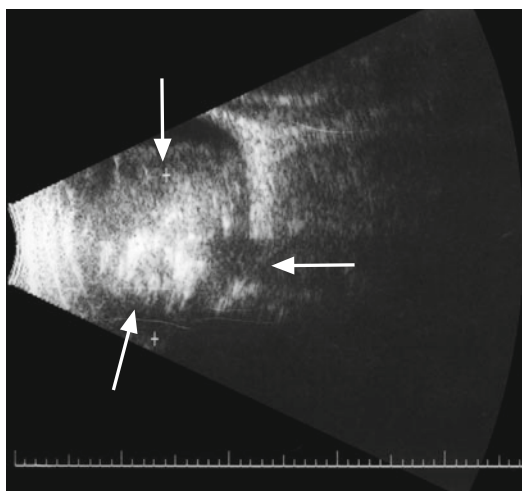

FIG. 2 B-scan of the lesion (arrows)

# Case Study 172

## Retinoblastoma

DH is a 3-year-old child who was brought in to see the ophthalmologist because her parents noted drifting of her left eye. Clinical examination by an ophthalmologist found vision in her right eye of 20/30 on the picture chart and 20/100 in her left eye. The anterior segment examination of both eyes was normal, but fundus exam of the left eye was difficult because of diffuse vitreous opacities. There was the impression of a possible mass lesion in the posterior and temporal aspect of the globe.

Computed tomography scan revealed a probable subretinal mass without evidence of calcification

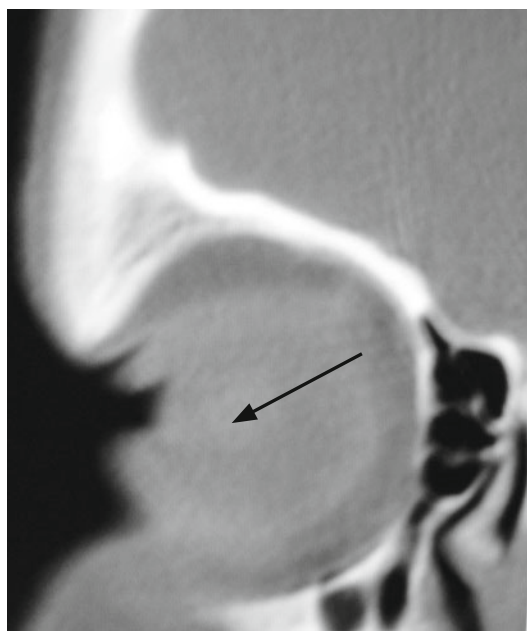

FIG. 1 Computed tomography of retinoblastoma failing to show calcium (arrow)

(Fig. 1). The child was referred for echography, and B-scan documented a temporal lesion with a few scattered calcific flecks (Fig. 2). The diagnosis of retinoblastoma was made on this basis, and treatment with chemotherapy was initiated.

A variant of retinoblastoma is the diffuse infiltrating type. This lesion occurs in older children (average age, 6 years old) and is more common in males. There is no family history of tumor, as opposed to typical solid retinoblastoma in which 5–8 % of patients have a relative with the neoplasm. The majority of these tumors do not contain calcium. Bhatnagar and Vine [76] reported that only 4 out of 28 cases were calcified. These children commonly present with symptoms and signs of inflammation compared to typical patients, who are first detected on the basis of a white pupil.

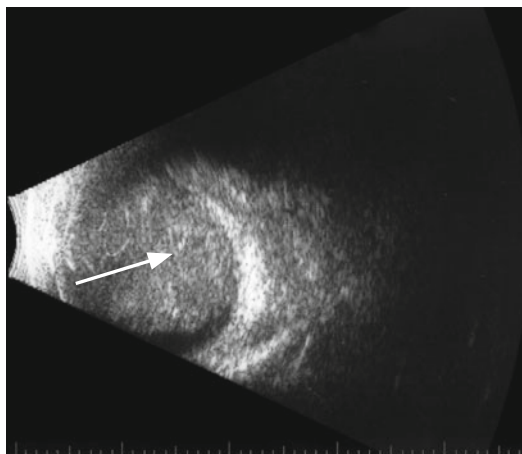

FIG. 2 B-scan of retinoblastoma with faint calcification (arrow)

# Case Study 173

## Infiltrating Retinoblastoma

TB is a 7-year-old boy who was brought to an ophthalmologist because the parents noted a red left eye in their child, who complained that it “hurt a lot of the time.” He was taken to an ophthalmologist, and examination documented visual acuity in the right eye of 20/25 and the left eye of 20/200. Slit-lamp examination revealed 1+ cells and flare in the left anterior chamber, and fundus examination found 3+ vitreous cells and a hazy view of the fundus with a vague impression of retinal elevation temporal to the macula. The differential diagnosis included Coat’s disease.

Echography was performed, and B-scan demonstrated moderate vitreous cells with a subretinal

mass temporally. No calcium was detected in the lesion. A-scan showed medium internal reflectivity (Fig. 1). The differential diagnosis included a non-calcified retinoblastoma and was reported to the referring ophthalmologist with the statement, “a subretinal mass in a child is a retinoblastoma until proven otherwise.” An anterior chamber tap was performed, and cytology was consistent with retinoblastoma. The child was treated with chemotherapy with regression of the tumor.

Retinoblastomas can occur in an endophytic (growth into the vitreous) or an exophytic form (growth under the retina), but some tumors display elements of both growth patterns.

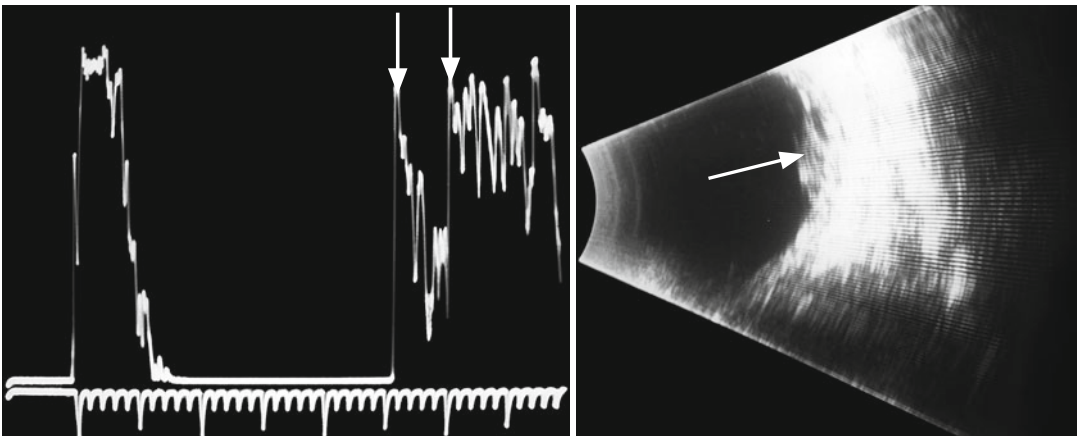

FIG. 1 Left: A-scan of a mildly elevated mass in a child (arrows). Right: B-scan of the lesion (arrow)

# Case Study 174

## Endophytic Retinoblastoma

AA is a 2-year-old child who was noted by his mother to have a strange reflex from his right eye. She took him to her pediatrician who could not get a red reflex from that eye and referred him to a pediatric ophthalmologist. An examination under anesthesia was scheduled for the next day, and arrangements were made for an ultrasound unit to be available in the operating room. Fundus exam revealed a large pale white mass which obscured retinal vessels. Echography showed a noncalcified mass partially filling the globe felt to be consistent with an endophytic retinoblastoma, but Coat's disease could not be ruled out (Fig. 1).

The ultrasound probe can quickly scan the globe through the eyelids even in a noncooperative child. The rare occurrence of intraocular pathology in a supposedly normal child can be detected by this technique.

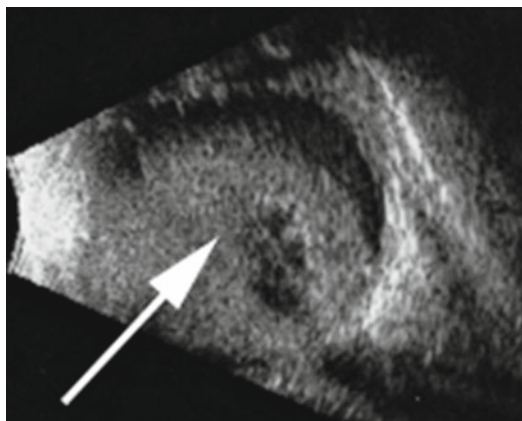

FIG. 1 Noncalcified mass (arrow)

# Case Study 175

## Retinoblastoma

RM is a 4-year-old child who was brought in by his mother for a routine prekindergarten examination. He was relatively uncooperative for the fundus examination. Indirect ophthalmoscopy was attempted, but only a fleeting view of either fundus could be obtained. The ophthalmologist justifiably felt that the examination was adequate in an otherwise normal child without specific complaints. He told the mother to bring him back in a year unless there were eye problems. A week later he fell off a chair and struck his head and experienced a brief loss of consciousness. A CT scan was obtained at the emergency room with no head trauma noted, but incidentally a calcified mass was detected in the superior temporal periphery of the left eye. He was referred to a pediatric ophthalmologist for fundus examination. This could not be adequately performed in the office, so an examination under anesthesia was later performed. A solid mass was noted in the superior temporal fundus of the left eye.

Echography demonstrated a solid mass measuring 8.13 mm in thickness and over 11 mm at the base. A- and B-scan both showed medium-to-high internal reflectivity consistent with calcium deposition (Fig. 1). These findings were highly consistent with retinoblastoma. The child was referred to pediatric oncology for management. His mother was very concerned that the primary ophthalmologist had missed the tumor and asked the pediatric ophthalmologist if she should consider legal action.

Leukocoria is a frequent presenting sign of persistent hyperplastic primary vitreous or PHPV. This condition is due to persistence of the fetal hyaloid

artery and the presence of retrolental material with a vitreous stalk attaching to the posterior pole. It usually occurs unilaterally in a microphthalmic eye.

Echography is useful in demonstrating the retrolental material, the vitreous stalk, and the microphthalmia.

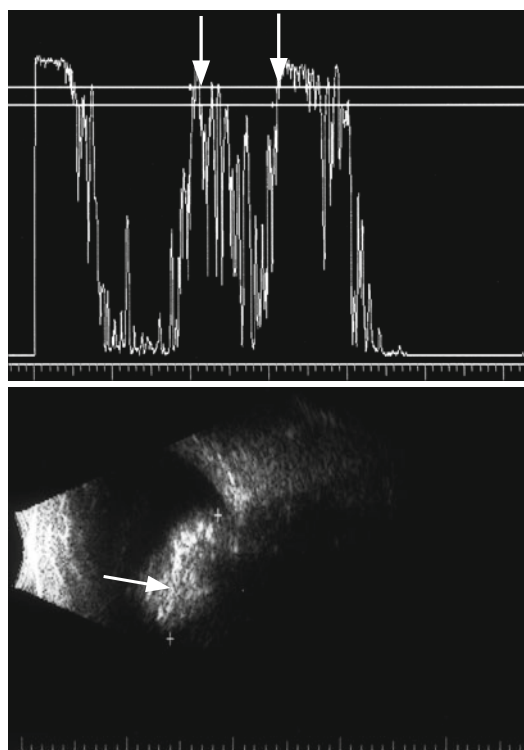

FIG. 1 Top: A-scan of retinoblastoma (vertical arrows). Bottom: B-scan of retinoblastoma (arrow)

# Case Study 176

## Persistent Hyperplastic Primary Vitreous

RS is a 3-month-old baby boy who was noted by his mother to have a white pupil in the left eye while she was nursing him. The family comprehensive ophthalmologist thought he had a congenital cataract and scheduled him for cataract surgery. The child's mother sought a second opinion from a pediatric ophthalmologist who referred him for an ultrasound evaluation.

Echography revealed dense retrolental material with a high-reflective stalk attaching near the macula (Fig. 1). The axial length of the right eye measured 22 mm and the left eye measured 19.5 mm. The diagnosis of persistent hyperplastic primary vitreous (PHPV) was made, and a vitreoretinal specialist was consulted, anticipating the need for vitrectomy in conjunction with lensectomy. The parents were informed that the prognosis for useful vision was guarded.

The spectrum of PHPV extends from mild retrolental tissue with a thin stalk extending towards the optic nerve to severe posterior segment pathology.

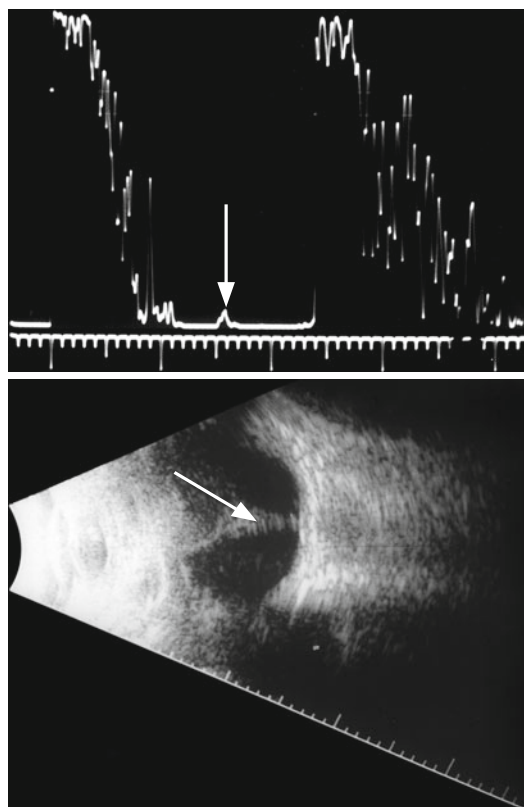

FIG. 1 *Top*: A-scan of persistent hyperplastic primary vitreous with stalk (arrow). *Bottom*: B-scan of the stalk (arrow)

# Case Study 177

## Retrolenticular PHPV

AA is a 6-month-old baby who was reported by her mother as “having something wrong” with her left eye. She took the baby to an optometrist who could not detect a red reflex and diagnosed a cataract. He referred her to a pediatric ophthalmologist who scheduled an examination under anesthesia and arranged to have ultrasound as part of the evaluation. The eye was examined under the operating microscope, and the presence of a dense lens opacity was verified, but it was not certain if it was the lens or just posterior to it. Echography demonstrated a normal posterior segment, and no vitreous stalk was seen after careful inspection. An immersion technique was done with a 20-MHz probe and showed a dense retrolental opacity consistent with PHPV (Fig. 1).

Other retrolental lesions in children include malignancies such as medulloepithelioma (diktyoma).

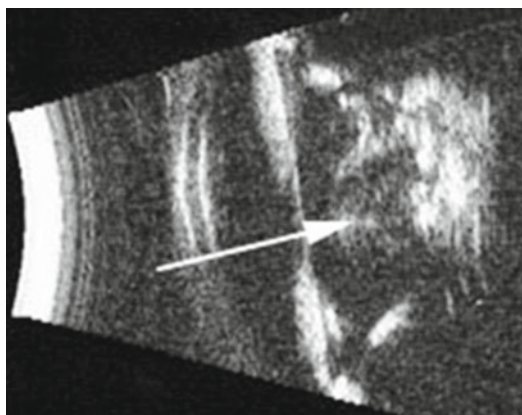

FIG. 1 B-scan of lens (arrow) with retrolental opacity



# Case Study 178

## PHPV Misdiagnosed as a Diktyoma

AA is a 3-month-old baby who was noted by the pediatrician to have a white reflex in the right pupil. He was referred to a pediatric ophthalmologist who performed an examination under anesthesia. Echography was performed as part of this exam which revealed some thickening at the nasal iris root. A specific mass was not seen, but a tumor could not be ruled out. The EUA was repeated with some increase in thickness of the lesion. This continued over the next 2 months, and the lesion was noted to be growing across the back of the lens by immersion ultrasound (Fig. 1). The pediatric ophthalmologist was concerned enough about the possibility of a diktyoma (medulloepithelioma) to do a needle biopsy, but the cytology was nonspecific. He had discussed the possibility of enucleation with the parents and proceeded with this procedure.

However, pathology was consistent with persistent hyperplastic primary vitreous (PHPV), and no malignancy was identified.

Coat's disease is another condition that is sometimes mistaken for an intraocular malignancy. This is usually a unilateral condition found in males two thirds of the time in the 8-month to 18-year-old age group. It is the result of excessive permeability of retinal capillaries causing subretinal lipid exudation. Echography often demonstrates a convection-like movement of cholesterol deposits under the retina. The various pathological entities resulting in leukocoria can be subtle and be missed on gross examination by the non-ophthalmologist. Mothers often have an innate sense of when something is wrong with their child's eye, and the pediatrician is advised to take her concerns very seriously.

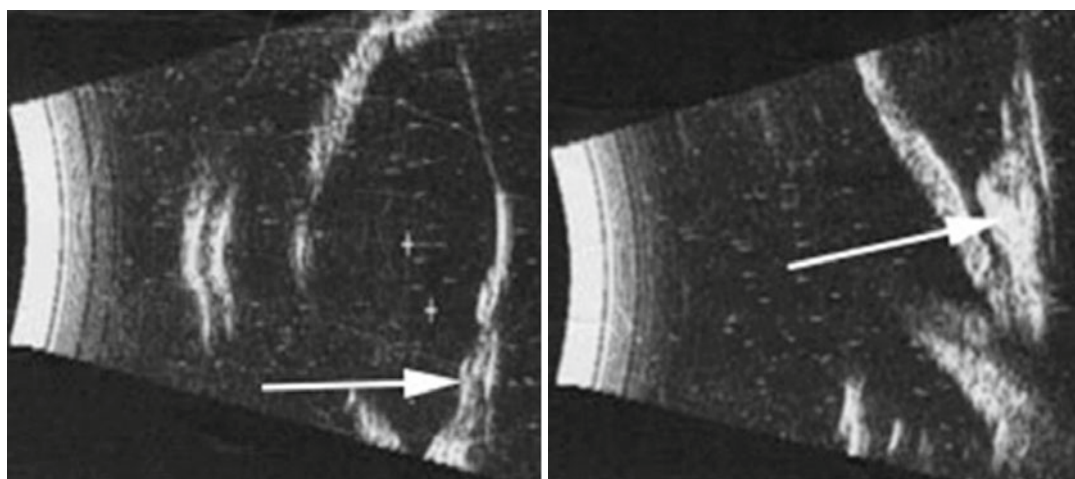

FIG. 1 *Left:* B-scan of lesion growing along posterior lens capsule (arrow). *Right:* Increasing size of lesion (arrow)

# Case Study 179

## Coat's Disease Misdiagnosed as Retinoblastoma

AA is a 2-year-old boy whose mother noted that his left eye “just didn’t look right.” She took him to her pediatrician who could not get a good red reflex from that eye, so he referred the child to a pediatric ophthalmologist. Examination in the clinic revealed leukocoria in that eye so he was sent for echography. B-scan showed subretinal exudate with an apparent anterior mass lesion (Fig. 1). There was the suggestion of fine high-reflective opacities consistent with calcium on B-scan, so retinoblastoma was foremost in the differential diagnosis. The situation was discussed at length with the parents who finally opted for enucleation because of the possibility of a malignant tumor. The final pathological diagnosis was Coat’s disease with no evidence of malignancy and no calcium. This case illustrates the difficulty in the diagnosis of a noncalcified mass lesion in a child.

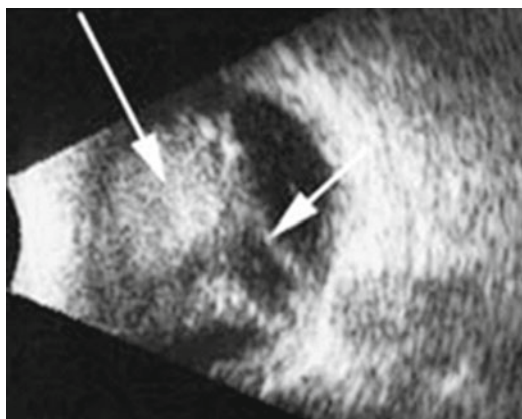

FIG. 1 B-scan of subretinal opacity (*first arrow*) and retina (*second arrow*)

# Case Study 180

## Coat's Disease

CG is a 10-year-old boy who was noted by his mother to have a “glassy-eyed” appearance in his left eye in certain lighting conditions. He had not complained about problems with this eye, but was unable to see the television when his mother covered the normal eye. He was seen by his ophthalmologist, who documented vision 20/20 OD and 20/400 OS. The slit-lamp examination was normal, but the fundus examination on the left showed an elevated yellowish subretinal “mass” temporally and into the macula.

Echography revealed subretinal exudation with the slow spontaneous convective flow consistent with cholesterol (Fig. 1). No mass lesion was noted, and the opposite eye was normal without evidence of retinal elevation.

Leukocoria is a frequent presenting sign of persistent hyperplastic primary vitreous or PHPV.

This condition is due to persistence of the fetal hyaloid artery and the presence of retrolental material with a vitreous stalk attaching to the posterior pole. It usually occurs unilaterally in a microphthalmic eye.

Echography is useful in demonstrating the retrolental material, the vitreous stalk, and the microphthalmia.

The second most common tumor in children that may present as leukocoria is medulloepithelioma or diktyoma. This lesion is most often found in the anterior segment, where it arises within the ciliary body, but it can rarely occur in the optic nerve because it originates from the primitive medullary epithelium (inner layer of the optic cup). It has malignant potential and can recur locally after resection with invasion of adjacent tissues.

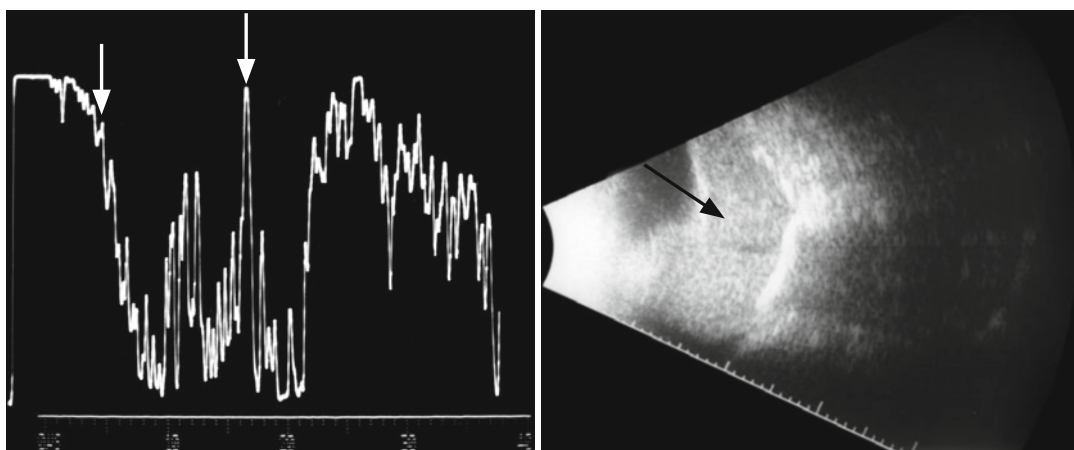

FIG. 1 *Left:* A-scan probe directly over lesion of Coat's disease with cholesterol (arrows). *Right:* transocular B-scan of the subretinal space (arrow)

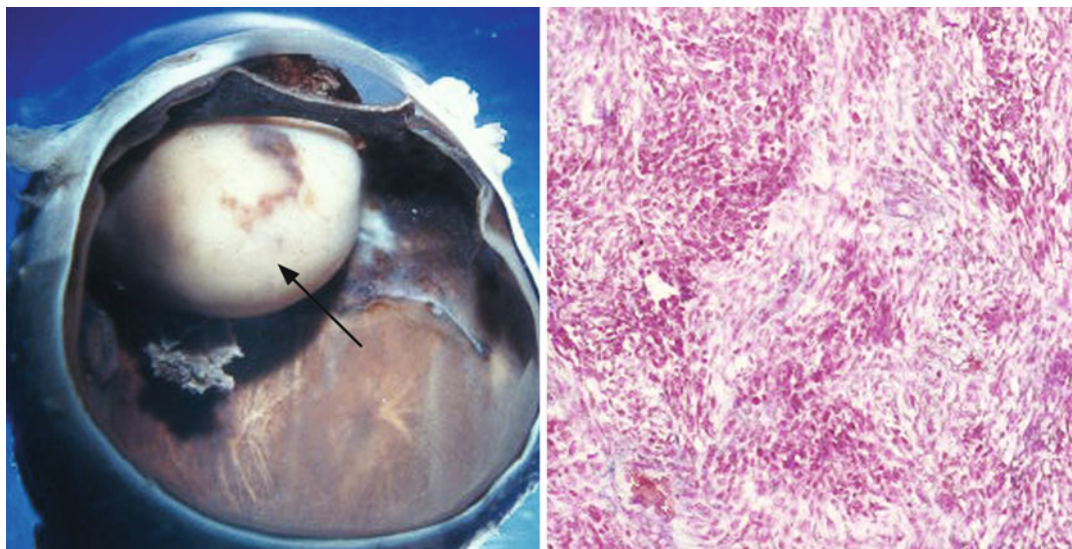

FIG. 2 *Left: pathological specimen of a diktyoma (arrow). Right: microscopic anatomy of the lesion*

Echographic findings include heterogeneous reflectivity that correlates to the variable pathological structure of medulloepithelioma (Fig. 2). Broughton and Zimmerman [76] divide these tumors into nonteratoid diktyoma, which is a dense proliferation of cells and is low-to-medium reflective on A-scan. The teratoid type can have a number of tissue elements including skeletal muscle, cartilage, and brain, with resultant heterogeneous A-scan reflectivity. Clinically, these foci of cartilage in a teratoid medulloepithelioma appear as chalky opacities within the tumor. Shields describes the presence of neuroepithelial-lined cysts filled with a hyaluronic acid matrix seen clinically in 60 % of his cases. Such cysts would create addi-

tional interfaces for sound reflection augmenting the heterogeneity of the A-scan spikes.

The mean age of presentation is 4, but there are reported cases in adulthood. Shields et al. [77] describe two characteristic clinical findings associated with medulloepithelioma. One of these is a notch in the lens, called a lens coloboma, that may be the earliest sign of this tumor if not associated with a uveal coloboma. The second sign is the formation of a cyclitic membrane. The authors recommend that an unexplained cyclitic membrane in a child should be cause to eliminate a medulloepithelioma. This lesion can present in a child with leukocoria, reduction of vision due to cataract formation, or pain and redness suggesting intraocular inflammation.

# Part VII

## Leukocoria

Leukocoria (white pupil) refers to a diverse group of conditions generally in the pediatric age group that can pose diagnostic challenges for the clinician. Shields [71, 72] reviewed a series of 500 patients referred with the clinical diagnosis of possible retinoblastoma. Retinoblastoma was confirmed in 288 patients (58 %), but simulating lesions (non-retinoblastoma) were found in 212 patients (42 %). The most common entities that simulated retinoblastoma were PHPV (persistent hyperplastic primary vitreous) in 28 %, Coats' disease in 16 %, and ocular toxocariasis in 16 %. Less common entities in the series included congenital cataracts, retinopathy of prematurity, chorioretinal coloboma, and

retinal dysplasia. Echography plays a major role in the differential diagnosis of these conditions.

The correct diagnosis of retinoblastoma is critical to direct timely and appropriate therapy. The average age of patients with this lesion is under 2 years but they have been reported in adults. Even though it is rare, the differential diagnosis of an amelanotic mass in an adult should include retinoblastoma. Biswas et al. [73] reported on three cases of adults with retinoblastomas and summarized 20 cases from the literature. Two of their cases were noncalcified. Most of the patients reported in the literature had posterior lesions, but this tumor can rarely present peripherally.

# Case Study 181

## Medulloepithelioma

AH is a 13-year-old girl who complained of reduction of vision in her right eye. She was seen by an ophthalmologist, who documented vision of 20/50-2 OD and 20/20 OS. Slit-lamp examination found a sectorial cataract and mild vitreous reaction. Careful examination of the fundus periphery suggested inflammatory debris near the ciliary body adjacent to the lens opacity. She was diagnosed with pars planitis and treated with subtenon's triamcinalone injections on two occasions. The peripheral lesion increased in size, so she was referred for echography.

Ultrasound demonstrated a peripheral lesion by directing the probe in an extreme longitudinal direction towards the 1:00 position. It was too peripheral to allow differentiation, but there was the impression of high internal reflectivity. Immersion scan was performed with a 10-MHz probe, and a distinct mass lesion was imaged (Fig. 1). The irregular internal reflectivity in an anterior tumor was consistent with medulloepithelioma, and the eye was enucleated with pathological confirmation of the diagnosis.

A rare posterior segment cause of leukocoria is an optic nerve coloboma which may be isolated or part of an inferior chorioretinal coloboma.

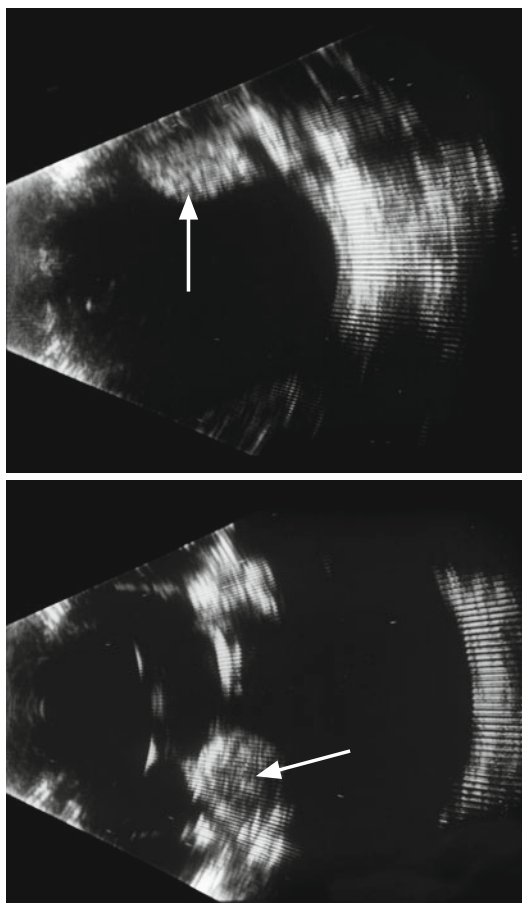

FIG. 1 *Top*: peripheral B-scan view of a diktyoma (arrow). *Bottom*: immersion B-scan of the lesion (arrow)



# Case Study 182

## Optic Nerve Coloboma

RH is a 6-month-old baby who was noted by his mother to have a white pupillary reflex in the left eye. He was referred to a pediatric ophthalmologist, who suspected PHPV and suggested surgical removal of the lens with the parents. The child was then referred for ultrasound to rule-out significant vitreous pathology that would require the assistance of a vitreoretinal surgeon.

B-scan showed possible retrolental opacity but also demonstrated a colobomatous appearance to the optic disc (Fig. 1). The diagnosis of a probable “morning glory” optic nerve coloboma was made, and the parents were informed that anterior surgery would probably not result in useful vision because of the optic nerve pathology. They elected to cancel the surgery.

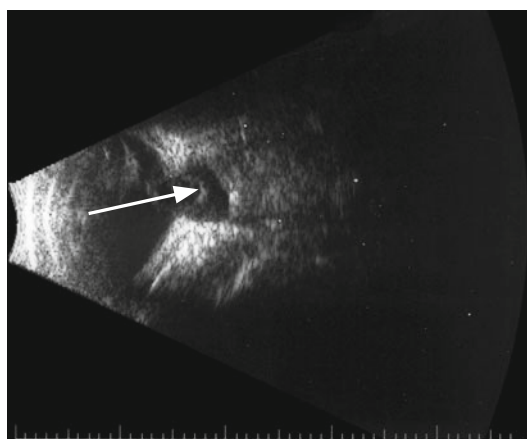

FIG. 1 B-scan of optic nerve coloboma (arrow)

Leukocoria in the setting of a premature infant who received supplemental oxygen therapy is most often due to retinopathy of prematurity. This condition is generally bilateral and usually occurs in an infant less than 1,500 g in birth weight and less than 32 weeks of gestational age. Advanced forms of this condition can result in retinal detachment due to fibrovascular traction. Echography may demonstrate anterior peripheral loops of the detached retina, which can present as a white pupil (Fig. 2).

Another cause of leukocoria is toxocara. This is transmitted to humans by contact with fecal material from puppies and is the result of the interruption

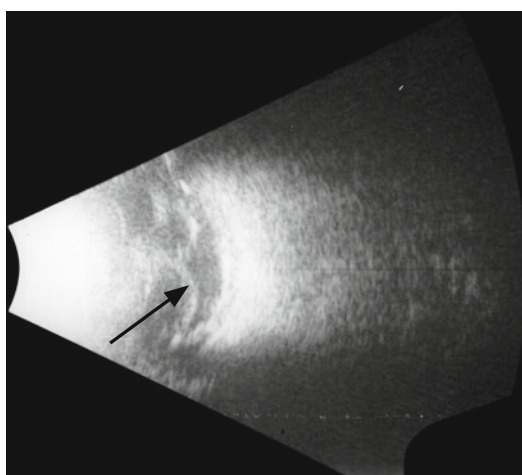

FIG. 2 B-scan of anterior retinal loop in retinopathy of prematurity (arrow)



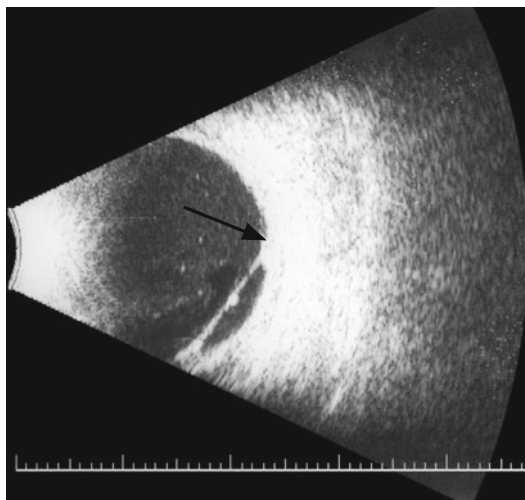

FIG. 3 B-scan of a peripheral granuloma in toxocara (arrow)

of the normal life cycle of the larvae form of the parasite *Toxocara canis*. It is usually unilateral and occurs in the 6–8-year-old age group. A positive ELISA test is diagnostic in the clinical setting of a child with intraocular inflammation with a history of contact with puppies.

Wan and colleagues [78] described the echographic findings of a peripheral calcified granuloma with a vitreous membrane extending from the lesion towards the posterior pole (Fig. 3).

Congenital cataracts are not uncommon but are rarely confused with other causes of leukocoria. The occurrence of lens opacities in young children necessitates an evaluation to rule out local ocular or systemic pathology.

# Case Study 183

## Posterior Lenticonus

AA is a 4-year-old child who was noted by her mother to have a “wandering” left eye. Her pediatrician found reduced vision in that eye on the picture visual acuity chart and could not get a good red reflex in that eye. She was referred to an ophthalmologist who diagnosed a cataract in that eye and ordered systemic workup to attempt to determine why a 4-year-old had a cataract. He scheduled her for surgery but referred her for ultrasound to evaluate the posterior pole and also obtain an axial length. Echography diagnosed a bulging of the posterior capsule consistent with posterior lenticonus (Fig. 1). The ophthalmologist realized that this would be a complicated cataract surgery so referred her to the pediatric ophthalmologist at the university medical center.

Echography plays a very important role in the evaluation of various intraocular and peribulbar lesions. It can detect and differentiate various lesions with greater accuracy than any other imaging modality. The performance of this technique by a properly trained examiner will prove invaluable in the clinical setting.

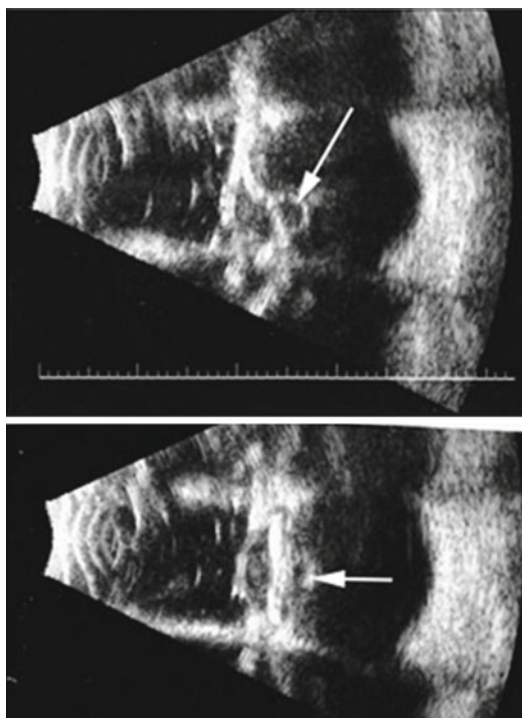

FIG. 1 Immersion B-scan (20 MHz) of bulge in posterior lens capsule (*arrows*)

# Part VIII

## Echography in Developing Countries

Ophthalmic echography can play a unique role in the clinical practice of ophthalmology in emerging and developing countries. These areas often have limited access to imaging techniques, such as computed tomography (CT) and magnetic resonance imaging (MRI) scanning. The multiple obstacles to the utilization of these modalities for the average patient include cost, waiting time, travel distance, and cultural barriers. The availability of echography in the eye clinic can directly impact the quality of care in these countries.

Ocular and orbital pathology usually is not very different from that seen in more developed parts of the world, but it often presents at advanced stages that render diagnosis and treatment more difficult. It is common to encounter mature “white” cataracts, large corneal scars, advanced glaucoma,

end-stage vitreoretinal pathology, and marked proptosis. Such conditions have often been present without treatment for long time periods because of the lack of medical resources in the local area.

Eye trauma with concussive or penetrating injuries is frequently not treated in a timely fashion, which can result in globe abnormalities that preclude adequate visualization of the posterior segment. The potential to enhance the patient’s quality of life with available resources is inversely proportional to the complexity of the pathology. Ultrasound can rapidly screen out those who are not realistic candidates for therapeutic intervention such as those with mature cataracts which mask pathology such as retinal detachment. The patient can be advised as to his prognosis after an echographic examination that takes only a few minutes to perform.

---

This part contains video segments that can be found by accessing the following link: <http://www.springerimages.com/videos/978-1-4614-7081-6>.

# Case Study 184

## “T” Retinal Detachment

JG is a 25-year-old Honduran man who was struck in the eye during a machete fight when he was 18 years old. He had been taken to the emergency room of the government hospital in a city that was several hours driving distance from his village. It was a Friday evening and the emergency room had closed, and he was left at the doorway until Monday morning when he was admitted in shock after losing over half of his total blood volume. He was taken to surgery where his facial lacerations were repaired, and he was given several units of blood donated by his relatives. No primary repair was performed of a central corneal laceration.

He presented to the eye department of the same hospital 7 years later when he heard that a visiting team from the USA was conducting free eye screening. He had traveled for half a day by bus and walked several miles to reach the clinic. He stated that his extended family had offered to try to raise the money to pay for surgery if the American team would perform it.

He complained of intermittent aching pains around his right eye. The eye was evaluated and found to have visual acuity of bare light perception with 20/30 in the left eye. Slit-lamp examination with a portable instrument showed 1+ conjunctival injection and a dense central corneal scar with the appearance of iris to the wound. The anterior chamber could not be adequately

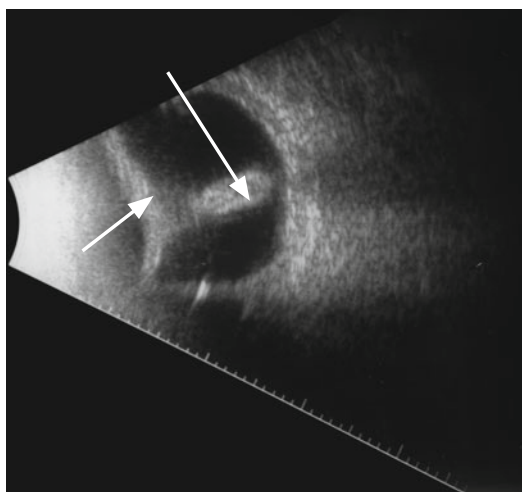

FIG. 1 B-scan of “T-sign” (first arrow) detached retina (second arrow)

visualized. Intraocular pressure measured 7 mm OD and 14 mm OS. The fundus could not be seen.

Echography demonstrated a high-reflective, funnel-shaped membrane inserting at the optic disc. A bridging membrane was also seen anteriorly connecting the sides of the funnel (Fig. 1). The diagnosis of a total retinal detachment was made, and he was informed that his vision could not be restored and he should not waste the time and expense to seek care at the main government hospital. He was started on prednisolone acetate and atropine drops and offered enucleation if the pain became too severe. He was educated to seek immediate attention if the opposite eye showed inflammatory

---

This chapter contains video segments that can be found by accessing the following link: <http://www.springerimages.com/videos/978-1-4614-7081-6>.

symptoms indicative of sympathetic ophthalmia, such as pain and redness.

A major advantage of echography in such conditions is the potential to avoid the unnecessary utilization of precious resources in hopeless situations. Many patients with treatable eye problems

in these countries are denied treatment because of the lack of medical and surgical supplies. Ultrasound can help to screen out those patients with irreversible pathology who would otherwise draw from a pool of limited supplies and professional expertise.

# Case Study 185

## Retinopathy of Prematurity and Retinal Detachment

MA is a 9-month-old Mongolian girl who was born prematurely with 1.7-kg birth weight. She received supplemental oxygen for an extended period of time. Her mother stated that her daughter would not look at her face and that her eyes “wandered back and forth.” She had been told at the government hospital that cataract surgery could be attempted but “there might be some complications,” so she sought another opinion when she heard that some Japanese eye doctors were visiting a local clinic.

Examination showed an absent red reflex bilaterally and a poor view of the fundi. Lens opacities were noted bilaterally. The child had a moderate searching pendular nystagmus and would not fixate to light with either eye.

B-scan revealed membranous loops in the right eye consistent with an anterior retinal detachment (Fig. 1). Echography of the left eye showed a high-reflective “funnel” inserting into the optic disc that

was typical for a total retinal detachment (Fig. 2). The mother was told that the prognosis was poor for vision, but the doctors promised to discuss the child’s case with a vitreoretinal specialist when they returned to Japan.

Echography can help to identify those cases that may be benefited by the latest surgical instrumentation in expert hands. Patients can be advised to seek such care if available in their own country or to travel to other areas if they have the resources. A number of nongovernmental organizations (NGO), such as ORBIS, send teams of ophthalmic specialists to developing countries, and this can provide a resource to refer appropriate cases.

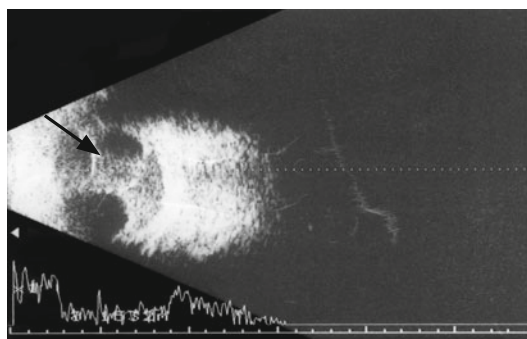

FIG. 1 B-scan of retinopathy of prematurity with anterior retinal detachment (arrow)

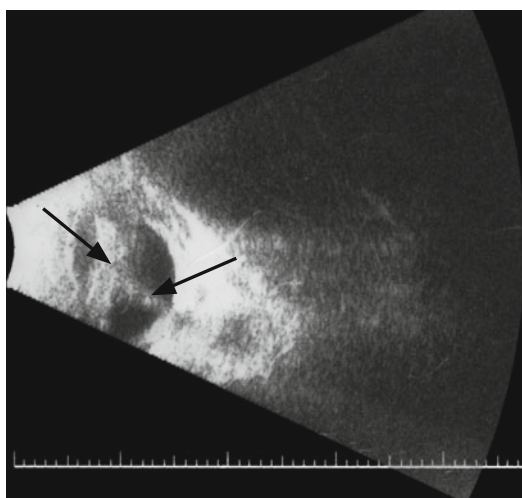

FIG. 2 B-scan of retinopathy of prematurity with funnel retinal detachment (arrows)

# Case Study 186

## Macular Detachment

A 34-year-old Mongolian man presented with a dense cataract in his left eye. There was a history of some sort of systemic infection 5 years previously to which he ascribed the onset of visual problems in the eye. The visual acuity in this eye was measured at light perception, while uncorrected vision in his right eye was 20/80. There was a 2+ afferent defect of the left pupil. Slit-lamp examination showed a white cataract OS and a clear lens OD. Cycloplegic retinoscopy revealed a refractive error in the right eye of  $-3.00 + 5.00 \times 90$ .

Echography of the left eye demonstrated a partial posterior vitreous detachment with moderately dense intravitreal opacities. There was a shallow retinal detachment of the posterior pole with an area of vitreoretinal traction near the macula (Fig. 1). He was informed that cataract surgery would restore only 5–10 % of the vision in that eye. He was given the option to go to Russia where vitreoretinal surgery was available but informed that the prognosis for central vision was poor. He was discouraged from trying to find the resources to make the trip and undergo surgery because the

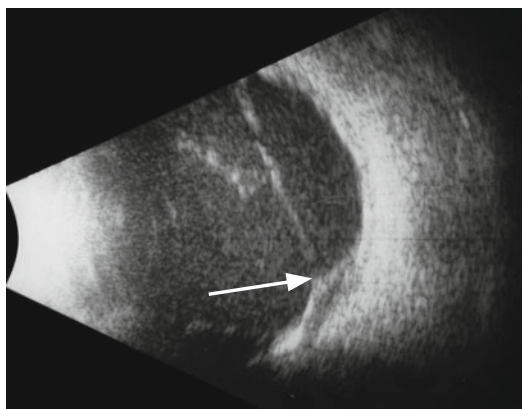

FIG. 1 B-scan of vitreoretinal traction (arrow)

vision in his other eye could be improved with spectacle correction. A pair of glasses was obtained for him that improved the vision in his right eye.

Echography can be a useful guide to those cases in which surgery might not only be futile for visual recovery but would pose significant risk for the loss of a future opportunity to improve vision.



# Case Study 187

## Advanced Persistent Hyperplastic Primary Vitreous

JH is a 23-month-old Bolivian boy who had never “used his eyes” since birth, according to his parents. Examination found no fixation to light with the phthisical right eye, but there was some intermittent fixation with the left. A local self-proclaimed pediatric ophthalmologist was planning to do cataract surgery on the left eye, but the parents heard that a team of doctors was visiting from the USA and brought the child for consultation.

Echography confirmed a phthisical right eye with a total retinal detachment. B-scan of the left eye showed dense retrolental opacification and a high-reflective tract inserting into the fundus just below the optic disc (Fig. 1). The retina appeared attached without evidence of traction. The axial length of the eye was about 21 mm. The findings were highly consistent with advanced persistent hyperplastic primary vitreous (PHPV). The parents were advised against the planned cataract surgery but told to

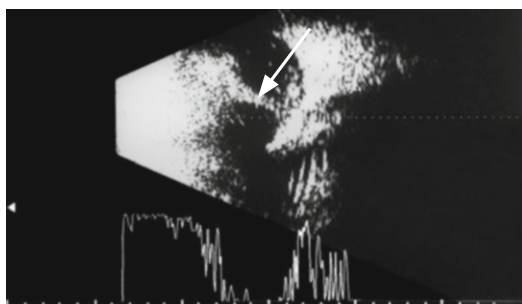

FIG. 1 B-scan of persistent hyperplastic primary vitreous (*arrow*)

travel to La Paz and consult with a vitreoretinal surgeon who had experience in such cases.

Medical history in these patients is often sketchy at best. They may show up with an ocular problem that is the end result of previous trauma or unsuccessful medical/surgical therapy.

# Case Study 188

## Dislocated Lens

AV is a 63-year-old Peruvian man with a red, painful right eye and moderately dense lens opacity in his left. He had undergone some sort of surgery in his right eye several years previously by a group of doctors on an outreach program from a regional government hospital and had never seen very well with progressive loss of vision and increasing discomfort over the past several months. Examination found vision in the right eye of bare hand motions at 1 m and 20/80 OS. There was 3+ corneal edema of the right cornea with poor visualization of the anterior chamber and no view of the fundus on that side.

Echography revealed 1–2+ vitreous opacities and a high-reflective surface suspended in midvitreous, apparently enmeshed in vitreous membranes. It was somewhat mobile and drifted slowly as he moved his eye back and forth. The macula appeared thickened (Fig. 1) with a partial posterior vitreous detachment. The impression was that of a dislocated lens resulting from his previous surgery. The echographic findings suggested that his prognosis for significant improvement in vision was limited due to chronic cystoid macular edema.

His intraocular inflammation was treated with intensive topical steroids, atropine cycloplegia, and systemic anti-inflammatory drugs. Vitreoretinal surgery was only available at the main teaching (social security) hospital in Lima, and because he was

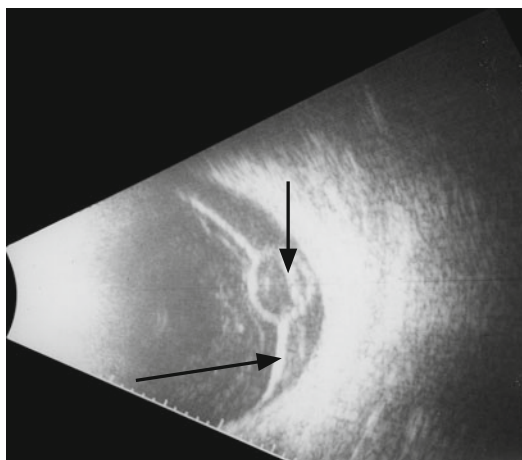

FIG. 1 B-scan of dislocated lens (*small arrow*) suspended by vitreous membrane (*large arrow*)

unemployed, he was not eligible for services at that hospital. He was informed that he could apply for care at one of the charity hospitals, since there was over a year waiting period for consultation with a vitreoretinal team visiting from Germany.

Retained intraocular foreign bodies are not uncommonly encountered in patients with a history of activities at risk for small particles striking the eye at high velocity.

# Case Study 189

## Intraocular Foreign Body

A 25-year-old man from Myanmar presented with a history of poor vision in his right eye for 2 years. He had been hammering a piece of pipe and felt a sharp pain in that eye that improved over the next several hours. Several months later he noted that the vision in the eye was a little blurry, and this became progressively worse.

Examination revealed visual acuity OD of 20/200 and OS of 20/30. There was no afferent pupil defect. Slit-lamp examination showed a small inferior corneal scar and a normal anterior chamber without reaction. Intraocular pressure was 15 mm OU. The right lens was densely cataractous, and the fundus could not be visualized. He brought a report of an x-ray that had been read as normal.

B-scan showed a few vitreous membranes without traction on the retina. As the eye was systematically scanned, a strongly reflective signal was noted in the inferior vitreous. This was confirmed on both transverse and longitudinal views with the probe (Fig. 1). A high spike (100 % compared to the initial signal) was detected on the A-scan, which confirmed the impression of an intraocular foreign body. The patient was unable to identify the type of metal of which the pipe was

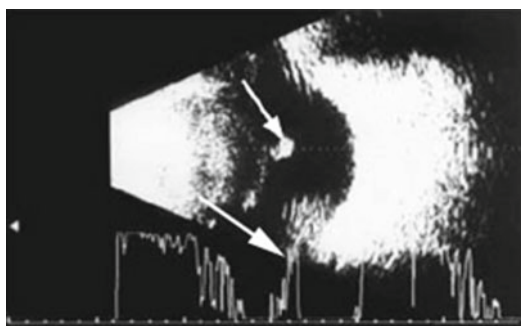

FIG. 1 B-scan of intraocular foreign body (*top arrow*) with superimposed vector A-scan of foreign body (*bottom arrow*)

composed. It was recommended to the surgeon that the cataract be removed and an attempt made to remove the particle with a magnet. Vitreoretinal surgery was not available, so the particle would be left in the eye if it were not magnetic.

Foreign bodies in the anterior chamber can be a source of infection or chronic inflammation. These are usually more accessible to surgical removal in developing areas, and echography can be valuable in localizing them.

# Case Study 190

## Foreign Body in Anterior Chamber

GA is a 34-year-old native of Vanuatu who was hammering a piece of metal when he suddenly felt pain in his right eye with blurry vision that worsened over the next several days. He made his way to a local medical outpost and was given a bottle of antibiotic eye drops. This helped a little, but over the next several weeks, his vision deteriorated. A team from Surgical Eye Expeditions (SEE) International was coming to the capital, Port Villa, and screening volunteers were working through the main islands to find patients for the visiting doctors. He was seen by one of them and referred to Port Villa for the SEE team because his vision was down to hand motions in the right eye. Their examination found 2+ corneal edema and a significant anterior chamber reaction that prevented a view of the posterior segment.

They had access to a 20-MHz probe with their ultrasound unit and found a high-reflective foreign body-like signal in the area of Descemet's membrane with multiple signals (Fig. 1). The diagnosis of a retained foreign body in the anterior chamber was made, and the patient underwent successful surgical removal after the epithelium was scraped off, and topical glycerol was used to deturgescence the stroma. He was treated with topical antibiotics and

steroids with gradual improvement in his vision to 20/50.

There are often limited therapeutic options in more remote areas of developing countries. Echography can assist in identifying those individuals in whom intervention may be worthwhile.

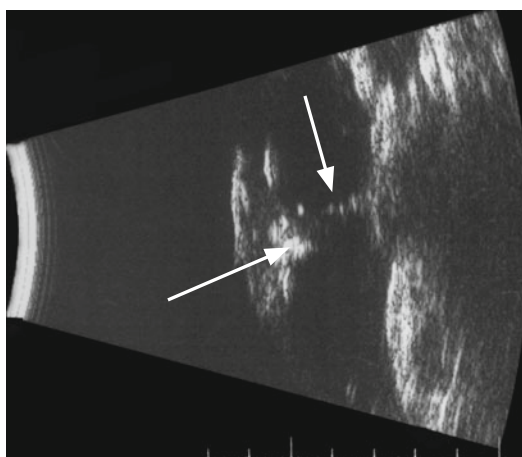

FIG. 1 Immersion 20-MHz B-scan of a foreign body in the anterior chamber horizontal (*arrow*) with multiple signals (*second arrow*)

# Case Study 191

## Intumescent Lens and Angle Closure

A 72-year-old native of Vanuatu lived on one of the remote islands. He lost his left eye as a child due to injury and had gradually experienced reduction in the vision in his right eye with a rapid decline over the past several weeks with some discomfort. He heard that a volunteer group from Australia was taking people from his island by sailing vessels to the capital city of Port Villa on the island of Efate for the treatment of eye problems. He and many of the inhabitants had never left their island and were afraid to make such a journey over open ocean to be treated by strangers. However, his vision was almost gone, and he felt he had no choice but to go.

Examination showed vision in the right eye of light perception and a phthisical left eye. There was 2–3+ corneal edema with a hazy view of the anterior chamber. There appeared to be a dense cataractous lens and no view of the fundus. The intraocular pressure was measured to be 50 mm by Schiotz tonometry.

Echography using an immersion technique revealed a large cataractous lens measuring over 6 mm with a shallow anterior chamber (Fig. 1). The posterior segment appeared unremarkable. The diagnosis of an intumescent lens with secondary angle closure was made, and he underwent lens removal by extracapsular extraction the next day. His pressure was measured at 20 mm, and he could see at the 20/200 level. The plan was to supply him with a pair of donated +12.0 aphakic spectacles. The optic nerve showed 8/10 cupping, and he had moderate constriction of his visual field on

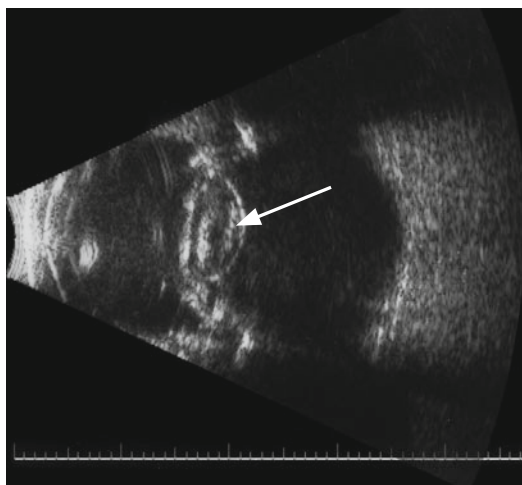

FIG. 1 B-scan of intumescent lens (arrow)

confrontation testing. He was very happy with the result and returned to his island. He encouraged his visually impaired friends to make the journey to the capital the following year when the volunteer team would return.

Eyes with a history of trauma are sometimes subject to increased intraocular pressure with resultant optic nerve damage. The B-scan can be helpful in detecting optic nerve cupping when it is moderately severe (greater than 0.7 cup-to-disc ratio). It is helpful to view the nerve head in different probe positions (vertical, horizontal, and longitudinal) to find which best displays the optic cup.

# Case Study 192

## Advanced Optic Nerve Cupping

A 52-year-old Ethiopian woman gave a vague history of some sort of injury to her left eye several years ago. She had intermittent episodes of pain in this eye, and the vision had gradually dropped to light perception. Examination found vision in the right eye of 20/30 and in the left of bare light perception. Her intraocular pressure was difficult to measure in the left eye because of corneal edema and scarring. This prevented a view of the fundus.

B-scan with a horizontal axial view showed marked cupping of the optic nerve consistent with advanced glaucomatous nerve damage (Fig. 1). She was informed that there was no hope for vision in that eye.

Intraocular tumors may present in late stages with severe morbidity. Some intraocular tumors have a different incidence in developing countries than those in the Western nations. Malignant melanoma is the most common intraocular tumor in Caucasian races and is rare in people of darker skin pigmentation. Poorer areas of the world have a higher rate of ocular invasion by metastatic and secondary neoplasms due to failure to treat the primary tumors at early stages when their spread can

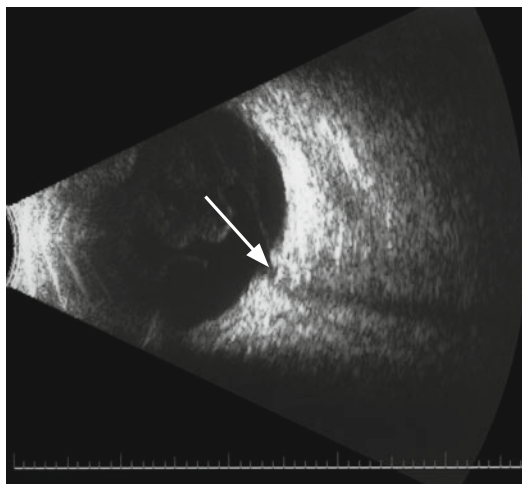

FIG. 1 B-scan of advanced cupping of the optic nerve (arrow)

be more readily controlled. Retinoblastoma is the most common intraocular tumor of children throughout the world, but it presents in more advanced stages in less technologically developed areas.



# Case Study 193

## Retinoblastoma

TY is a 2-year-old Bolivian child who was noted by her parents to progressively cross her eyes since she was 6 months old. A local health station nurse told them that she would “grow out of it.” Her left eye later became red much of the time, and the “pupil began to appear a different color than the other eye.” She was seen at the local clinic, and the parents were given some eyedrops for infection and told to bring her back if things got worse.

She was brought into a screening clinic set up by a group of volunteer ophthalmologists from the USA. Her left eye had an esotropia of 50 prism diopters and would not fix on a picture target. The pupil had a white reflex, and she was suspected to harbor an intraocular mass.

Echography of the right eye revealed a large mass lesion that filled most of the globe, and calcium deposits were detected on A- and B-scan (Fig. 1). A small peripheral calcified mass was noted in the temporal periphery of the left eye (Figs. 2 and 3). The diagnosis of a bilateral retinoblastoma was made, and the child was scheduled for enucleation of the right eye with the intent to remove as much of the optic nerve as possible. MRI imaging was not available to evaluate the nerve or CNS for invasion by tumor. A-scan measurements of the optic nerve were performed and were within normal limits, but microscopic invasion by tumor could not be ruled out. She was referred to the oncology center of a government hospital for chemotherapy in an attempt to preserve the left eye. She was told to return in 6 months for repeat clinical examination and ultrasound of the left eye to evaluate the status of the tumor.

There is a long differential diagnosis of lesions besides retinoblastoma that can cause leukocoria. Several of the more important ones can only

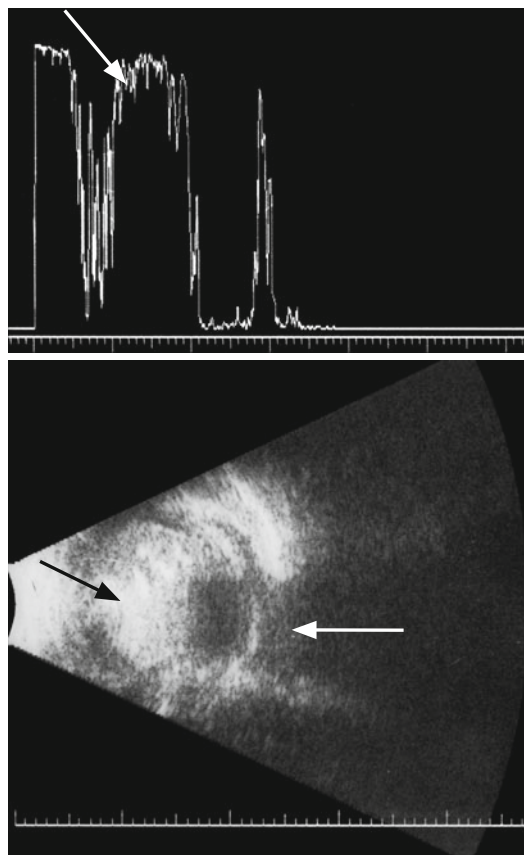

FIG. 1 *Top*: A-scan of large retinoblastoma (arrow). *Bottom*: B-scan of tumor (first arrow) with scleral and orbital shadowing (second arrow)

be accurately diagnosed by echography. The correct diagnosis can direct appropriate treatment and spare a child unnecessary surgery in such cases.



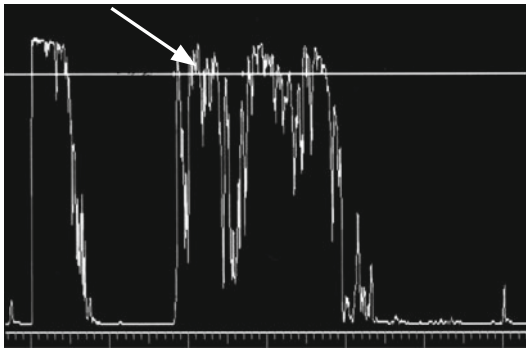

FIG. 2 A-scan of small retinoblastoma (*arrow*)

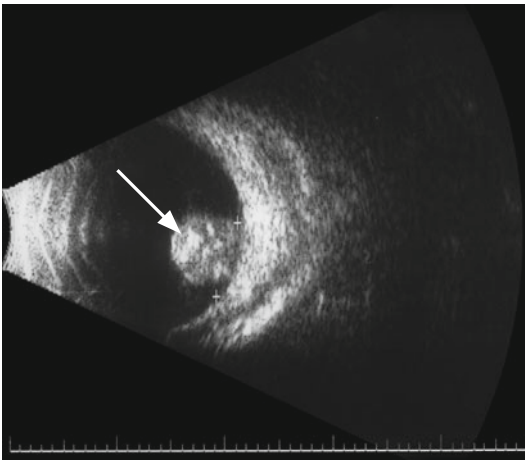

FIG. 3 B-scan of tumor (*arrow*)

# Case Study 194

## Persistent Hyperplastic Primary Vitreous

MA is an 18-month-old Honduran male who was noted to have a white pupil reflex in the right eye when a photograph was taken by a visiting relative. He was taken to the local clinic where a probable tumor in the eye was diagnosed, and he was referred to the eye department of a government hospital in the capital city, 100 miles away.

He was seen in the eye clinic and the diagnosis of retinoblastoma was made, and the child was scheduled for enucleation the next day by one of the ophthalmology residents. A visiting team from an international volunteer group was asked to see the child just prior to surgery. Echography revealed a retrolental opacity with a moderate stalk going back to the optic disc (Fig. 1). The diagnosis of persistent hyperplastic primary vitreous (PHPV) was made, and it was suggested that enucleation be cancelled and a lensectomy/vitrectomy be performed instead. The parents were told that this eye would never see well, but without surgery it would probably become blind and painful and have to be removed.

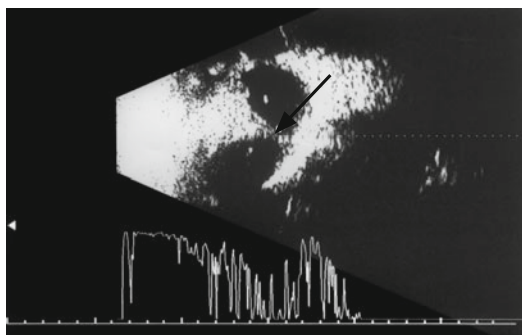

FIG. 1 B-scan of persistent hyperplastic primary vitreous with stalk (arrow)

The limited clinical signs in orbital disease make it difficult to be certain about a specific diagnosis. Often only a long differential diagnosis is possible. Patients may present in advanced stages of orbital disease. Treatment options are usually limited based on what is locally available, such as basic antibiotics, prednisone, and topical beta blockers.

# Case Study 195

## Graves' Disease

A 34-year-old Indonesian man had a 2-year history of prominence, redness, and irritation of his right eye. He had been treated with prednisone during this time with doses varying from 80 mg a day initially to 20 mg when the process seemed less severe. He had not been evaluated for osteoporosis, ulcers of the stomach, tuberculosis, or diabetes during this time. He had a striking Cushingoid appearance to his facies. Ocular examination showed exophthalmometry measurements of 25 mm OD and 21 mm OS. There was moderate conjunctival injection and chemosis of the right eye. His vision was 20/40 OD and 20/25 OS with a 2+ posterior subcapsular cataract noted on the right. Intraocular pressure measured 21 mm OD and 20 mm OS. Fundus examination showed a cup-to-disc ratio of 5/10 OD and 4/10 OS. Various ophthalmology residents had followed him in the clinic over the 2-year period with the diagnosis of orbital pseudotumor. A plain film skull x-ray had been obtained at one time that was interpreted as normal by the radiologist.

A diagnostic echography unit was donated to the hospital, and a training course was set up. This patient was brought in for echographic examination. The A-scan revealed marked thickening of all of the extraocular muscles bilaterally with medium-to-high irregular reflectivity (Fig. 1). B-scan revealed abnormal thickening of the superior rectus/levator complex bilaterally.

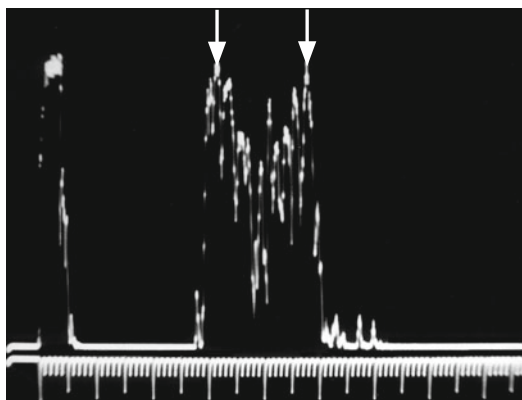

FIG. 1 A-scan of thickened extraocular muscle (arrows)

The diagnosis of Graves' disease was made, and the patient was sent for thyroid testing. His basic thyrotropin level was normal, but antithyroid antibody testing was not done. He was advised to begin tapering his prednisone with the goal to lower the dose to physiologic levels within 3 months. He was given the treatment options of orbital radiation or an injection of Kenalog into the orbital tissue.

There are often very limited resources to address paraocular and orbital problems. CT and MRI scanners may be found in the major cities with limited access by much of the population because of expense and travel distance. Plain film x-rays are more readily available but are of limited value in orbital diagnosis.

# Case Study 196

## Orbital Pseudotumor

A 41-year-old man was seen as part of the ultrasound training course given by a visiting volunteer team to the university hospital in Jakarta, Indonesia. He gave a history of “a big right eye with some aching for several weeks.” Examination showed 8 mm of proptosis of that eye with 3+ conjunctival injection and chemosis. The vision was measured at 20/70 OD and 20/25 OS. The left eye appeared normal on clinical examination. A plain film x-ray of the orbits was read as normal. He was diagnosed with an orbital tumor and was in the process of being referred to another city for orbital biopsy.

Echography revealed low-reflective thickening of several extraocular muscles, increased subtenon’s lucency, and a well-outlined low-reflective lesion in the mid-orbit (Figs. 1 and 2). These findings were consistent with orbital pseudotumor, and high-dose steroids were started after a chest x-ray and blood glucose tests were performed. He responded with rapid improvement in the proptosis and inflammatory signs.

Inflammatory conditions of the orbital and peri-orbital area are often not treated by anti-inflammatory medications in the early stages and can progress to painfully debilitating problems.

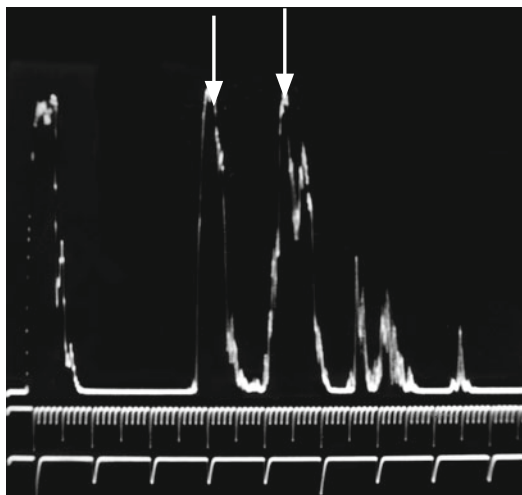

FIG. 1 A-scan of orbital pseudotumor (arrows)

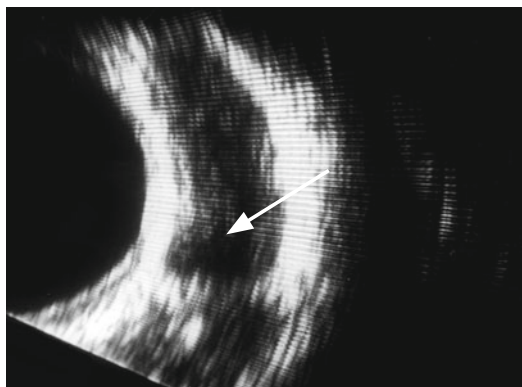

FIG. 2 B-scan of lesion (arrow)

# Case Study 197

## Orbital Myositis

A 43-year-old Mongolian woman had intermittent pain and swelling around her left eye for over a year. The symptoms had recently increased to the point that she was constantly in pain. She slept poorly at night and was not able to perform her household and childcare chores during the day. She had taken aspirin intermittently without relief of her symptoms. She presented to the government hospital outpatient clinic and was given a supply of ibuprofen. This lessened her pain somewhat, but she was generally incapacitated and sought help at a facility in another city. Examination in the eye department showed marked temporal conjunctival and episcleral injection of the left eye with mild lid swelling. The vision was reduced to 20/60 in that eye, while the right eye was measured at 20/30. She had a 10-prism diopter left esotropia with increased pain on looking to the left. Slit-lamp examination of the left eye showed a clear cornea and a deep anterior chamber with mild flare but no cells. Fundus examination showed a clear vitreous cavity and some possible thickening of the temporal retinochoroidal layer.

Echography revealed moderate thickening of the sclera and some increased lucency of subtenon's space. The left lateral rectus muscle was thickened near its attachment to the globe and posteriorly (Fig. 1). The diagnosis of a lateral rectus myositis with adjacent scleritis was made, and she was started on high-dose oral steroids with rapid resolution of her symptoms.

Some orbital problems, such as cystic lesions, are amenable to simple surgical incision and drainage. These procedures often do not require the technology and trained personnel as would be necessary for more complex procedures. Ultrasound may be useful in such situations both by enabling a correct diagnosis and by guiding needle aspiration of the lesion.

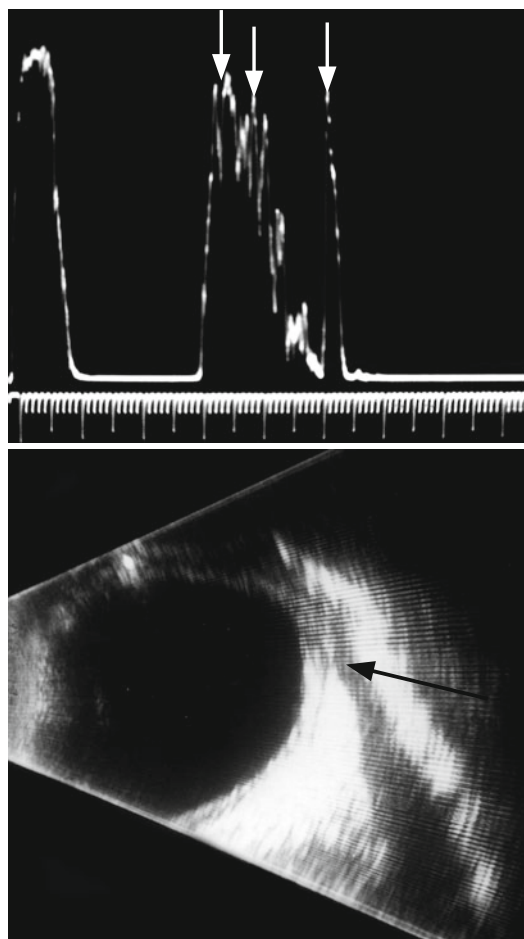

FIG. 1 *Top*: A-scan of thickened sclera (*first arrow*) and muscle belly (*second and third arrows*). *Bottom*: B-scan of tendon (*arrow*)

# Case Study 198

## Orbital Lymphangioma

A 10-year-old child presented at a large teaching hospital with the sudden onset of painful proptosis of her left eye that started several days previously. The parents gave a history of several episodes of less extreme protrusion of the globe that had occurred several times over the past 2 years but had always resolved spontaneously without any medical treatment. Examination found 7 mm of proptosis of that eye with moderate subconjunctival hemorrhage and several hemorrhagic cysts under her upper eyelid. There was firm resistance to retropulsion of the globe. The vision was normal as was the intraocular pressure. The fundus examination was unremarkable. Extraocular movements were full.

Echography demonstrated a diffuse multicystic orbital lesion with large retrobulbar low-reflective cysts (Figs. 1 and 2). The findings were consistent with a spontaneous bleed into an orbital lymphangioma. The tumor was too extensive for a total resection, but the largest cyst appeared amenable to needle aspiration under ultrasound guidance.

The aspiration was performed the next day, and 5 cc of blood was removed with marked reduction of the proptosis. The parents were instructed that this procedure could be repeated if the symptoms recurred.

Pathology of the paranasal sinuses is common in developing areas. It is often untreated and can reach advanced stages before care is sought. This can be a source of significant morbidity. Plain film x-rays can be of some value, but significant problems can be missed because of the limited resolution.

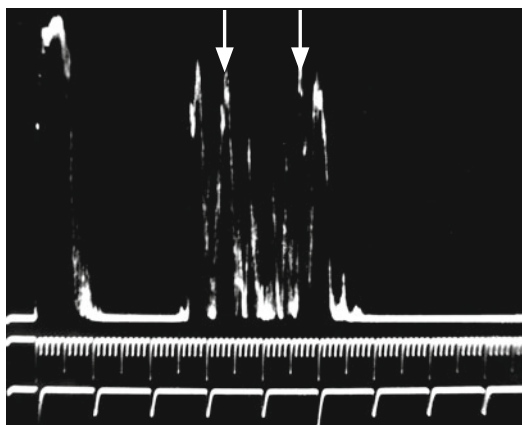

FIG. 1 A-scan of bleed into lymphangioma (arrows)

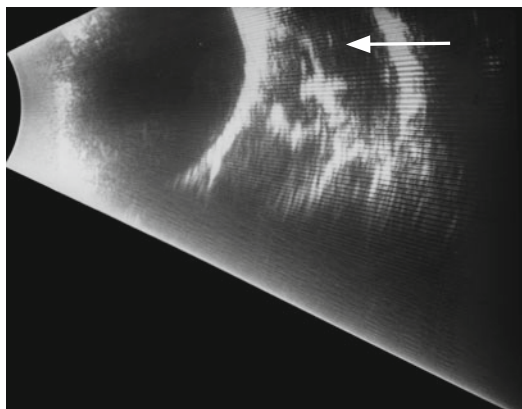

FIG. 2 B-scan of lesion (arrow)

# Case Study 199

## Mucocele

CA is a 43-year-old woman with a history of progressive proptosis and downward displacement of her right eye over several years. She complained of minimal discomfort and was not aware of double vision. Clinical examination found proptosis of that eye of 7 mm and hypoglobus of 5 mm compared to the left. She brought a copy of an x-ray with her that had been obtained about a year previously, but it did not demonstrate the cause of her problem. There was mild opacification of her right maxillary sinus but no other evident sinus abnormalities.

A-scan revealed a low-reflective orbital lesion in the right superior nasal orbit with a sudden drop-off in the orbital bone spike consistent with a bone defect. The echo signals behind this defect were low to medium and slightly irregular (Fig. 1). These findings were highly consistent with a frontal ethmoidal mucocele. The patient was informed that a team of otolaryngologists would be in the area in 9 months and that arrangements would be made for them to remove the mucocele if that was her desire.

Sinus-related paraocular problems can be easily detected by echography with appropriate treatment by inexpensive antibiotics that are available in even the poorest of areas.

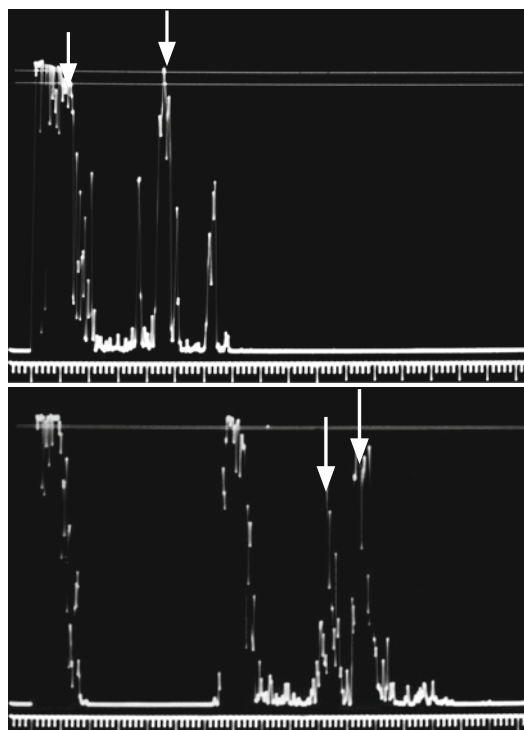

FIG. 1 *Top*: paraocular A-scan of orbital component of mucocele (arrows). *Bottom*: transocular A-scan of mucocele with bone defect (arrows)



# Case Study 200

## Sinusitis

TI is a 13-year-old girl who presented to a screening clinic with moderate swelling of her right upper and lower eyelids. She was quite uncomfortable and had gotten worse over 2 weeks. Examination found 2+ lid edema and erythema on the right with normal appearance of the globe and a full range of extraocular movements.

A-scan revealed marked signals from the right ethmoid and maxillary sinuses with less significant spikes on the left side (Fig. 1). The diagnosis of acute sinusitis was made, and she was started on Keflex and Sudafed with resolution of her symptoms over several days.

Sinus infections can have serious sequelae if not properly treated. They have the potential to be the source of intracranial infections. They can be the source of abscess formation subperiosteally or within the orbit.

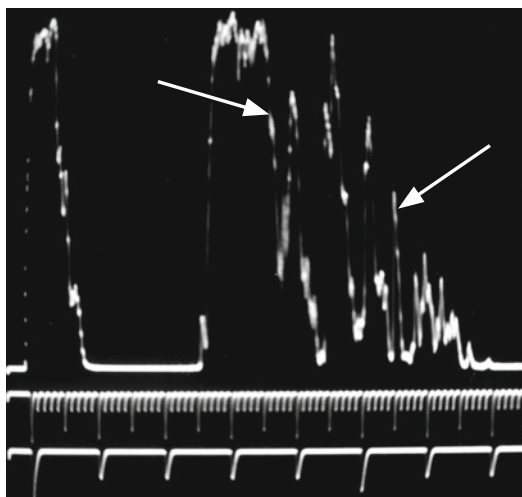

FIG. 1 A-scan of ethmoid sinus signals (arrows)

# Part VIII

## Echography in Developing Countries

Ophthalmic echography can play a unique role in the clinical practice of ophthalmology in emerging and developing countries. These areas often have limited access to imaging techniques, such as computed tomography (CT) and magnetic resonance imaging (MRI) scanning. The multiple obstacles to the utilization of these modalities for the average patient include cost, waiting time, travel distance, and cultural barriers. The availability of echography in the eye clinic can directly impact the quality of care in these countries.

Ocular and orbital pathology usually is not very different from that seen in more developed parts of the world, but it often presents at advanced stages that render diagnosis and treatment more difficult. It is common to encounter mature “white” cataracts, large corneal scars, advanced glaucoma,

end-stage vitreoretinal pathology, and marked proptosis. Such conditions have often been present without treatment for long time periods because of the lack of medical resources in the local area.

Eye trauma with concussive or penetrating injuries is frequently not treated in a timely fashion, which can result in globe abnormalities that preclude adequate visualization of the posterior segment. The potential to enhance the patient’s quality of life with available resources is inversely proportional to the complexity of the pathology. Ultrasound can rapidly screen out those who are not realistic candidates for therapeutic intervention such as those with mature cataracts which mask pathology such as retinal detachment. The patient can be advised as to his prognosis after an echographic examination that takes only a few minutes to perform.

---

This part contains video segments that can be found by accessing the following link: <http://www.springerimages.com/videos/978-1-4614-7081-6>.

# Case Study 201

## Subperiosteal Abscess

MH is a 15-year-old Honduran girl who complained of headaches and pressure around her eyes for more than a year. Her parents noted intermittent lid swelling that resolved spontaneously, but the episodes of pain and swelling were lasting longer and seemed more severe. She had been taken to the local clinic and given penicillin tablets by a health worker. This had provided some relief for a few weeks, but the symptoms recurred.

She complained of severe pain around her left eye that was made worse when she looked left and right. She was taken to a government hospital and referred by the triage nurse to the eye clinic. Examination found moderate lid edema on the left and nasal conjunctival injection. Visual acuity was normal in both eyes with unremarkable slit-lamp and fundus examinations.

Plain film x-rays were read as normal. Echography revealed a sharply outlined low-reflective area in the superior orbit (Figs. 1 and 2). This was interpreted as consistent with a subperiosteal abscess. She was taken to the operating room with a surgical team comprised of an ophthalmologist and otolaryngologist for drainage of the abscess. IV antibiotics had been started preoperatively and were continued for several days afterwards. Repeat ultrasound showed resolution of the subperiosteal infiltrate.

In developing countries, ultrasound has the dual benefit of screening out ocular problems before limited resources are depleted in their evaluation and directing the most appropriate and cost-effective therapy.

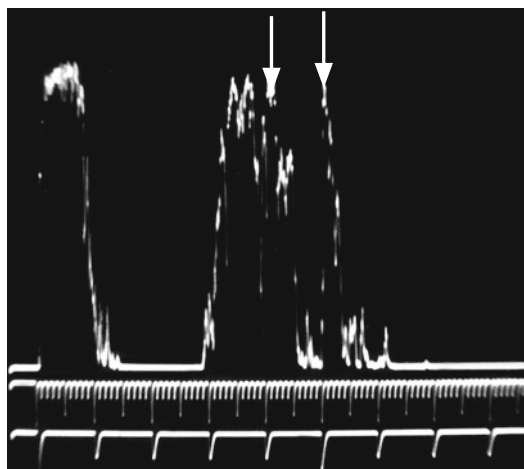

FIG. 1 A-scan of subperiosteal abscess (arrows)

FIG. 2 B-scan of abscess (arrow)

# Part IX

## Summary

# Summary

## Intraocular Disease

### Intraocular Tumors

#### *Choroidal Melanoma*

##### A-scan features:

- Solid-surface spike
- Low to medium internal reflectivity
- Regular internal reflectivity
- Spontaneous vascularity

##### B-scan features:

- Dome or mushroom shape



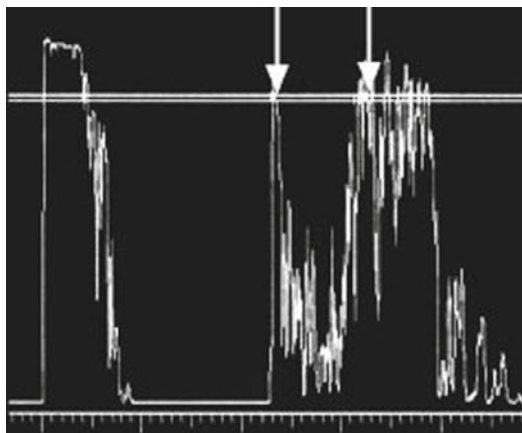

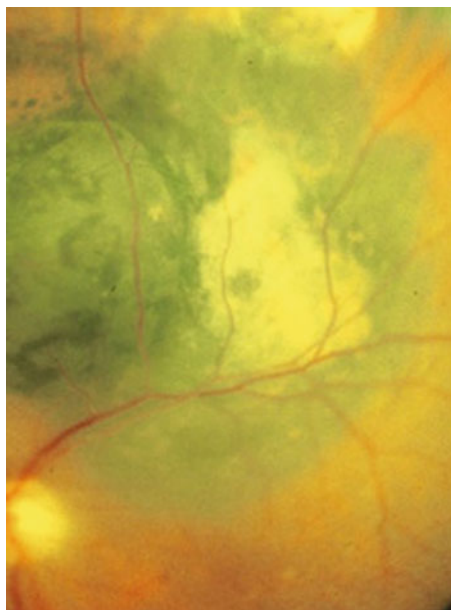

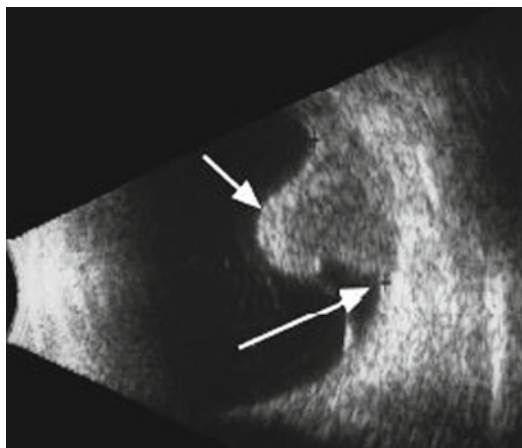

This chapter contains video segments that can be found by accessing the following link: <http://www.springerimages.com/videos/978-1-4614-7081-6>.

### *Choroidal Hemangioma*

#### A-scan features:

- Solid-surface spike
- Medium to high internal reflectivity
- Regular internal reflectivity (seesaw or up and down structure)

#### B-scan features:

- Dome shape



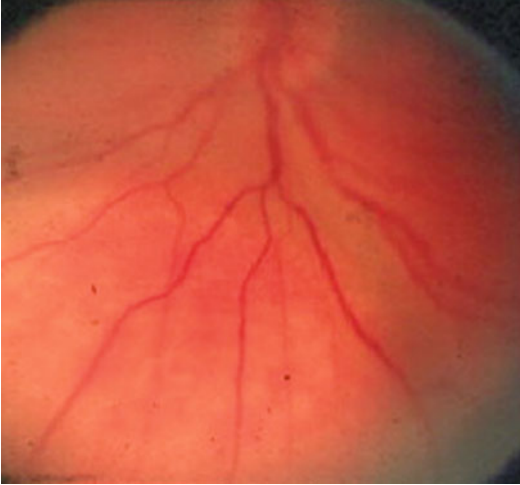

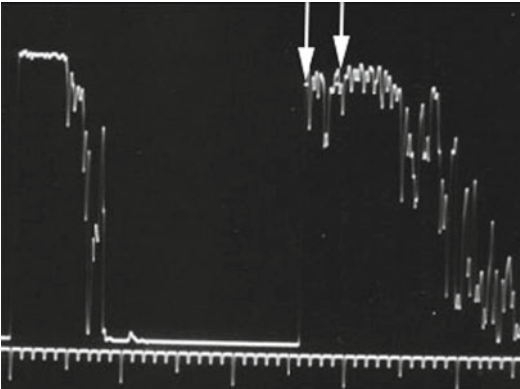

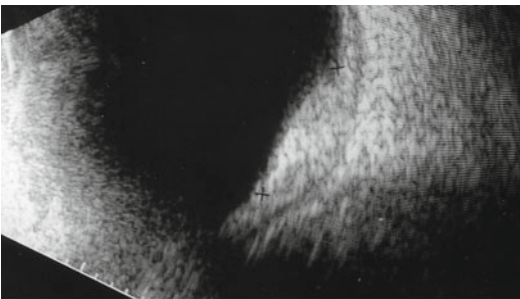

### *Choroidal Metastasis*

#### A-scan features:

- Solid-surface spike
- Low to high internal reflectivity
- Irregular internal reflectivity

#### B-scan features:

- Irregular shape



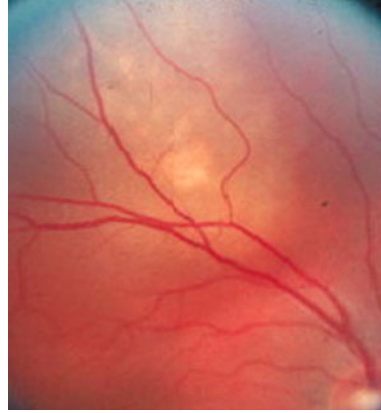

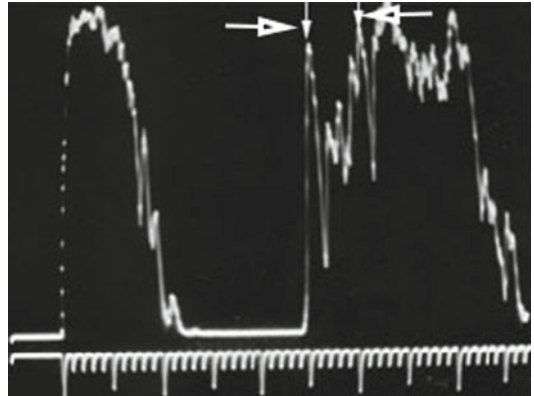

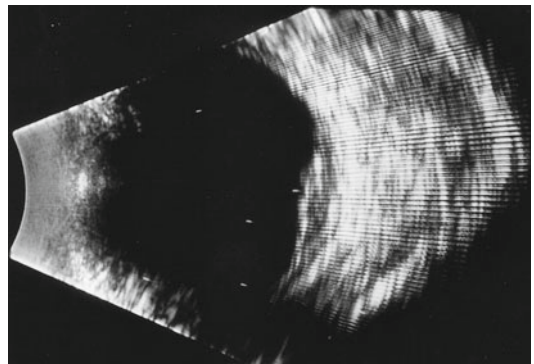

*Choroidal Nevus*

## A-scan features:

- Solid-surface spike
- High internal reflectivity
- Regular internal reflectivity
- Thickness <2.5 mm

## B-scan features:

- Slightly elevated

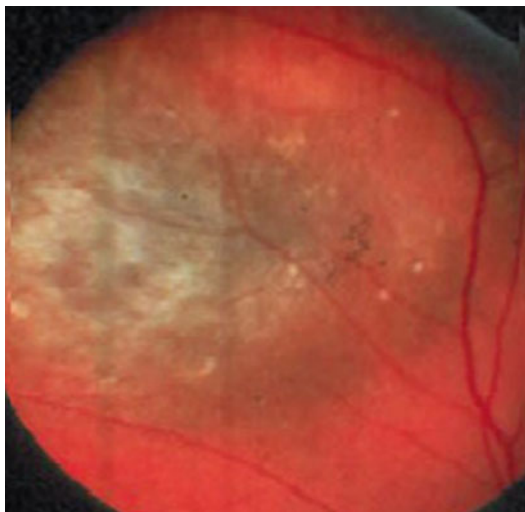

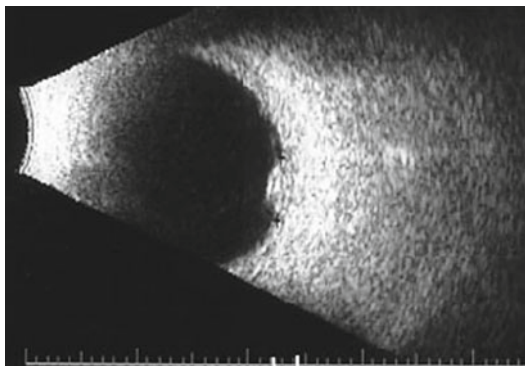

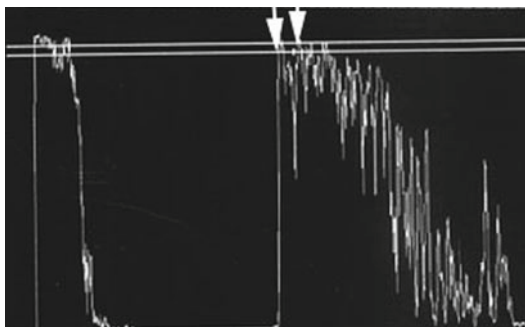

*Choroidal Osteoma*

## A-scan features:

- Solid-surface spike
- Very high internal reflectivity

## B-scan features:

- Echo dense (calcium)





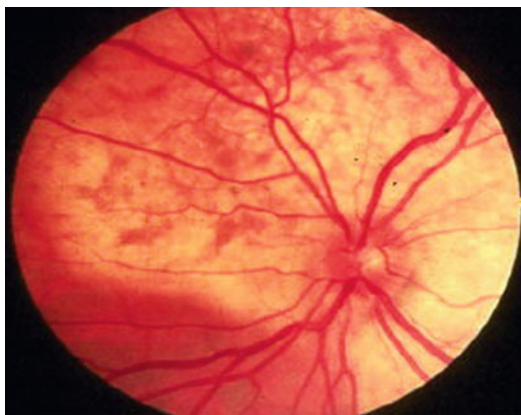

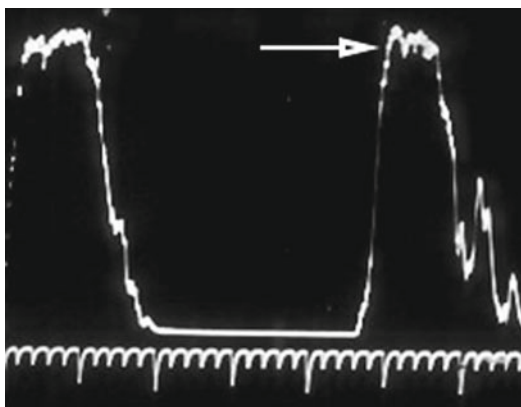

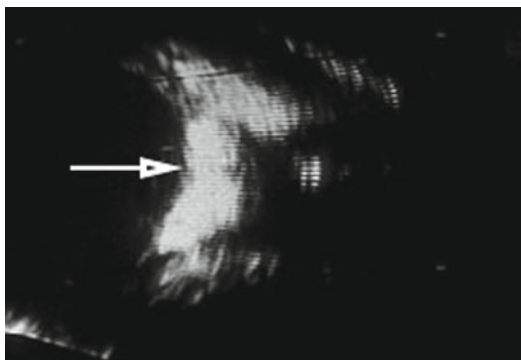

*Retinoblastoma*

## A-scan features:

- Solid-surface spike
- High internal reflectivity
- Irregular internal reflectivity

## B-scan features:

- Point-like or clumped echo
- Densities (calcium)



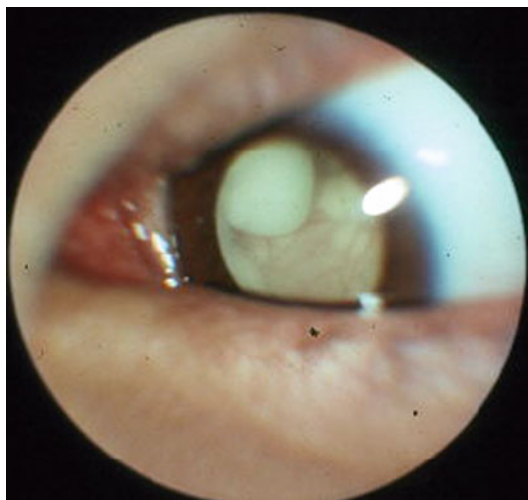

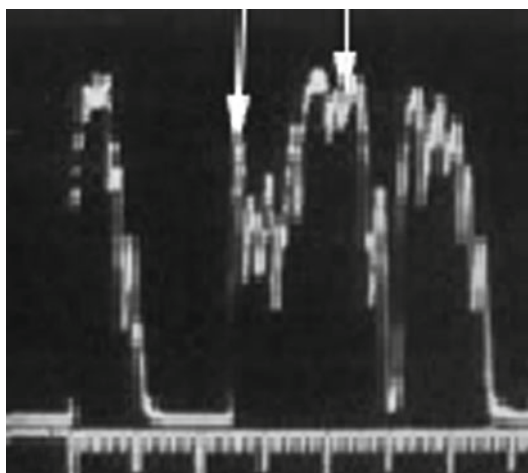

*Diktyoma (Medulloepithelioma)*

## A-scan features:

- Solid-surface spike
- Medium to high internal reflectivity
- Irregular internal reflectivity

## B-scan features:

- Solid lesion on immersion scan



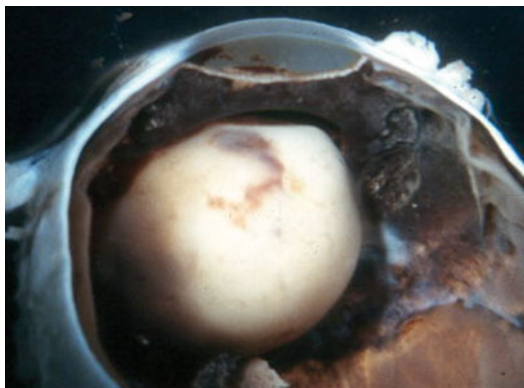

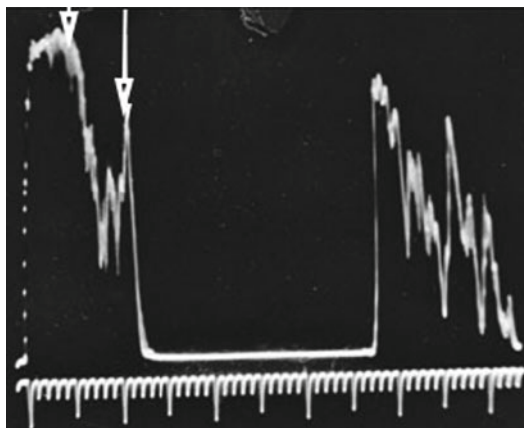

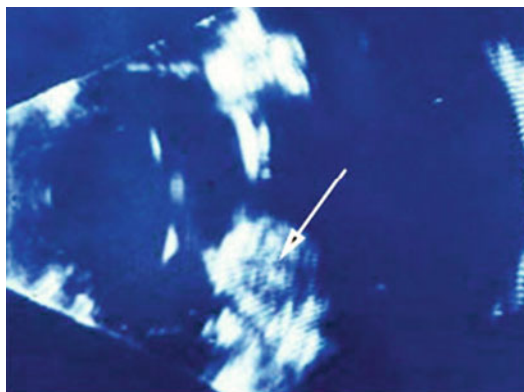

## Vitreoretinal Membranes

### *Retinal Detachment*

#### A-scan features:

- Reflectivity 100 % of initial spike
- Reflectivity stays high in periphery
- 6- to 15-db difference in maximal height versus scleral height

#### B-scan features:

- Attachment to optic disc
- Mobility: stiff and “tethered”



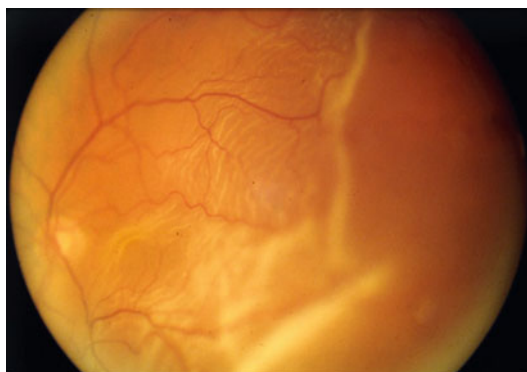

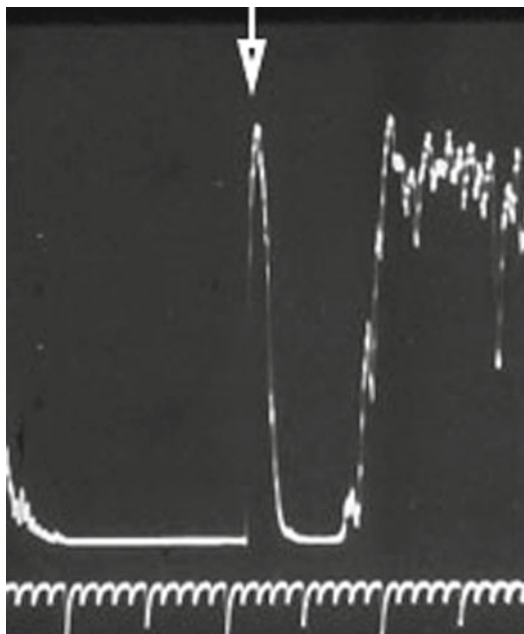

*Posterior Vitreous Detachment*

## A-scan features:

- Reflectivity <100 % of initial spike
- Reflectivity decreases in periphery
- 20-db difference in height versus scleral height

## B-scan features:

- Not attached at optic disc but may attach at parapapillary area
- Weiss ring (arrow)
- Mobility: fluid-like



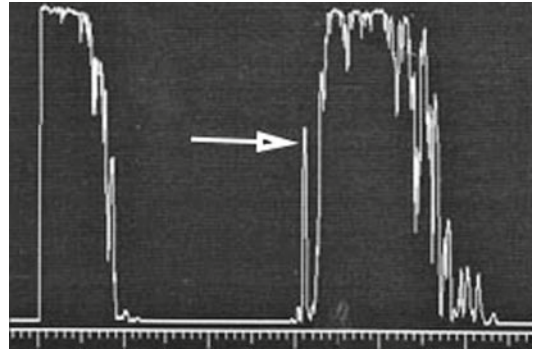

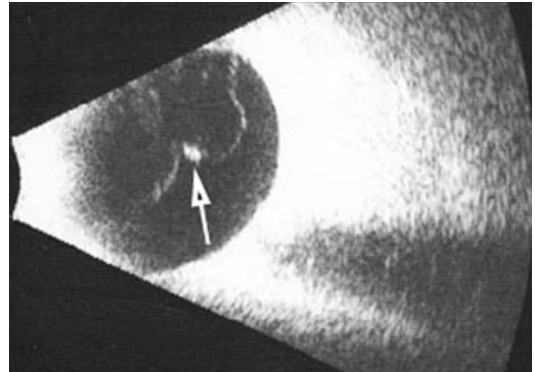

### *Choroidal Detachment*

#### A-scan features:

- Reflectivity 100 % of initial spike
- Double peaked (arrow)
- Reflectivity stays high in periphery
- 6- to 15-db difference in maximal height versus scleral height

#### B-scan features:

- Not attached at optic disc but may attach at parapapillary area
- Smooth dome shaped
- Scalloped when 360° detachment



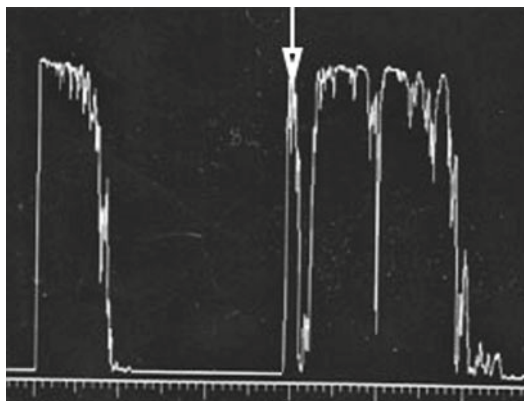

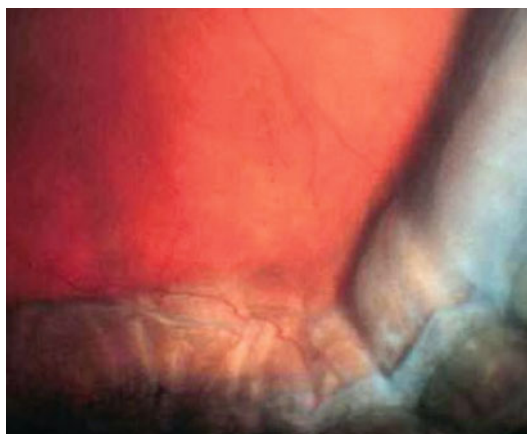

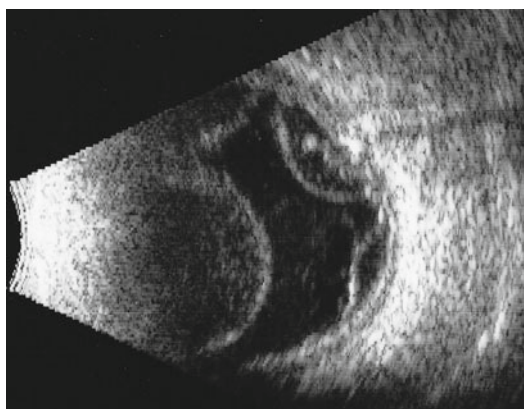

## Orbital Disease

### Orbital Tumors: Vascular

#### *Cavernous Hemangioma*

##### A-scan features:

- Decreases in size on compression
- Spike height: medium to high
- Reflectivity: “seesaw”
- Vascularity: slow venous
- Sound attenuation: medium

##### B-scan/radiologic features:

- Shape: encapsulated and oval to round





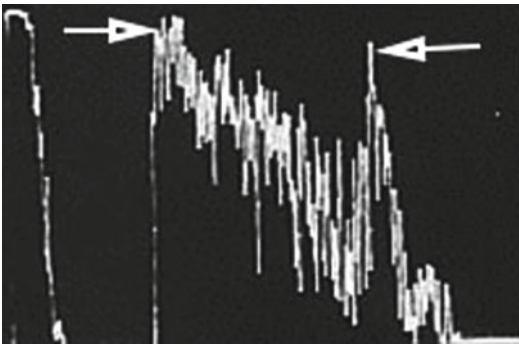

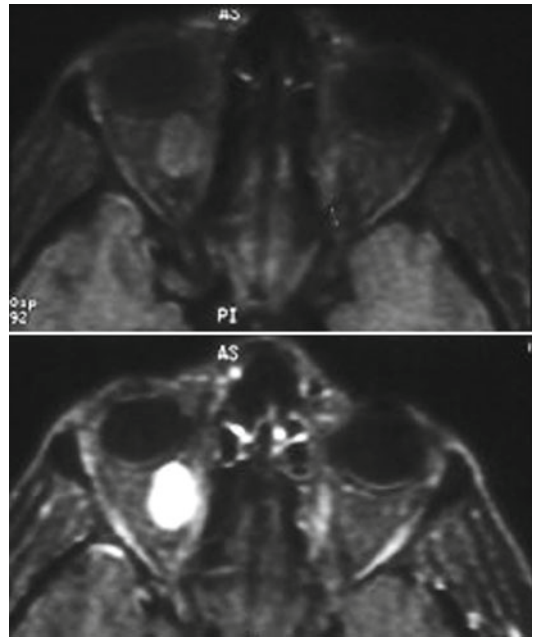

### *Hemangiopericytoma*

#### A-scan features:

Consistency: firm to compression  
 Spike height: low to medium  
 Reflectivity: "seesaw"  
 Vascularity: 0 to 1+  
 Sound attenuation: low to medium

#### B-scan/radiologic features:

Shape: well-outlined and oval to round



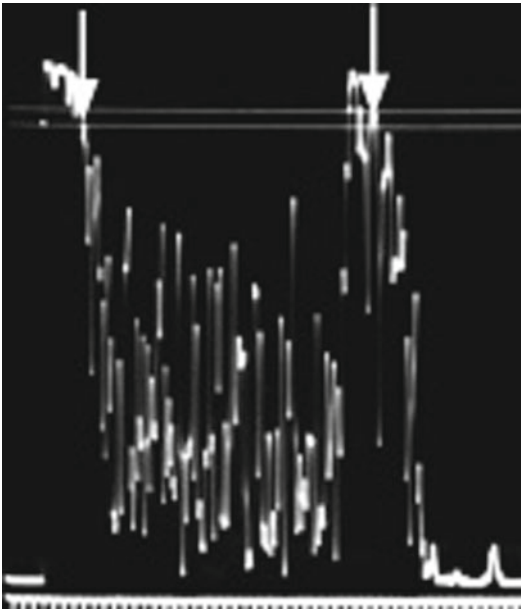

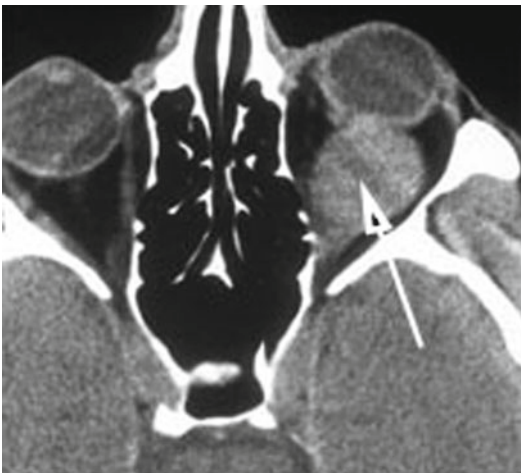

### *Capillary Hemangioma*

#### A-scan features:

Consistency: firm to compression  
 Spike height: low to high  
 Reflectivity: irregular  
 Vascularity: 4+ in arterial portion  
 Sound attenuation: low to medium

#### B-scan/radiologic features:

Shape: diffuse to contoured





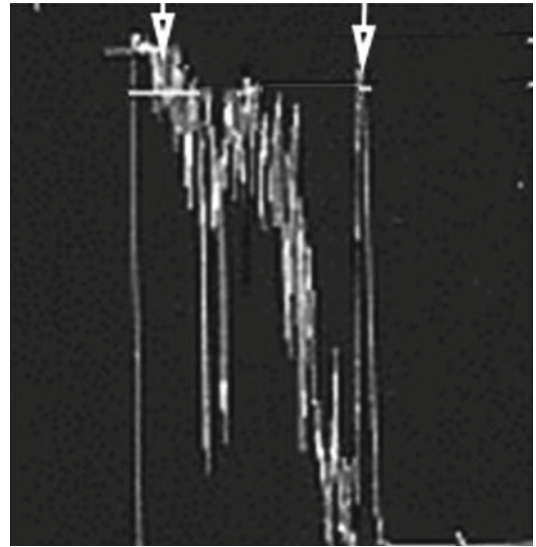

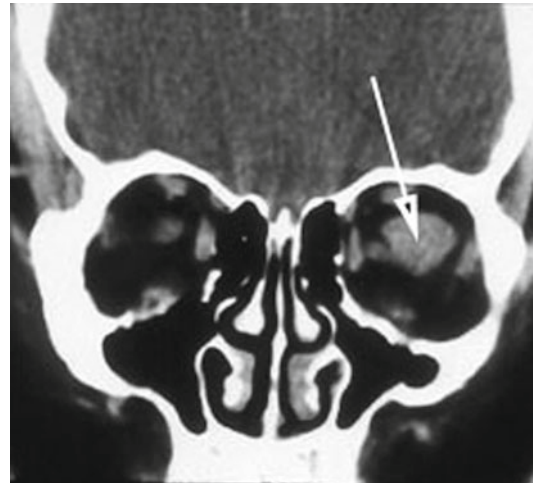

*Lymphangioma*

## A-scan features:

Consistency: generally soft firm with hemorrhage  
Spike height: low to medium  
Reflectivity: irregular multicystic  
Vascularity: minimal  
Sound attenuation: low to medium

## B-scan/radiologic features:

Shape: diffuse  
Multicystic



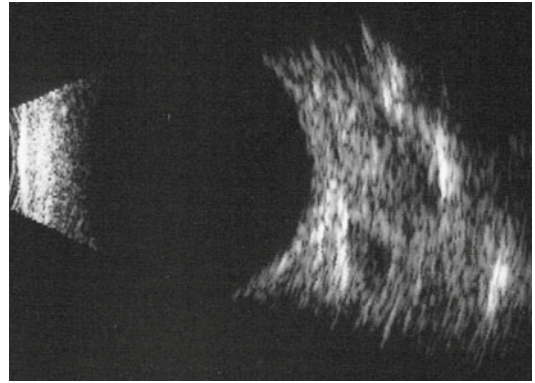

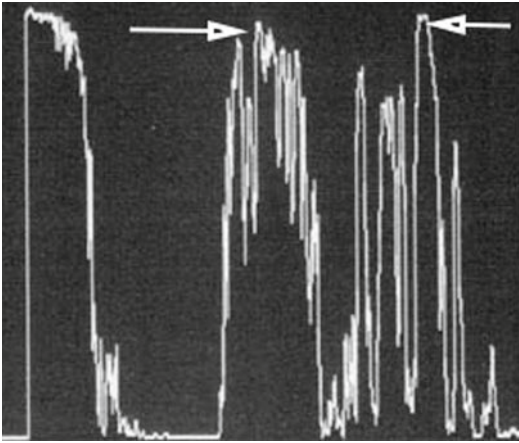

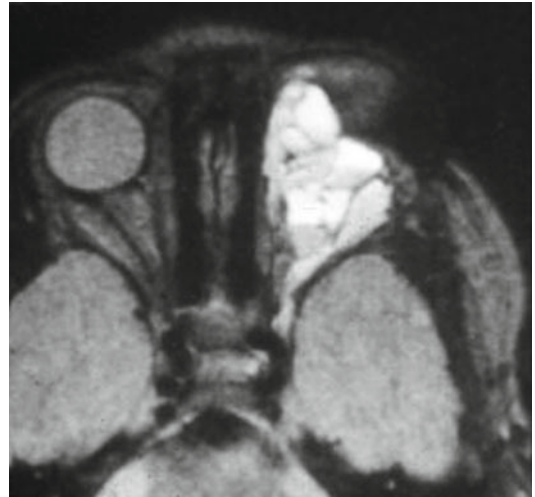

*Varix*

## A-scan features:

Consistency: soft  
Spike height: baseline to low  
Reflectivity: regular  
Vascularity: none  
Sound attenuation: low  
Expands on Valsalva maneuver

## B-scan/radiologic features:

Shape: ill-defined and loculated



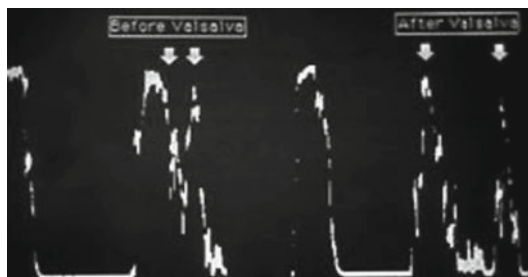

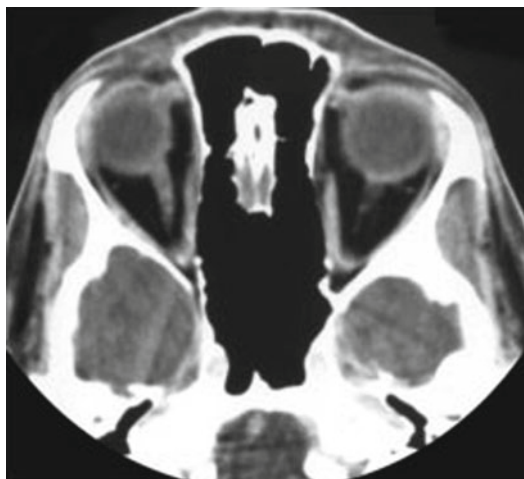

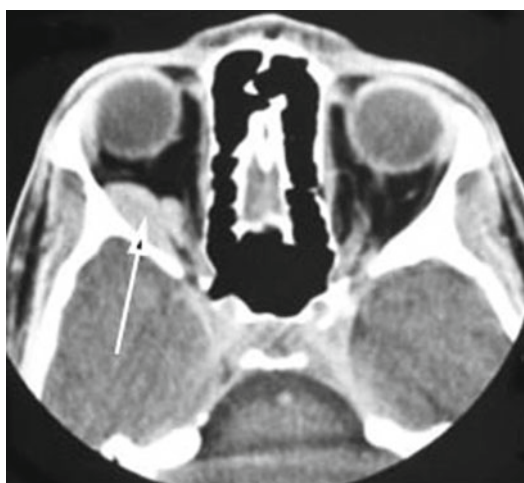

## Orbital Tumors: Optic Nerve

### *Glioma*

#### A-scan features:

Consistency: firm  
 Spike height: low to medium  
 Reflectivity: 1+ irregular  
 Vascularity: 1 to 2+  
 Sound attenuation: low

#### B-scan/radiologic features:

Shape: fusiform to globular



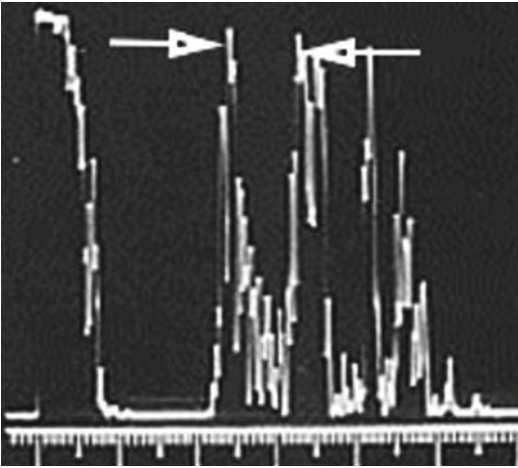

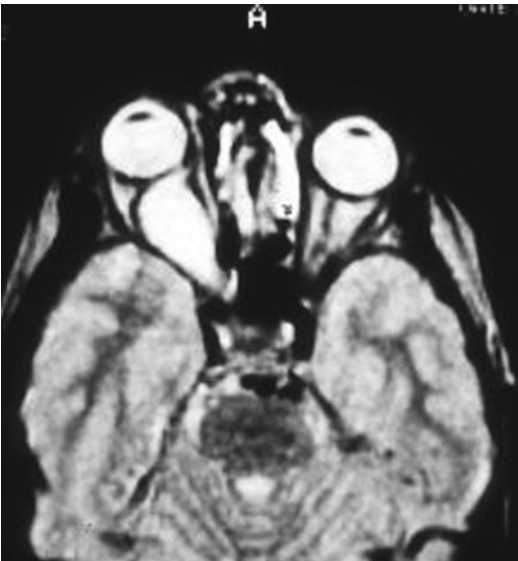

### *Malignant Glioma*

#### A-scan features:

Consistency: firm  
 Spike height: low to medium  
 Reflectivity: 1+ to 2+ irregular  
 Vascularity: 1 to 3+  
 Sound attenuation: low

#### B-scan/radiologic features:

Shape: contoured



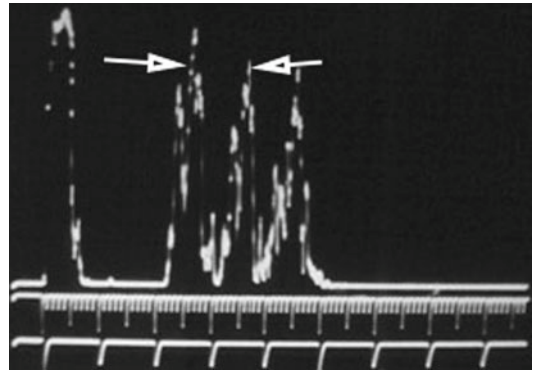

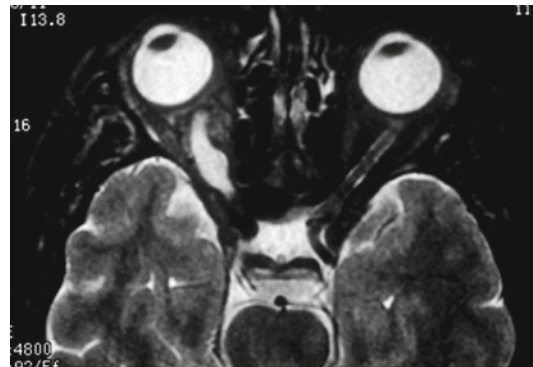

### *Meningioma*

#### A-scan features:

Consistency: firm  
Spike height: low to medium  
Reflectivity: 1+ to 2+ irregular  
Vascularity: 1 to 2+  
Sound attenuation: low

#### B-scan/radiologic features:

Shape: fusiform to globular



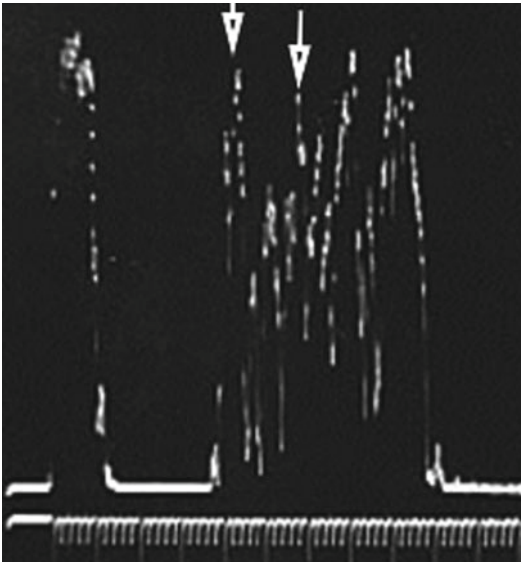

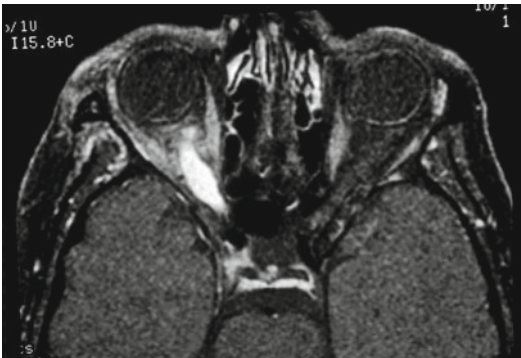

### Orbital Tumors: Nerves

#### *Schwannoma*

#### A-scan features:

Consistency: firm  
Spike height: low to medium  
Reflectivity: 1+ to 4+ irregular  
Vascularity: 0 to 1+  
Sound attenuation: medium

#### B-scan/radiologic features:

Shape: oval to round  
Cystic in some cases





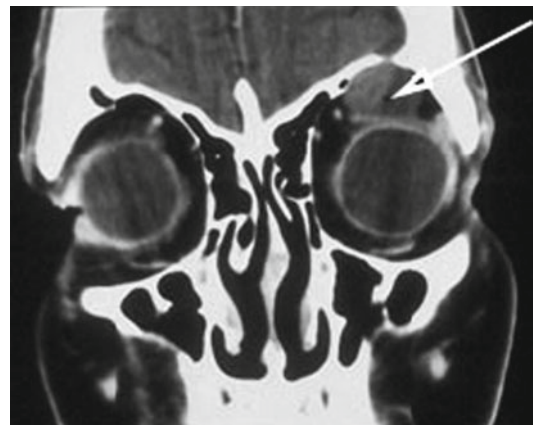

*Neurofibroma (Solitary)*

## A-scan features:

Consistency: soft to firm  
 Spike height: low to medium  
 Reflectivity: regular  
 Vascularity: 0 to 1+  
 Sound attenuation: low to medium

## B-scan/radiologic features:

Shape: oval to round well-outlined

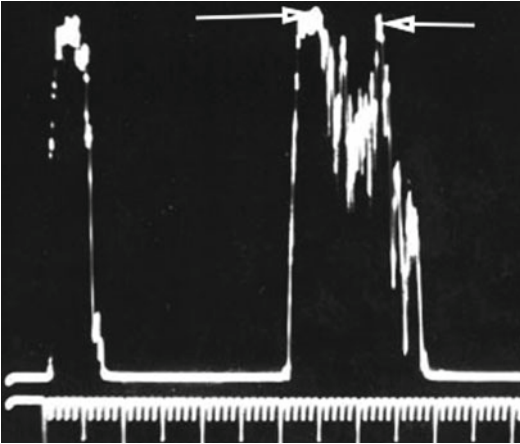

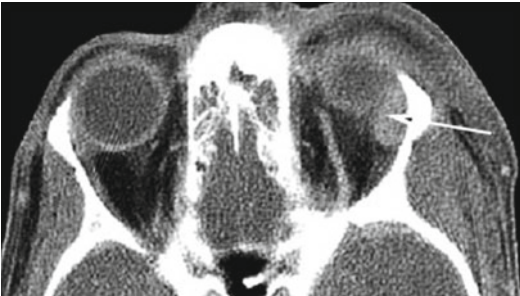

*Neurofibroma (Plexiform)*

## A-scan features:

Consistency: soft  
 Spike height: medium to high  
 Reflectivity: 3 to 4+ irregular  
 Vascularity: 1 to 2+  
 Sound attenuation: low

## B-scan/radiologic features:

Shape: ill-defined  
 Bone molding



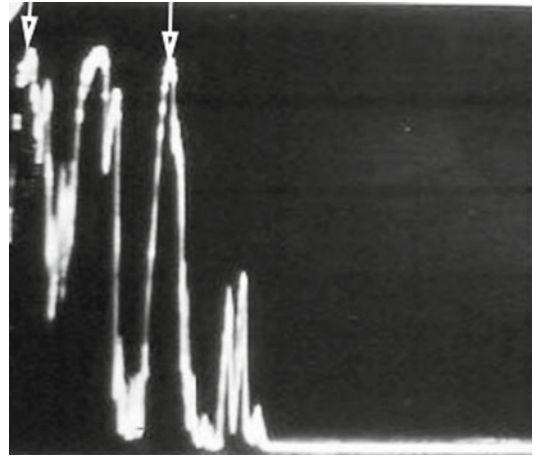

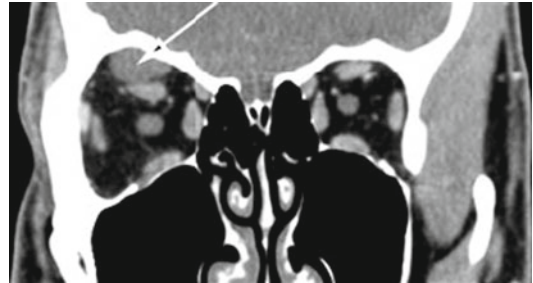

## Orbital Tumors: Lacrimal Gland

### *Pleomorphic Adenoma* (Benign Mixed Cell)

#### A-scan features:

- Consistency: firm
- Spike height: medium to high
- Reflectivity: regular
- Vascularity: 0 to 1+
- Sound attenuation: medium angle kappa

#### B-scan/radiologic features:

- Shape: oval well-defined



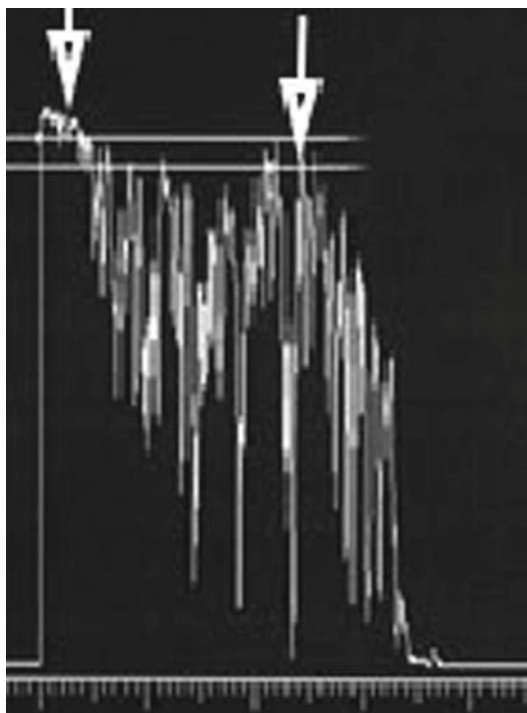

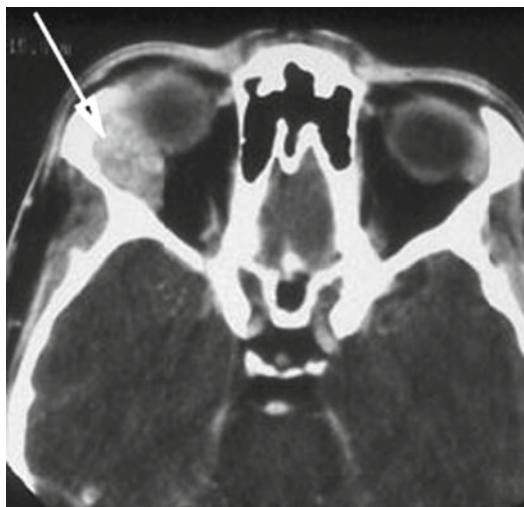

*Adenocystic Carcinoma*

A-scan features:

Consistency: firm  
Spike height: low to medium  
Reflectivity: 2 to 4+ irregular  
Vascularity: 0 to 1+  
Sound attenuation: medium

B-scan/radiologic features:

Shape: oval to nodular bone erosion



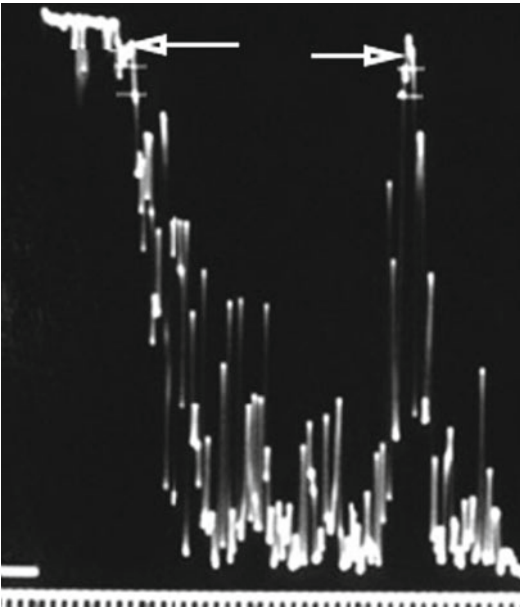

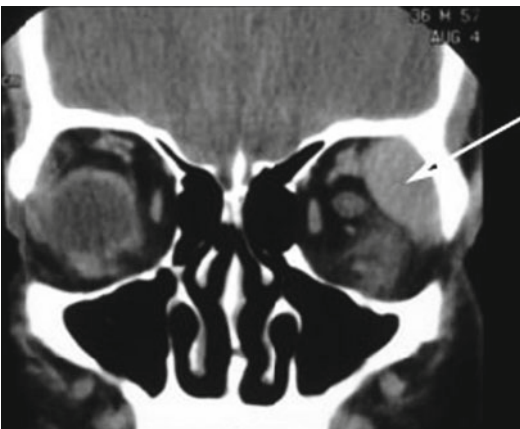

*Lymphoma of Lacrimal Gland*

A-scan features:

Consistency: firm  
Spike height: low to medium  
Reflectivity: 1+ irregularity  
Vascularity: 1 to 2+  
Sound attenuation: low

B-scan/radiologic features:

Shape: oval to round





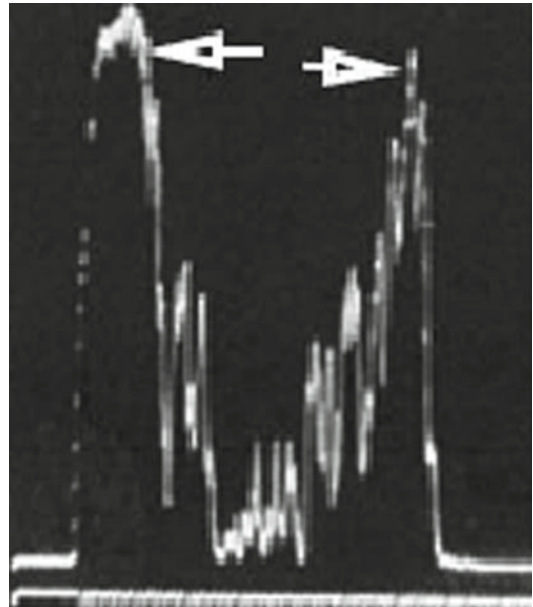

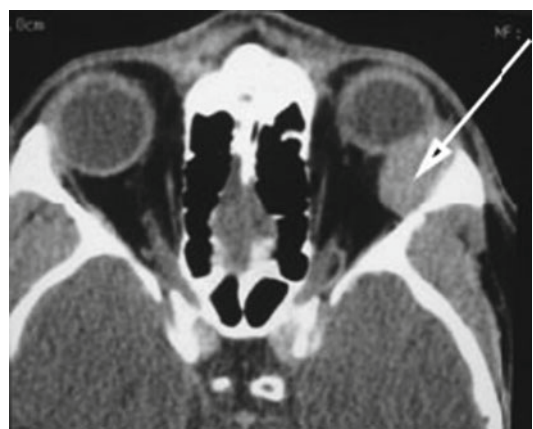

## Miscellaneous Orbital Tumors: Benign

### *Dermoid Cyst*

#### A-scan features:

Consistency: firm

Spike height: low to medium

Reflectivity: 0 to 3+ irregular

Vascularity: none

Sound attenuation: medium

#### B-scan/radiologic features:

Shape: oval to round encapsulated



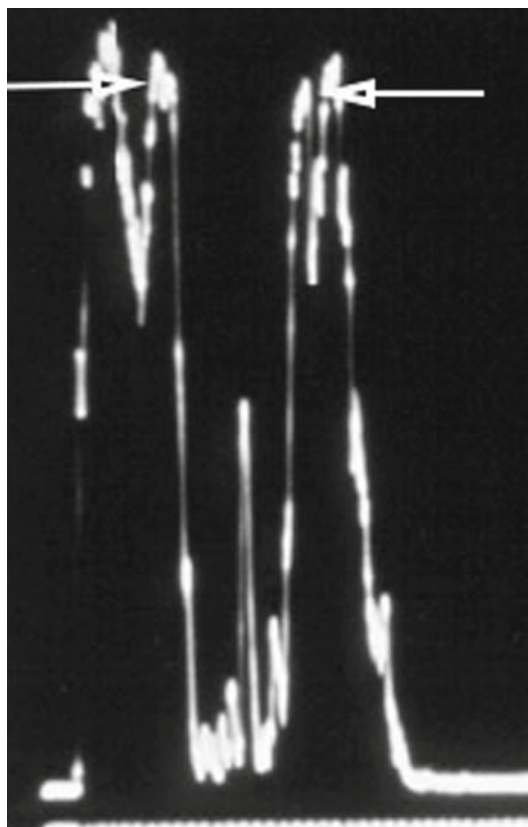

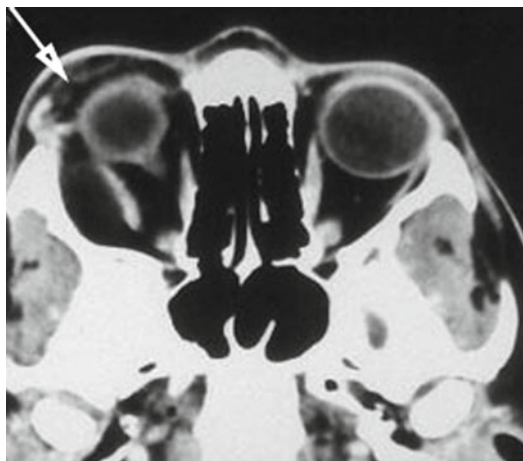

*Mucocele*

## A-scan features:

- Consistency: firm
- Spike height: low to medium “seesaw”<sup>1</sup>
- Reflectivity: 0 to 2+ irregular
- Vascularity: none
- Sound attenuation: low

## B-scan/radiologic features:

- Shape: oval to round contoured



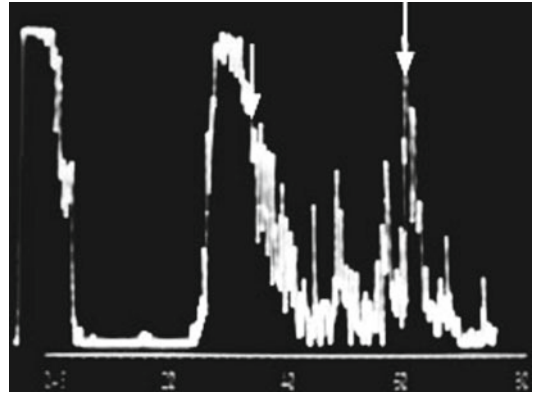

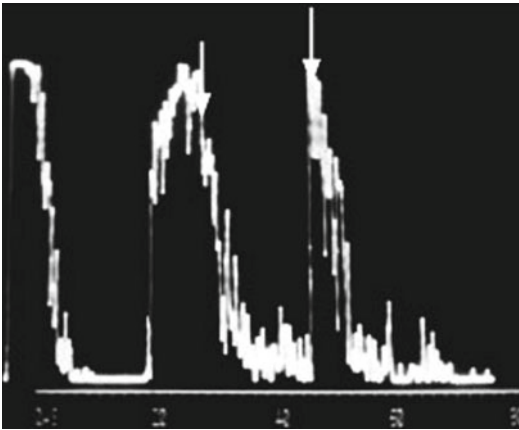

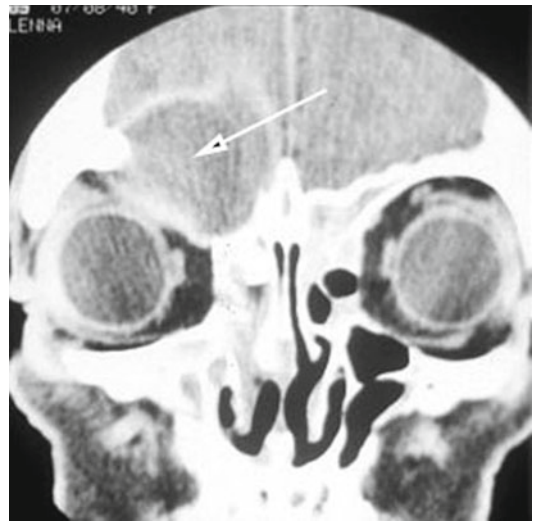

<sup>1</sup> As the A-scan probe is moved across the lesion at the area of the bone defect, the sound beam penetrates into the sinus and the A-spike reduces in height compared to its reflection from the intraorbital portion of the mucocele.

## Miscellaneous Orbital Tumors: Malignant

### *Metastatic*

#### A-scan features:

Consistency: very hard  
Spike height: medium to high  
Reflectivity: irregular v pattern  
Vascularity: 1 to 4+  
Sound attenuation: low

#### B-scan/radiologic features:

Shape: ill-defined mass



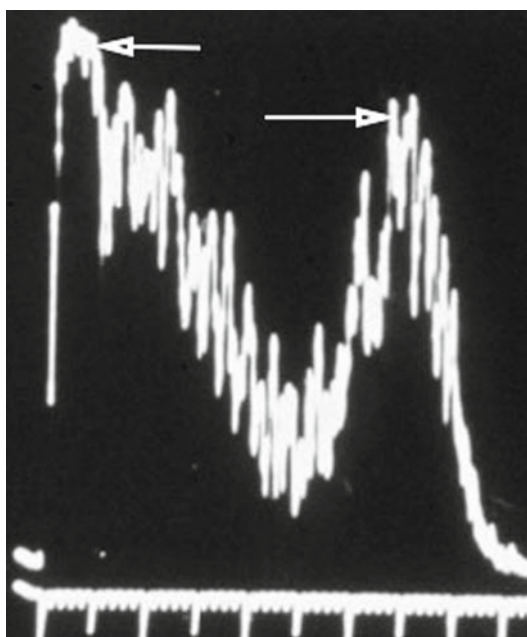

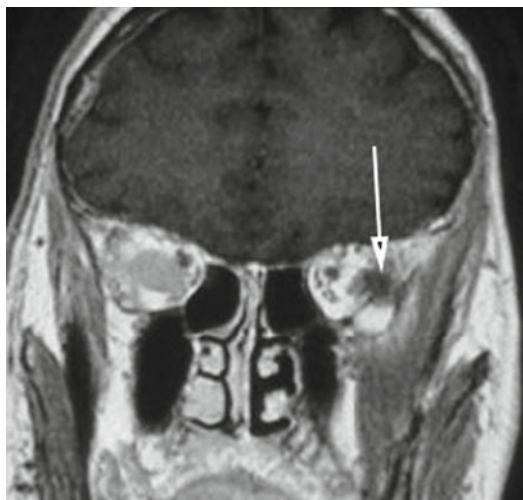

*Lymphoma*

## A-scan features:

- Consistency: firm
- Spike height: low to medium
- Reflectivity: regular to 1 + irregular
- Vascularity: 1 to 2+
- Sound attenuation: low

## B-scan/radiologic features:

- Shape: range from well-defined to ill-defined



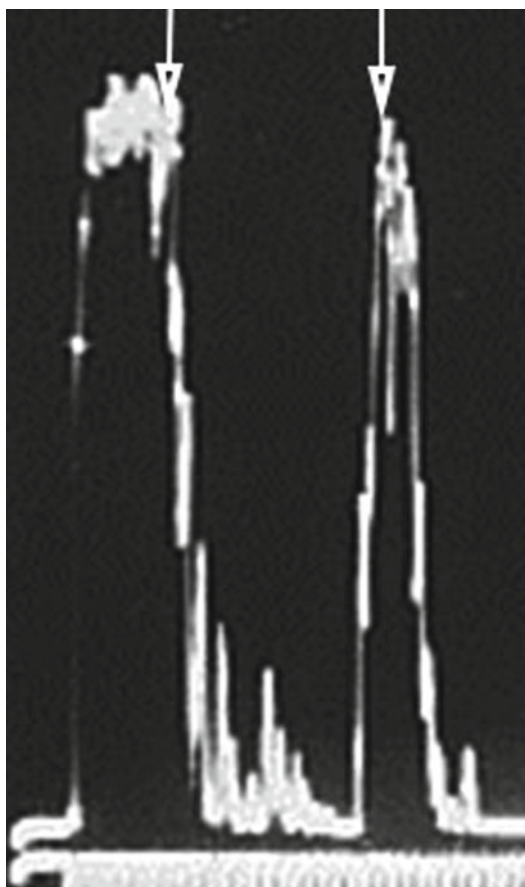

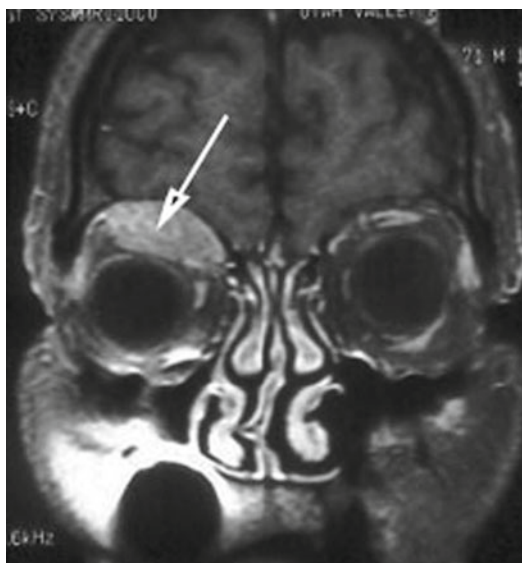

*Rhabdomyosarcoma*

## A-scan features:

Consistency: firm  
Spike height: low to medium  
Reflectivity: regular to 1 + irregular  
Vascularity: 1 to 3+  
Sound attenuation: medium

## B-scan/radiologic features:

Shape: diffuse to contoured



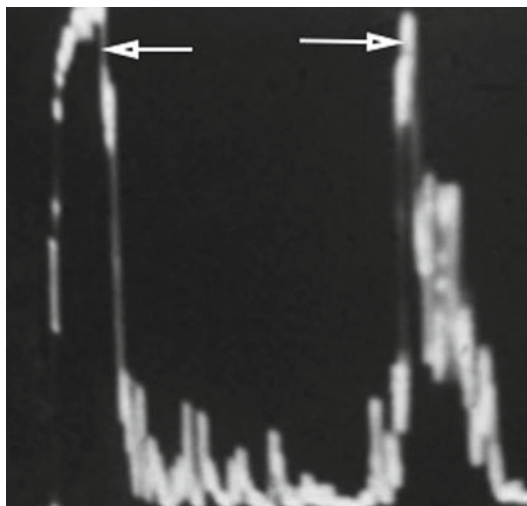

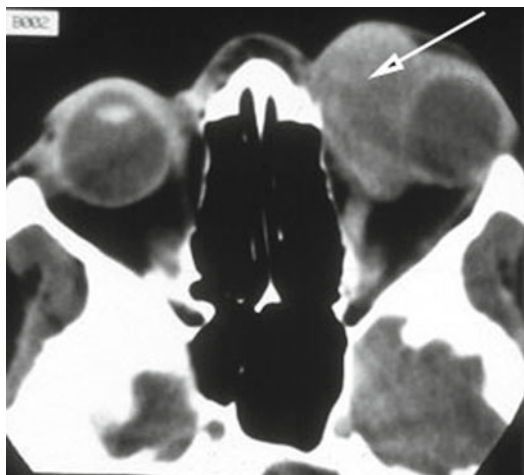

*Fibrous Histiocytoma*

## A-scan features:

Consistency: firm  
Spike height: low to medium  
Reflectivity: regular  
Vascularity: 2 to 3+  
Sound attenuation: medium

## B-scan/radiologic features:

Shape: oval and well-outlined





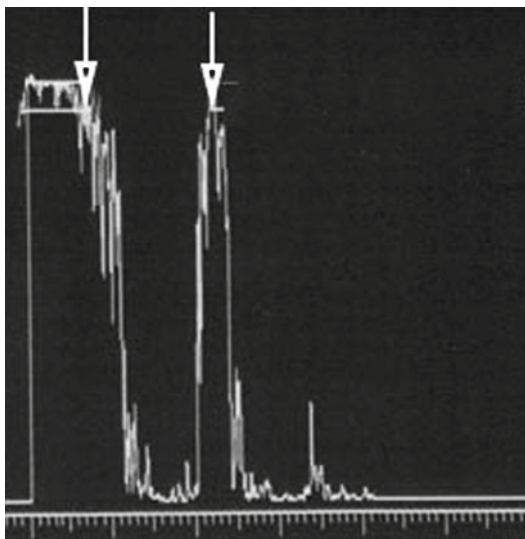

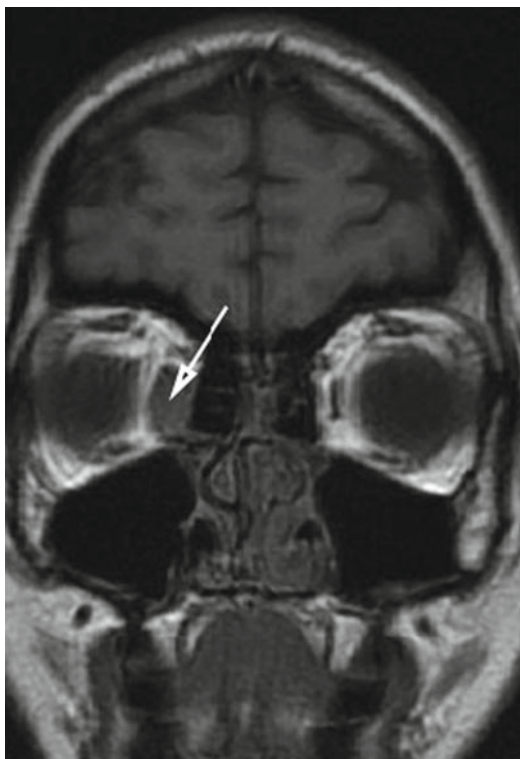

# References

1. American Academy of Ophthalmology basic and clinical science course Section 3. San Francisco: San Francisco American Academy of Ophthalmology; 2005.
2. Ossoinig KC. Quantitative echography—the basis of tissue differentiation. *J Clin Ultrasound*. 1974;2:33.
3. Biswas J, Mani B, Shanmugam MP, et al. Retinoblastoma in adults: report of three cases and review of the literature. *Surv Ophthalmol*. 2000;44:409–14.
4. Boldrey EE. Risk of retinal tears in patients with vitreous floaters. *Am J Ophthalmol*. 1983;96:783–7.
5. Walker AE, Robins M, Weinfeld FD. Epidemiology of brain tumors: the national survey of intracranial neoplasms. *Neurology*. 1985;35:219–26.
6. Auw-Haendrich C, Staubach F, Witschel H. Optic disc drusen. *Surv Ophthalmol*. 2002;47:515–32.
7. Foroozan R, Savino PJ, Sergott RC. Embolic central retinal artery occlusion detected by orbital color Doppler imaging. *Ophthalmology*. 2002;109:744–8.
8. Bullock JD, Campbell RJ, Waller RR. Calcification in retinoblastomas. *Invest Ophthalmol Vis Sci*. 1977;16:252–5.
9. Wilson GA, Devaux A, Aroichane M. Retinoblastoma, microphthalmia and the chromosome 13q deletion syndrome. *Clin Exp Ophthalmol*. 2000;28:668–74.
10. Hoffman RO. Personal communication. 2006.
11. Mundt Jr GH, Hughes Jr WF. Ultrasonics in ocular diagnosis. *Am J Ophthalmol*. 1956;41:488.
12. Zaldivar R, Shultz MC, Davidorf JM, et al. Intraocular lens power calculations in patients with extreme myopia. *J Cataract Refract Surg*. 2000;25:668–74.
13. Nentwich MM, Mackett MJ, Hintshcih C, Messmer EM. Large choroidal melanoma diagnosed after cataract surgery. *Int Ophthalmol*. 2012;32(5):481–3.
14. Byrne SF. The echographic measurement and differential diagnosis of optic nerve lesions [review]. In: Ossoinig KC, editor. *Ophthalmic echography*. Dordrecht: Dr W Junk; 1987.
15. Coleman DJ. Reliability of ocular and orbital diagnosis with B-scan ultrasound. 1. Ocular diagnosis. *Am J Ophthalmol*. 1972;73:501–16.
16. Bronson NR. Development of a simple B-scan ultrasound. *Trans Am Ophthalmol Soc*. 1972;70:365.
17. Ossoinig KC. Standardized echography: basic principles, clinical applications, and results. *Int Ophthalmol Clin*. 1979;19:127.
18. Byrne SF, Green RL. *Ultrasound of the eye and orbit*. 2nd ed. St Louis: Mosby; 2002.
19. McNutt LC, Kaefring SL, Ossoinig KC. Echographic measurement of extraocular muscles. In: White D, Brown RE, editors. *Ultrasound in medicine*. New York: Plenum Press; 1977.
20. Volpe NJ, Sbarbaro JA, Livingston K, et al. Occult thyroid eye disease in patients with unexplained ocular misalignment. *Am J Ophthalmol*. 2006;142:75–81.
21. Ossoinig KC, Cennamo G, Byrne SF. Echographic differential diagnosis of optic nerve lesions. In: Thijssen JM, Verbeek AM, editors. *Ultrasonography in ophthalmology*. Dordrecht: Dr W Junk; 1981.
22. Byrne SF, Green RL. *Ultrasound of the eye and orbit*. 2nd ed. St Louis: Mosby; 2002.
23. Mcguire P. Working with a tough patient? Try these strategies. *ACP-ASIM Observer*. 2002.
24. Chobanian AV, Bakris GL, Black HR, et al. Seventh Report of the Joint National Committee on Prevention, Detection, Evaluation, and Treatment of High Blood Pressure: the JNC report. *JAMA*. 2003;289:2560.
25. Reese AB. Expanding lesions of the orbit (Bowman lecture). *Trans Ophthalmol Soc UK*. 1971;91:85–104.
26. Eye involvement in sarcoidosis. *The Ophthalmology Newsletter* 1982;3(1):1–3.
27. Gamel JW, Font RL. Adenoid cystic carcinoma of the lacrimal gland: the clinical significance of a basaloid histologic pattern. *Hum Pathol*. 1982;13:219–25.
28. Shields JA, Augsburger JJ. Cataract surgery and intraocular lenses in patients with unsuspected malignant melanoma of the ciliary body and choroid. *Ophthalmology*. 1985;92:823.
29. Peter J, Savino DF, McLean IW, Zimmerman LE. Posterior uveal melanomas in aphakic and pseudophakic eyes. *Am J Ophthalmol*. 1986;101:458–60.
30. Shammas HF, Blodi FC. Prognostic factors in choroidal and ciliary body melanomas. *Arch Ophthalmol*. 1977;95:63–9.
31. Kirk HQ, Petty RW. Malignant melanoma of the choroid; a correlation of clinical and histological findings. *Arch Ophthalmol*. 1956;56:843–60.
32. Haimann NH, Burton TC, Brown CK. Epidemiology of retinal detachment. *Arch Ophthalmol*. 1982;100:289–92.
33. Endophthalmitis Vitrectomy Study Group. Results of the endophthalmitis vitrectomy study. A randomized



- trial of immediate vitrectomy and of intravenous antibiotics for the treatment of postoperative bacterial endophthalmitis. *Arch Ophthalmol*. 1995;113:1479–96.
34. Vasavada A, Singh R. Phacoemulsification in eyes with posterior polar cataract. *J Cataract Refract Surg*. 1999;24:238–45.
35. Gass JDM. Reappraisal of biomicroscopic classification of stage of development of a macular hole. *Arch Ophthalmol*. 1995;119:752–9.
36. Corbett JJ, Thompson HS. The rational management of idiopathic intracranial hypertension. *Arch Neurol*. 1989;46:1049–51.
37. Doxanas MT, Anderson RL. Clinical orbital anatomy. Baltimore: Williams and Wilkins; 1984.
38. Migliori ME. Determination of the normal range of exophthalmic values for black and white adults. *Am J Ophthalmol*. 1984;98:438–42.
39. Goder GJ. Tumors of the lacrimal gland. *Orbit*. 1982;1:91–6.
40. Shields JA. Inflammatory conditions that can simulate neoplasms. In: Shields JA, editor. *Diagnosis and management of orbital tumors*. Philadelphia: Saunders; 1989.
41. Gorman CA. Pathophysiology of graves. In: Rootman J, editor. *Orbital disease. Present status and future challenges*. New York: Taylor and Francis; 2005.
42. Vaidya B, Imrie H, Perros P, et al. The cytotoxic T lymphocyte antigen-4 is a major Graves disease locus. *Hum Mol Gen*. 1999;8:1195–9.
43. Bessell EM, Henk JM, Wright JE, et al. Orbital and conjunctival lymphoma treatment and prognosis. *Radiother Oncol*. 1988;13:237–44.
44. Coupland SE, et al. Lymphoproliferative lesions of the ocular adnexa. *Ophthalmology*. 1998;105:1430–40.
45. Knowles II DM, Jakobiec FA. Orbital lymphoid neoplasms: a clinicopathological study of 60 patients. *Cancer*. 1980;46:576–89.
46. Garrity JA, Trautmann JC, Bartley GB, et al. Optic nerve sheath meningoceles. *Ophthalmology*. 1990;97:1519–31.
47. Cameron JD, Letson RD, Summers CG. Clinical significance of hematic cyst of the orbit. *Ophthalm Plast Reconstr Surg*. 1988;4:95–9.
48. Dolman PJ, Rootman J. Malignant Graves' disease. In: Rootman J, editor. *Orbital disease. Present status and future challenges*. New York: Taylor and Francis; 2005.
49. Ferry AP. Lesions mistaken for malignant melanoma of the posterior uvea: a clinicopathological analysis of 100 cases with ophthalmoscopically visible lesions. *Arch Ophthalmol*. 1964;72:463–9.
50. Collaborative Ocular Melanoma Study Group. Accuracy of diagnosis of choroidal melanomas in the collaborative ocular melanoma study: COMS Report No.1. *Arch Ophthalmol*. 1990;108:1268.
51. Trubo R. Current considerations in managing melanoma. *Eyenet*. 2006;31–32.
52. Finger PT, Kurli M, Reddy S, Tena LB, Pavlick AC. Whole body PET/CT for initial staging of choroidal melanoma. *Br J Ophthalmol*. 2005;89:1270–4.
53. Singh AD, Kalyani P, Topham A. Estimating the risk of malignant transformation of a choroidal nevus. *Ophthalmology*. 2005;112:1784–9.
54. Shields CL, Shields JA, Kiratli H, DePotter P, Cater JR. Risk factors for growth and metastasis of small choroidal melanocytic lesions. *Ophthalmology*. 1995;102:1351–61.
55. Shammass HF, Blodi FC. Orbital extension of choroidal and ciliary body melanomas. *Arch Ophthalmol*. 1977;95:2002–5.
56. Shields JA. *Diagnosis and management of intraocular tumors*. Philadelphia: Mosby; 1983.
57. Shields JA. Retinoblastoma. In: Shields JA, editor. *Diagnosis and management of intraocular tumors*. St. Louis: Mosby; 1983.
58. Shields CL, Shields JA, DePotter P, Carter J, Tardie D, Barrett J. Diffuse choroidal melanoma. Clinical features predictive of metastases. *Arch Ophthalmol*. 1996;114:956–67.
59. Schlottzger-Scherhardt S, Junermann A, Naumann GOH. Mushroom-shaped choroidal melanocytoma mimicking malignant melanoma. *Arch Ophthalmol*. 2002;120:82–4.
60. Nelson CC, Hertzberg BS, Klintworth GK. A histopathologic study of 716 unselected eyes in patients with cancer at the time of death. *Am J Ophthalmol*. 1983;95:788–93.
61. Madhavi K, Finger PT. The kidney, cancer, and the eye: current concepts. *Surv Ophthalmol*. 2005;50:508.
62. Shields CL, Shield JA, Gross NE, Schwartz GP, Lally SE. Survey of 520 eyes with uveal metastases. *Ophthalmology*. 1977;104:1265–76.
63. Minning CA, Davidorf FH, Makley Jr TA, Bruce Jr RA. Metastatic carcinoid to the choroid. *Retina*. 1982;2(4):223–30.
64. Gass JDM, Guerry RK, Jack RL, Harris G. Choroidal osteoma. *Arch Ophthalmol*. 1978;96:428–35.
65. Williams AT, Font RL, Van Dyk HJ. Osseous choristoma of the choroid simulating a choroidal melanoma. *Arch Ophthalmol*. 1978;96:1874–7.
66. Friedman AH, Beckerman B, Gold DH, et al. Drusen of the optic disc. *Surv Ophthalmol*. 1977;21:375–6.
67. Shields CL, Fasiuddin A, Mashayekhi A, Shields JA. Conjunctival nevi. *Arch Ophthalmol*. 2004;122:167–75.
68. Harbour JW, Augsburger JJ, Eagle RC. Initial management and follow-up of melanocytic iris tumors. *Ophthalmology*. 1995;102:1987–93.
69. Marigo FA, Esaki K, Finger PT, et al. Differential diagnosis of anterior segment cysts by ultrasound biomicroscopy. *Ophthalmology*. 1999;106:2131–5.
70. Shields JA, Shields CL, Mercado G, Gunduz K, Eagle RC. Adenoma of the iris pigment epithelium: a report of 20 cases. *Arch Ophthalmol*. 1999;117:736–41.
71. Shields JA. Observations on seven cases of intraocular leiomyoma. *Arch Ophthalmol*. 1994;112:521–8.

72. Shields CL, Schoenberg E, Kocher K, et.al, Lesions simulating retinoblastoma in 604 cases. *Ophthalmology*. 2013;120(2):311–6.
73. Biswas J, Mani B, Shanmugam MP, Patwardham D, Kumar KS, Badrinath SS. Retinoblastoma in adults: report of three cases and review of the literature. *Surv Ophthalmol*. 2000;44:409–14.
74. Dan-ning HU, Guo-pei YU, McCormick SA, Schneider S, Finger PT. Population-based incidence of uveal melanoma in various races and ethnic groups. *Am J Ophthalmol*. 2005;140:612–7.
75. Bhatnagar R, Vine AK. Diffuse infiltrating retinoblastoma. *Ophthalmology*. 1991;98:1657–61.
76. Broughton WL, Zimmerman LE. A clinicopathological study of 56 cases of intraocular medulloepithelioma. *Am J Ophthalmol*. 1978;85:407–18.
77. Shields JA, Eagle RC, Shields CL, De Potter P. Congenital neoplasms of the nonpigmented ciliary epithelium (medulloepithelioma). *Ophthalmology*. 1996; 103:1998–2006.
78. Wan WL, Cano MR, Pince KJ, et al. Echographic characteristics of ocular toxocarasis. *Ophthalmology*. 1987; 94(Suppl):135.

# Index

## A

Accommodative esotropia, 253  
 Accommodative spasm  
   afferent pupil test, 176  
   atropine cycloplegic  
     retinoscopy, 175  
   consensual light reflex, 176  
   cycloplegics, 175  
   keratometry, 175  
   pinhole test, 175  
   squinty patient, 176  
   ultrasound, 176  
 Acute inflammatory myositis  
   high-dose prednisone  
     treatment, 145  
   orbital congestion, 145  
 Acute sinusitis  
   downward displacement,  
     globe, 265  
   ethmoid sinus signals, 265  
   pleomorphic adenoma, 265  
 Adenocystic carcinoma, lacrimal  
   gland  
     acute pain, 273  
     A-scan, 125, 273  
     biopsy, 125  
     computed tomography scan, 125  
     mild spontaneous  
       vascularity, 273  
     orbital pseudotumor, 273  
     trochlea, 125  
     trochleitis, 125  
 Advanced optic nerve cupping  
   B-scan, 433  
   intraocular tumors, 433  
   retinoblastoma, 433  
 Air-puff testing, 177  
 Amaurosis fugax, 170

Amsler grid testing, 170, 339  
 Anderson, R.L., 254  
 Anisometropic amblyopiac, 253  
 Anterior B-scan (UBM)  
   “dead zone”, 65  
   eye and probe stationary, 67  
   eye moves, probe stationary, 66  
   eye stationary, probe moves, 66  
   high-frequency probes, 66  
   OD and OS systematic protocol  
     and labeling, 67  
   scleral shell, immersion  
     scanning, 66  
     water bath apparatus, 65  
 Anterior orbital tumors, 4  
 Arte-riovenous (AV) orbital  
   fistulas, 4  
 Artifacts/unwanted signals, 55  
 Asteroid hyalosis, 213, 215  
 Atypical Bell’s palsy, 279  
 Augsburger, J.J., 203

## B

Benign reactive lymphoid  
   hyperplasia, 135  
   B-scan, 137  
   echography, 137  
   subtenon’s space, 137  
 Bhatnagar, R., 391  
 Biometric A-scan  
   caliper position, 68  
   correlation, patient  
     history, 68–69  
   echo pattern, 67  
   eye type, 67–68  
   pediatric patients, 69  
   silicone oil-filled eyes, 69

Biswas, J., 385  
 Bleed into lymphangioma  
   A-scan, subperiosteal  
     hemorrhage, 155  
   echography, 155  
   metastatic tumors, 155  
   multicystic lesion, 155  
 Blodi, F.C., 203, 339  
 “Blood blister”, upper eyelid, 155  
 Blurred vision, 165  
 Bronchial endoscopic biopsy, 121  
 Bronson, N.R., 66  
 Broughton, W.L., 408  
 Bulgy eyes  
   echography, 251  
   proptosis, 251  
 Bullock, J.D., 29  
 Buried calcified drusen, 25, 26  
 Byrne, S.E., 60, 61

## C

Carcinoid tumor  
   A-scan, 357  
   B-scan, 357  
 Castleman’s disease, 261, 262  
 Cataract surgery, capsular  
   rupture, 183  
 Cavernous hemangiomas, 123, 124  
   angle kappa, 300  
   A-scan and B-scan, 259  
   A-scan reflectivity, 299  
   axial proptosis, 161  
   computed tomography scan, 299  
   echography, 161  
   exophthalmometry, 299  
   hemangiopericytoma, 259  
   Hertel exophthalmometry, 259

- Cavernous hemangiomas (*cont.*)  
 internal reflectivity, 41  
 lacrimal gland enlargement, 41  
 lymphangioma, 300  
 medium internal reflectivity  
   and angle kappa, 259  
 microscopic anatomy, 300  
 microscopic structure, 260  
 oval encapsulated intraconal  
   mass, 41  
 resistance, orbital tissue, 161
- Central retinal artery embolus  
 B-scan, 241  
 B-scan, embolic material, 29  
 slit-lamp examination, 29  
 transesophageal  
   echocardiography, 241
- Chalazion, 317
- Choroidal folds and orbital  
 lymphoma  
 B-scan, orbital mass, 39  
 cavernous hemangioma, 39
- Choroidal hemangiomas, 14  
 A-scan, 355  
 B-scan, 355  
 visual distortion, 355
- Choroidal hemorrhage, 179  
 B-scan, 181  
 drainage, 181  
 echography, 181  
 hyphema, 181  
 ultrasound, 181
- Choroidal melanomas  
 A-and B-scan, 203  
 and asteroid hyalosis  
   intermediate and posterior  
   uveitis, 215  
 ophthalmoscopy, 215  
 blind painful eye  
   bullous keratopathy, 205  
   medium-to-low internal  
   reflectivity, 205  
   spindle B melanoma, 205  
   YAG laser  
     capsulotomy, 205  
 blind painful eyes, 204  
 decreased vision, eye, 75  
 dense nuclear sclerotic and  
   cortical cataract, 203  
 diffuse (*see* Diffuse choroidal  
   melanoma)  
 enucleated eyes, 203  
 extrascleral extension  
   B-scan, 341, 342  
   fundus examination and  
     photographs, 341  
   subretinal hemorrhage, 342  
   uveal melanomas, 342  
   visual acuity, 341  
   vitreous hemorrhage, 342
- malignant, 75  
 optic nerve invasion  
   B-scan, 343  
   echography, 343  
   metastasis risk, 343  
 radioactive plaque  
   A-scan, 333, 334  
   B-scan, 333  
   internal reflectivity, 333  
   subtenon's echolucency  
     postradiation treatment,  
     333, 334  
 radioactive plaque therapy, 11  
 thickened optic nerve, 75
- Choroidal osteoma  
 calcified optic disc drusen, 364  
 calcium deposit, melanoma,  
   363, 364  
 false impression, optic disc  
   drusen, 364  
 high-reflective lesion, B-and  
   A-scans, 363
- Choroiditis  
 depigmentation, 141  
 inflammatory cells, 141
- Chronic dacryoadenitis  
 A-scan and B-scan, 271  
 enlarged left lacrimal  
   gland, 271  
 globe displacement, 271
- Ciliary body cyst  
 cavitory changes, 229, 230  
 immersion scan, 229  
 pseudophakic patients, 229  
 ultrasound biomicroscope  
   (UBM), 229
- Ciliary body melanoma  
 anterior segment tumors, 373  
 B-scan, cornea, 5  
 contact B-scan, 373, 374  
 dilated episcleral vessel, 373  
 dilated fundus  
   examination, 197  
 echography, 197  
 immersion B-scan, 5  
 immersion scan, 197, 373, 374  
 and IOL  
   enucleation, 199  
   spherical mass, 199  
   UBM, 199  
 slit-lamp examination, 197  
 solid and cystic lesions, 5  
 transillumination, 5
- Coat's disease, 205  
 B-scan  
   probe, cholesterol, 407  
   subretinal opacity and  
   retina, 405  
 cyclitic membrane, 408  
 intraocular malignancy, 403  
 leukocoria, 407  
 pathological structure,  
   medulloepithelioma, 408  
 transocular B-scan, subretinal  
   space, 407
- Coleman, D.J., 65
- Collaborative Ocular Melanoma  
 Study (COMS), 48
- COMS. *See* Collaborative Ocular  
 Melanoma Study  
 (COMS)
- Congenital eyelid closure, 189
- Conjunctival melanoma  
 immersion scan  
   iris nevus, 370  
   lesion, probe, 369  
   ultrasound biomicroscopy  
     cystic changes, conjunctival  
     nevus, 369, 370  
     scleral invasion, 369
- Coupland, S.E., 285
- "Cross-vector" A-scan, 50–51
- Cyclitic membrane  
 crystalline lens, 195  
 echography, 195  
 fifty MHz immersion scan,  
   195, 196  
 immersion scan, 195  
 less dense opacities, 195  
 partial posterior vitreous  
   detachment, 195  
 slit-lamp examination, 195  
 twenty-megahertz immersion  
   scan, ciliary body  
   detachment, 195
- D**
- Dacryoadenitis, 4  
 antibiotics, 119  
 A-scan  
   examination, 119

- inflamed lacrimal gland, 119
- right lacrimal gland, 23
- benign mixed cell tumors/pleomorphic adenomas, 121
- B-scan, 23
- echography, 23
- enlarged lacrimal glands, 121
- lacrimal gland thickening, 23
- lacrimal pseudotumor, 269
- low-grade dacryoadenitis, 23
- neuroimaging, 23
- orbital pseudotumor, 269
- and sarcoidosis, 121
- Dacryocystitis, 116
- Dacryocystocele
  - B-scan, distended lacrimal sac, 323
  - dacryoliths, 324
  - echolucent lesion, 323
  - mucinous fluid, 324
- Dacryocystorhinostomy (DCR), 117
- Diagnostic echography, 48
- Diffuse choroidal melanoma
  - A-scan, choroidal nevus, 345
  - B-scan, bumpy choroidal melanoma, 345
  - echography, 345
  - melanocytoma, 345, 346
  - metastatic tumors, 346
  - “mushrooming” melanocytoma, 345
- Diktyoma
  - B-scan, posterior lens capsule, 403
  - Coat’s disease, 403
- Disc hemorrhage, 27
- Dislocated intraocular lens implant
  - crystalline lens capsule, 231
  - immersion B-scan, 231
  - immersion ultrasound, 231
- Dislocated lens. *See also* Pseudomelanomas, and dislocated lens
  - macula, partial posterior vitreous detachment, 425
  - vitreoretinal surgery, 425
- Doxanas, M.T., 254
- E**
  - Echoes, 53
  - Echography
    - detection, calcium, 388
    - entities, differential diagnosis, 387
  - Endophthalmitis
    - anti-inflammatory medications, 221
    - A-scan, vitreous opacities, 221
    - partial posterior vitreous detachment, 221
  - Endophytic retinoblastoma
    - noncalcified mass, 395
    - ultrasound probe, 395
  - EOMs. *See* Extraocular muscles (EOMs)
  - Epithelial cyst, posterior capsule
    - echography, solid lesion appearance, 383
    - leiomyomas, 383
    - NPCE, 383
  - Ethmoid sinus, 108
  - Ethmoid sinusitis
    - A-scan, 111
    - echography, 111
    - opacity, 111
  - Extraocular muscles (EOMs)
    - inflammation, 131
    - thickened, 145
  - Extraocular muscles, Graves’ disease
    - internal reflectivity pattern, 33
    - orbital myositis, 33
  - Eyelid lymphoma
    - chalazion, 319
    - low reflectivity, A-scan, 319
  - Eye pain, 95
- F**
  - Ferry, A.P., 329
  - Finger, P.T., 330, 348
  - Foreign body
    - anterior chamber
      - immersion, B-scan, 429.
      - SEE, 429
    - nasolacrimal duct
      - echography, 117
      - immersion B-scan, 117
      - lacrimal gland infection vs. nonspecific inflammation, 118
      - lacrimal infiltrative processes, 118
  - lid tics and
    - blepharospasm, 118
    - nasolacrimal osteum, 117
    - normal lacrimal gland, 118
    - symptomatic dry eyes, 117
- Frontal ethmoidal mucocele
  - A-scan, mucocele, 115
  - B-scan, lesion, 115
  - computed tomography scan, large mucocele, 115
  - dacryocystitis, 116
  - echography, 115
  - nasolacrimal system, 115
- G**
  - Gain and sensitivity, 54
  - Gass, J.D.M., 236, 361
  - Giant retinal tear
    - anterior vitrectomy, 183
    - echography, 183
    - surface without peripheral fundus attachment, 183
    - surgical repair, 183
  - Glaucoma test, 177
  - Gonioscopy, 7
  - Gorman, C.A., 280
  - Graves’ disease, 127, 141, 254. *See also* Inflammatory Graves’ disease
    - A-scan, thickened extraocular muscle, 439
    - forced duction testing, 281
    - fundus examination, 439
    - increased orbital fat, 305, 306
    - irregular internal reflectivity, 281
    - lateral rectus muscle, A-scan, 281
    - levator/superior rectus complex, 255
    - muscle swelling, 280
    - noncongestive, 257–258
    - plain film x-rays, 439
    - superior rectus/levator complex, thickening, 439
  - Graves’ orbitopathy, 251
    - enlarged extraocular muscle, 303
    - optic nerve dysfunction, 303
    - orbital decompression, 303
    - slit-lamp examination, 303
    - visual field testing, 303
  - Green, R.L., 60, 61

**H**

- Harbour, J.W., 370
- Hemangiopericytoma
  - echolucent tumor, 261
  - lacrimal sac
    - cellular lesion, 325
    - echodense encapsulated lesion, 325
  - epiphora, 325
  - nonepithelial tumors, 325
  - lesions, medial orbit, 261
  - orbital Castleman's disease, 262
- Hughes, W.F. Jr., 48

**I**

- Idiopathic choroidal calcification
  - A-scan, calcium, 367, 368
  - B-scan, dystrophic, 367
  - lesions, anterior segment, 367
- Idiopathic choroidal folds
  - amsler grid testing, 37
  - blurring, vision, 37
  - B-scan, posterior globe wall flattening, 37
- Increased orbital fat, Graves' disease
  - B-scan, 305, 306
  - CT scan, 305, 306
  - MRI, optic nerve enhancement, 305, 306
  - orbital decompression, 305
  - orbital inflammatory processes, 305
- Infantile hemangioma
  - anterior-to-posterior dimensions, irregular
  - internal reflectivity, 45
  - pathology slide, 45
- Inflammatory edema, 137
- Inflammatory Graves' disease
  - A-scan, 143
  - with concurrent myositis, 143
  - CT scanning, 143
  - echography, 143
  - echolucency, subtenon's space, 143
  - rectus, 143
- Intrachoroidal silicone oil
  - in choroidal space, 187
  - echography, 187
  - retinal detachment, 187
  - ruptured globe, 187
  - vitrectomy, 187
- Intraocular foreign body
  - anterior chamber, 427
  - A-scan, impression, 427
  - B-scan, vitreous membranes, 427
- Intraocular lens implant (IOL).  
See "Iris bombe"
- Intraocular tumors
  - choroidal hemangioma, 456
  - choroidal melanoma, 455
  - choroidal metastasis, 456
  - choroidal nevus, 457
  - choroidal osteoma, 457
  - diktyoma (medullo-epithelioma), 459
  - retinoblastoma, 458
- Intrascleral foreign body
  - B-scan, 185
  - periodic electroretinograms (ergs), 185
  - topical antibiotics and steroids, 185
- Intumescent lens
  - and angle closure
    - B-scan, 431
    - trauma, 431
  - A-scan echography, 173
  - B-scan, 173
  - immersion B-scan, 173
  - slit-lamp examination, 173
  - ultrasound biometry, 173
- "Iris bombe"
  - bulging, 9
  - echography, 9
  - immersion B-scan, 9
- Iris cysts
  - angle closure
    - intermittent pain and blurred vision, 381
    - UBM, ciliary body cyst, 381
  - pigment epithelial cysts, 379
  - UBM, ciliary body cysts, 379

**L**

- Lacrimal gland
  - adenocystic carcinoma (*see* Adenocystic carcinoma, lacrimal gland)
  - chronic dacryoadenitis, 271
  - pleomorphic adenoma (*see* Pleomorphic adenomas)
- Lacrimal tumors, 123
- Large cell lymphoma, 139
- "Lens tilt" astigmatism, 229
- Leukemic infiltrate
  - A-scan and B-scan, 321
  - biopsy, 321
  - bulges, nasal canthus, 321, 322
  - CT scan, 321, 322
  - dacryocystocele/lacrimal sac mucocele, 322
  - echography, 322
  - ultrasound examination, 321
- Leukocoria, 385
- Levator/superior rectus complex
  - A-scan and B-scan, 255
  - Hertel exophthalmometry, 255
- Low-grade dacryoadenitis, 23
- Low-grade orbital myositis
  - echography, 131
  - extraocular muscle, 131
  - tendonitis component, 131
- LP. *See* Lumbar puncture (LP)
- Lumbar puncture (LP), 25
- Lumps and bumps
  - A-scan
    - ciliary body melanoma, 332
    - irregular choroidal melanoma, 331
    - reflectivity, choroidal melanoma, 331
    - subretinal fluid, 330
  - B-scan, choroidal melanoma, 330, 331
  - echography, 329
  - lesions, 329
  - MRI and CT, 330
  - path slide, melanoma, 331
  - vascularity, arterial blood flow, 331
- Lymphomas
  - extraocular muscles
    - A-scan, lateral rectus muscle, 87
    - B-scan, multiple tumors, 87, 88
    - B-scan, vitreous opacities, 87, 88
  - conjunctival biopsy, 285
  - diplopia and proptosis, 285
  - fleshy temporal conjunctival lesion, 87
  - left lateral rectus muscle thickening, 285
  - optic nerve "sheath sign" and parenchyma, 88
- eyelid, 319
- optic nerves
  - A-scan, solid thickening, 91

- bulbous shadow, infant, 93
  - calcified drusen, 91, 92
  - embolic material, central retinal artery, 91, 92
  - optic nerve shadow, 93
  - phlebolith, central retinal vein, 91, 92
  - systematic examination techniques, 93
- M**
- Macular detachment
    - B-scan, vitreoretinal traction, 421
    - visual acuity, 421
  - Macular traction
    - B-scan, posterior vitreous detachment, 237
    - echography, 237
    - inflammatory cells, 237
    - retinal pigment epithelial (RPE) window, 237
  - Madhavi, K., 348
  - Magnetic resonance imaging (MRI) scanning, 171
  - Malignant melanoma
    - ciliary body
      - fundus examination, 201
      - immersion B-scan, 201
      - slit-lamp examination, 201
      - sound reflection, 50
  - Malignant melanomas, 13
  - Marigo, F.A., 377, 379
  - Medulloepithelioma
    - immersion B-scan, lesion, 409
    - peripheral B-scan, diktyoma, 409
    - posterior segment cause, leukocoria, 409
  - Metastasis, extraocular muscle
    - A-scan, markedly thickened muscle, 283
    - echography, 283
    - low internal reflectivity, 283
  - Metastasis to choroid
    - A-scan and B-scan, 347
    - fluorescein angiogram, subretinal disciform lesion, 350
    - metastatic efficiency index, 348
    - paramacular yellow-orange lesion, 347
    - shadow in nasal field, vision, 349
  - simulation, choroidal melanoma, 349
  - Microphthalmos, cyst
    - B-scan, 191
    - corneal opacification, 191
    - diagnosis, 191
    - immersion echography, 191
    - vestigial ocular structure, 191
  - Migliori, M.E., 258
  - Migraine-like headaches, 25
  - Mild sinusitis
    - echography, 105, 106
    - headache complaints, 105
    - high blood pressure, 105
    - palpably tender temporal artery, 106
    - papilledema, 106
    - thickened mucous membranes, 105
  - Miscellaneous orbital tumors
    - benign
      - dermoid cyst, 472
      - mucocoele, 473
    - malignant
      - fibrous histiocytoma, 477
      - lymphoma, 475
      - metastatic, 474
      - rhabdomyosarcoma, 476
  - Mucocoele, 473
    - chronic sinus disease, 263
    - computed tomography scan, 263, 264
    - cystic lesion, thin bony rim, 263
    - echo spikes, 263
    - lid swelling and displacement, 264
    - low-reflective orbital lesion, 447
    - orbital portion, 263
    - paraocular A-scan, 447
    - sinus-related paraocular problems, 447
  - Mundt, G.H. Jr., 48
  - Myositis, 107
    - arterialized superior ophthalmic vein, 145, 146
    - echography, 145, 146
    - and Graves' disease, 145–146
    - inflammation, optic nerve, 145
    - optic nerve measurement, 146
    - optic neuritis, 146
    - subtenon's lucency, B scan, 146
- N**
- Nasolacrimal system, 115
  - Nevus to melanoma conversion
    - A-scan, 337
    - benign nevi, 337
    - echography, 337
  - Nevus to melanoma transformation
    - Amsler grid testing, 339
    - A-scan, 339, 340
    - echography, 339
    - echolucency, 339
    - “ragged” posterior tumor spike, 339, 340
    - ultrasound, 339
  - NLP. *See* No light perception (NLP)
  - No light perception (NLP), 167
  - Noncongestive Graves' disease
    - exophthalmometry, 258
    - hyperthyroidism, 257
    - increased lid retraction, 257
    - inferior displacement, 258
    - MRI scan, 257
    - superior rectus muscle, 257
  - Nonpigmented ciliary body epithelium (NPCE), 383
  - NPCE. *See* Nonpigmented ciliary body epithelium (NPCE)
  - Nuclear sclerosis, 5
- O**
- Ocular large-cell lymphoma
    - endophthalmitis, 219
    - retinochoroid layer, 220
    - vitreous cells and choroidal lesion, 219
    - 3+ vitreous opacities, 219
  - Ocular lymphoma
    - A-scan, choroid, 359
    - B-scan, choroidal thickening, 359
    - inflammatory infiltrates, 359
  - Ocular toxoplasmosis
    - CNS large-cell lymphoma., 218
    - neoplastic intraocular lesions, 217
    - vitreous cells, 217
    - 2+ vitreous dot-like opacities, 217
  - Ophthalmic ultrasound, 1
  - Optic nerve coloboma
    - B-scan
      - anterior retinal loop, 411
      - peripheral granuloma, toxocara, 412



- Optic nerve coloboma (*cont.*)  
retrolental opacity, 411  
congenital cataracts, 412
- Optic nerve druse  
A-and B-scan techniques, 4  
B-scan, tiny buried druse, 27  
calcified, 3  
disc irregularity, 3  
echography, 3  
echo spikes, calcium, 27  
opacification, crystalline lens, 4
- Optic nerve drusen  
A-scan, sheaths, 25, 26  
B-scan, calcified, 25, 26  
B-scans, right disc, 365, 366  
echography, 25  
elevated optic nerve heads, 365  
nausea and paresthesias, 25  
pupil reactions, 25  
slit-lamp examination, 25
- Optic nerve glioma  
A-scan, 253  
echography, 171  
exophthalmos, 254  
fusiform enlargement,  
nerve, 171  
Graves' disease, 254  
magnetic resonance  
imaging, 171  
MRI scanning, 253  
neurosurgical exploration, 171  
reduced visual acuity, 171
- Optic nerve lymphoma  
bilateral optic disc edema, 245  
lumbar puncture, 245  
magnetic resonance imaging,  
245  
orbital hemorrhage, 246  
slit-lamp examination, 245
- Optic nerves. *See also* Lymphomas,  
optic nerves  
A-scan  
ethmoid sinus air cell, 108  
thickened optic nerve, 107  
echography, 107  
paranasal sinuses, 107
- Optic nerve sheath hemorrhage,  
247–248
- Optic nerve sheath hygroma  
A-scan, 295  
choroidal folds, 295  
CT scan, 295  
cycloplegic refraction, 295
- Optic nerve sheath meningioma  
A-scan, 243, 293  
B-scan, 291  
calcified lesions, 293  
CT scan, 243  
CT scanning, 293  
echography, 291, 293  
exophthalmometry, 243  
30° test, 291
- Optic nerves, pseudotumor cerebri  
after 30° test, 249, 250  
A-scan, thickened sheath, 89  
echography, 249  
headaches, 89  
severe headaches and  
intermittent  
obscurations, 249  
sheath fluid, 249
- Optic neuritis, 107, 146, 147
- Orbital arteriovenous  
malformation  
B-scan, 317  
chalazion, 317  
echography, 317  
proptosis, 317
- Orbital cellulitis, 129
- Orbital hematic cyst  
A-scan, lesion, 297  
cystic lesions, 297  
echography, 297  
hematic cysts, 297  
Hertel exophthalmometry, 297
- Orbital infantile hemangioma  
A-scan, 311  
echography, A-scan, 313  
high-dose oral steroids, 311  
intralesional injection, steroids,  
311, 313  
irregular internal reflectivity and  
arterial blood flow, 311  
low-reflective high-flow  
area, 313  
systemic beta blockers, 311  
triamcinolone injection, 313
- Orbital large cell lymphoma  
B scan, subtenon's  
infiltration, 139  
echography, 139  
VKH syndrome, 139
- Orbital lymphangioma, 155  
A-scan and B-scan, 301  
A-scan, bleed, 445  
B-scan, 445  
diffuse multicystic orbital  
lesion, 445  
echography, 301  
Hertel exophthalmometry, 301  
magnetic resonance  
imaging, 302  
optic nerve compression, 301  
proptosis and tiny serous-filled  
cysts, 301
- Orbital lymphoma. *See* Choroidal  
folds and orbital  
lymphoma
- Orbital meningioma  
A-scan spikes, 327  
bony intracranial lesion, 327  
CT scan, 327  
proptosis, 327
- Orbital metastasis  
fundus examination, 157  
invasion and destruction,  
orbital walls, 157  
needle biopsy, 157  
palliative orbital  
radiation, 157  
A scan, V pattern of  
reflectivity, 157
- Orbital myositis, 98, 127  
adjacent sclera, 133  
A-scan, 129  
thickened extraocular  
muscle, 277  
thickened sclera, 443  
collagen vascular disease, 277  
cystic lesions, 443  
echography, 35, 129  
extraocular muscle, 35  
inflamed lateral rectus muscle,  
129  
intermittent pain and swelling,  
443  
left lateral rectus muscle, 443  
medial rectus muscle, 133  
medial rectus myositis, 277  
nasal conjunctiva, 277  
orbital cellulitis, 129  
prednisone, 129  
restricted adduction, 277  
and scleritis, 133  
swelling, eyelids, 35
- Orbital pseudotumor  
A-scan and B-scan, 441  
high-dose steroids, 441  
low-reflective thickening, 441
- Orbital rhabdomyosarcoma  
B-scan, 163  
CT-scan, 163  
echography, 163  
hemorrhage, 163  
spontaneous vascularity, 163

- Orbital tumors
    - lacrimal gland
      - adenocystic carcinoma, 471
      - lymphoma of lacrimal gland, 471
      - pleomorphic adenoma, 470
    - nerves
      - glioma, 467
      - neurofibroma
        - (plexiform), 469
        - neurofibroma (solitary), 469
      - schwannoma, 468
    - optic nerve
      - glioma, 467
      - malignant glioma, 467
      - meningioma, 468
    - vascular
      - capillary hemangioma, 464
      - cavernous
        - hemangioma, 463
        - hemangiopericytoma, 464
        - lymphangioma, 465
        - varix, 466
  - Orbital varix, 155
    - obstetrical Doppler unit w, 315
    - serpiginous lesion, 315
  - Ossoinig, K.C., 9, 49, 70, 88, 114, 121, 300, 339
  - Outreach program, 425
- P**
- Paranasal sinuses, 98, 109
  - Pars planitis, 169
  - Patient positioning, scans, 57, 59
  - PDT. *See* Photodynamic therapy (PDT)
  - Peripheral iridotomies, 101
  - Persistent hyperplastic primary vitreous (PHPV)
    - A-scan B-scan, stalk, 399
    - B-scan, 423, 437
    - diagnosis, 399
    - as diktyoma, 403
    - echography, 423
    - leukocoria, 397
    - retrolenticular (*see* Retrolenticular PHPV)
    - treatment options, 437
  - Peter, J., 203
  - Photodynamic therapy (PDT), 355
  - PHPV. *See* Persistent hyperplastic primary vitreous (PHPV)
  - Phthisis bulbi
    - B-scan, phthisical globe, 167
    - dense corneal opacities, 167
    - echography, 167
    - NLP, 167
  - Pleomorphic adenomas, 121
    - adenocarcinomas, 123
    - A-scan and B-scan, 267
    - echography, 43, 81
    - en bloc excision, 267
    - encapsulated tumor, 267
    - exophthalmometry, 267
    - hemangiomas, 123, 124
    - intermittent tearing, eye, 81
    - internal reflectivity, 81
    - lacrimal tumors, 123
    - microscopic structure,
      - cavernous hemangioma, 123, 124
    - minimal spontaneous
      - vascularity, 267
    - proptosis, 123
    - rhabdomyosarcoma, 43
  - Posterior B-scan
    - axial and oblique transverse scans, 63–64
    - eye and probe stationary, 59
    - eye moves, probe stationary, 59
    - eye stationary, probe moves, 59
    - longitudinal scans, 64–65
    - OD and OS systematic protocol and labeling
      - B-scan image types, 59
      - horizontal axial B-scan, 60
      - plane of fundus, 60
      - transverse B-scan, 60
    - OD systematic protocol and labeling, 60–62
    - OS systematic protocol and labeling, 62–63
  - Posterior lenticonus
    - echography, intraocular and
      - peribulbar lesions, 413
    - immersion B-scan, bulge, 413
  - Posterior scleritis
    - A-scan, high-reflective scleral thickening, 361
    - Benign reactive lymphoid hyperplasia, 135
    - B-scan
      - low-to-medium irregular reflectivity, 361
      - subtenon's lucency, 85
    - choroidal osteoma/osseous choristoma, 361, 362
    - scleral thickening, 135
    - subtenon, nodular type thickening, 135
    - suspicious conjunctival lesions, 85
  - Posterior vitreous detachment (PVD), 14
    - blepharospasm, 177
    - B-scan, vitreoretinal traction, 17
    - echography, 177
    - occurrence, 17
    - photocoagulation, 177
    - retinal tear, 177
    - slit-lamp examination, 207
    - syneresis, 17
    - Weiss ring, 207
  - Pre-phthisis
    - A-scan, thickened choroid, 169
    - B-scan, 169
    - central scotoma, optic neuritis, 170
    - intravitreal kenalog, 169
    - paracentral scotoma, 170
    - vascular occlusion, arteritic optic neuropathy, 170
  - Probe orientation
    - B-scan transducer, 57
    - fluid-filled finger cot/tonometer pen cover, 58
    - posterior B-scan probe, 57
    - scleral shells, various diameters, 58
  - Propionibacterium acnes* endophthalmitis
    - capsular bag, diffuse opacities, 223
    - intraocular lens, 223, 224
  - Pseudo-tumor cerebri, 106
  - Pseudomelanomas
    - A-scan, 335, 336
    - and cataract
      - B-scan, lens, 375, 376
      - immersion echography, 375, 376
      - simulation, retinoblastoma, 375, 376
    - and dislocated lens
      - A-scan, 377
      - B-scan, 377
    - echography, 335
    - nevi and small melanomas, 335
    - pigmented fundus lesion, 335
  - Pseudotumor
    - A-and B-scan, 275
    - exophthalmometry, 275

- Pseudotumor (*cont.*)  
 extraocular muscles, 275  
 orbital, 275  
 Pseudotumor cerebri. *See*  
 Optic nerves  
 Pulsed sound beam, 47  
 PVD. *See* Posterior vitreous  
 detachment (PVD)
- R**  
 Radioactive plaque therapy, 11  
 Retinal hemorrhages, 25  
 Retinal tear, 17, 177  
 echography, 211  
 ophthalmoscopy, 211  
 subretinal fluid  
 asteroid hyalosis, 213  
 visual acuity, 213  
 vitreous detachment, 213  
 vitreous traction, flap tear, 211  
 Retinoblastomas, 14, 15  
 adult  
 definition, 387  
 echography, calcium  
 detection, 388  
 peripheral lesion,  
 calcium, 387  
 A-scan and B-scan, 435, 436  
 bilateral subretinal masses, 389  
 B-scan, faint calcification, 391  
 calcification  
 computed tomography, 31  
 echography, 31  
 subretinal mass, nasal  
 fundus, 31  
 calcium, intraocular mass, 389  
 CT, 391  
 esotropia, 435  
 infiltration  
 A-scan, medium internal  
 reflectivity, 393  
 endophytic/exophytic  
 form, 393  
 intraocular tumor, indirect  
 ophthalmoscopy, 77  
 large, 435  
 marked Bell's phenomenon, 77  
 PHPV, 397  
 small, 436  
 ultrasound, 77  
 Retinopathy, prematurity and  
 retinal detachment  
 B-scan, anterior, 419  
 B-scan, funnel, 419  
 echography, 419  
 Retrobulbar neuritis, 99  
 echography, 147  
 ocular inflammation, 147  
 optic neuritis, 147  
 visual acuity, 147  
 Retrolenticular PHPV  
 B-scan, lens with retrolental  
 opacity, 401  
 echography, 401  
 Rhabdomyosarcoma, 129  
 Ring melanoma  
 immersion scan, diffuse  
 melanoma, 371, 372  
 UBM (*see* Ultrasound  
 biomicroscopy (UBM))  
 Rubeosis iridis, 97  
 Ruptured anterior lens capsule,  
 233, 234  
 Ruptured globe  
 choroidal hemorrhage, 179  
 echography, 179  
 vitreous membranes, 179
- S**  
 Sarcoid optic neuritis  
 acute sinusitis, 149  
 bronchoscopy, 149  
 echography, 149  
 orbital pain, 149  
 sarcoid involvement, 149  
 Sarcoidosis, 119, 121  
 Schlem's canal, 145  
 Scleritis, 133  
 Secluded pupil  
 bare light perception, 101  
 cornea, 101  
 echography, 101  
 iris bombe, 101  
 peripheral iridotomies, 101  
 Sector cataract, 5 *SEE. See* Surgical  
 Eye Expeditions (SEE)  
 Sergott, R.C., 27  
 Shallow retinal detachment  
 B-scan, 235  
 "curved reflection", 21  
 echography, 21  
 horizontal vitreoretinal  
 traction, 236  
 inferior nasal retinal  
 detachment, 21  
 nasal, 79  
 OCT, 236  
 orbital A-scan, 21  
 pain, 21  
 pain, eye, 79  
 "shape"/"curving surface", 235  
 slit-lamp examination, 235  
 Shammass, H.F., 203, 339  
 Shields, C.L., 335, 343, 348,  
 385, 408  
 Shields, J.A., 203, 342  
 Singh, R., 233  
 Single peace acrylic lenses, 101  
 Sinus carcinoma  
 A-scan, nasal orbit  
 invasion, 159  
 computed tomography  
 scan, 159  
 orbital lesions, 159  
 palpable firmness, left lacrimal  
 fossa, 159  
 Sinusitis  
 abscess formation, 449  
 A-scan, 449  
 Sinus melanoma  
 A-scan, 113–114  
 computed tomography  
 scan, 113  
 echography, 113  
 mucocles, 113  
 orbital mucocoele, 114  
 palpation, 113  
 zig-zag sign, 114  
 Sinus polyp  
 A-scan  
 lamina papyracea, 109  
 maxillary polyp, 109  
 orbital bone, 110  
 echography, 110  
 ethmoid opacity, 110  
 ethmoid sinus complex, 109  
 frontal sinus, 110  
 non-air-filled maxillary  
 sinus, 110  
 paraocular examination, 109  
 Sinus squamous cell carcinoma  
 diplopia, 279  
 and GAGs, 280  
 low-reflective orbital  
 lesion, 279  
 moderate lagophthalmos, 279  
 Sjögren's syndrome, 119  
 Small choroidal melanoma  
 A-scan, 13  
 B-scan, 13

- calcium clumps,
  - retinoblastoma, 14, 15
- choroidal hemangiomas, 14
- disciform scar, 14, 15
- dome-shaped and mushroom-shaped choroidal melanoma, 13, 14
- echography, 13, 14
- fluorescein angiogram, 13
- vitreous hemorrhage, 14
- Small ciliary body melanoma
  - immersion scanning, 7
  - iris and ciliary body cysts, 7
- Standardized A-scan examination
  - A-scan and B-scan, 71
  - compilation of values, 73
  - longitudinal B-scan,
    - extraocular muscle, 73
  - normal optic nerve, 74
  - normal rectus muscle, 72
  - normal rectus tendon, 72
  - reduced gain, B-scan, 73
  - signal breakdown, peripheral retina, 71
  - superior oblique muscle, 73, 74
  - thickened extraocular muscle tendon, 71, 72
  - vitreous opacities, 70, 71
- Subperiosteal abscess
  - A-scan, 151
  - A-scan and B-scan, 451
  - diagnosis, 151
  - increased orbital pressure, 151
  - low reflective thickening, 151
  - repeat ultrasound, 451
- Subperiosteal hemorrhage
  - anophthalmia, 189
  - A-scan, 153, 189
  - B-scan, 189
  - congenital eyelid closure, 189
  - ecchymosis, 189
  - echography, 189
  - echolucency, subtenon's space, 153
  - occurrence, 153
  - proptosis and upper lid edema, 153
- Subretinal disciform scar
  - A-scan
    - choroidal hemangioma, 359, 360
    - eccentric lesion, 359
  - dry macular degeneration, 359
  - microscopic anatomy, choroidal hemangioma, 359, 360
- Subretinal hemorrhage, 13
  - A-scan
    - gliotic subretinal scar, 84
    - neovascularization, 352
  - B-scan
    - disciform lesion, 83
    - macular thickening, 83
  - decrease, vision, 83
  - disciform lesions, 351
  - irregular internal structure, moderate vascularity, 83
- Sulcus fixated intraocular lens, 101
- Superior oblique tendonitis
  - echography, 127
  - extraocular muscle
    - thickening, 127
  - idiopathic inflammation, 127
  - inflamed superior oblique muscle, A scan, 127
  - orbital myositis, 127
  - thickened trochlea, A scan, 127
- Superior ophthalmic vein
  - carotid cavernous fistula
    - blood, Schlemm's canal, 288
  - B-scan, 287
  - color Doppler, 287
  - dilated, 287
  - dural sinus fistulas, 288
  - dural sinus fistula
    - color Doppler, 289, 290
    - extraocular muscle, carotid cavernous fistula, 289, 290
    - visual acuity reduction, 289
- Surgical Eye Expeditions (SEE), 429
- Sympathetic ophthalmia
  - B-scan, choroidal thickening, 239
  - choroid, A-and B-scan, 240
  - echography, 239
  - slit-lamp examination, 239
- T**
- Thyroid orbitopathy, 280
- Tolosa-Hunt syndrome, 307
  - anterior orbit, 310
  - A-scan, thickened orbital apex, 309
  - MRI scan, 309, 310
  - oral prednisone, 309
  - painful ophthalmoplegia, 309
- Tonometry, 177
- Topamax-induced angle closure
  - chronic inflammation, 193
  - immersion scanning, 193
  - ultrasound biomicroscopy, 193
  - uveitic conditions, 193
  - visual acuity, 193
- Transducer frequency and focusing
  - Focal Zone, 57
  - posterior B-scan probes, 55-56
  - posterior 12 MHz, 56
  - posterior 20-MHz probe, 56
  - UBM scan, intraocular contact lens, 57
- Transillumination, ciliary body melanoma, 7
- "T" retinal detachment
  - advantage, echography, 417
  - B-scan, "T-sign" retina, 417
- Trubo, R., 329
- T Sign, retrobulbar neuritis
  - echography, 307
  - idiopathic inflammation, 307
  - magnetic resonance imaging scan, 307
  - scleral thickening, 307
- U**
- UBM. *See* Ultrasound biomicroscopy (UBM)
- Ultrasound
  - perpendicular direction, 53
  - travel, air, 53
- Ultrasound biomicroscopy (UBM), 103
  - ciliary body, 370
  - diffuse spread, 371, 372
  - iris nevus, 371
- Untreated MM
  - A-scan and retinal detachment, 97, 98
  - blocked sinus ostiae, 98
  - B-scan and retinal detachment, 97, 98
  - growing melanoma, 97
  - increased intraocular pressure, 99
  - ocular pain, 98
  - paranasal sinuses, 98
  - posterior scleritis, 99

- Untreated MM (*cont.*)  
     radioactive plaque treatment, 97  
     thick choroidal lesion, right temporal fundus, 97  
 Uveitis, 193  
 Uveitis-glaucoma-hyphema (UGH) syndrome  
     cornea and iris, 103  
     low grade iritis, 103  
     orbit and paraorbital cavities, 103  
     posterior capsular tear, 103  
     ultrasound biomicroscopy, 103
- V**
- Vasavada, A., 233  
 Velocities and measurements, 54–55  
 Vine, A.K., 391
- Vitrectomy, 187  
 Vitreoretinal membranes  
     choroidal detachment, 462  
     posterior vitreous detachment, 461  
     retinal detachment, 460  
 Vitreous abscess  
     A-scan, high spike, 225  
     detached posterior hyaloid face, 225  
     hypopyon, 225  
 Vitreous hemorrhage, 14  
     diabetic retinopathy, 227  
     fundus lesions, 209  
     posterior hyaloid and subretinal hemorrhage, 227  
     vitreous detachment, 227  
 Vitreous syneresis  
     B-scan, 19  
     retinal detachment, 19  
 Vitreous traction
- B-scan, 209  
     media opacities, 209  
     panretinal photocoagulation, 209  
 Vogt-Koyanagi-Harada (VKH) syndrome, 139, 141
- W**
- Wan, W.L., 412  
 Williams, A.T., 361  
 Wilson, G.A., 29
- Y**
- Yttrium aluminum garnet (YAG) iridotomy, 9
- Z**
- Zimmerman, L.E., 408



© Springer Science+Business Media New York 2013

This electronic component package is protected by federal copyright law and international treaty. If you wish to return this book and the electronic component package to Springer Science+Business Media New York, do not open the disc envelope or remove it from the book. Springer Science+Business Media New York, will not accept any returns if the package has been opened and/or separated from the book. The copyright holder retains title to and ownership of the package. U.S. copyright law prohibits you from making any copy of the entire electronic component package for any reason without the written permission of Springer Science+Business Media New York, except that you may download and copy the files from the electronic component package for your own research, teaching, and personal communications use. Commercial use without the written consent of Springer Science+Business Media New York, is strictly prohibited. Springer Science+Business Media New York, or its designee has the right to audit your computer and electronic components usage to determine whether any unauthorized copies of this package have been made.

Springer Science+Business Media New York, or the author(s) makes no warranty or representation, either express or implied, with respect to this electronic component package or book, including their quality, merchantability, or fitness for a particular purpose. In no event will Springer Science+Business Media New York, or the author(s) be liable for direct, indirect, special, incidental, or consequential damages arising out of the use or inability to use the electronic component package or book, even if Springer Science+Business Media New York, or the author(s) has been advised of the possibility of such damages.